Patient 3 , Side right

Cluster 1



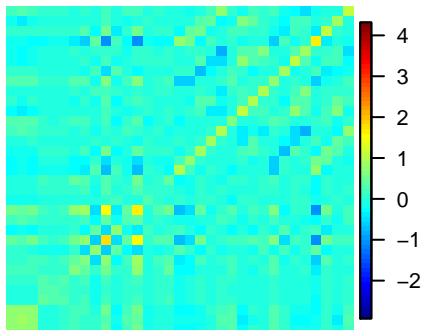

Cluster 2



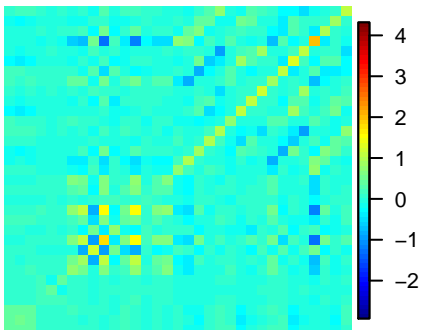

Cluster 3



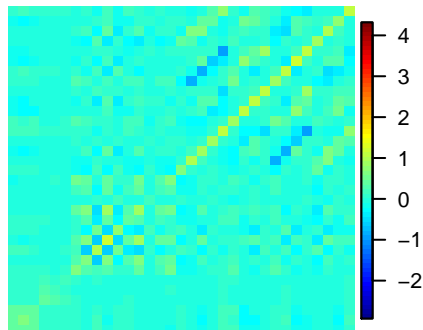

Cluster 4



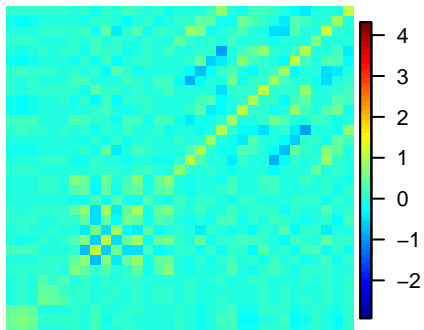

Cluster 5



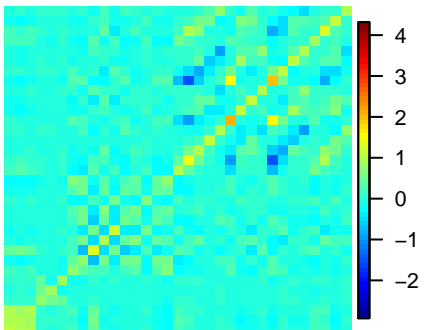

Cluster 6



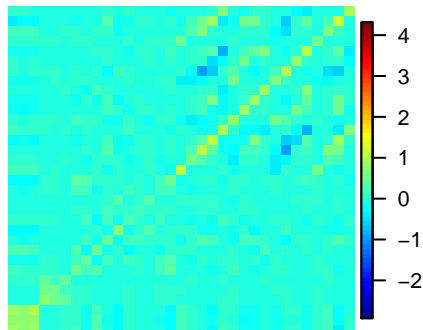

Cluster 7



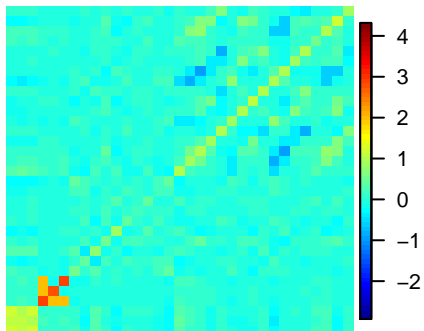

Cluster 8



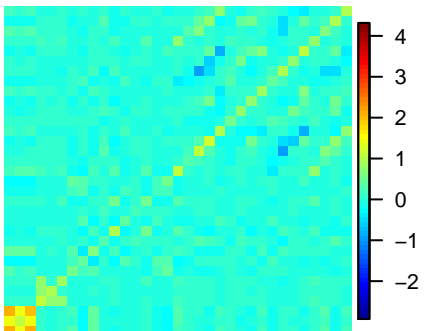

Cluster 9

