

MRI Report

Name: MD.Sifat Hossain

Age: 77

Voxel Dimensions: (1.0, 1.0, 1.0) mm

Voxel Volume: 1.00 mm³

Tumor Volumes States (in mm³):

Blank Space or No Tumor (BT): 2096747.00 mm³

Necrotic and Non-enhancing tumor core (NCR/NET): 405.00 mm³

Tumor Volumes State Percentages (of total tumor volume):

Necrotic and Non-enhancing tumor core (NCR/NET): 100.00 %

Total Tumor Volume (excluding Blank Space or No Tumor (BT)): 405.00 mm³

# Tumor Analysis Report

Slice 40



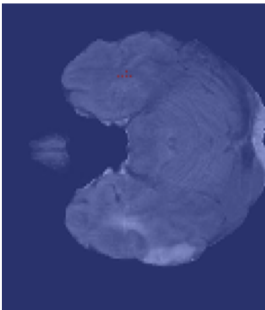

Slice 41



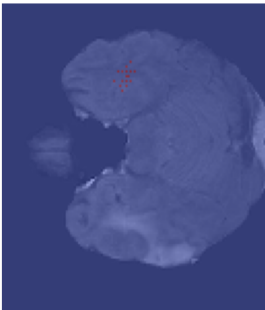

Slice 42



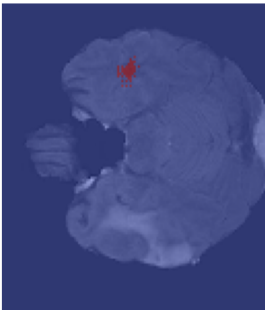

Slice 43



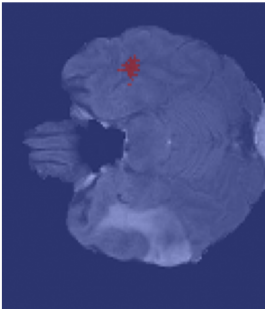

Slice 44



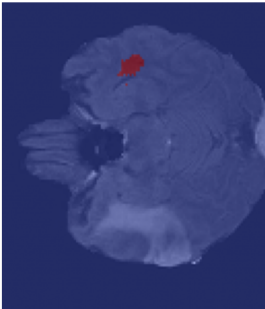

Slice 45



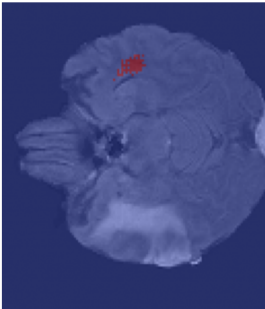

Slice 46



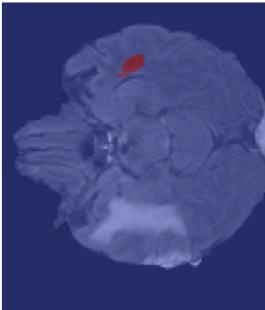

Slice 47

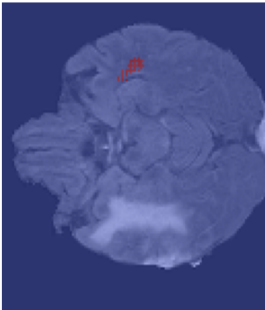

Slice 48

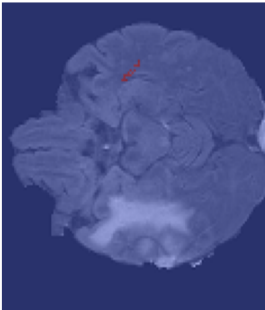

# Tumor Analysis Report

Slice 49



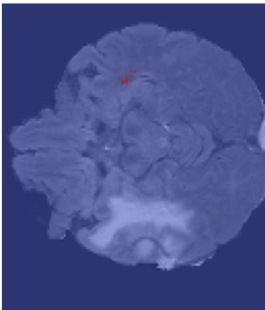

Slice 50



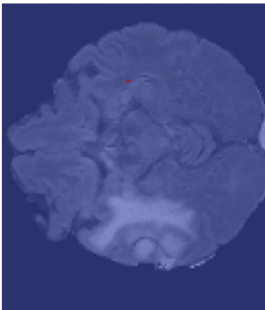

Slice 51

