

MRI Report

Name: MD.IMran Nayeem

Age: 22

Voxel Dimensions: (1.0, 1.0, 1.0) mm

Voxel Volume: 1.00 mm³

Tumor Volumes States (in mm³):

Blank Space or No Tumor (BT): 2054655.00 mm³

Necrotic and Non-enhancing tumor core(NCR/NET): 406.00 mm³

Peritumoral edema(ED): 6432.00 mm³

Enhancing tumor (ET): 35659.00 mm³

Tumor Volumes State Percentages (of total tumor volume):

Necrotic and Non-enhancing tumor core(NCR/NET): 0.96 %

Peritumoral edema(ED): 15.14 %

Enhancing tumor (ET): 83.91 %

Total Tumor Volume (excluding Blank Space or No Tumor (BT)): 42497.00 mm³

Tumor Analysis Report

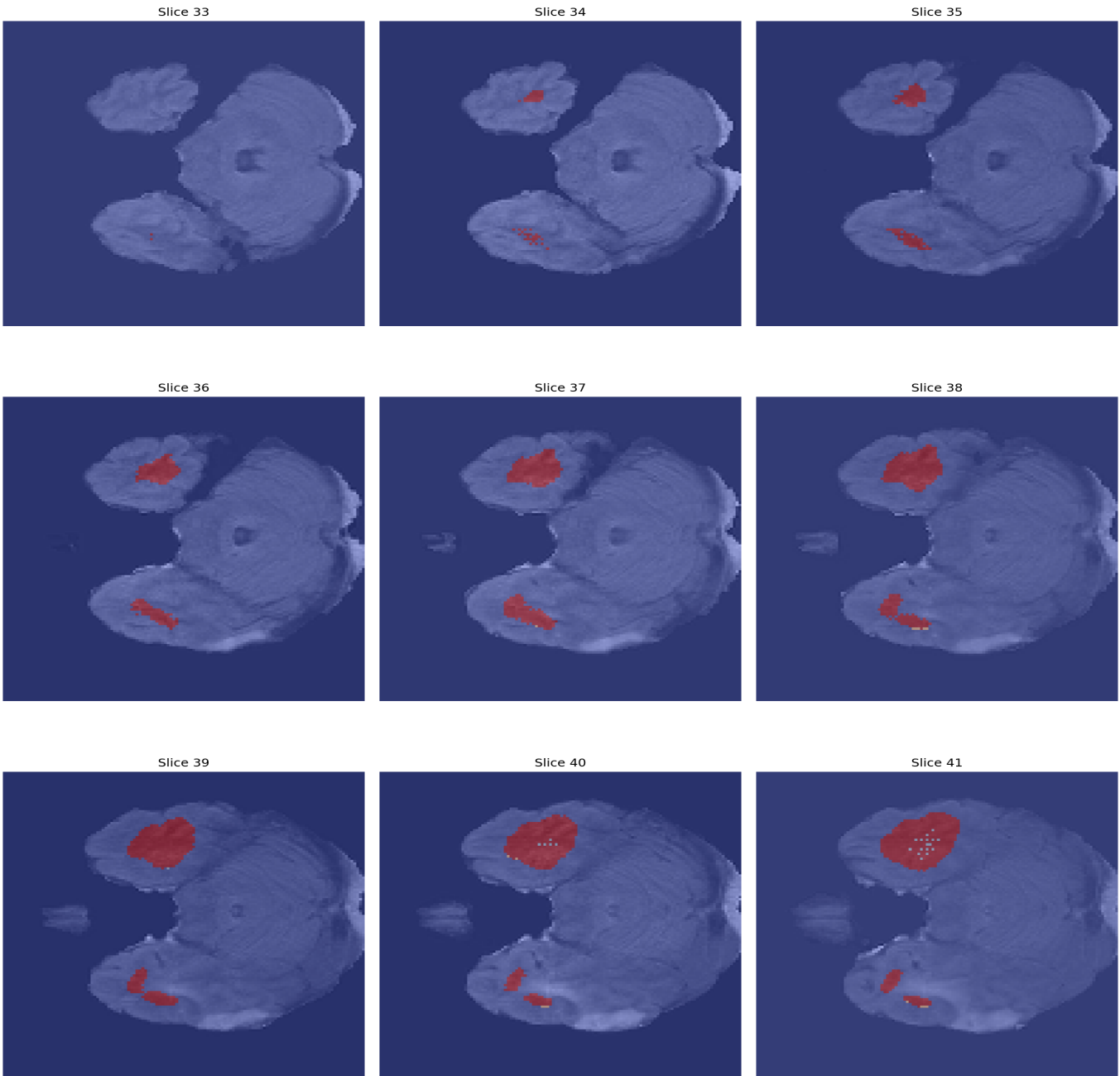

Tumor Analysis Report

Slice 42



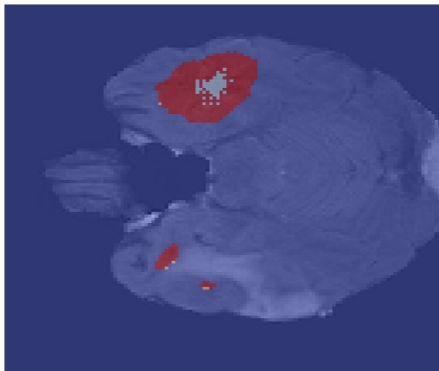

Slice 43



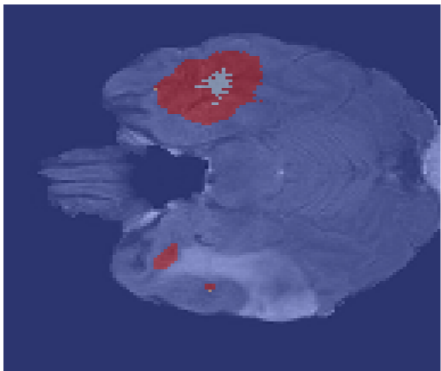

Slice 44



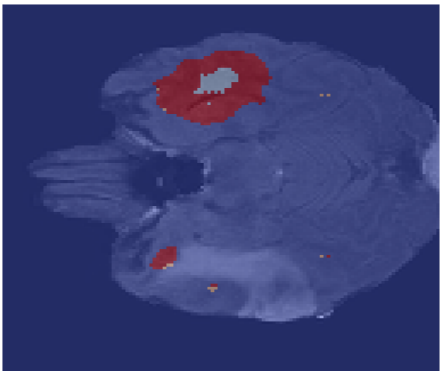

Slice 45



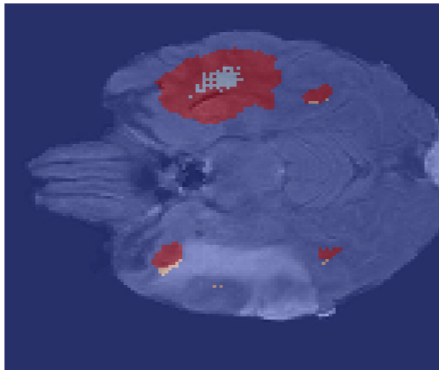

Slice 46



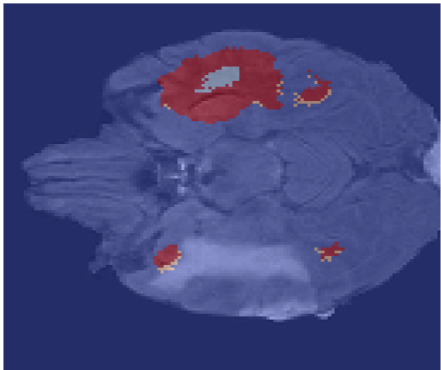

Slice 47



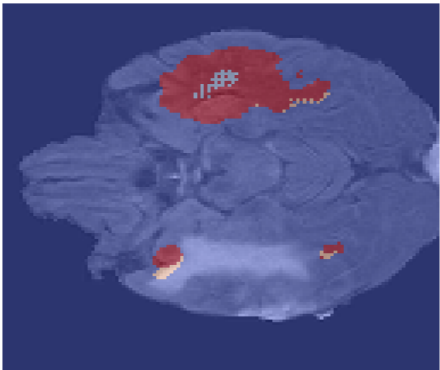

Slice 48



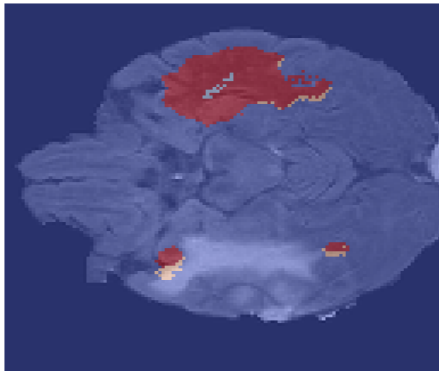

Slice 49

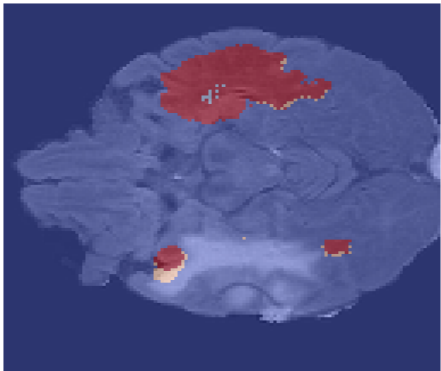

Slice 50

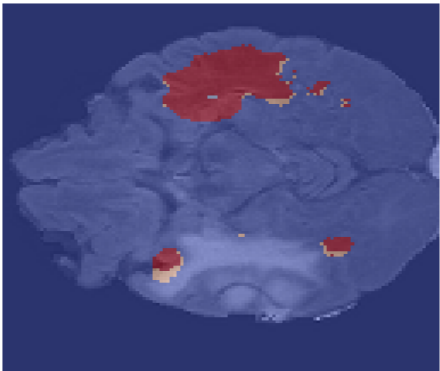

Tumor Analysis Report

Slice 51



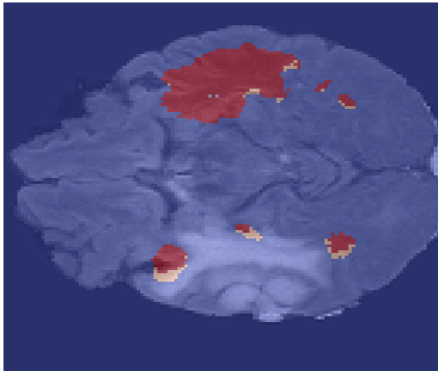

Slice 52



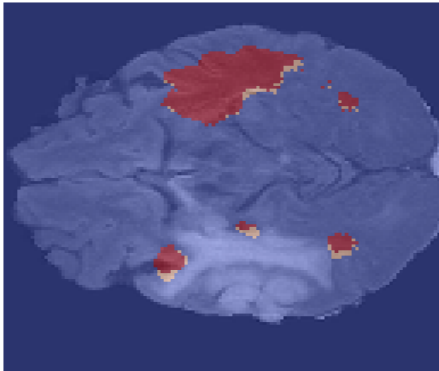

Slice 53



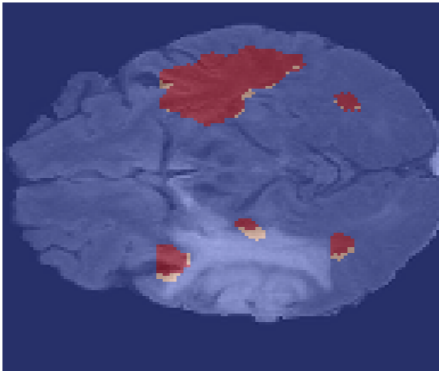

Slice 54



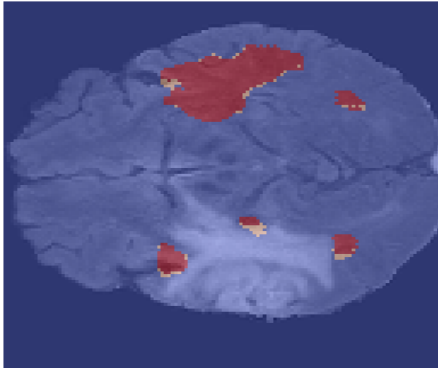

Slice 55



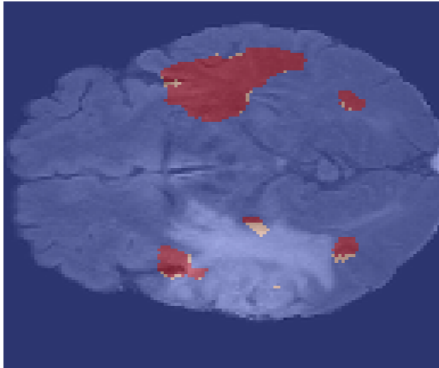

Slice 56



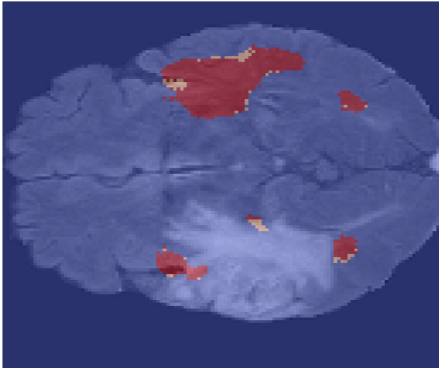

Slice 57



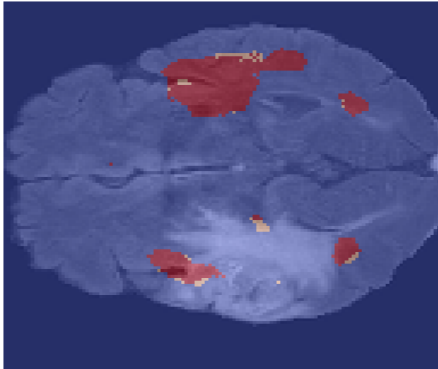

Slice 58



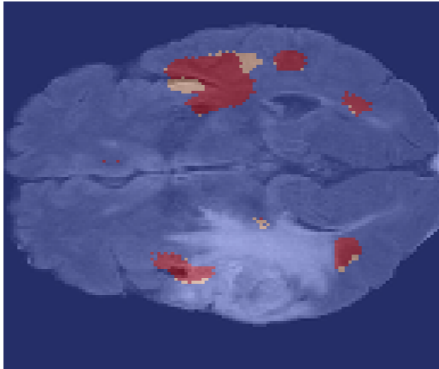

Slice 59

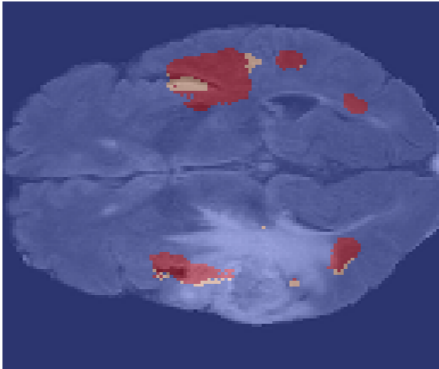

Tumor Analysis Report

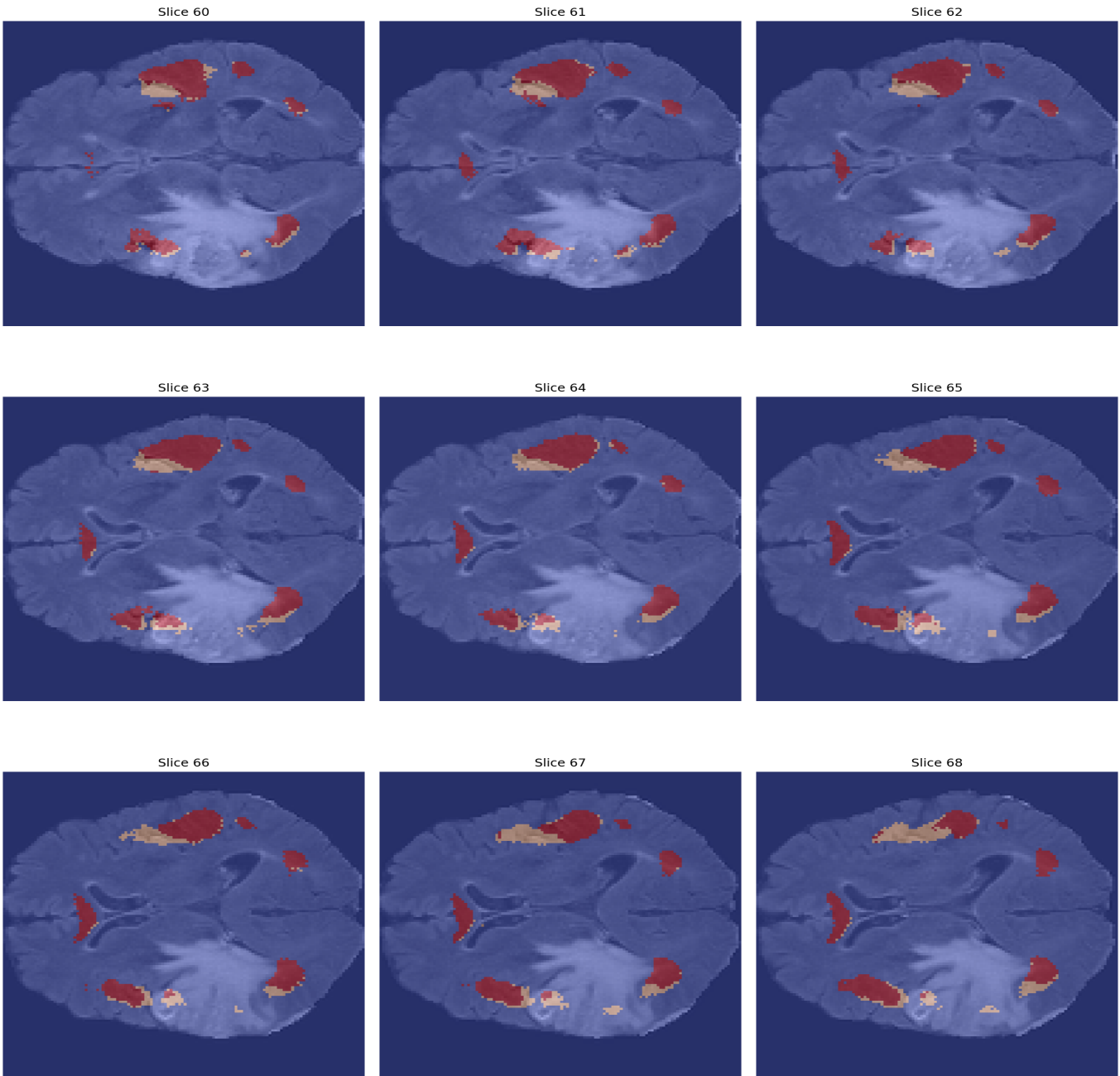

Tumor Analysis Report

Slice 69



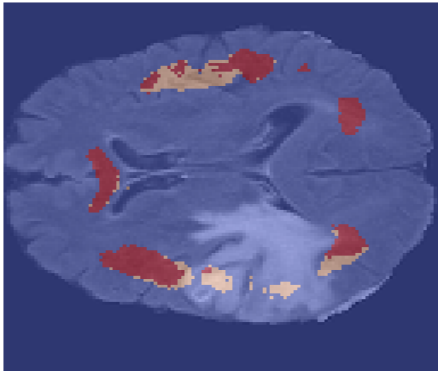

Slice 70



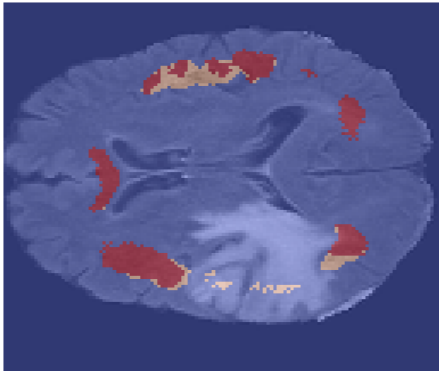

Slice 71



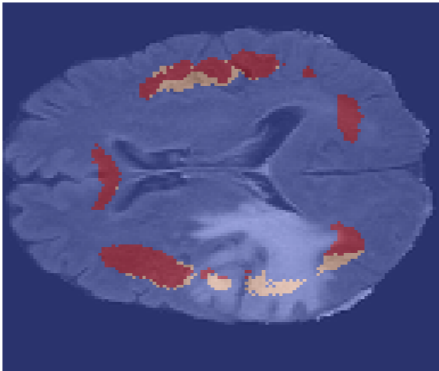

Slice 72



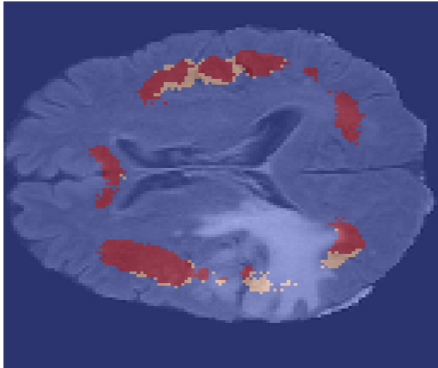

Slice 73



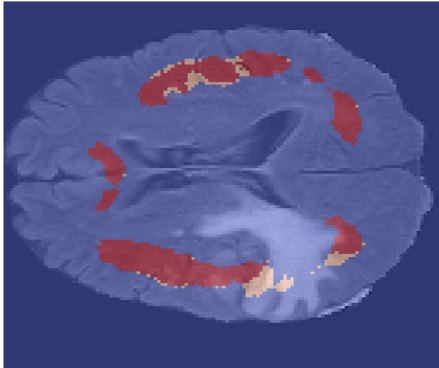

Slice 74



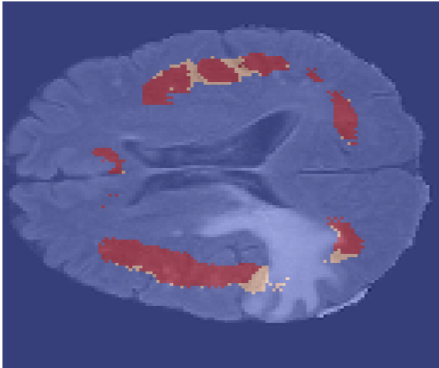

Slice 75



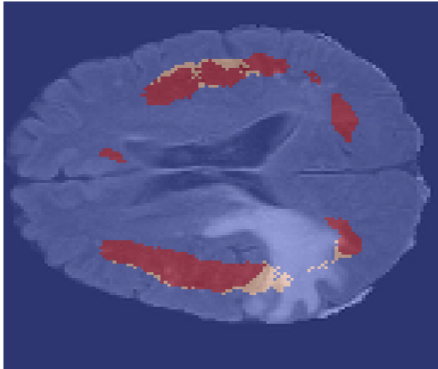

Slice 76



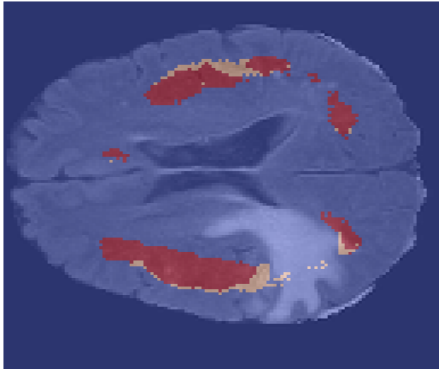

Slice 77

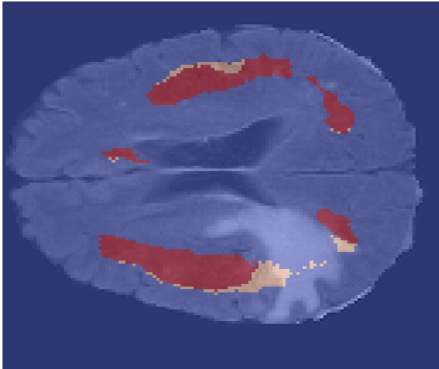

Tumor Analysis Report

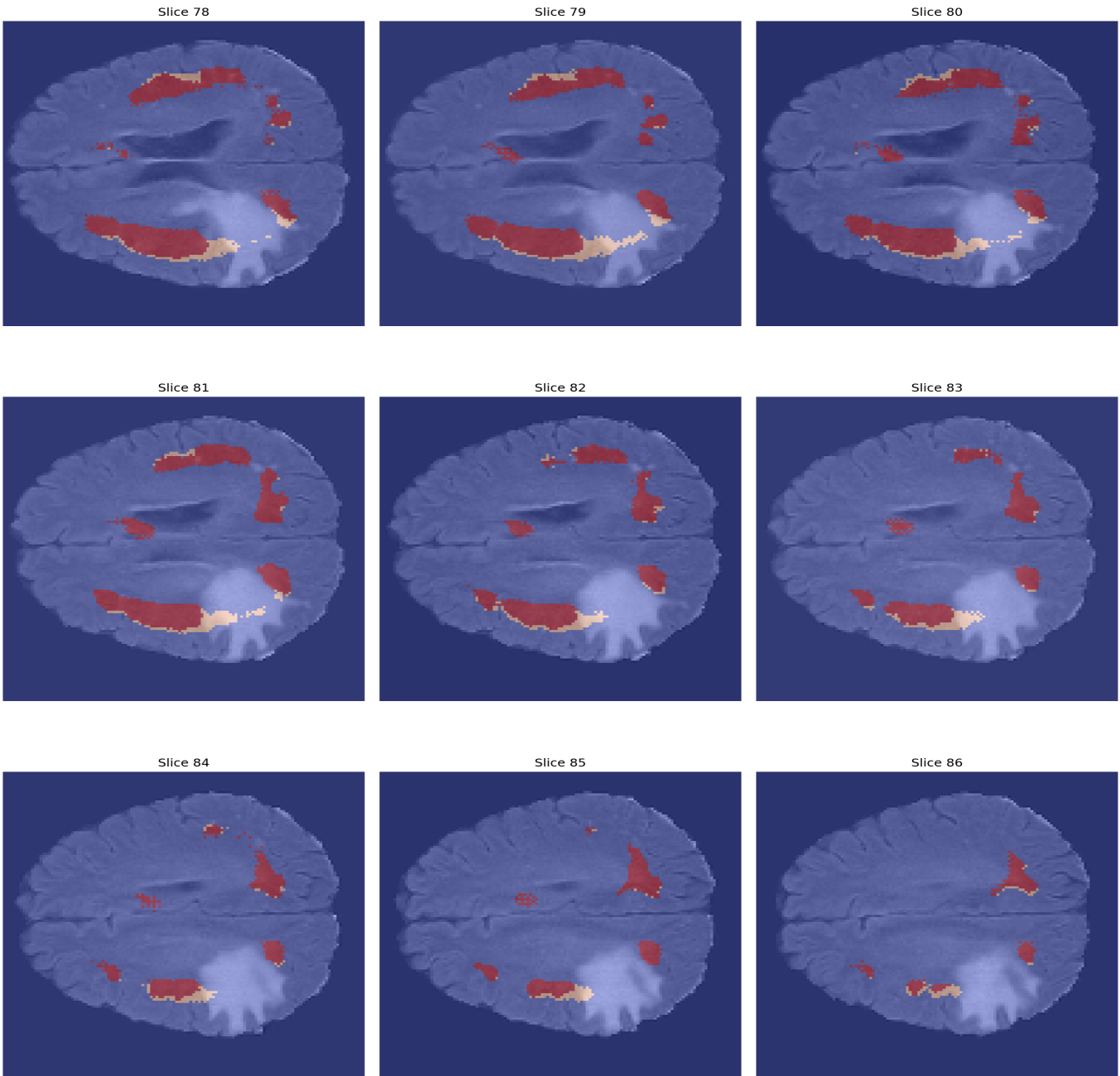

Tumor Analysis Report

Slice 87



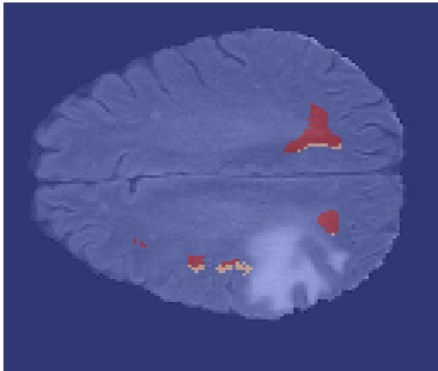

Slice 88



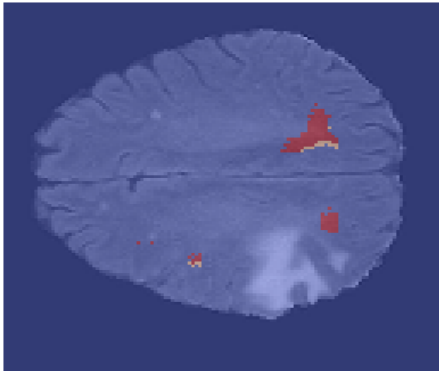

Slice 89



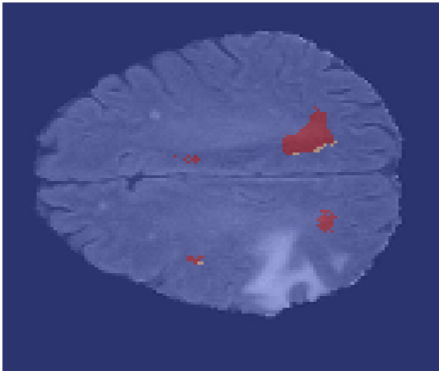

Slice 90



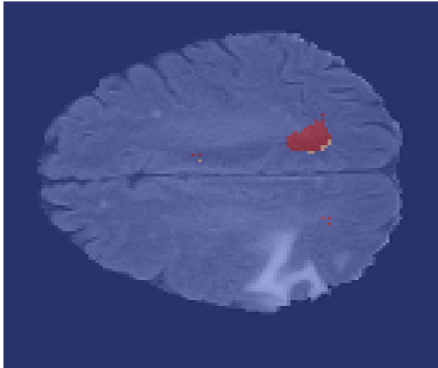

Slice 91



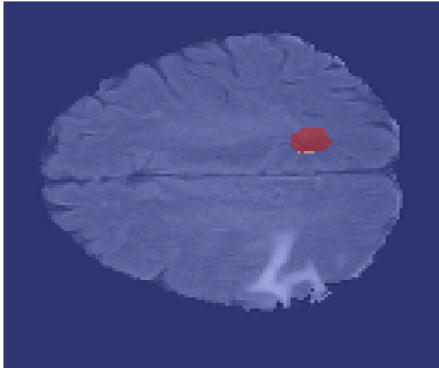

Slice 92



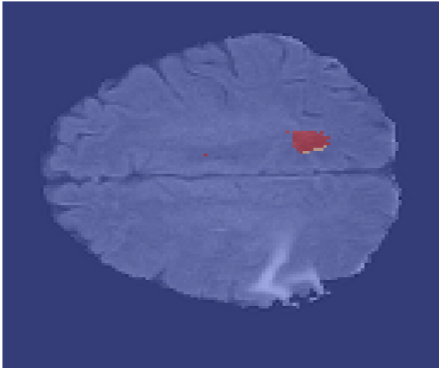

Slice 93



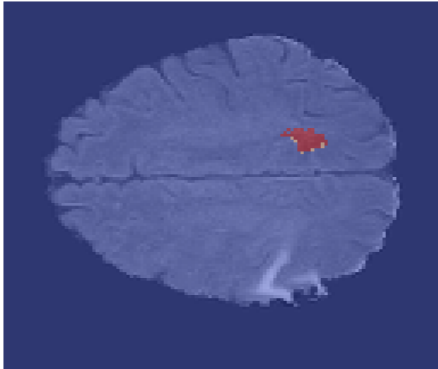

Slice 94



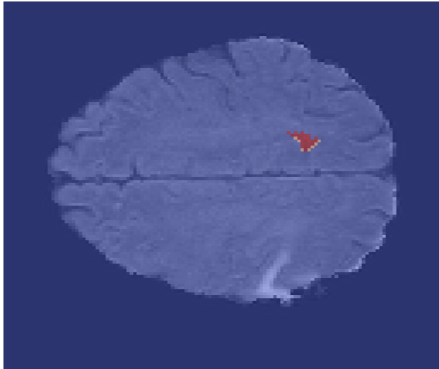

Slice 95



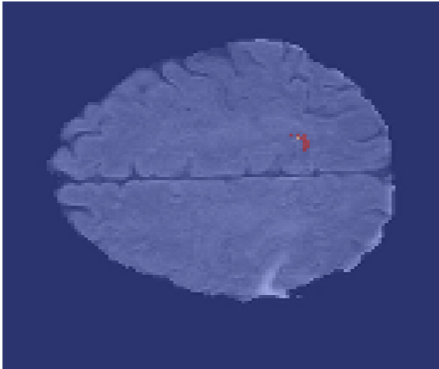

Tumor Analysis Report

