

MRI Report

Name: MD.IMran Nayeem

Age: 22

Voxel Dimensions: (1.0, 1.0, 1.0) mm

Voxel Volume: 1.00 mm³

Tumor Volumes States (in mm³):

Blank Space or No Tumor (BT): 2054655.00 mm³

Necrotic and Non-enhancing tumor core(NCR/NET): 406.00 mm³

Peritumoral edema(ED): 6432.00 mm³

Enhancing tumor (ET): 35659.00 mm³

Tumor Volumes State Percentages (of total tumor volume):

Necrotic and Non-enhancing tumor core(NCR/NET): 0.96 %

Peritumoral edema(ED): 15.14 %

Enhancing tumor (ET): 83.91 %

Total Tumor Volume (excluding Blank Space or No Tumor (BT)): 42497.00 mm³

Tumor Analysis Report

Slice 33



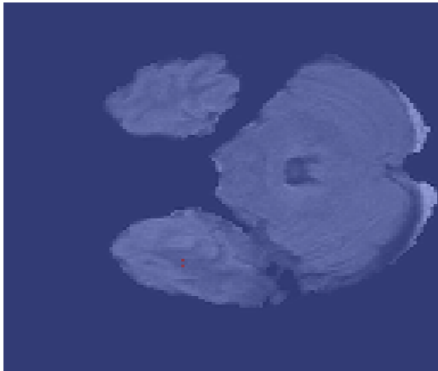

Slice 34



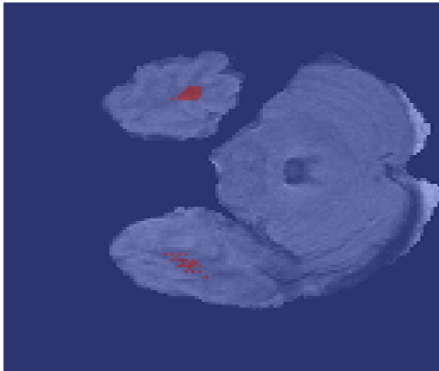

Slice 35



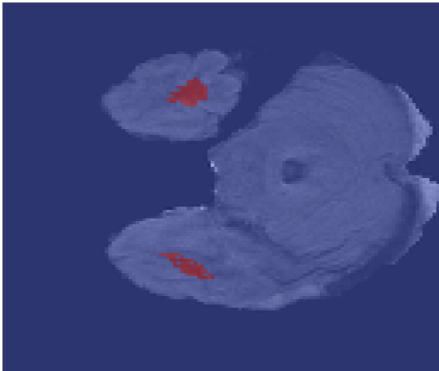

Slice 36



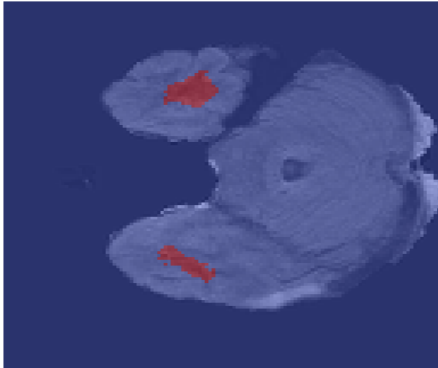

Slice 37



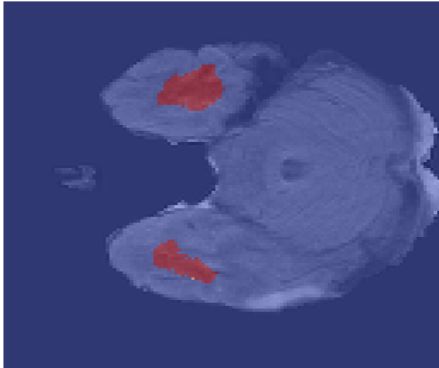

Slice 38



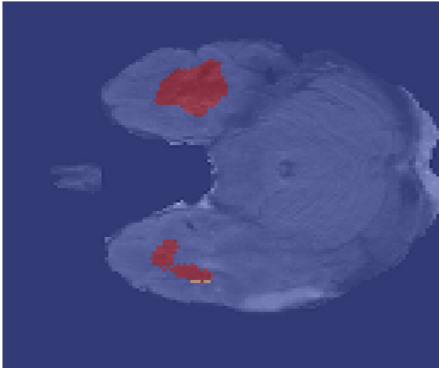

Slice 39



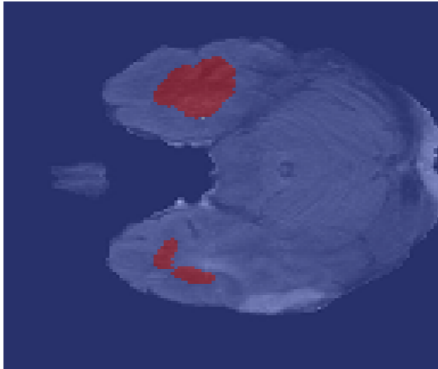

Slice 40

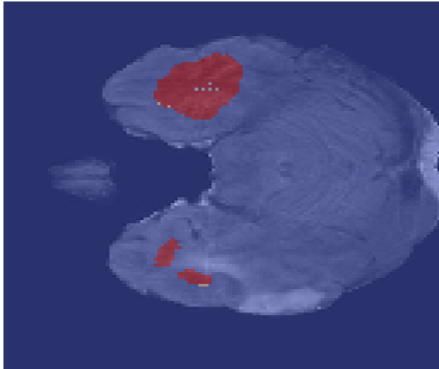

Slice 41

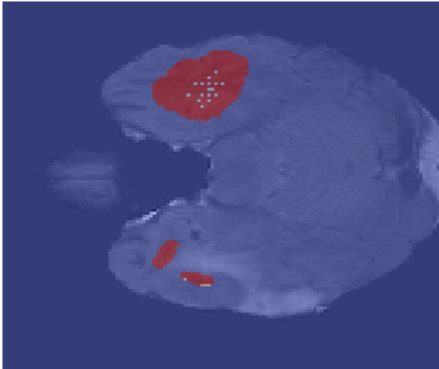

Tumor Analysis Report

Slice 42



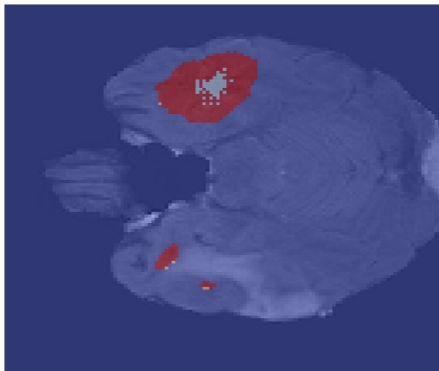

Slice 43



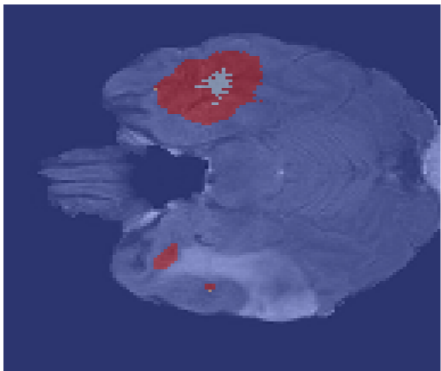

Slice 44



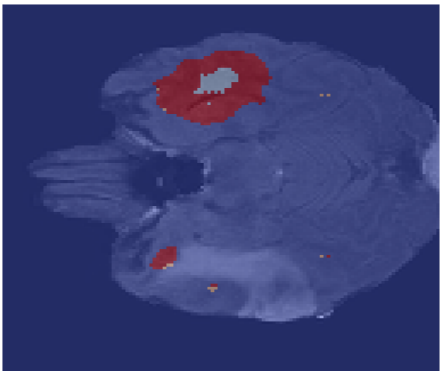

Slice 45



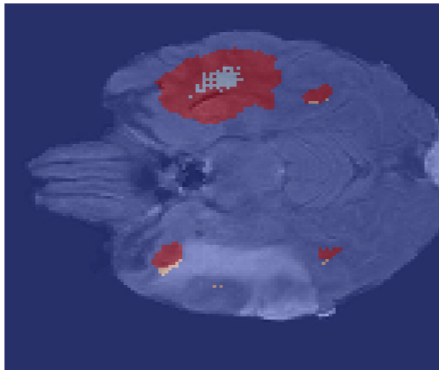

Slice 46



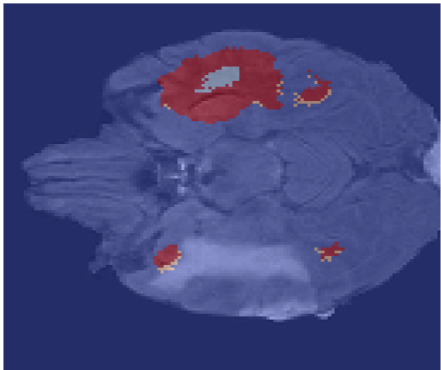

Slice 47



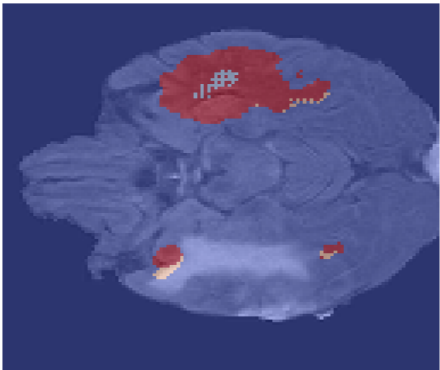

Slice 48



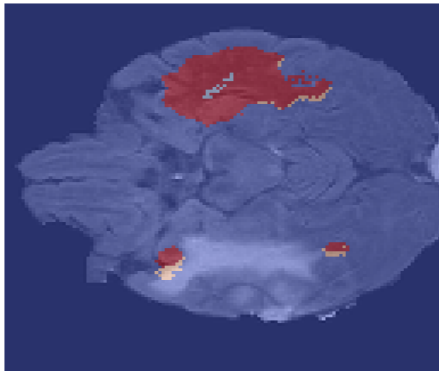

Slice 49



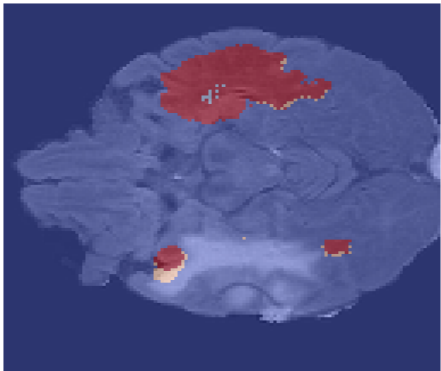

Slice 50



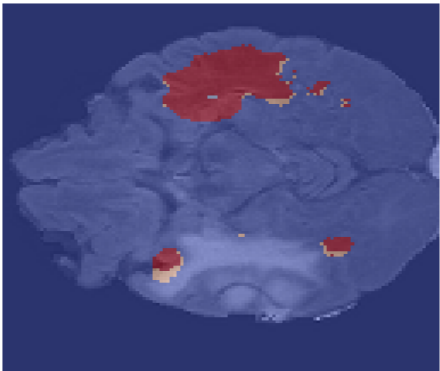

Tumor Analysis Report



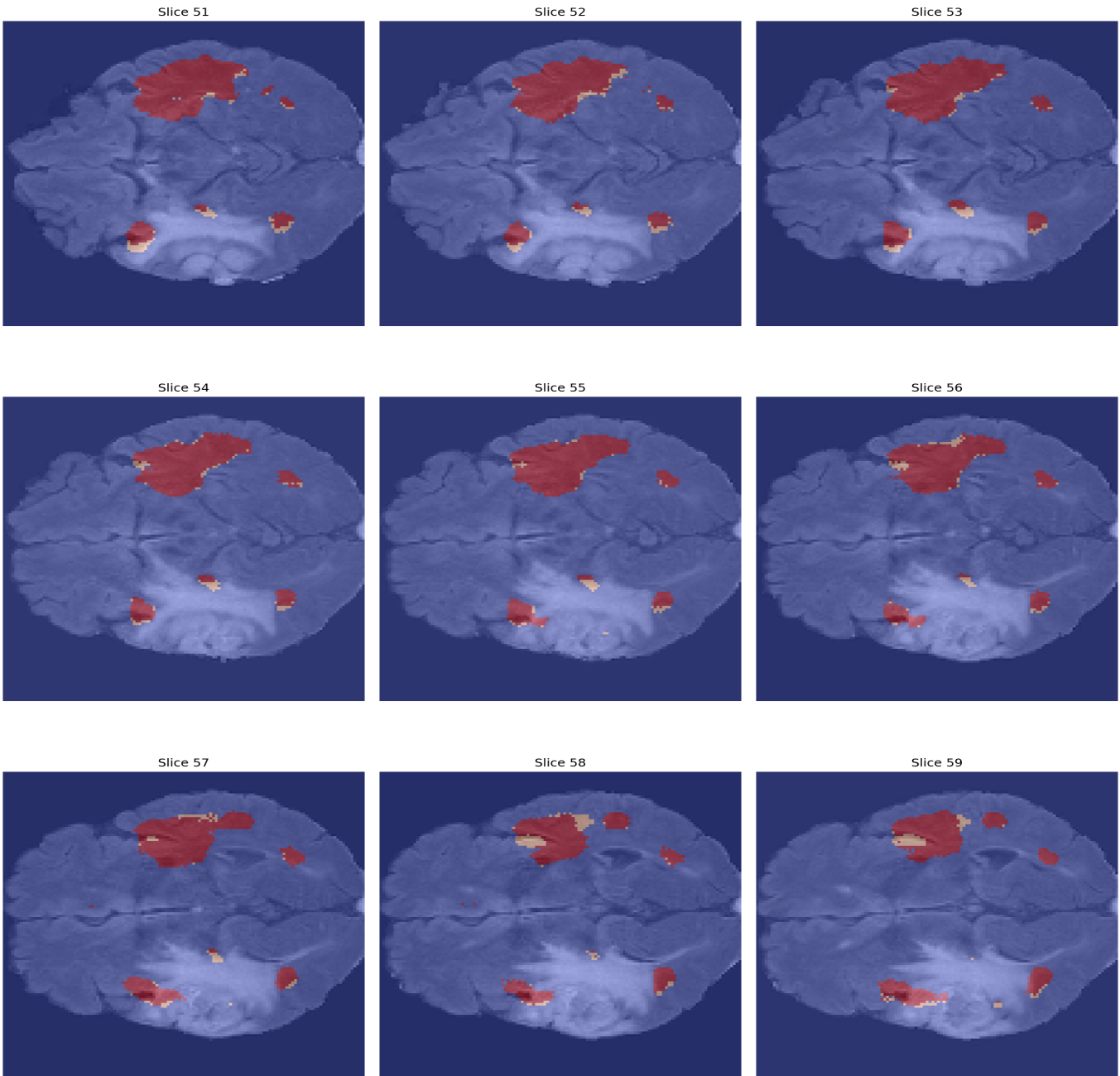

Tumor Analysis Report



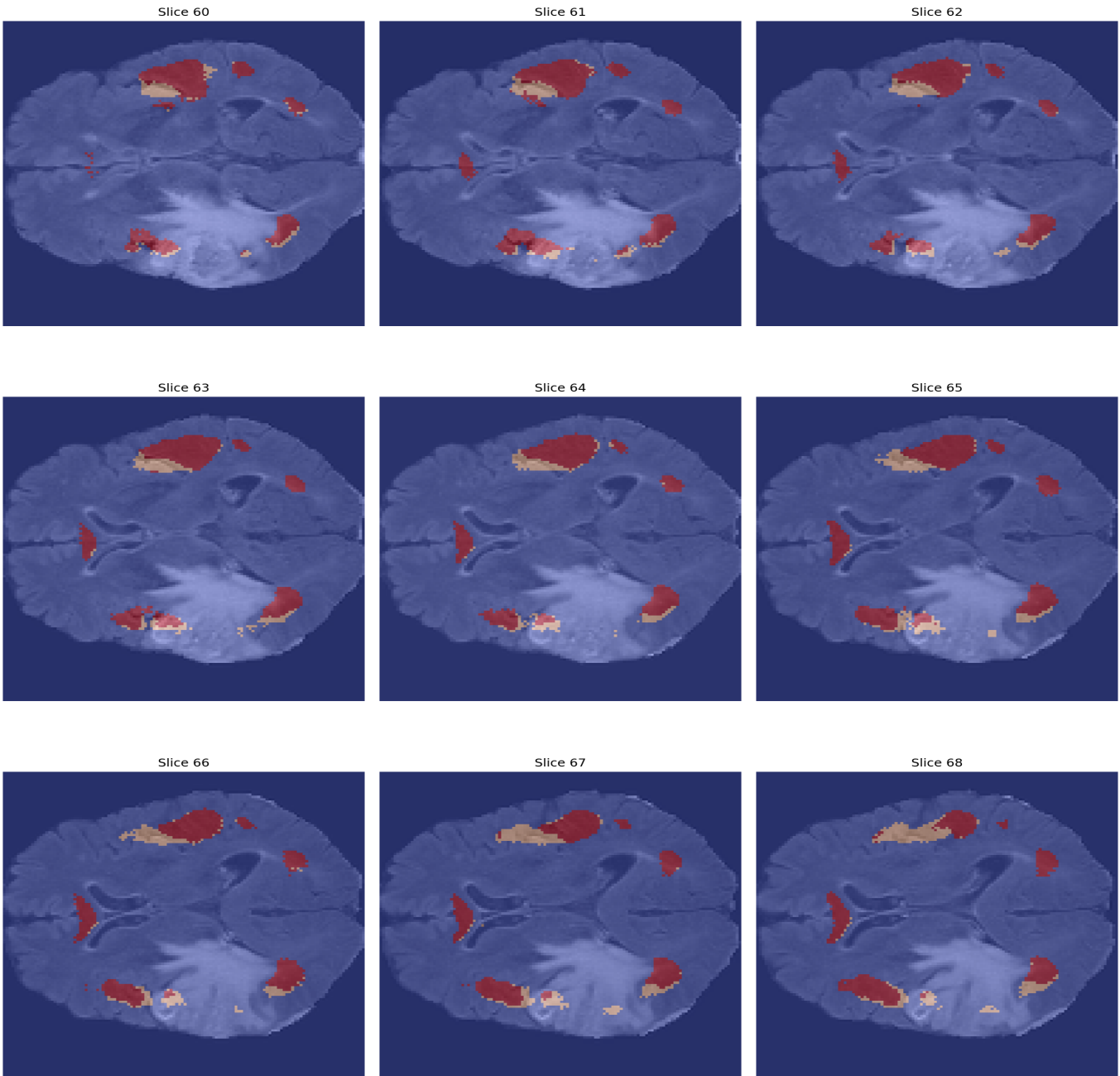

Tumor Analysis Report



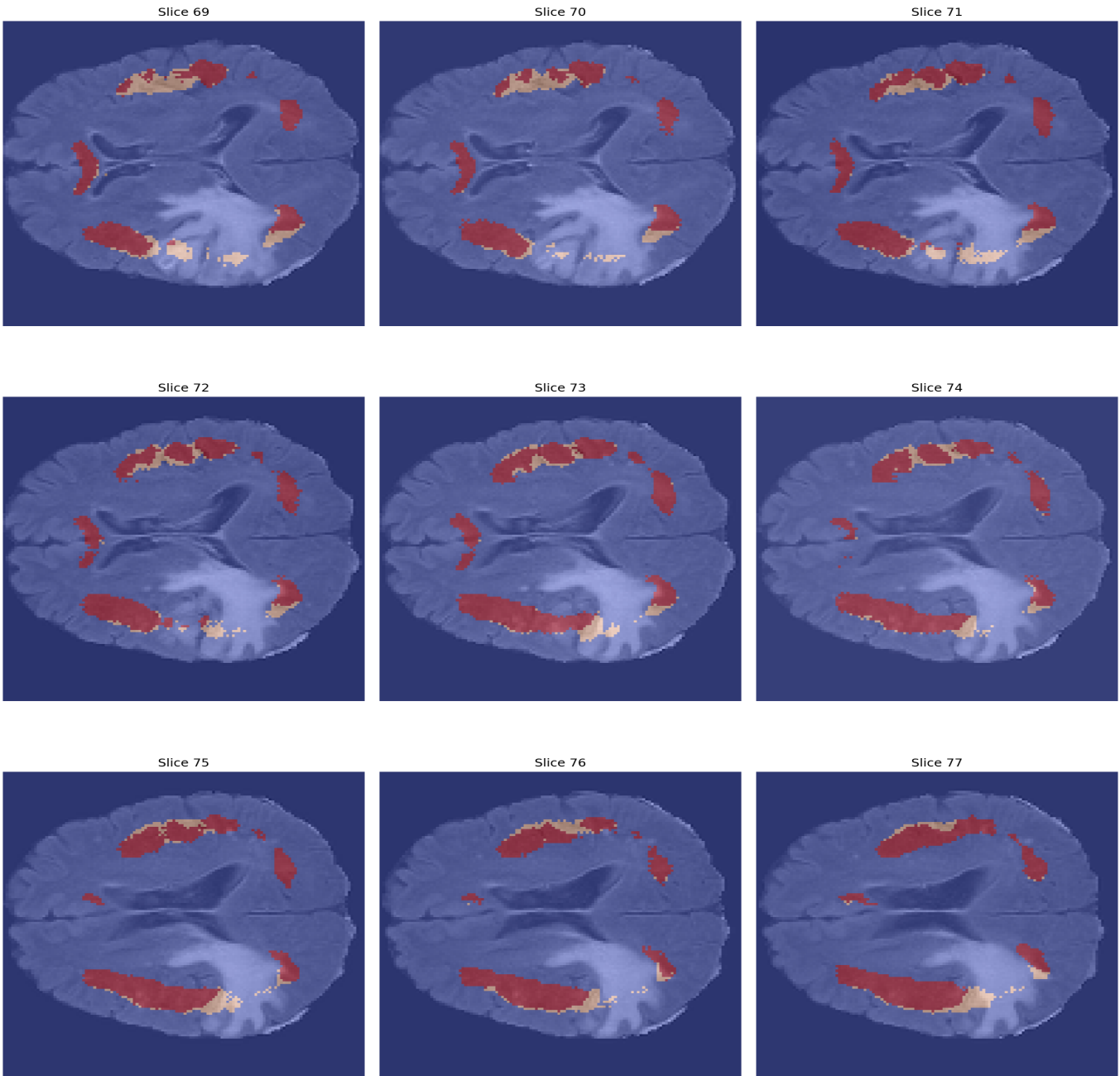

Tumor Analysis Report



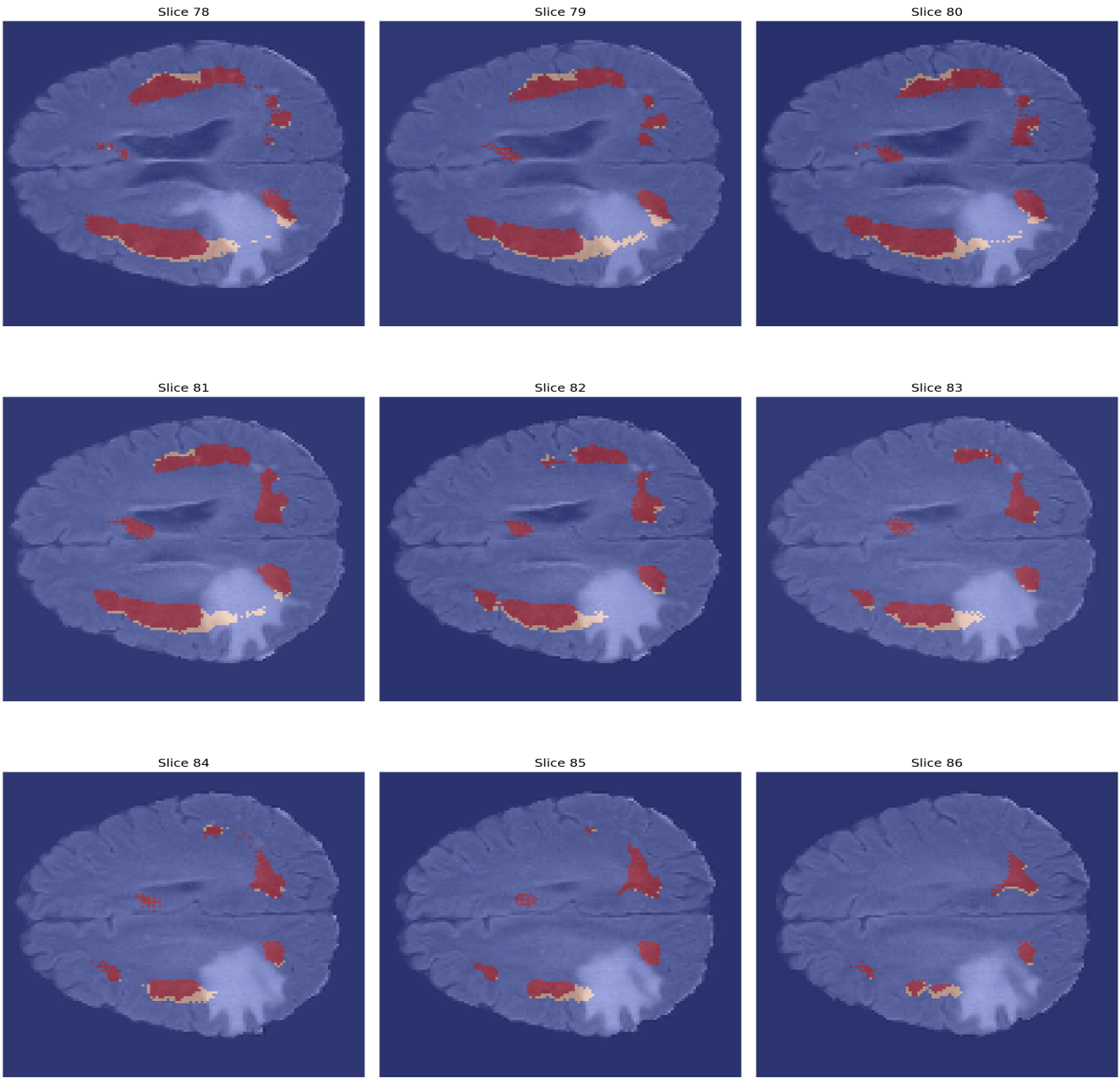

Tumor Analysis Report



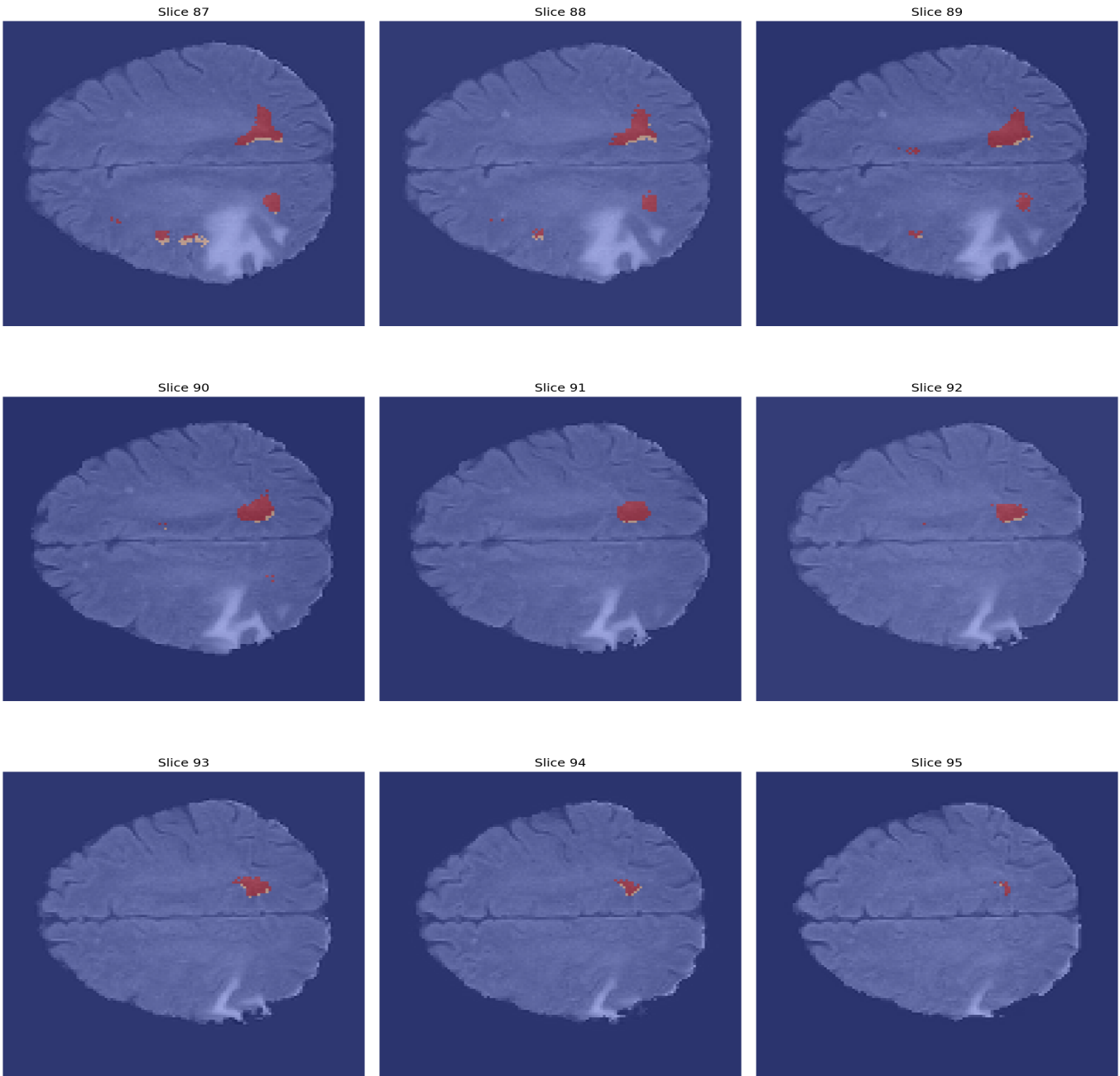

Tumor Analysis Report

