

MRI Report

Name: MD.Sifat Hossain

Age: 22

Voxel Dimensions: (1.0, 1.0, 1.0) mm

Voxel Volume: 1.00 mm³

Tumor Volumes States (in mm³):

Blank Space or No Tumor (BT): 2054655.00 mm³

Necrotic and Non-enhancing tumor core(NCR/NET): 406.00 mm³

Peritumoral edema(ED): 6432.00 mm³

Enhancing tumor (ET): 35659.00 mm³

Tumor Volumes State Percentages (of total tumor volume):

Necrotic and Non-enhancing tumor core(NCR/NET): 0.96 %

Peritumoral edema(ED): 15.14 %

Enhancing tumor (ET): 83.91 %

Total Tumor Volume (excluding Blank Space or No Tumor (BT)): 42497.00 mm³

Tumor Analysis Report

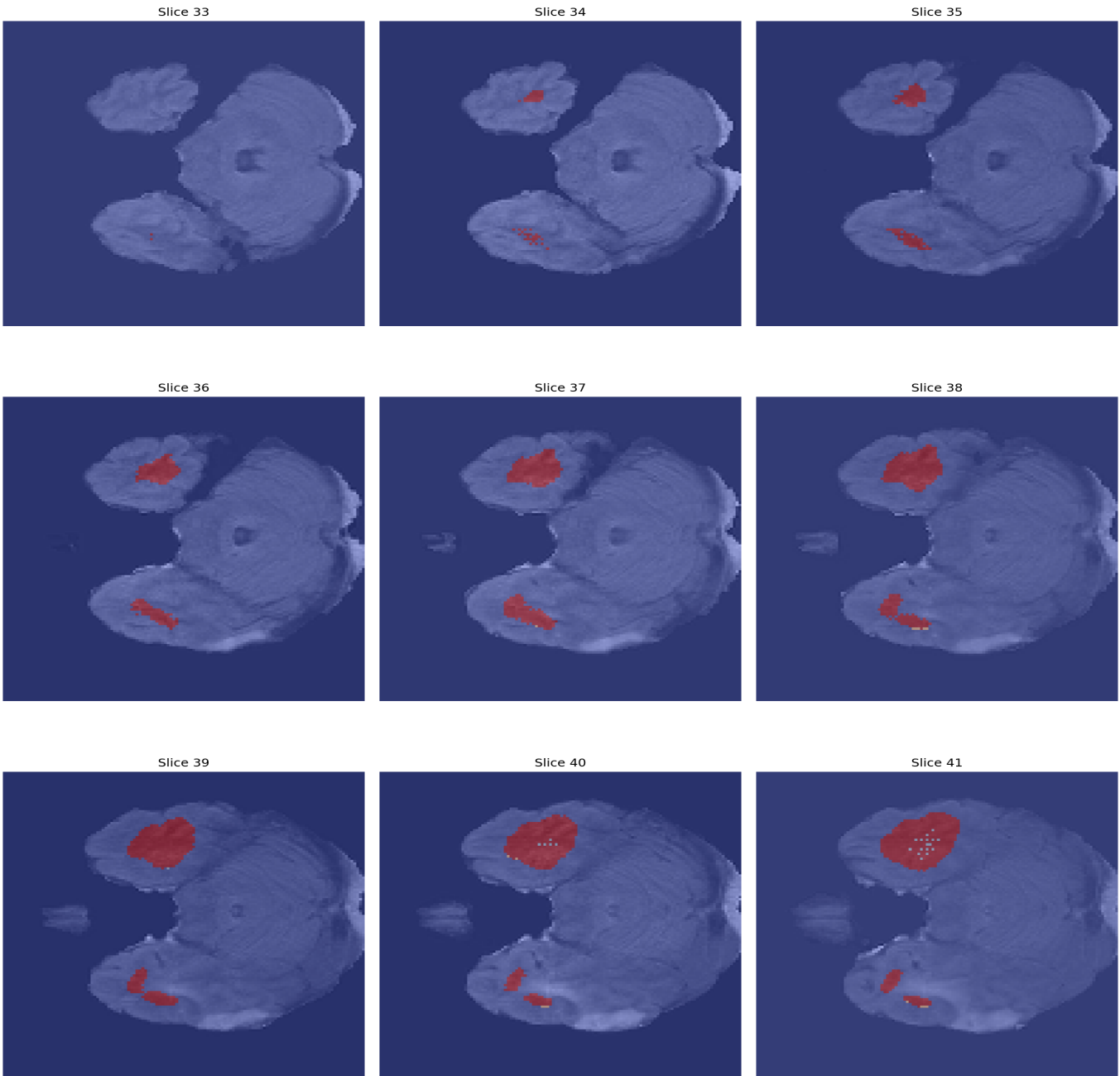

Tumor Analysis Report

Slice 42

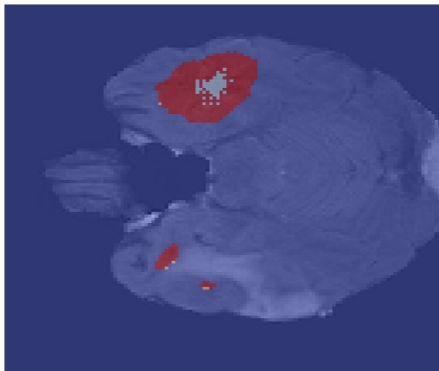

Slice 43

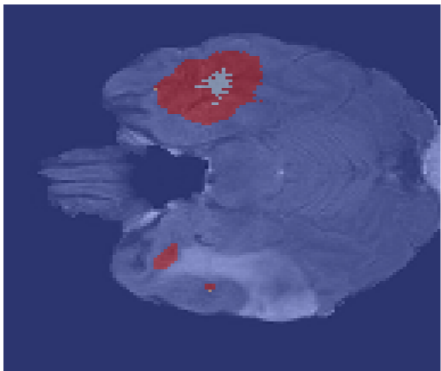

Slice 44

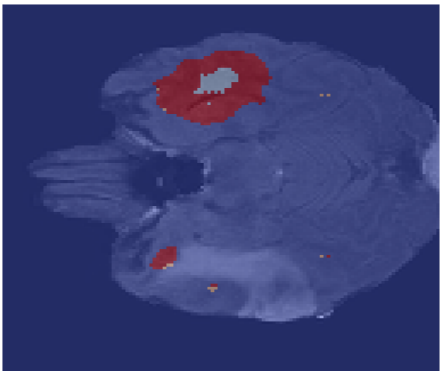

Slice 45

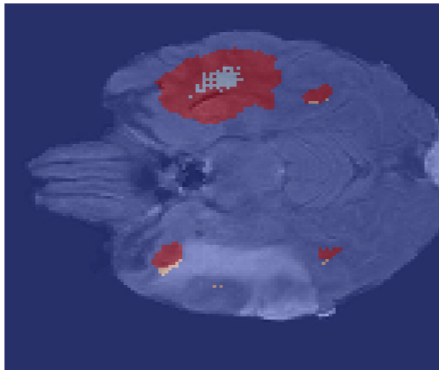

Slice 46

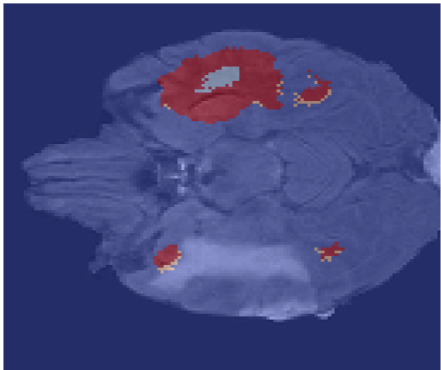

Slice 47

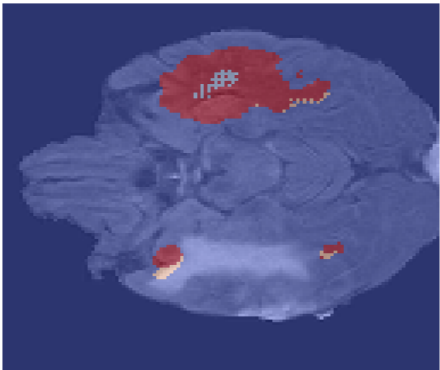

Slice 48

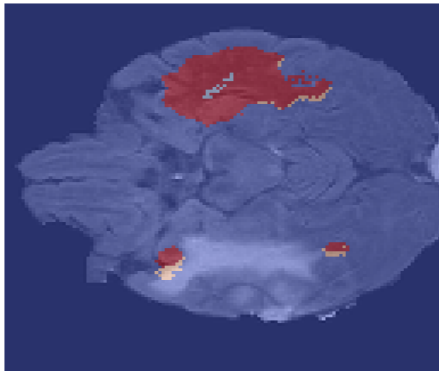

Slice 49

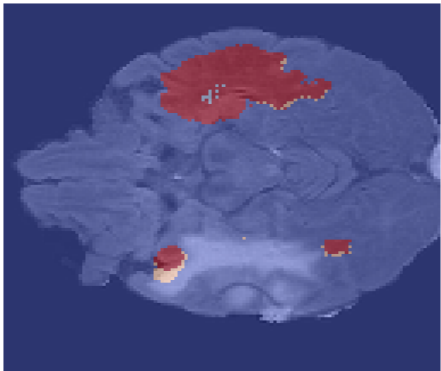

Slice 50

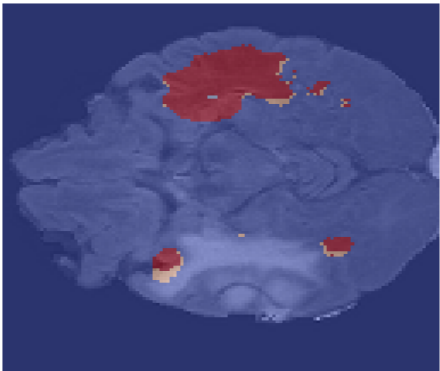

Tumor Analysis Report

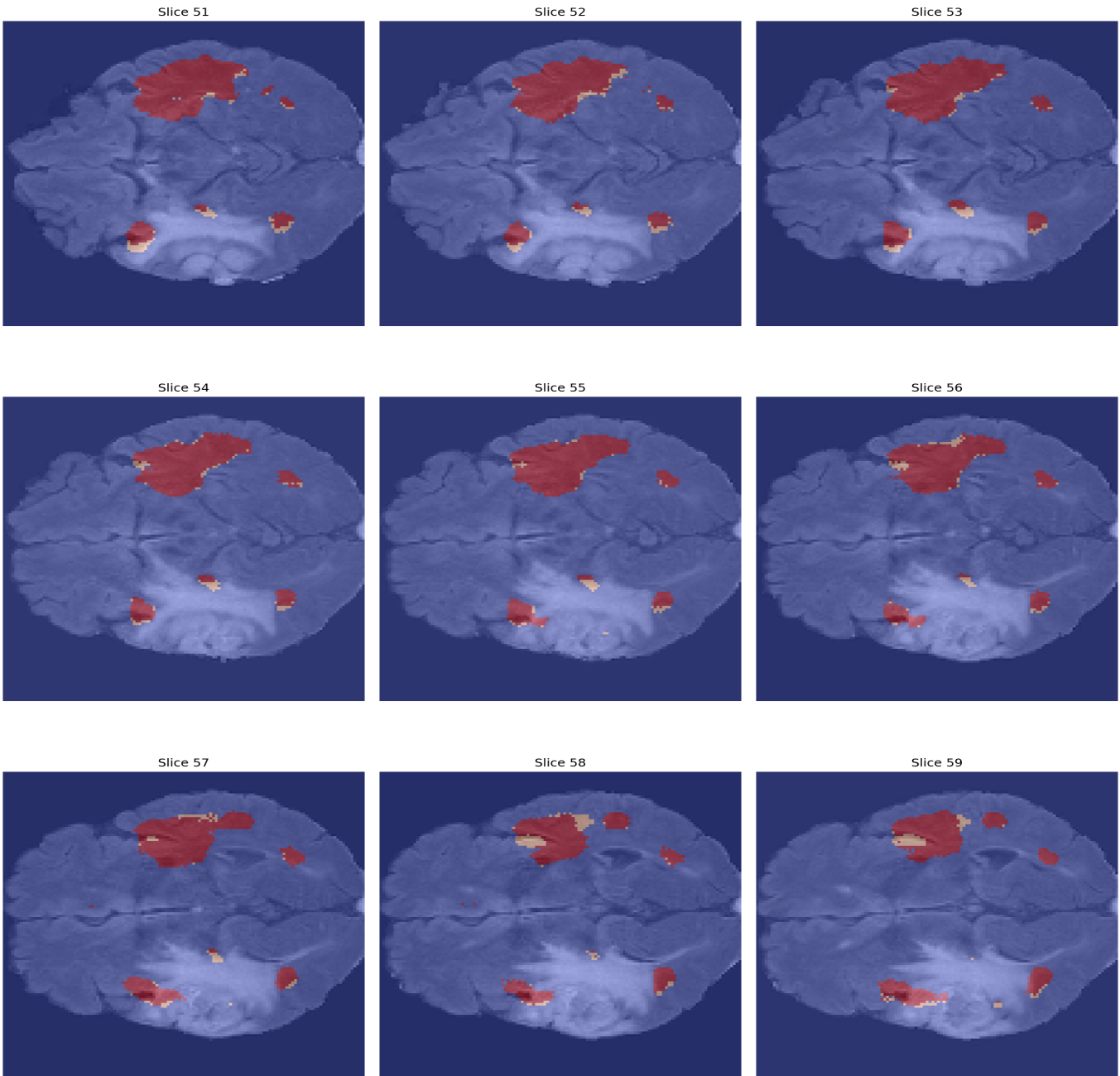

Tumor Analysis Report

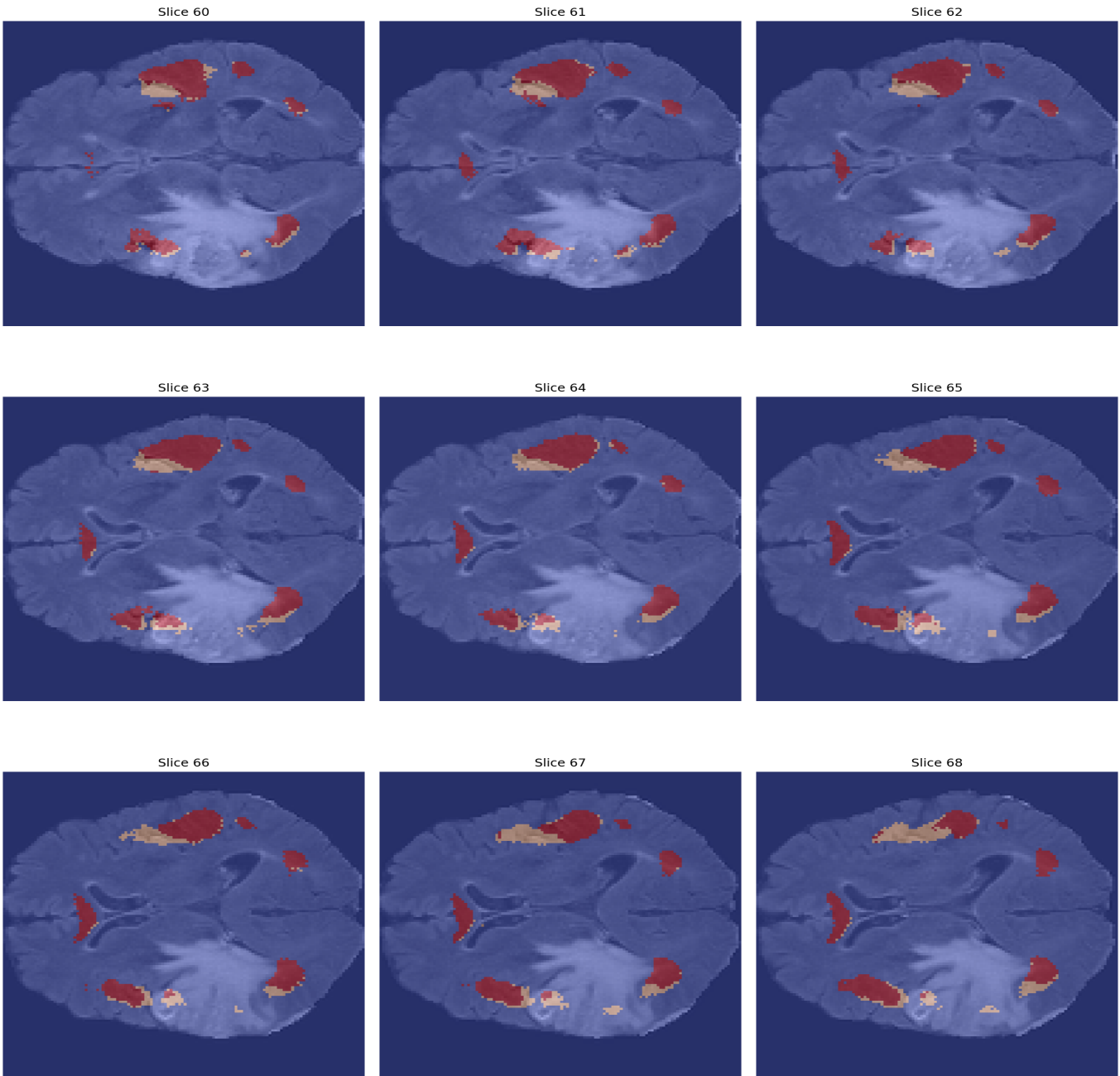

Tumor Analysis Report

Slice 69

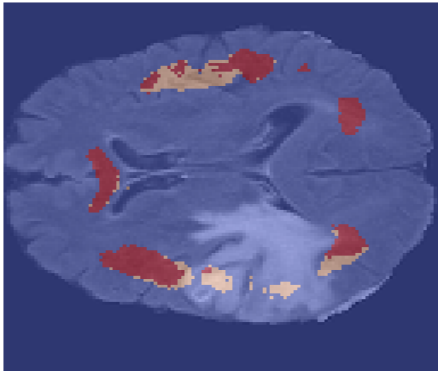

Slice 70

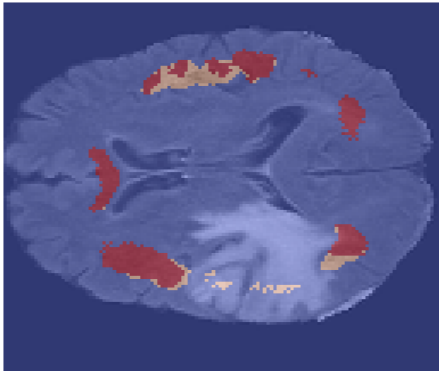

Slice 71

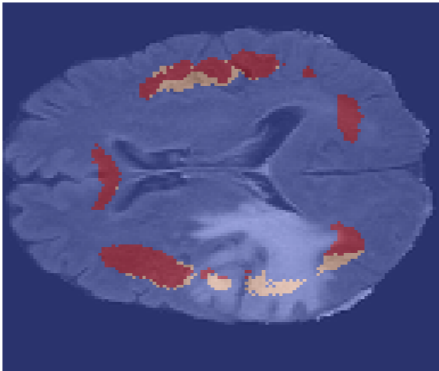

Slice 72

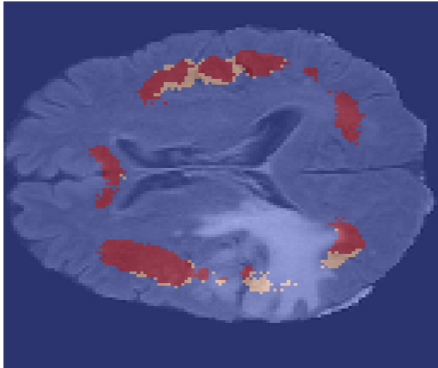

Slice 73

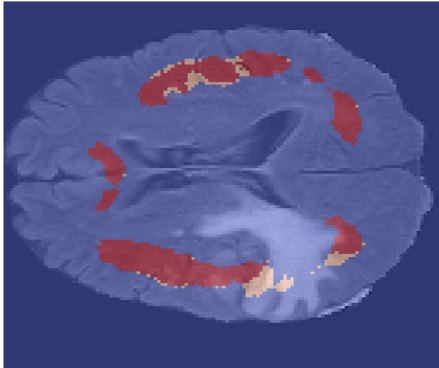

Slice 74

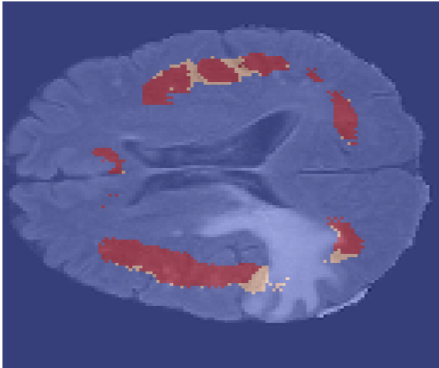

Slice 75

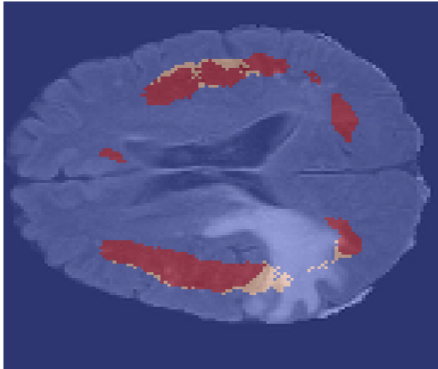

Slice 76

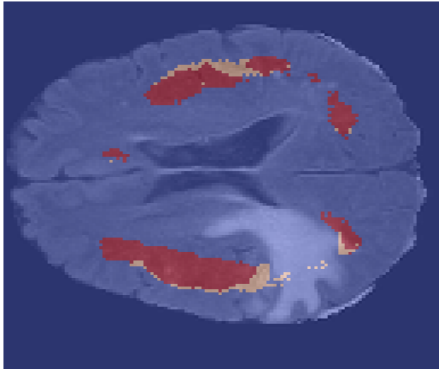

Slice 77

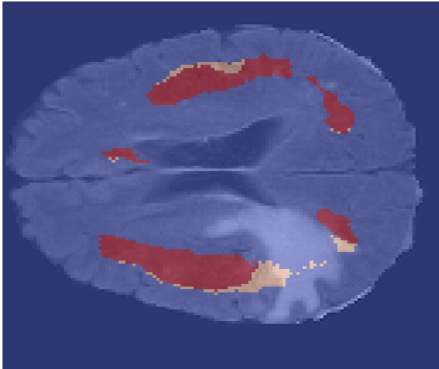

Tumor Analysis Report

Slice 78

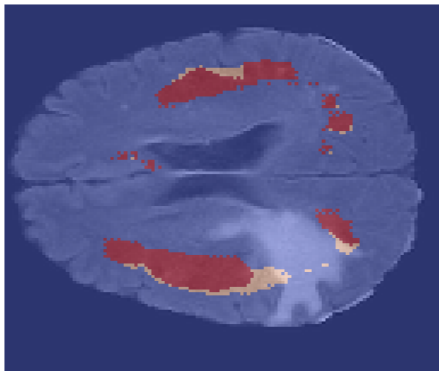

Slice 79

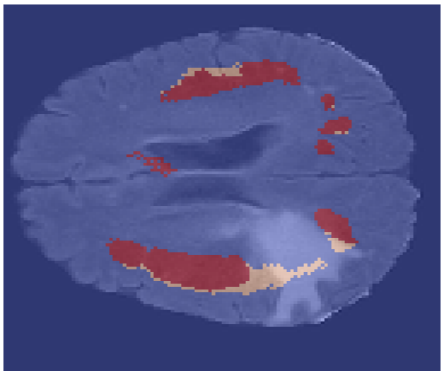

Slice 80

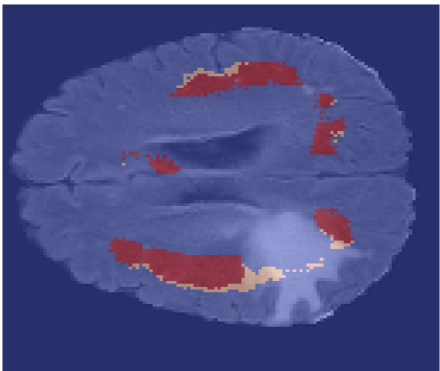

Slice 81

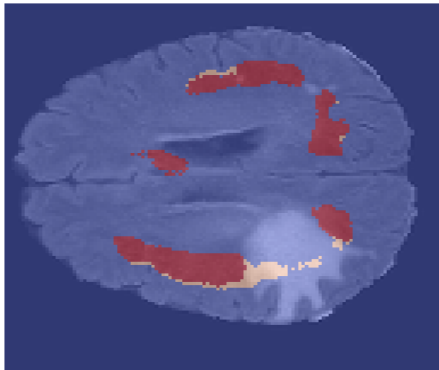

Slice 82

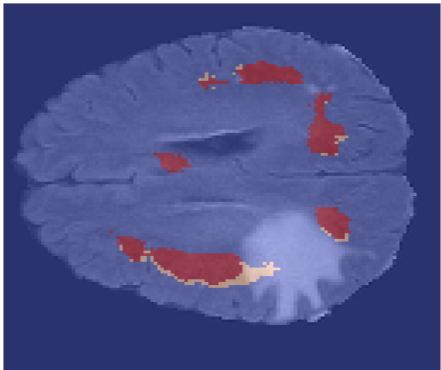

Slice 83

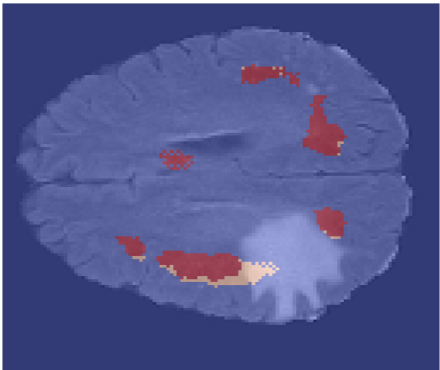

Slice 84

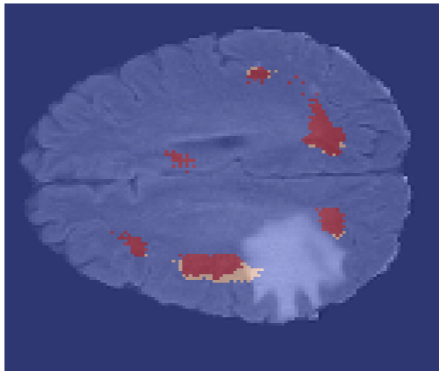

Slice 85

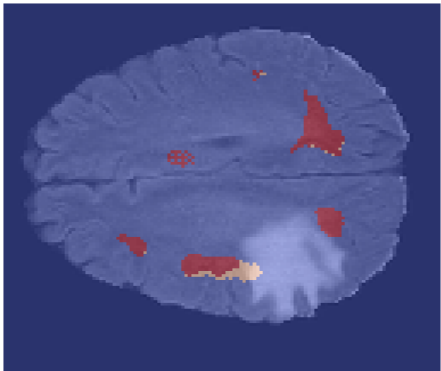

Slice 86

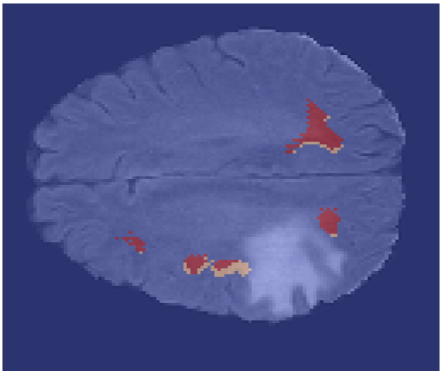

Tumor Analysis Report

Slice 87

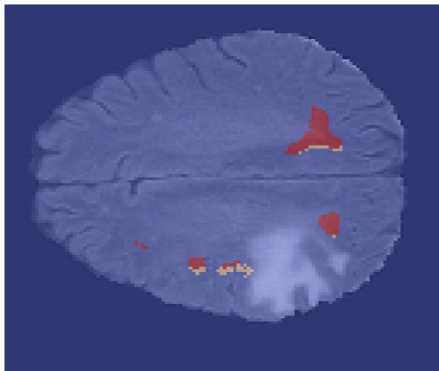

Slice 88

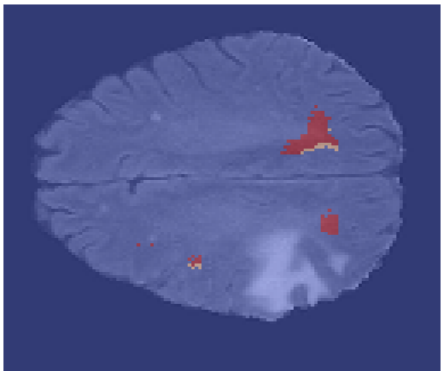

Slice 89

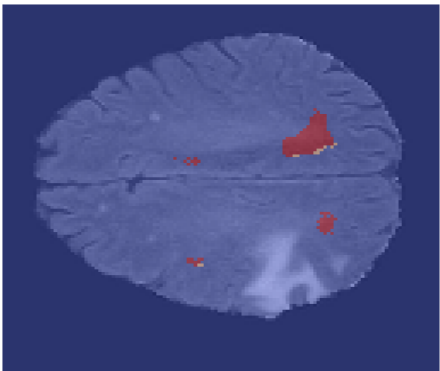

Slice 90

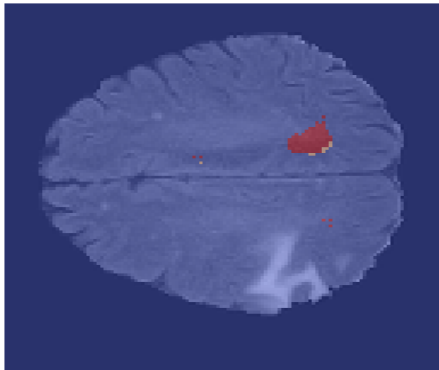

Slice 91

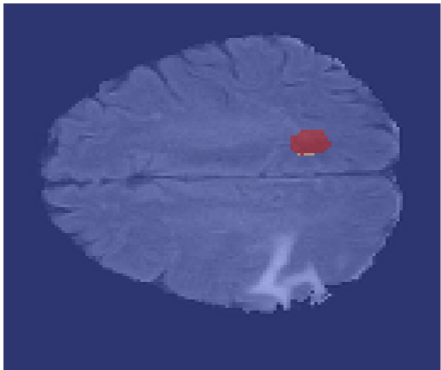

Slice 92

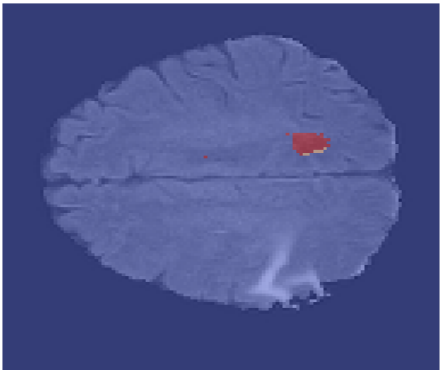

Slice 93

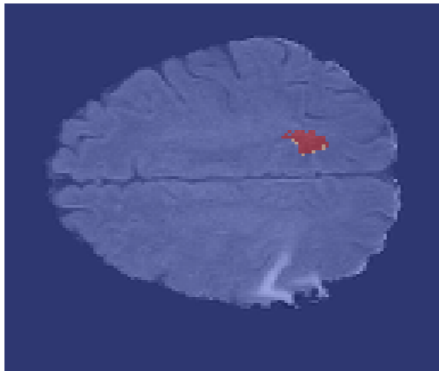

Slice 94

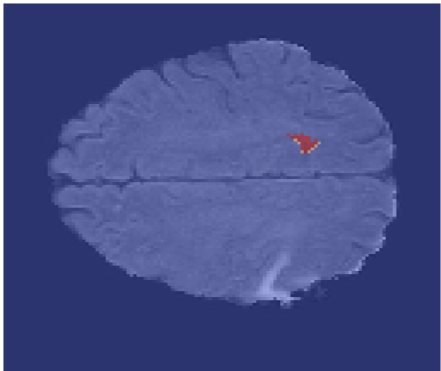

Slice 95

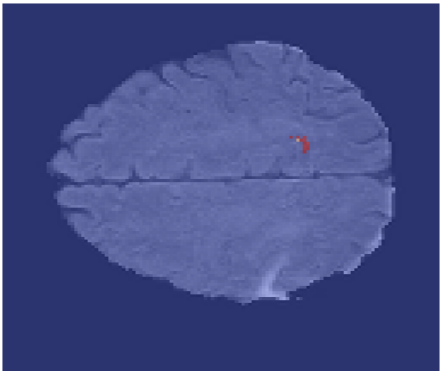

Tumor Analysis Report

