

Change in posterior values for X-Linked Hypohidrotic Ectodermal Dysplasia using HPO

Change in posterior

Prediction ● X-Linked Hypohidrotic Ectodermal Dysplasia ● Not X-Linked Hypohidrotic Ectodermal Dysplasia

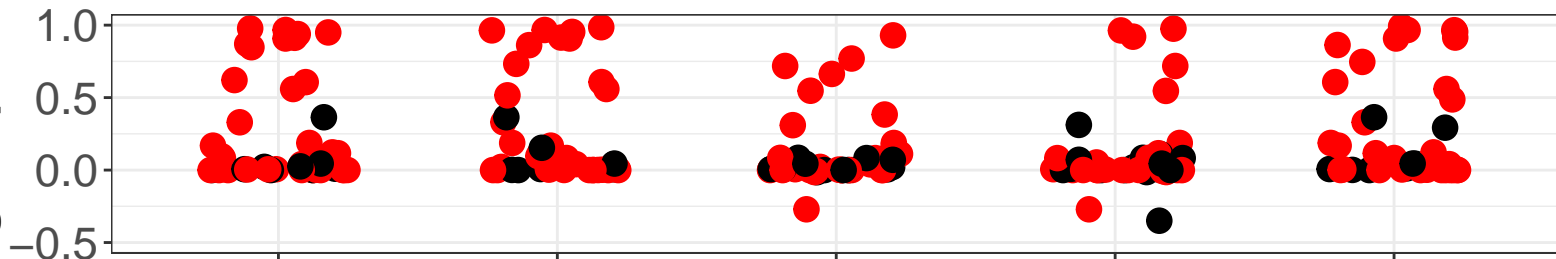

Depressed nasal ridge

Everted upper lip vermilion

Frontal bossing

Sparse hair

Type I diabetes mellitus

HPO term