**Transverse**

**Sagittal**

**Coronal**



 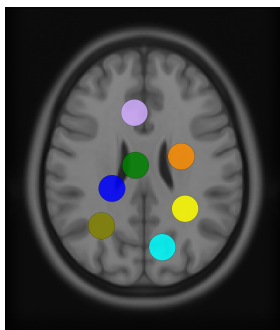 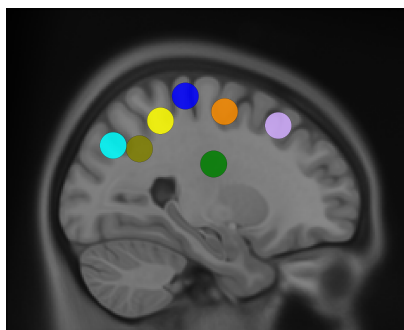 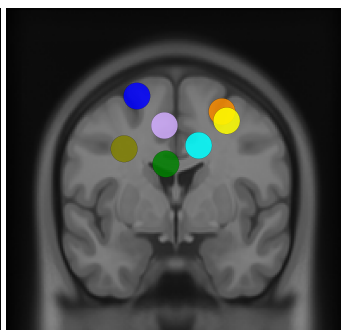 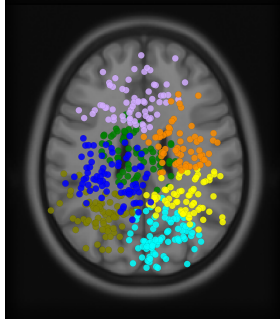 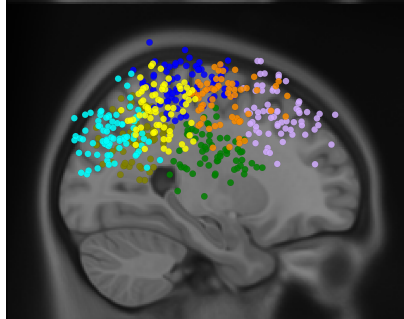 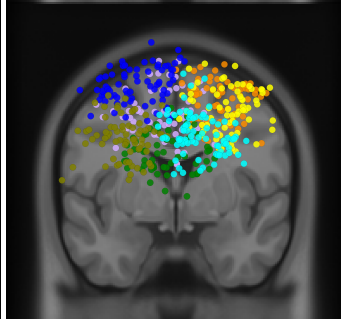  **Left  
Sensorimotor**

  **Precuneus**

  **Right Posterior  
Parietal**

  **Right  
Sensorimotor**

  **Left Posterior  
Parietal**

  **Mid Cingulate**

  **Left  
Supplemeantary  
Motor**