TP | mucinous_carcinoma | 100X
p(malignant)=0.999 | fold 1



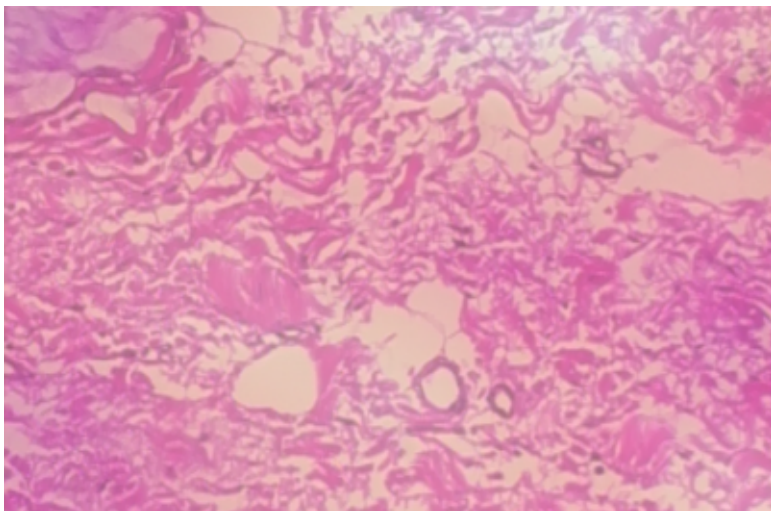

TP | ductal_carcinoma | 200X
p(malignant)=0.999 | fold 4



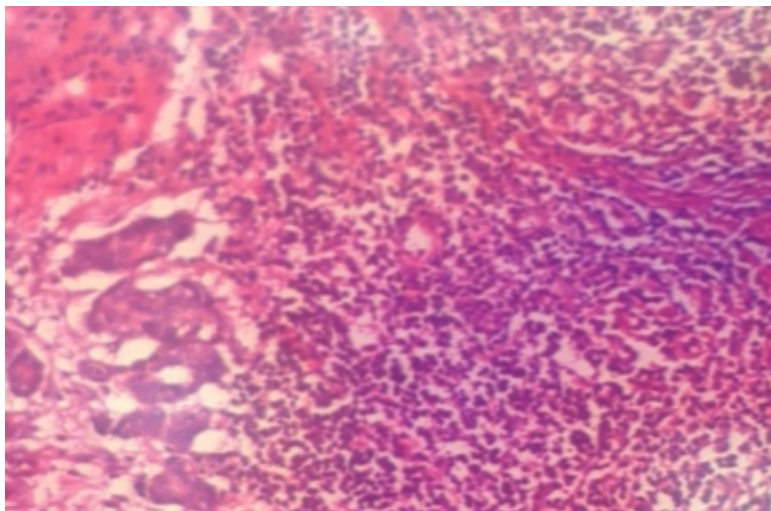

TP | ductal_carcinoma | 400X
p(malignant)=0.998 | fold 4



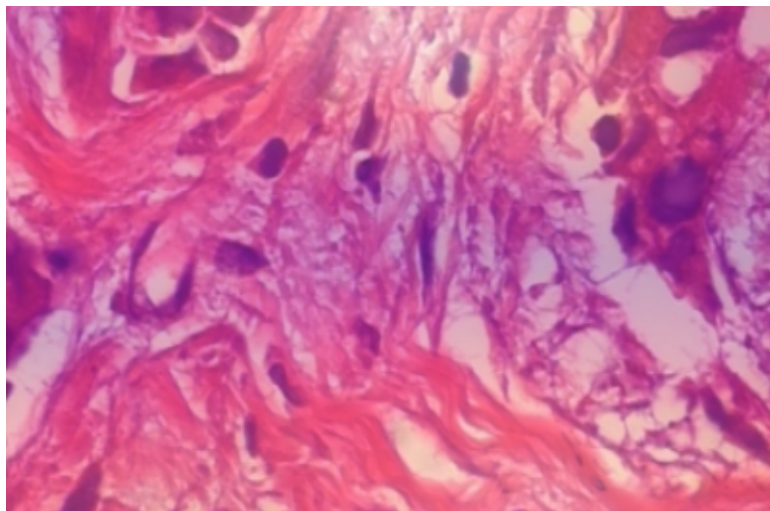

TP | ductal_carcinoma | 400X
p(malignant)=0.998 | fold 4



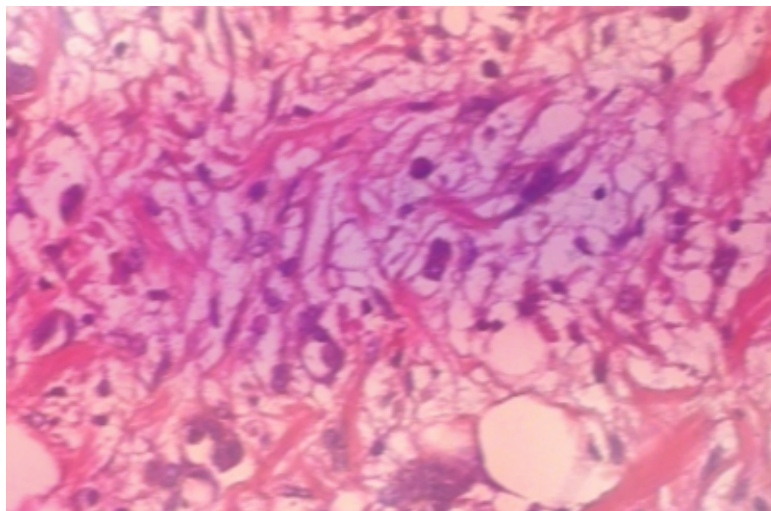

TN | tubular_adenoma | 100X
p(malignant)=0.001 | fold 1



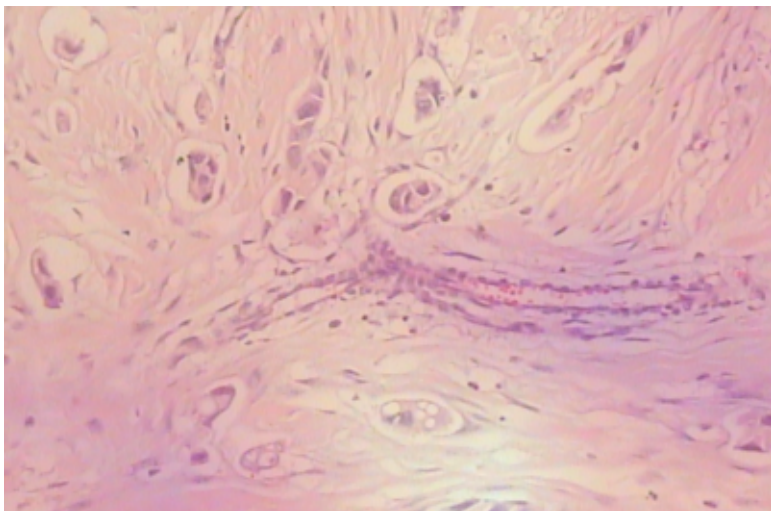

TN | tubular_adenoma | 400X
p(malignant)=0.001 | fold 1



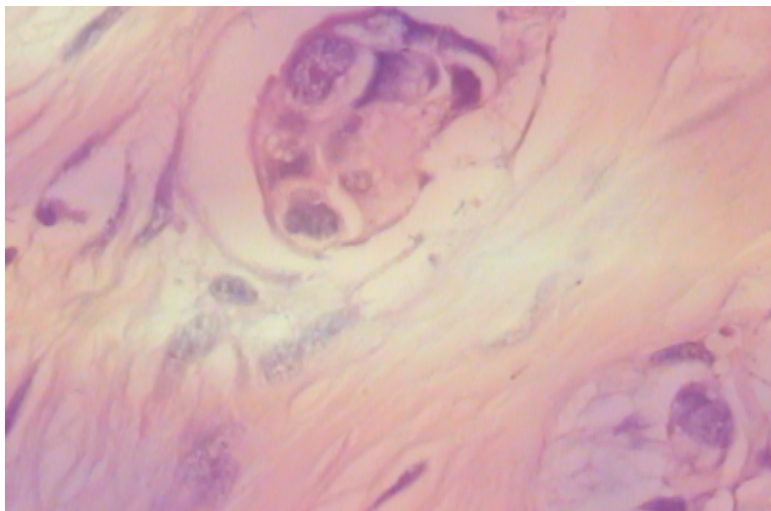

TN | fibroadenoma | 40X
p(malignant)=0.002 | fold 4



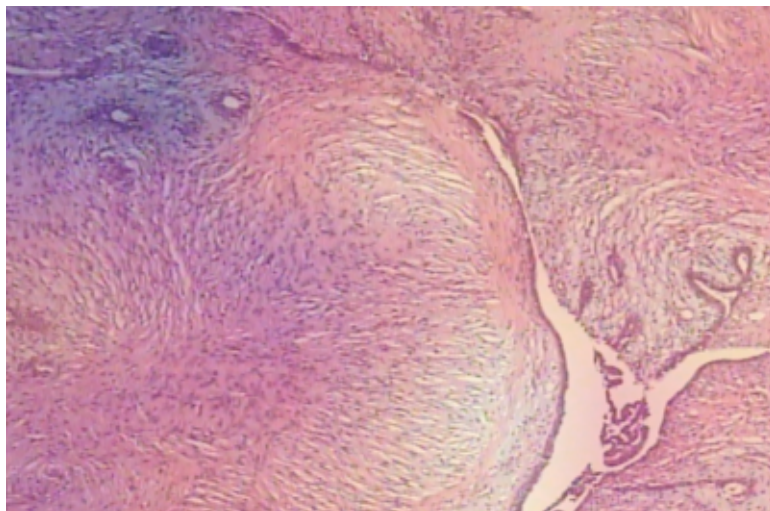

TN | tubular_adenoma | 100X
p(malignant)=0.002 | fold 1



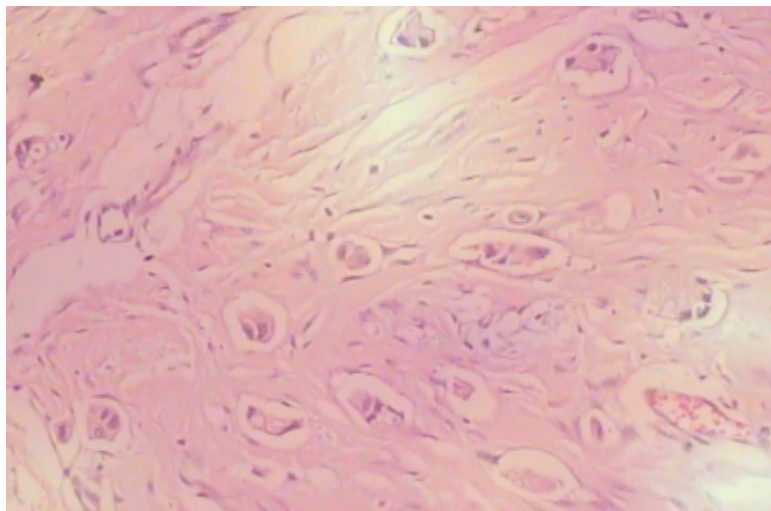

FP | phyllodes_tumor | 100X
p(malignant)=0.998 | fold 1



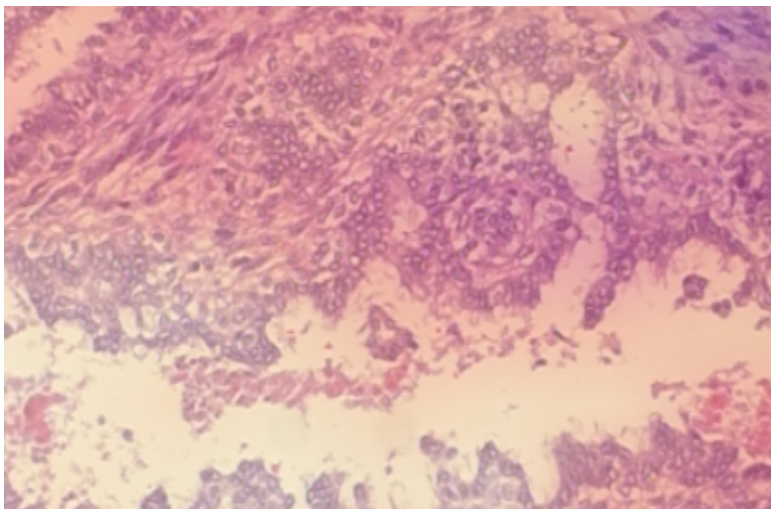

FP | phyllodes_tumor | 400X
p(malignant)=0.997 | fold 1



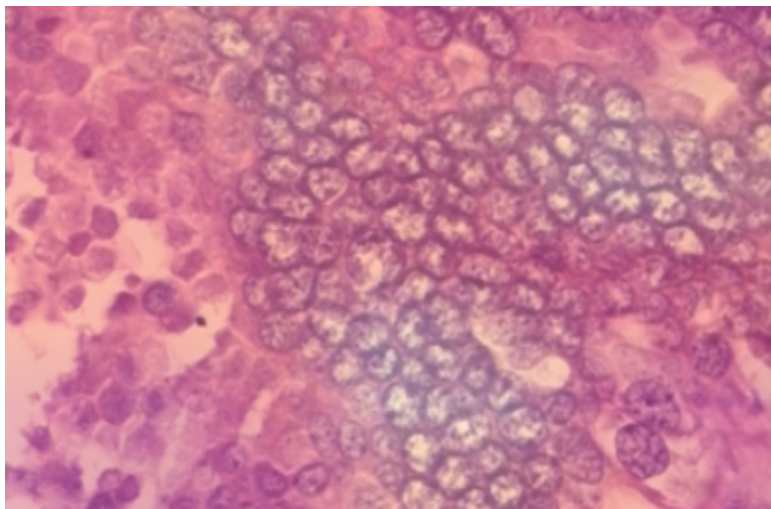

FP | phyllodes_tumor | 100X
p(malignant)=0.996 | fold 1



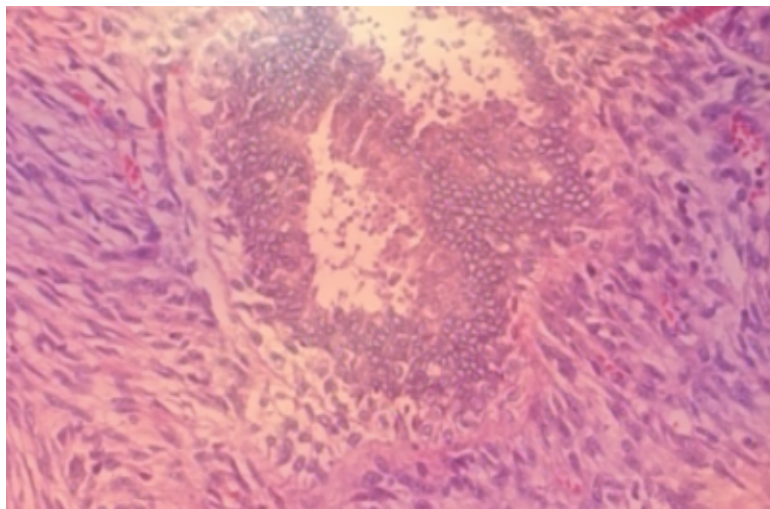

FP | phyllodes_tumor | 400X
p(malignant)=0.996 | fold 1



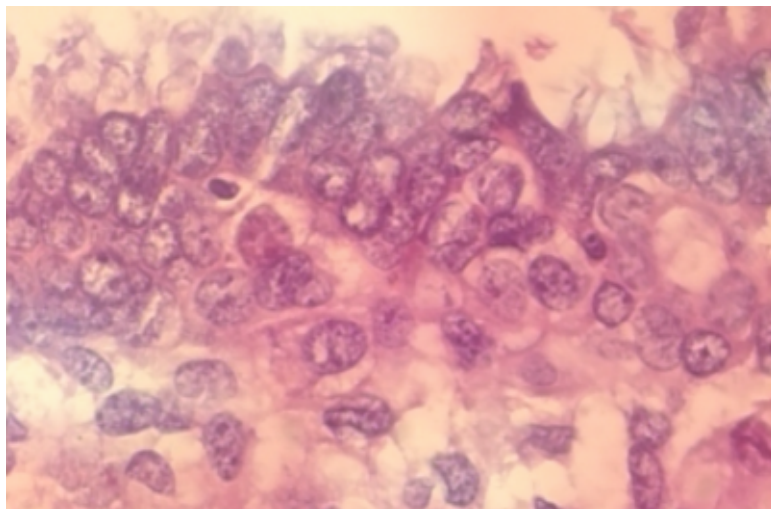

FN | mucinous_carcinoma | 200X
p(malignant)=0.003 | fold 1



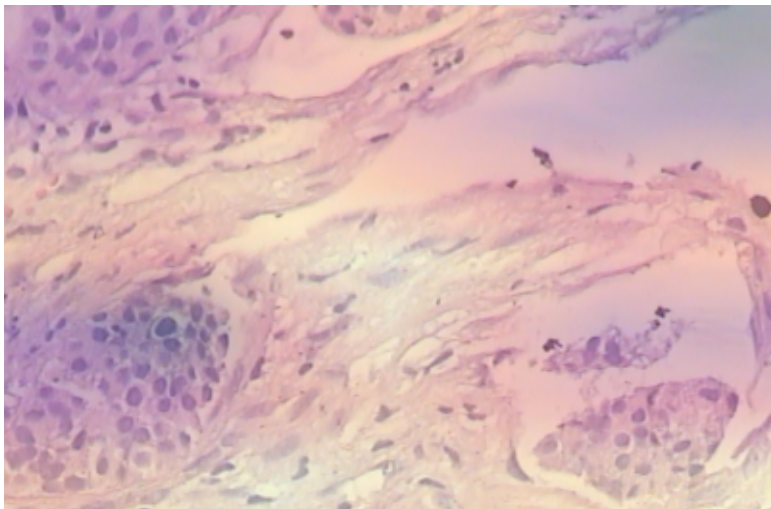

FN | papillary_carcinoma | 100X
p(malignant)=0.005 | fold 0



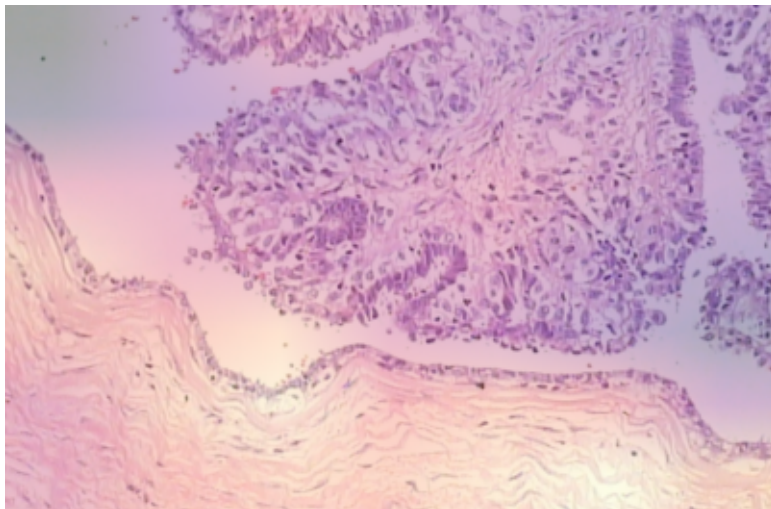

FN | mucinous_carcinoma | 200X
p(malignant)=0.008 | fold 1



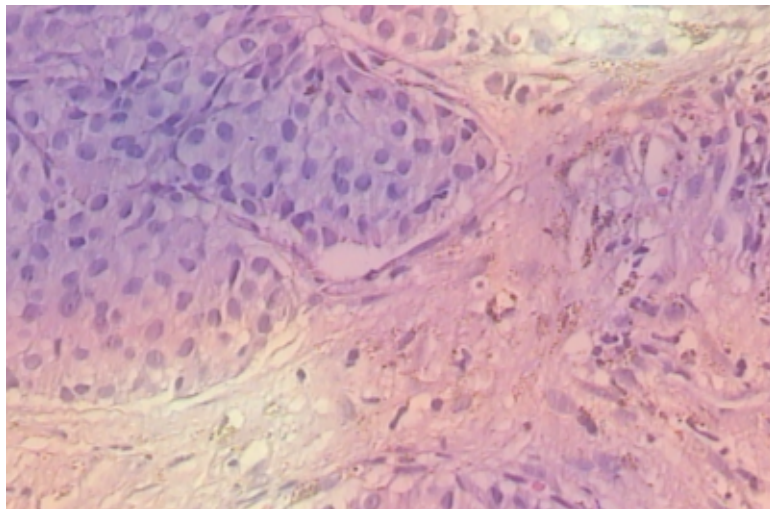

FN | mucinous_carcinoma | 400X
p(malignant)=0.008 | fold 1

