



Patient Detail:

Muhammaed Shaban

Age/Sex :

3 (Y) / M

Registration Location:

Zarghoon Road, Quetta

Registration Date:

22-Jun-2026 12:32

Reference:

Special Favour Rashid Ahmec

Consultant:

Self

Patient Number:

911001-26-19885751

Case Number:

179913-22-06



Note : , , ,

Department of Hematology

Collection DateTime: 22-Jun-2026 12:32

Reporting DateTime: 22-Jun-2026 15:46

Blood C/E (Complete, CBC)

Test	Reference Value	Unit	179913-22-06 22 Jun 2026 12:32
Hb	11.5 - 14.5	g/dl	10.3
Total RBC	4 - 5.3	x10 ¹² /l	5.1
HCT	33 - 43	%	35
MCV	76 - 90	fl	69
MCH	25 - 31	pg	20
MCHC	30 - 35	g/dl	29
RDW CV %	11.5 - 14.5	%	15
Platelet Count	150 - 400	x10 ⁹ /l	414
MPV fl	7 - 11	fl	9.5
WBC Count (TLC)	4 - 12	x10 ⁹ /l	7.9
Neutrophils	13.0 - 50.0	%	45.1
Lymphocytes	46.0 - 55.0	%	45.8
Monocytes	Less Than 5.0	%	6.6
Eosinophils	Less Than 3.0	%	2.0
Basophils	Less Than 1.0	%	0.5
Abs. Neutrophils	2.00 - 7.00	x10 ⁹ /l	3.54
Abs. Lymphocytes	1.00 - 3.00	x10 ⁹ /l	3.60
Abs. Monocytes	0.20 - 1.00	x10 ⁹ /l	0.52
Abs. Eosinophils	0.02 - 0.50	x10 ⁹ /l	0.16
Abs. Basophils	0.02 - 0.10	x10 ⁹ /l	0.04

Peripheral Smear:

RBC Morphology:

Anisocytosis, poikilocytosis, elliptical cells, tear drop cells, target cells, hypochromia and microcytosis.
? Iron deficiency

WBC Morphology:

Normal count with normal morphology, no atypical or abnormal cells seen.

Platelet Morphology:

Platelets are increased on the peripheral film.

Clinical Correlation is advised.

Dr. N. A. Malik MBBS (Pb) , M. Phil. Consultant Haematologist	Dr. Ayisha Imran MBBS , FCPS Consultant Haematologist	Dr. M. Dilawar Khan MBBS ,MCPS ,FCPS. Consultant Chemical Pathologist	Dr. Omar Chughtai MBBS ,MD, FCAP Diplomate American Board of Anatomic and Clinical Pathology Consultant Pathologist	Dr. A . S. Chughtai MBBS , MIAC , M.Phil., FCPS , FRC PathConsultant Pathologist
---	---	---	---	--



Patient Detail:

Muhammaed Shaban

Age/Sex :

3 (Y) / M

Registration Location:

Zarghoon Road, Quetta

Registration Date:

22-Jun-2026 12:32

Reference:

Special Favour Rashid Ahmec

Consultant:

Self

Patient Number:

911001-26-19885751

Case Number:

179913-22-06



Note : , , ,

Department Of Microbiology

Stool Analysis

Collection DateTime:

22-Jun-2026 12:34

Reporting DateTime:

22-Jun-2026 15:45

Physical Examination

Parameter Name	Result	Parameter Name	Result
Color	Brown	Adult Worm/Segment	Nil
Odour	Fecal	Mucus	Nil
Consistency	Soft	Frank Blood	Nil

Chemical Examination

Parameter Name	Result
Occult Blood	Negative

Microscopic Examination

Parameter Name	Result	Unit	Parameter Name	Result
Pus Cells	Rare	/LPF	Protozoa Cyst/Ova	Nil
Red Blood Cells	Nil	/LPF		

Note:

Fecal leukocyte examination should not be used to establish the cause of acute infectious diarrhea. Fecal leukocyte examination may be used to differentiate inflammatory diarrhea from secretory diarrhea, but performs poorly to establish the infectious cause of diarrhea, especially among inpatients.

Reference: IDSA Guidelines for the Diagnosis and Management of Infectious Diarrhea.

Electronically verified report. No signature required. Lab reports should be interpreted by a physician in correlation with clinical and radiologic findings.
Free Doctor Consultation Dial:03111456789

Dr. Qamar Sultana
MBBS , M.Phil.
Consultant Microbiologist

Dr. Sadaf Munir
MBBS, M.Phil, FCPS
Consultant Microbiologist

Prof. Waheed Uz Zaman Tariq
MBBS, Ph.D, DpBact , MCPS,
FCPS, FRC Path., FRCPEConsultant
Virologist

Dr. Omar Chughtai
MBBS ,MD, FCAP
Diplomate American Board of Anatomic
and Clinical Pathology

Dr. A . S. Chughtai
MBBS , MIAC , M.Phil.,
FCPS , FRC PathConsultant Pathologist



CHUGHTAI LAB
ONE NATION - ONE LAB



Patient Detail:

Muhammaed Shaban

Age/Sex :

3 (Y) / M

Registration Location:

Zarghoon Road, Quetta

Registration Date:

22-Jun-2026 12:32

Reference:

Special Favour Rashid Ahmec

Consultant:

Self

Patient Number:

911001-26-19885751

Case Number:

179913-22-06



Note : , , ,

Department of Chemical Pathology

Collection DateTime: 22-Jun-2026 12:32

Reporting DateTime: 24-Jun-2026 21:31

Stool for Helicobacter Pylori Antigen



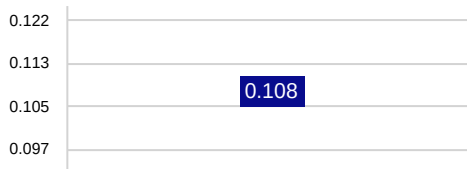

0.108
Negative

(179913-22-06)
22/06/2026

■ Negative (<0.9) ■ Equivocal (0.9 - 1.1) ■ Positive (>1.1)

Methodology: Chemiluminescence Immunoassay Technique (CMIA)

Electronically verified report. No signature required. Lab reports should be interpreted by a physician in correlation with clinical and radiologic findings.
Free Doctor Consultation Dial:03111456789

Dr. Tayyaba Rashid
Consultant Chemical Pathologist

Dr. M. Dilawar Khan
Consultant Chemical Pathologist

Dr. N. A. Malik
MBBS (Pb) , M. Phil.
Consultant Haematologist

Dr. Ayisha Imran
MBBS , FCPS
Consultant Haematologist

Dr. M. Dilawar Khan
MBBS ,MCPS ,FCPS.
Consultant Chemical Pathologist

Dr. Omar Chughtai
MBBS ,MD, FCAP
Diplomate American Board of Anatomic
and Clinical Pathology Consultant
Pathologist

Dr. A . S. Chughtai
MBBS , MIAC , M.Phil.,
FCPS , FRC PathConsultant Pathologist