A

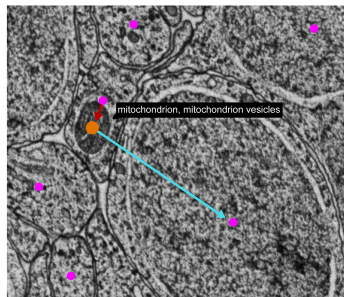

B

monadic synapse

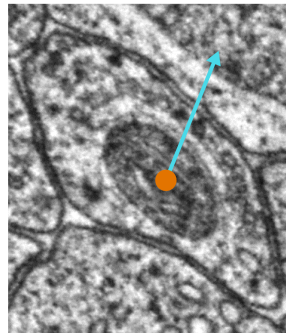

polyadic (dyadic) synapse

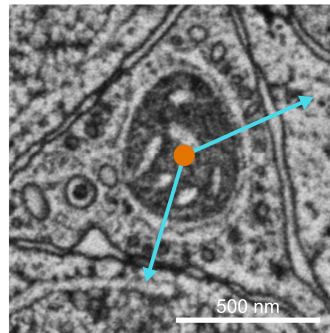

C

ANN Q1-4



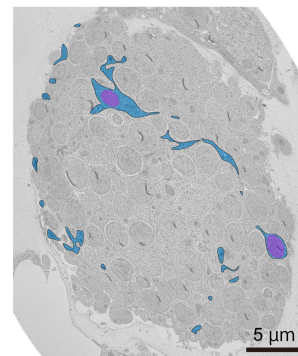

ANN Q1Q2



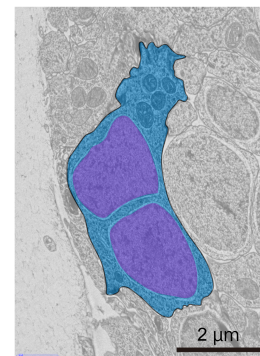

D

subepithelial nerve net (SNN)

aboral view

Q1

Q2



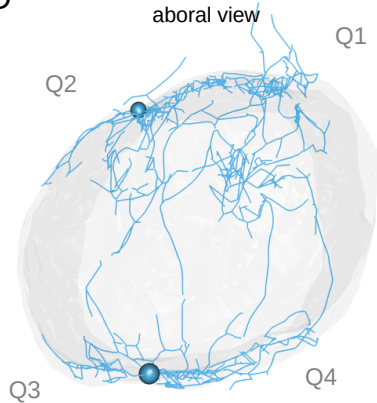

Q3

Q4

sagittal plane

lateral view

tentacular plane

A

O

25 μm

E

SNN



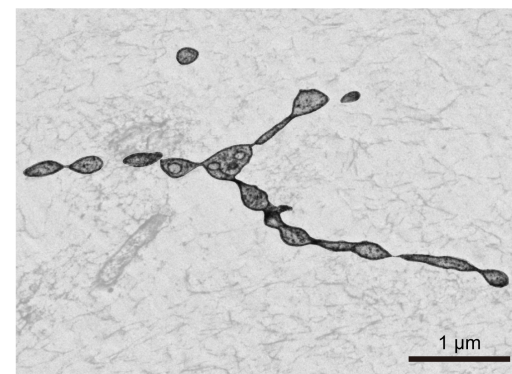

F

SNN

ANN Q1-4

ANN Q1Q2

ANN Q3Q4



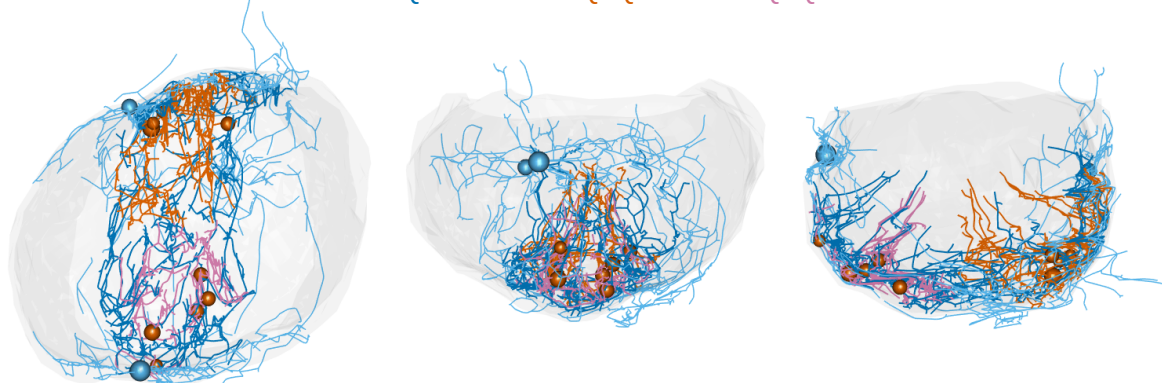

G

ANN

