A

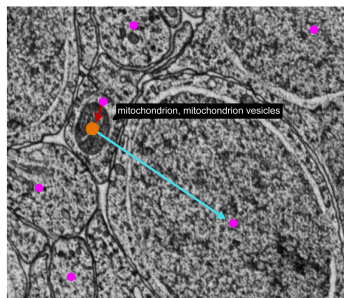

B

monadic synapse

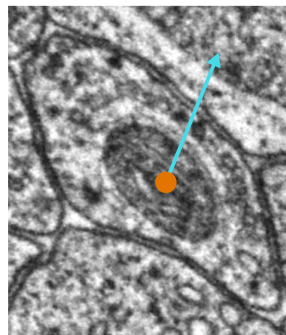

polyadic (dyadic) synapse

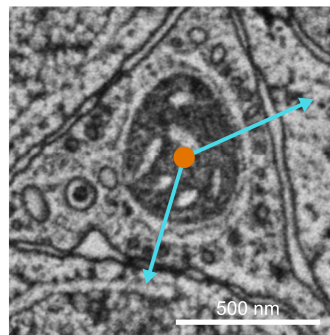

C

ANN Q1-4



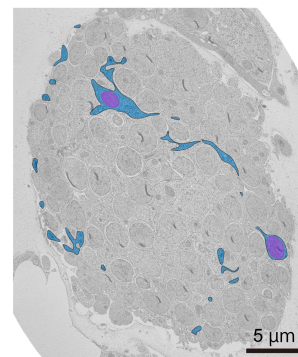

ANN Q1Q2



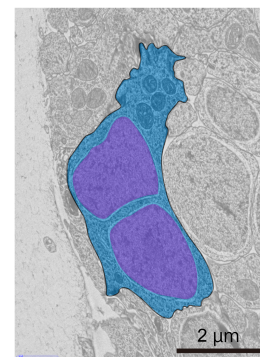

D

subepithelial nerve net (SNN)

aboral view

Q1

Q2



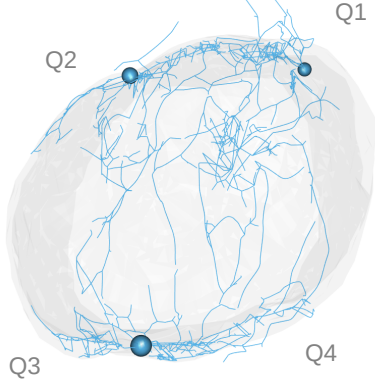

Q3

Q4

sagittal plane

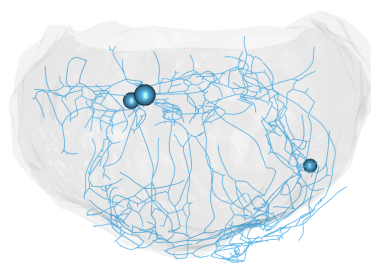

lateral view

A

O

tentacular plane



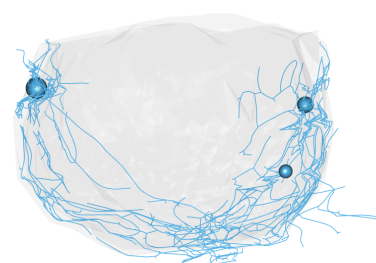

E

SNN



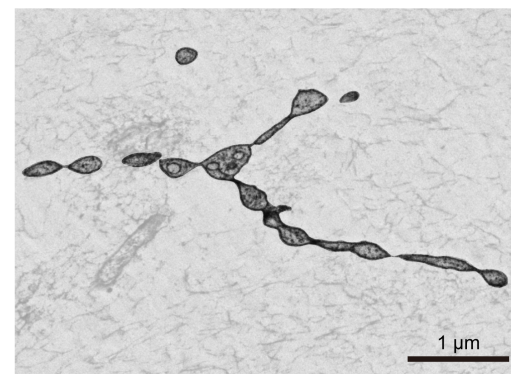

F

SNN

ANN Q1-4

ANN Q1Q2

ANN Q3Q4



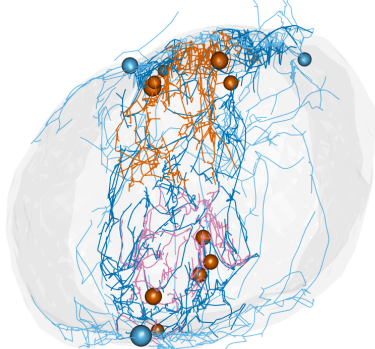

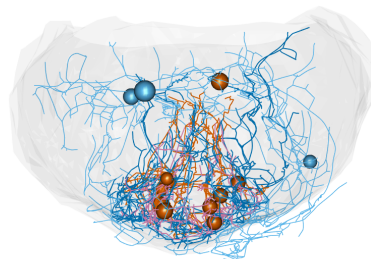

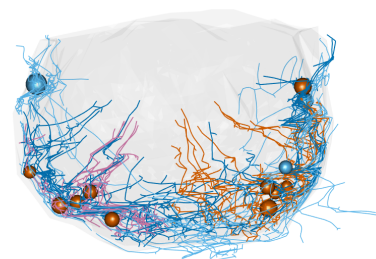

G

ANN

