

**Original CT**

**Visual Enhancement**

**Original CT**

**Visual Enhancement**

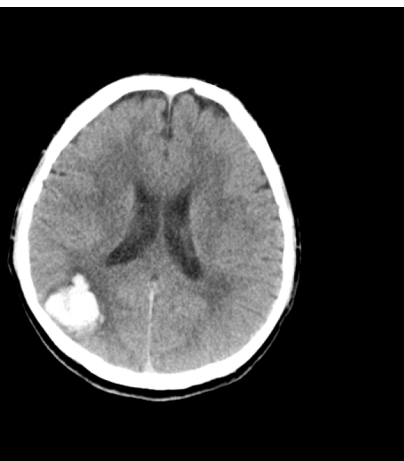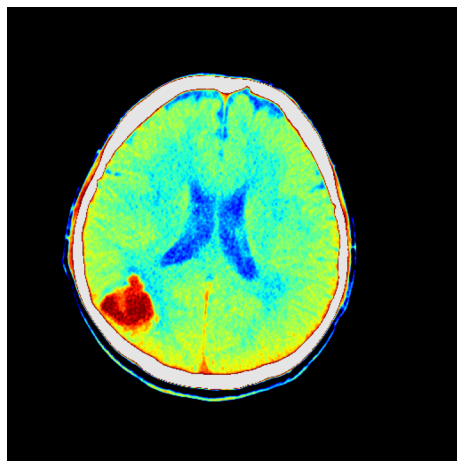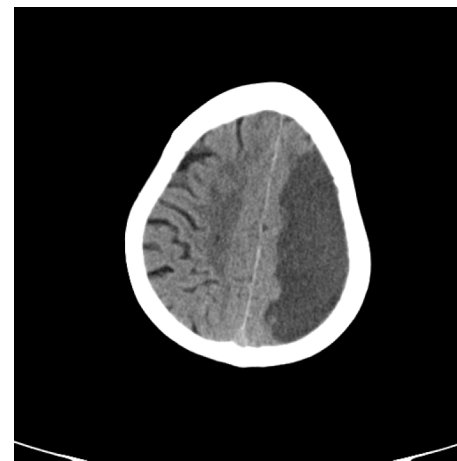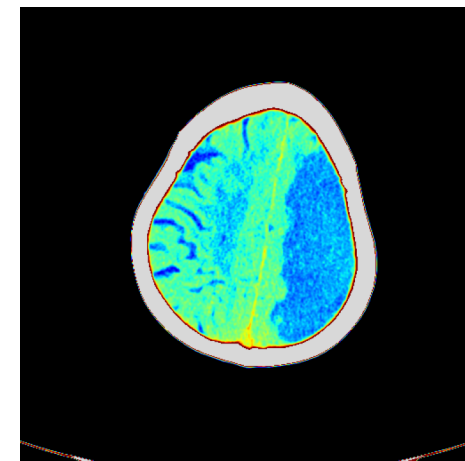

(a) Acute Intracerebral Hemorrhage

(b) Acute Massive Cerebral Infarction

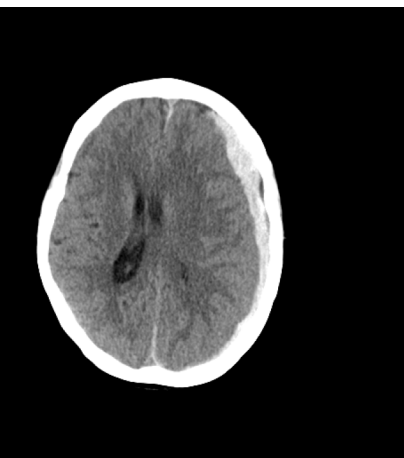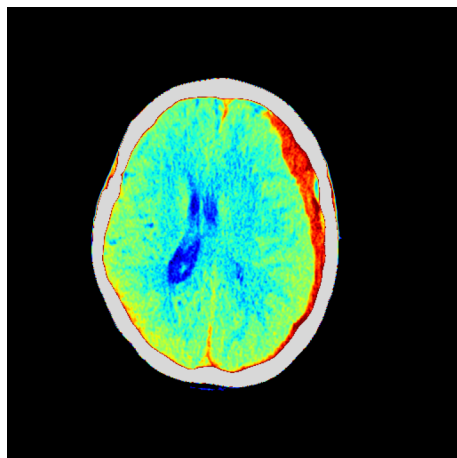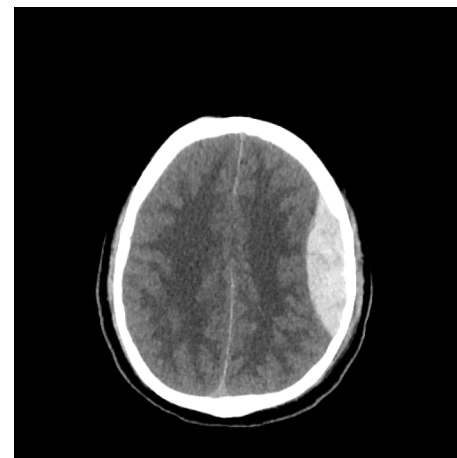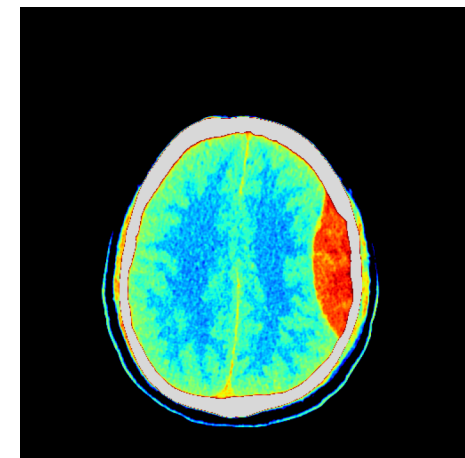

(c) Acute Subdural Hemorrhage

(d) Acute Epidural Hemorrhage

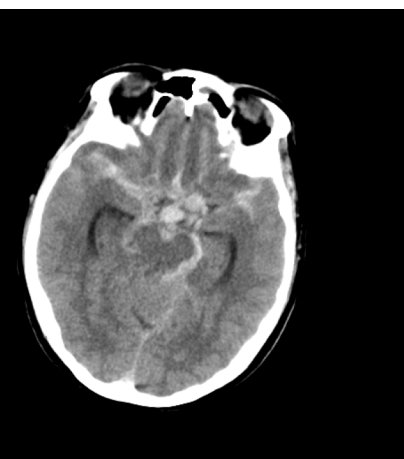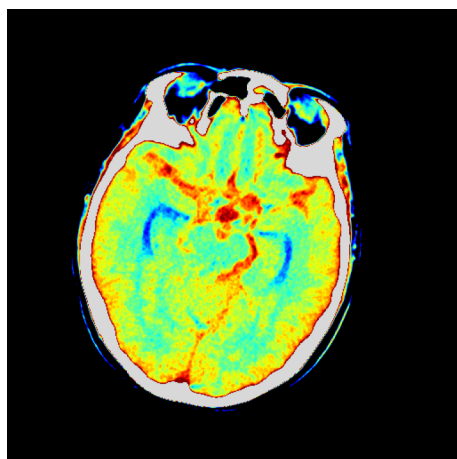

(e) Diffuse Subarachnoid Hemorrhage

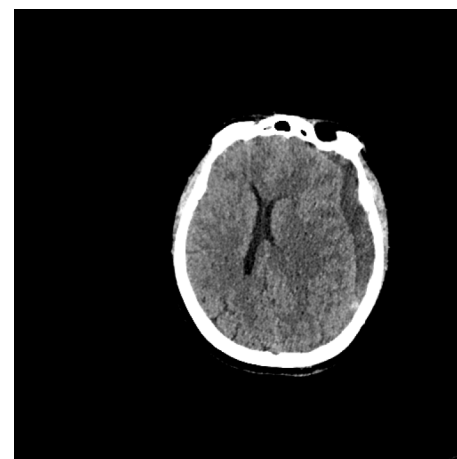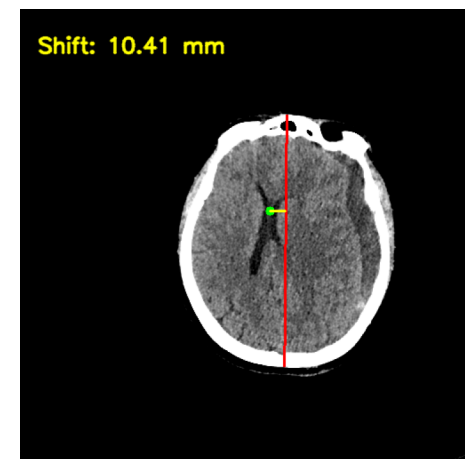

(f) Brain Herniation