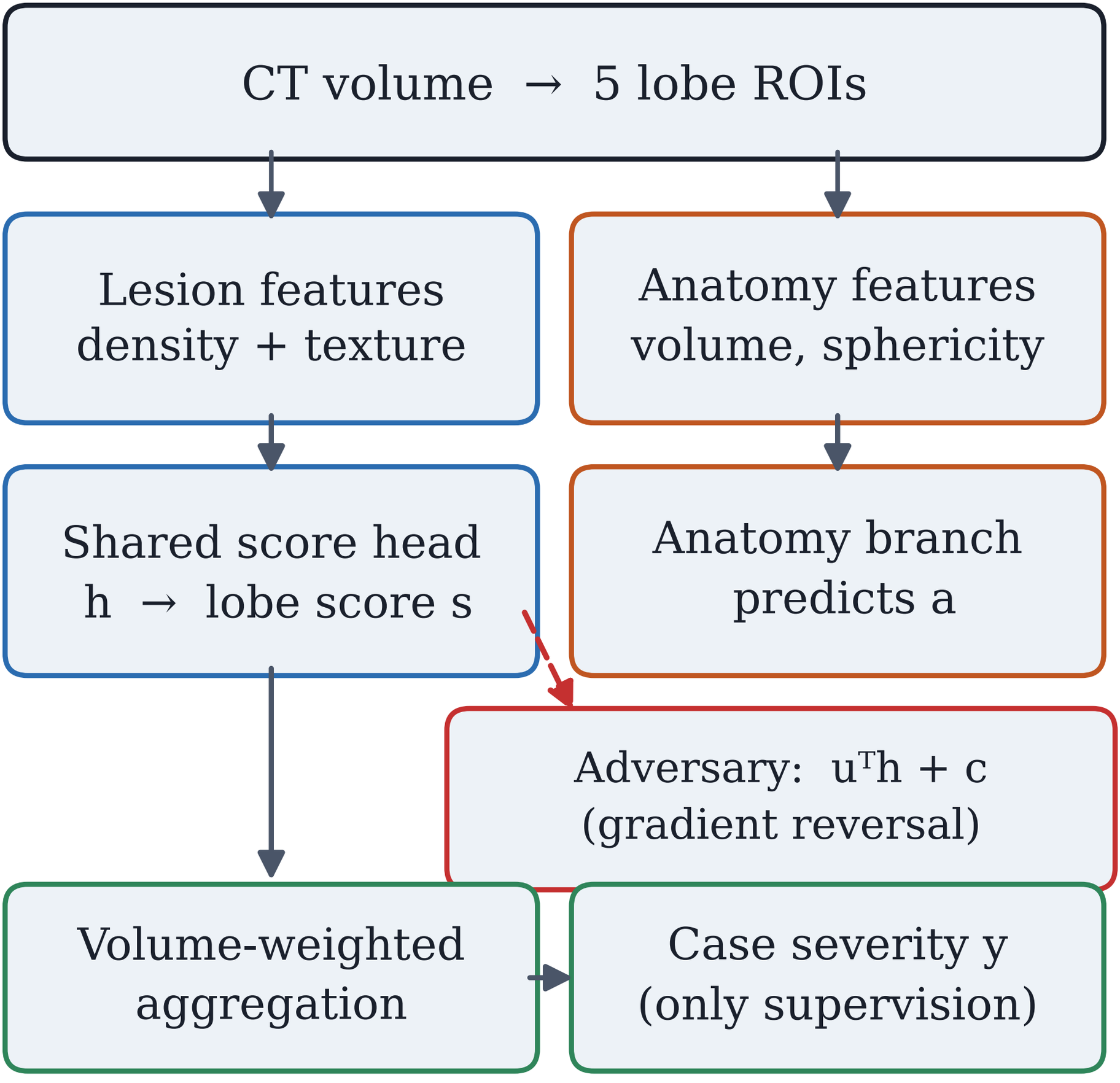
CT volume → 5 lobe ROIs
Lesion features
density + texture
Anatomy features
volume, sphericity
Shared score head
h → lobe score s
Anatomy branch
predicts a
Adversary: $u^T h + c$
(gradient reversal)
Volume-weighted
aggregation
Case severity y
(only supervision)