Paciente OAS2_0087

30/10/2026 18:12

Datos clínicos - OAS2_0087

Sujeto: OAS2_0087
Grupo: Demented
Sexo: F   Mano dominante: R
Educación (años): 17   SES: 1.0
Cantidad de visitas: 2

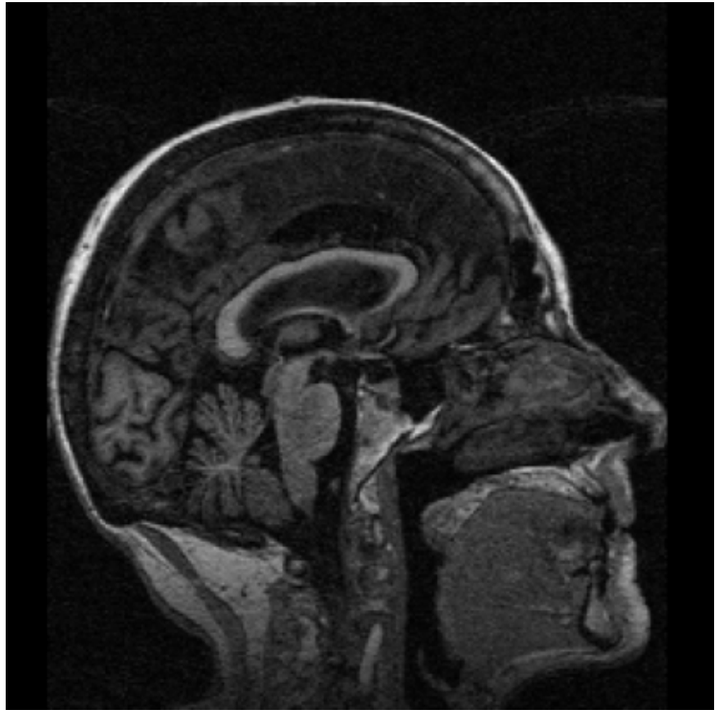
	MRI ID	Visit	MR Delay	Age	MMSE	CDR	eTIV	nWBV	ASF
OAS2_0087_MR1	1	0	96	26.0	1.0	1464.910000	0.682722	1.198030
OAS2_0087_MR2	2	754	98	21.0	2.0	1502.836122	0.659579	1.167792

Visita OAS2_0087_MR1

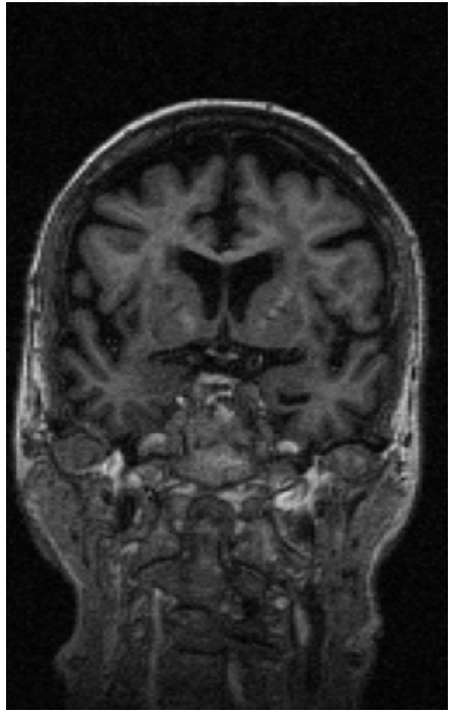
```
Carpeta: Dataset\OAS2_RAW_PART1\OAS2_0087_MR1\RAW
Tamaño de vóxel (mm): (1.0, 1.0, 1.25)
Adquisiciones encontradas: 4
  mpr-1.nifti.img: (256, 256, 128)
  mpr-2.nifti.img: (256, 256, 128)
  mpr-3.nifti.img: (256, 256, 128)
  mpr-4.nifti.img: (256, 256, 128)
```

OAS2_0087_MR1 - mpr-1.nifti.img sin promediar

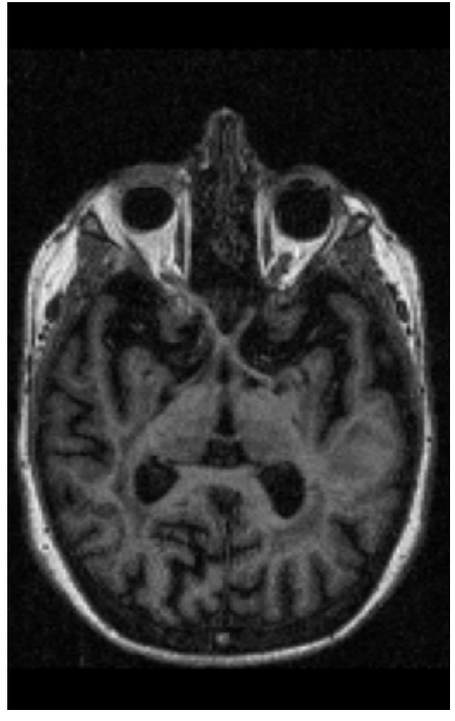
Plano Sagital



Plano Coronal



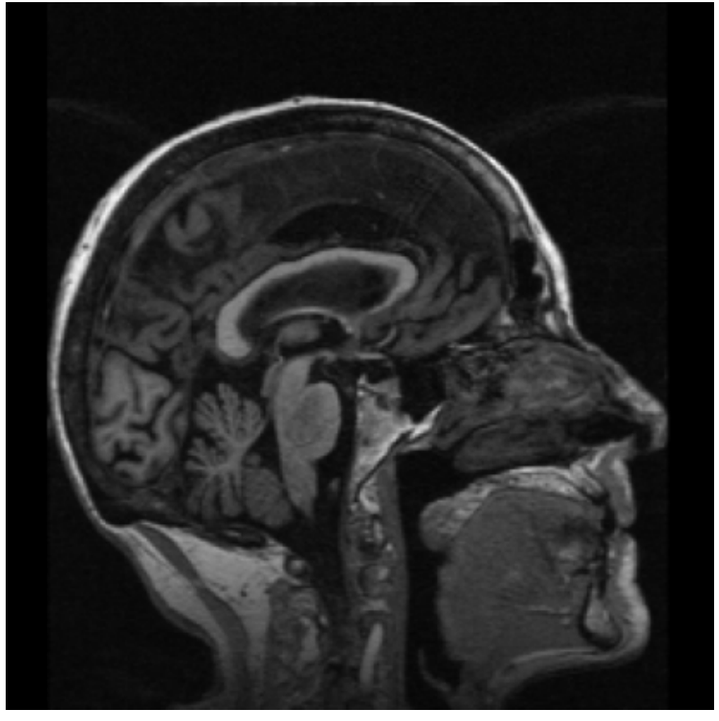
Plano Axial



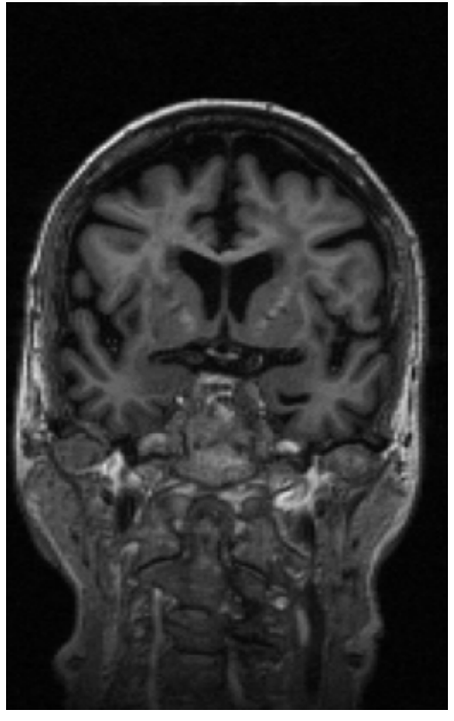
```
Registro rígido contra mpr-1.nifti.img:
  mpr-2.nifti.img: rotación máx = 0.09°, traslación = 0.16 mm
  mpr-3.nifti.img: rotación máx = 0.16°, traslación = 0.31 mm
  mpr-4.nifti.img: rotación máx = 0.16°, traslación = 0.39 mm
```

OAS2_0087_MR1 - Promedio de 4 adquisiciones

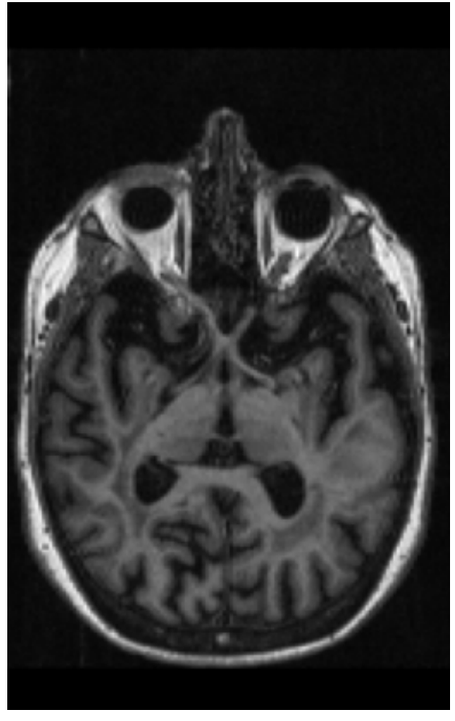
Plano Sagital



Plano Coronal



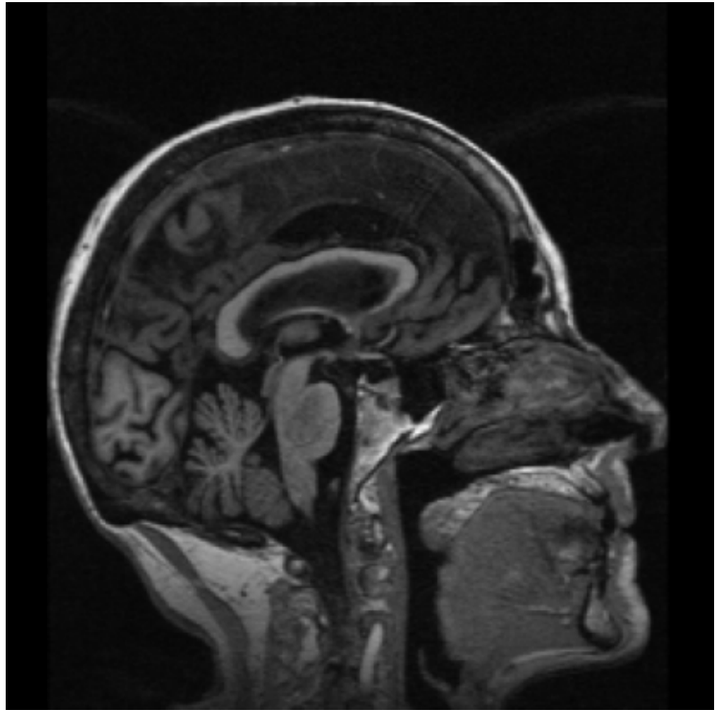
Plano Axial



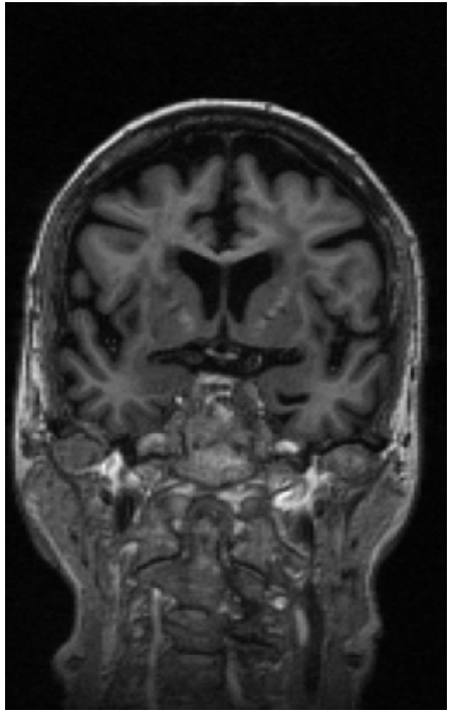
Corrección de bias field (N4):
  El bias varía entre 0.78 y 1.24 dentro de la cabeza

OAS2_0087_MR1 - Promedio corregido por bias field (N4)

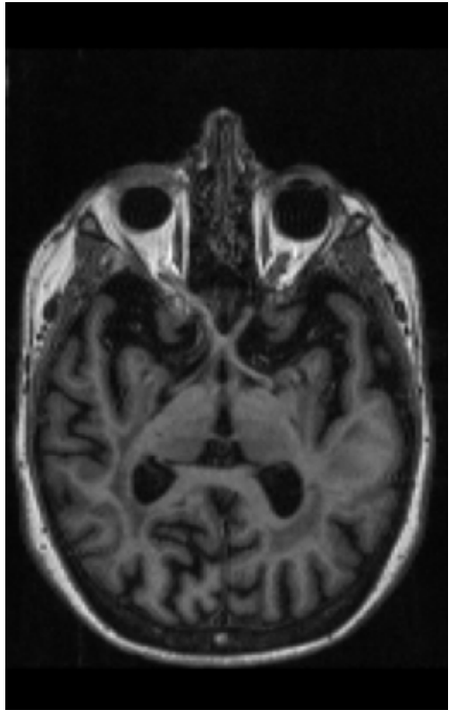
Plano Sagital



Plano Coronal



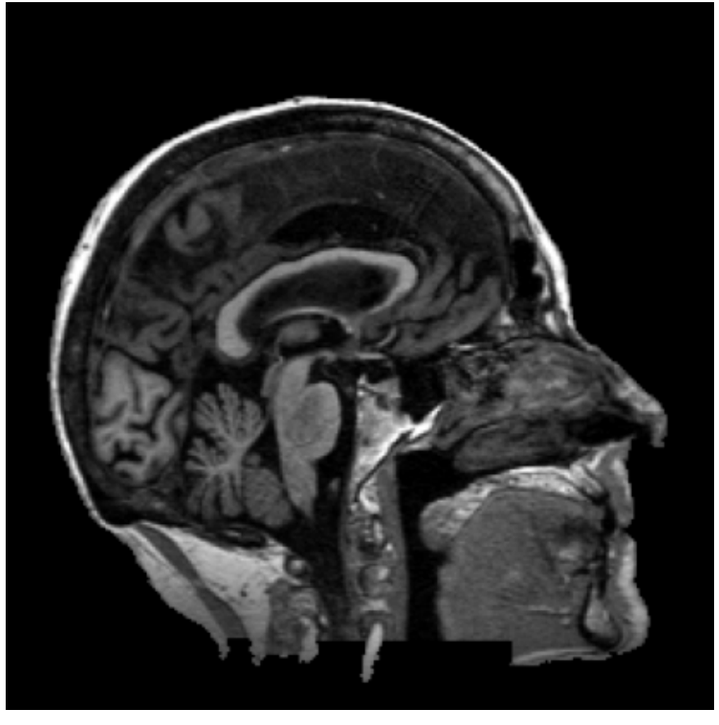
Plano Axial



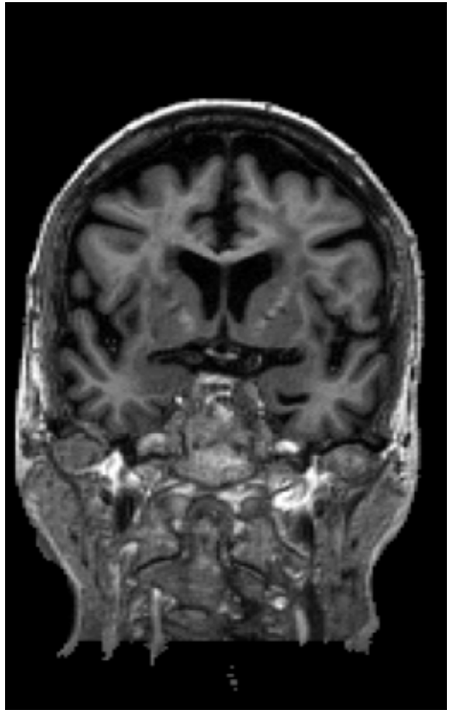
```
Normalización de intensidad (percentiles 1 y 99):
  Valor llevado a 0: 153.3
  Valor llevado a 1: 2566.3
```

OAS2_0087_MR1 - Corregida y normalizada

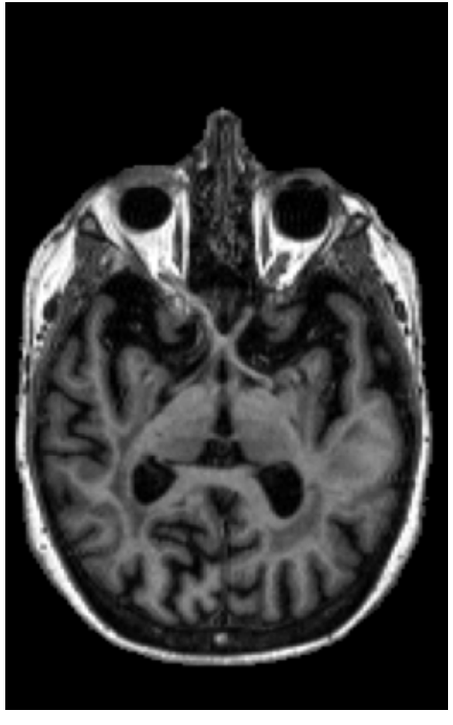
Plano Sagital



Plano Coronal

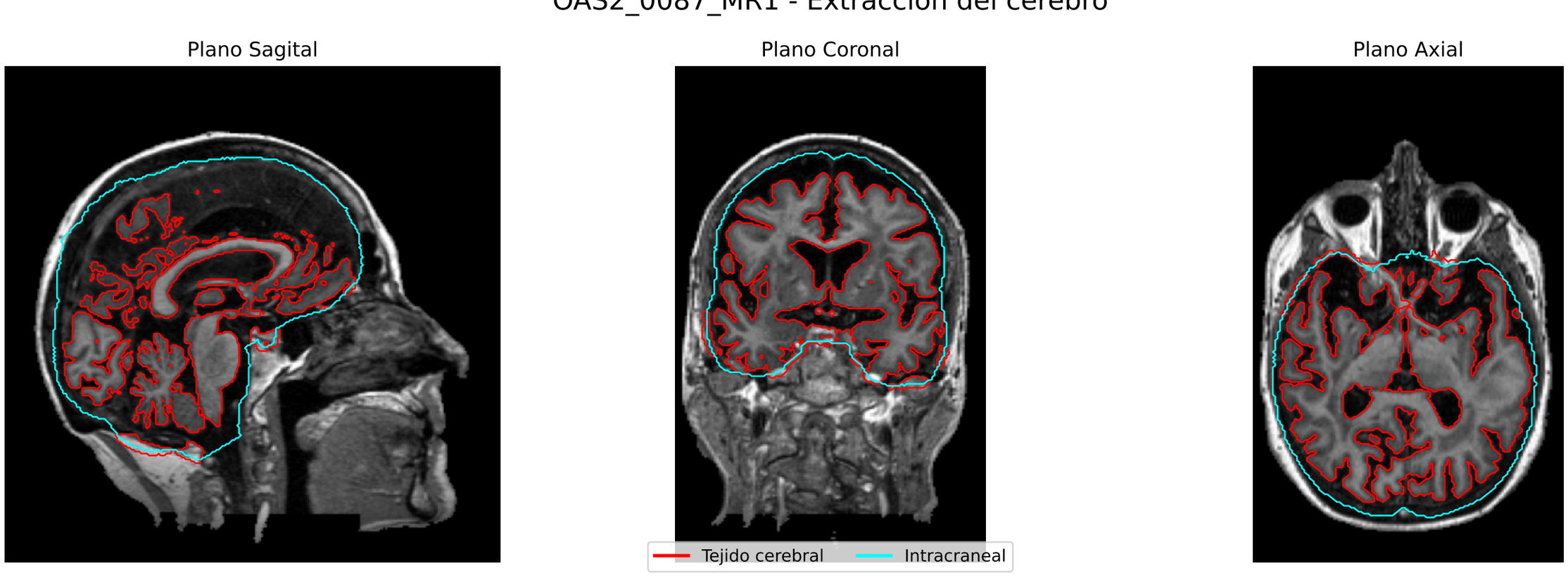


Plano Axial



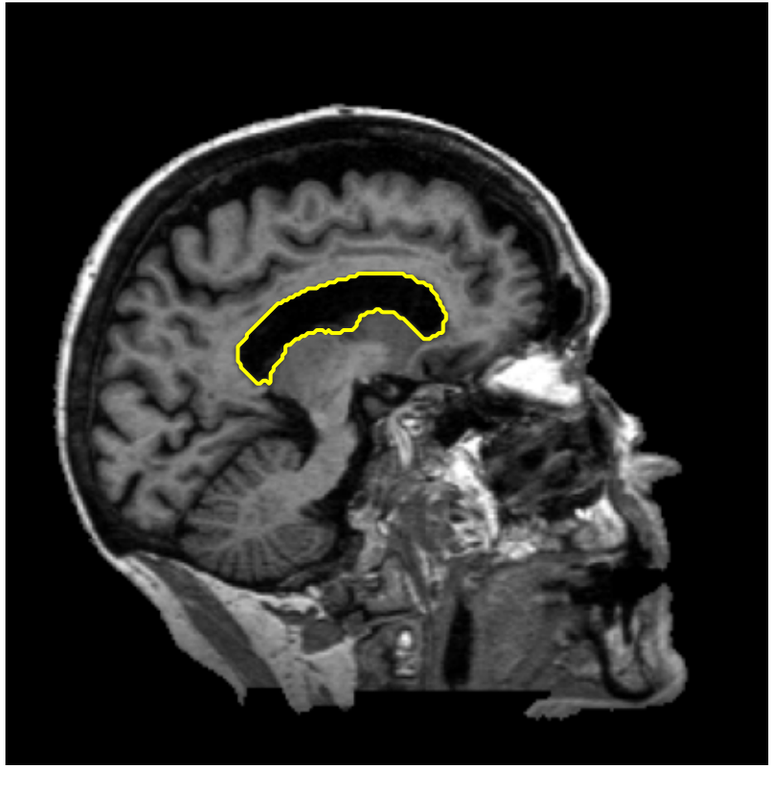
```
  Volumen ventricular estimado: 48.1 ml (REVISAR_MASCARA)
  Fracción ventricular (ventrículos / zona intracraneal): 2.766%
  Máscara 3D guardada en:
Resultados\MascarasVentriculares\OAS2_0087\OAS2_0087_MR1_ventriculos.nii.gz

Extracción del cerebro:
  Zona del cerebro tomada de: atlas MNI152 (registro afín)
  Centros de las clases (k-medias): 0.081, 0.279, 0.476, 0.840
  Umbral tejido / oscuro: 0.180
  Volumen de tejido cerebral (gris + blanca): 1040.0 ml
  Volumen intracraneal segmentado: 1740.3 ml
  nWBV propio (tejido / eTIV de OASIS): 0.710    nWBV de OASIS: 0.683
```

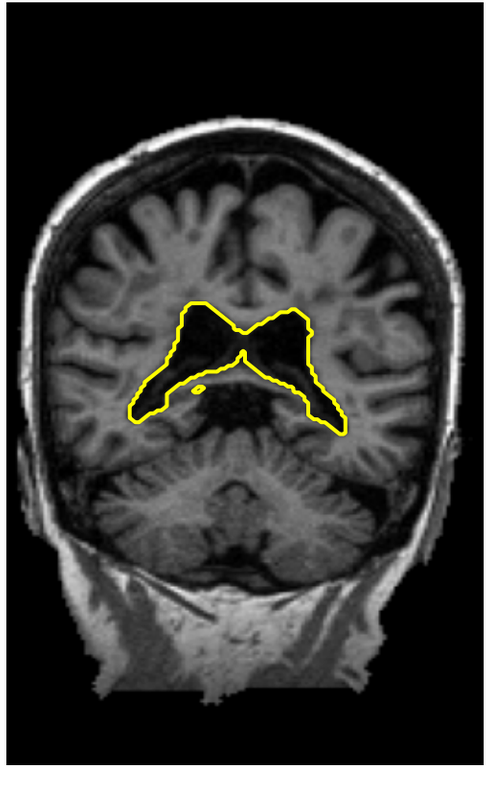

OAS2_0087_MR1 - Extracción del cerebro
Plano Sagital
Plano Coronal
Plano Axial
Tejido cerebral
Intracraneal

OAS2_0087_MR1 - Ventrículos laterales (segmentación experimental)

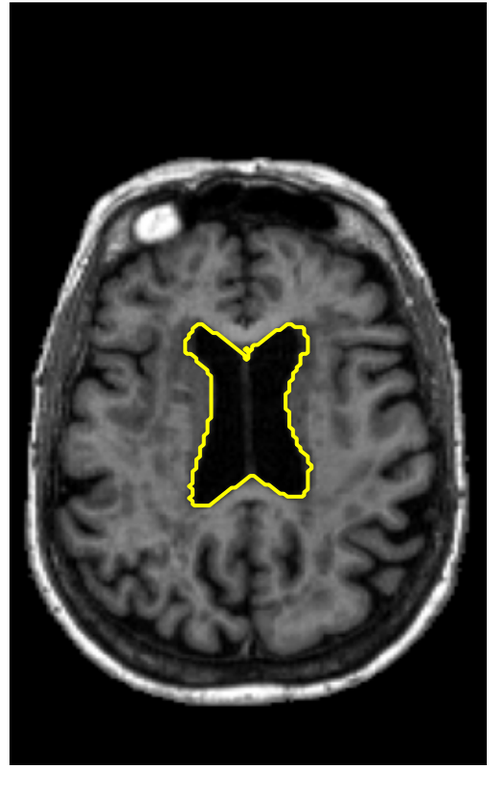
Sagital

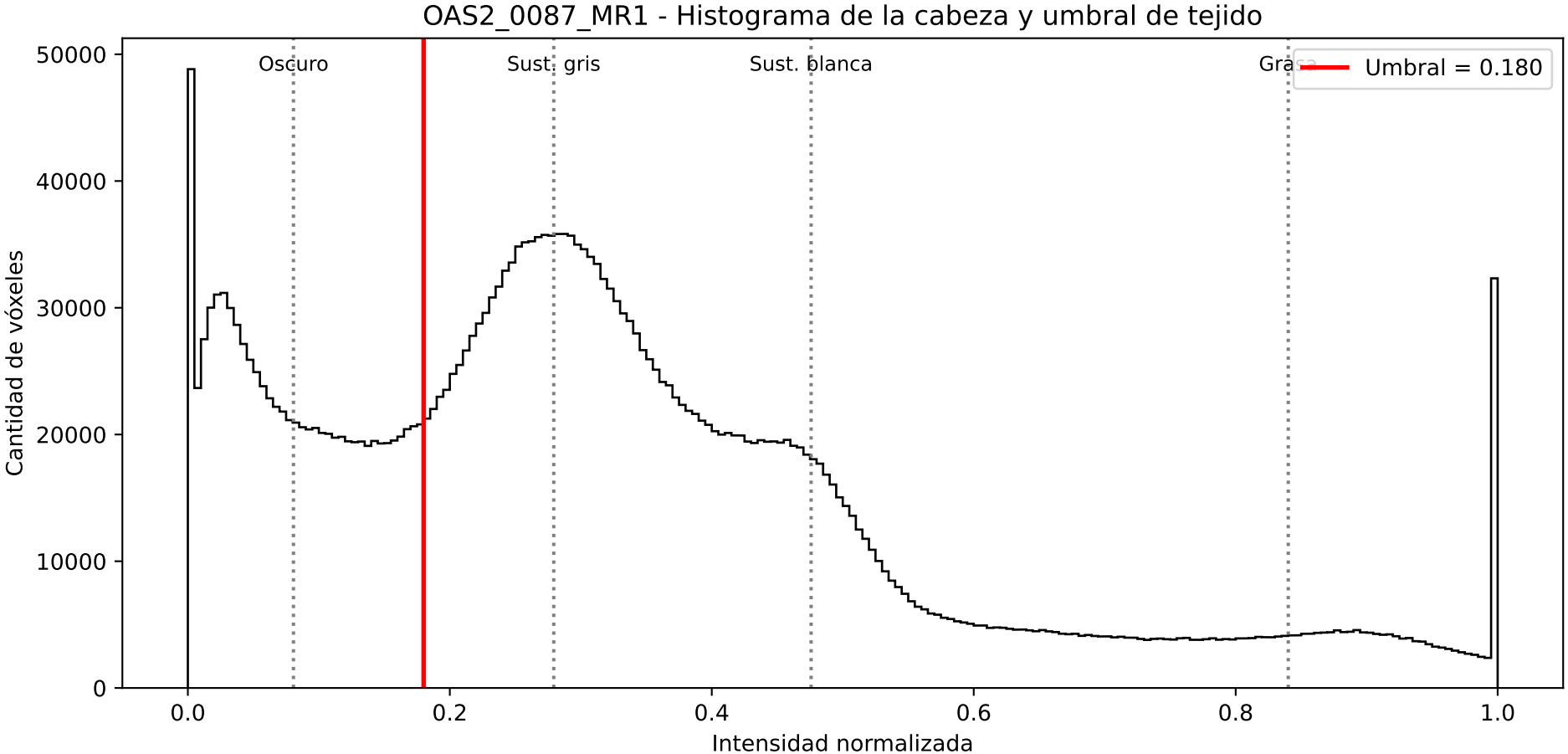


Coronal



Axial




OAS2_0087_MR1 - Histograma de la cabeza y umbral de tejido
Oscuro
Sust. gris
Sust. blanca
Umbral = 0.180
Cantidad de vóxeles
Intensidad normalizada
0
10000
20000
30000
40000
50000
0.0
0.2
0.4
0.6
0.8
1.0

Vóxeles dentro de la máscara de la cabeza: 35.8% del volumen

OAS2_0087_MR1 - Máscara de la cabeza

Plano Sagital



Plano Coronal


Plano Axial


OAS2_0087_MR1 - Mapa del bias field estimado

Plano Sagital



Plano Coronal

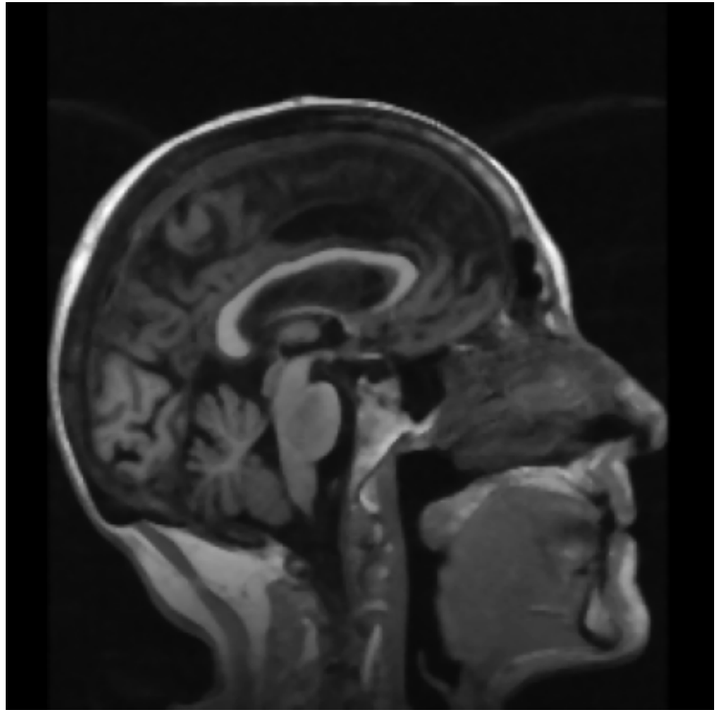


Plano Axial

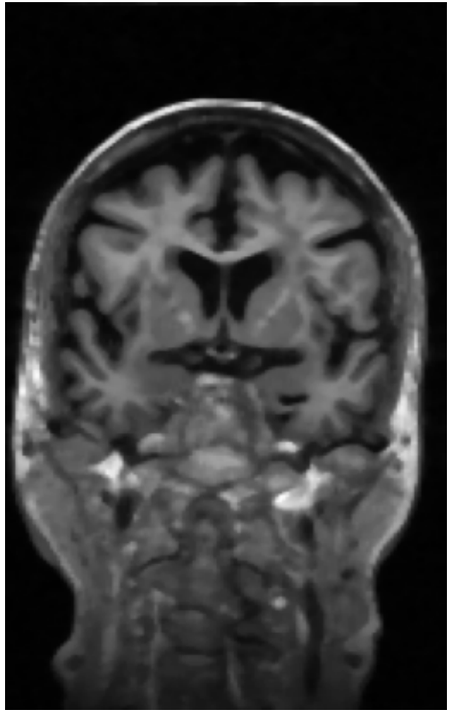


OAS2_0087_MR1 - Promedio + filtro de mediana (3x3x3)

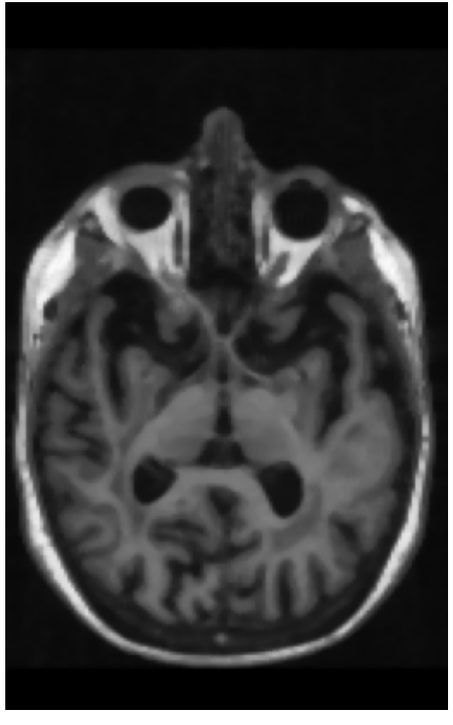
Plano Sagital



Plano Coronal



Plano Axial



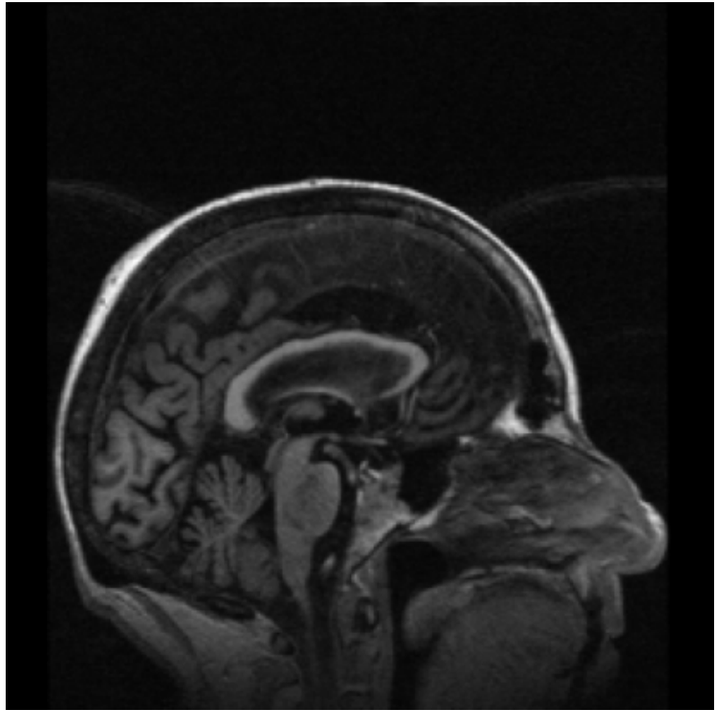
Visita OAS2_0087_MR2

```
Carpeta: Dataset\OAS2_RAW_PART1\OAS2_0087_MR2\RAW
Tamaño de vóxel (mm): (1.0, 1.0, 1.25)
Adquisiciones encontradas: 3
  mpr-1.nifti.img: (256, 256, 128)
  mpr-2.nifti.img: (256, 256, 128)
  mpr-3.nifti.img: (256, 256, 128)

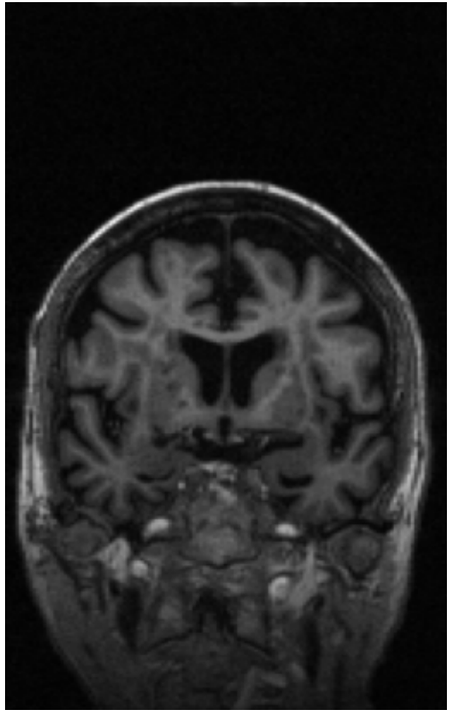
Registro rígido contra mpr-1.nifti.img:
  mpr-2.nifti.img: rotación máx = 0.14°, traslación = 0.35 mm
  mpr-3.nifti.img: rotación máx = 0.38°, traslación = 0.58 mm
```

OAS2_0087_MR2 - Promedio de 3 adquisiciones

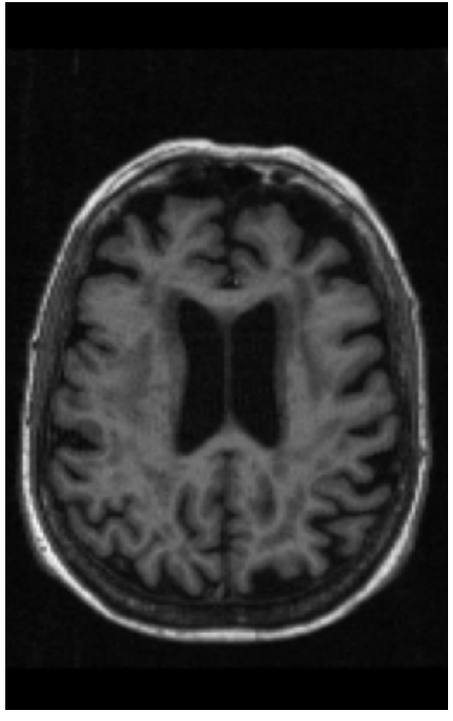
Plano Sagital



Plano Coronal



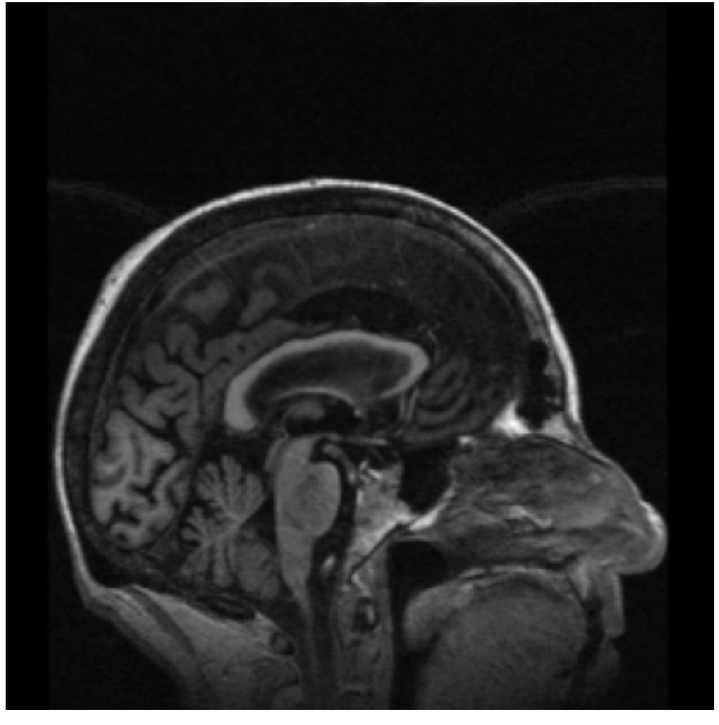
Plano Axial



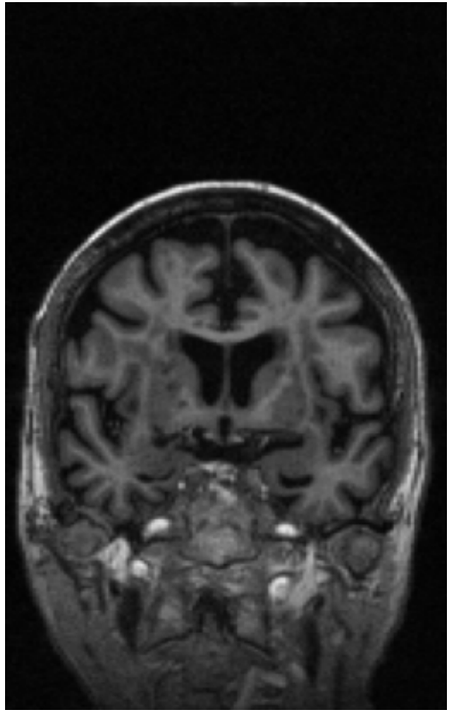
Corrección de bias field (N4):
  El bias varía entre 0.76 y 1.26 dentro de la cabeza

OAS2_0087_MR2 - Promedio corregido por bias field (N4)

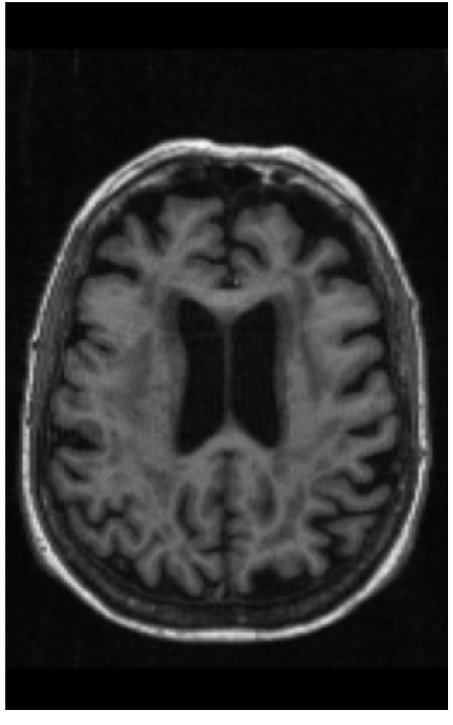
Plano Sagital



Plano Coronal



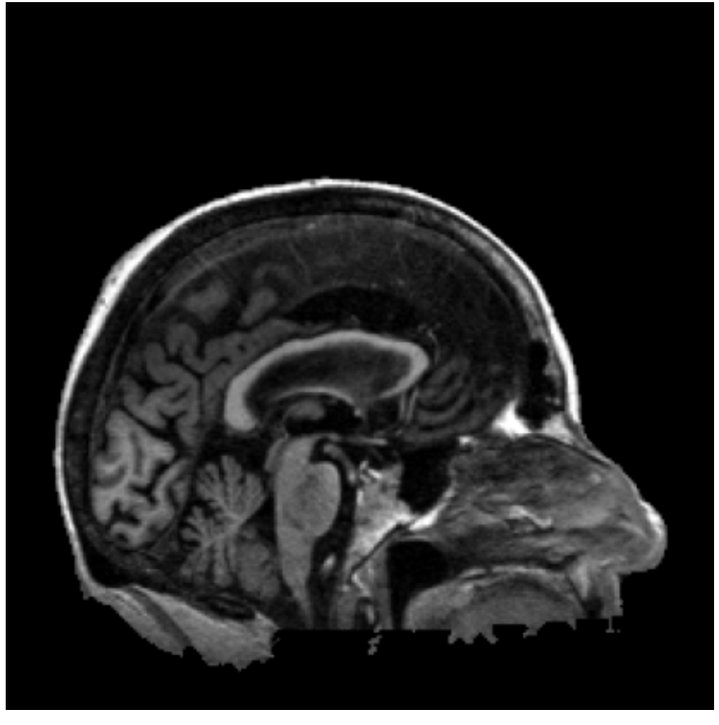
Plano Axial



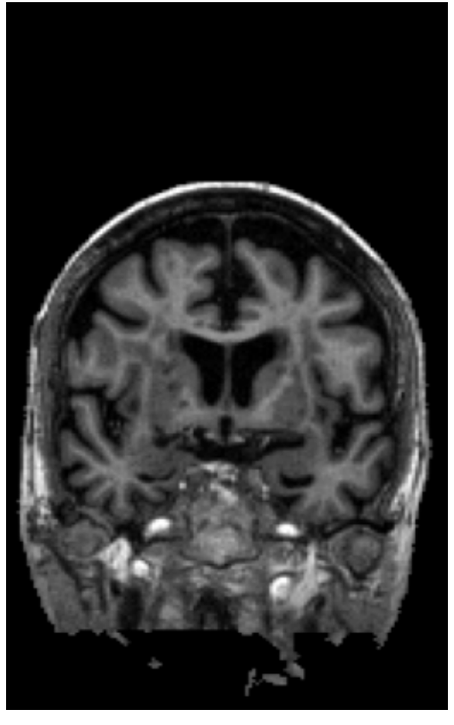
```
Normalización de intensidad (percentiles 1 y 99):
  Valor llevado a 0: 159.2
  Valor llevado a 1: 2570.4
```

OAS2_0087_MR2 - Corregida y normalizada

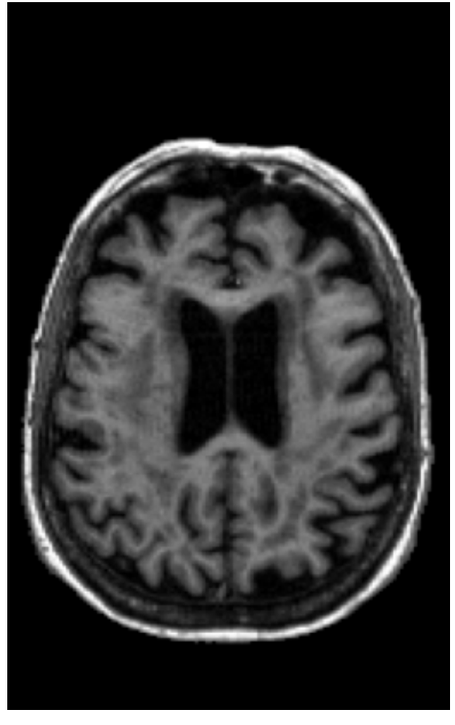
Plano Sagital



Plano Coronal

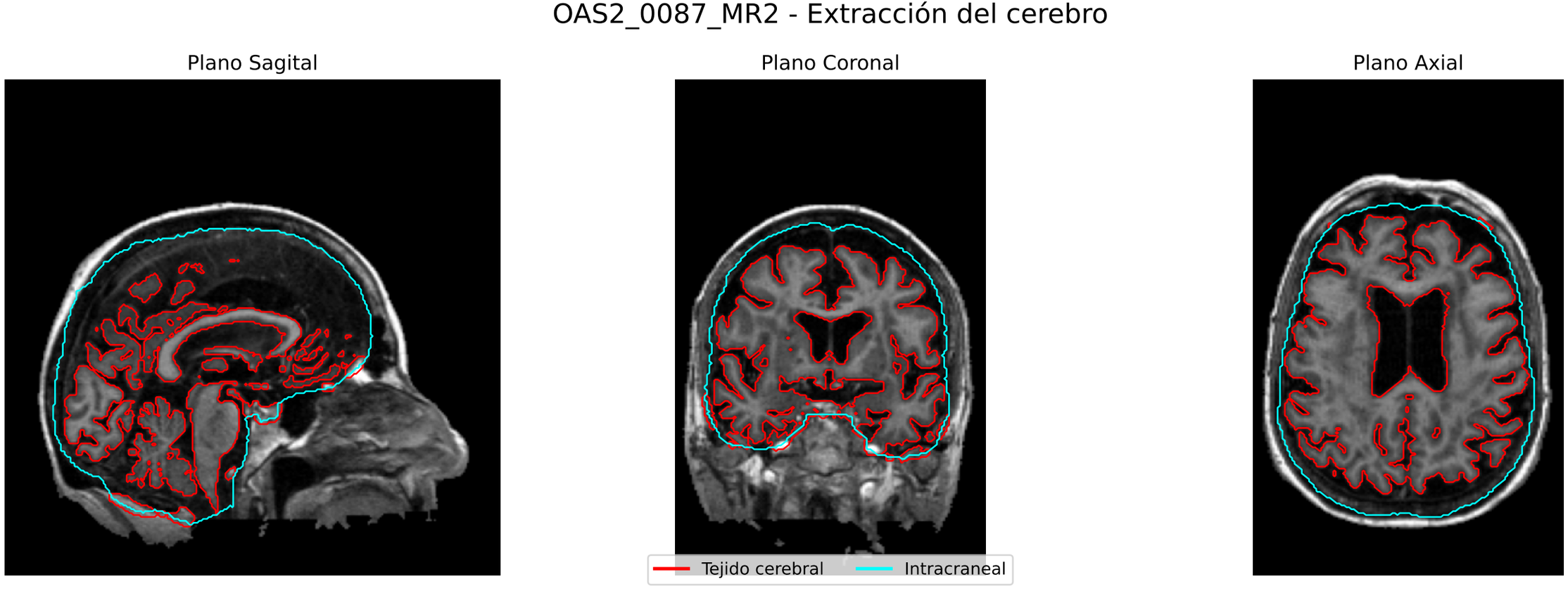


Plano Axial



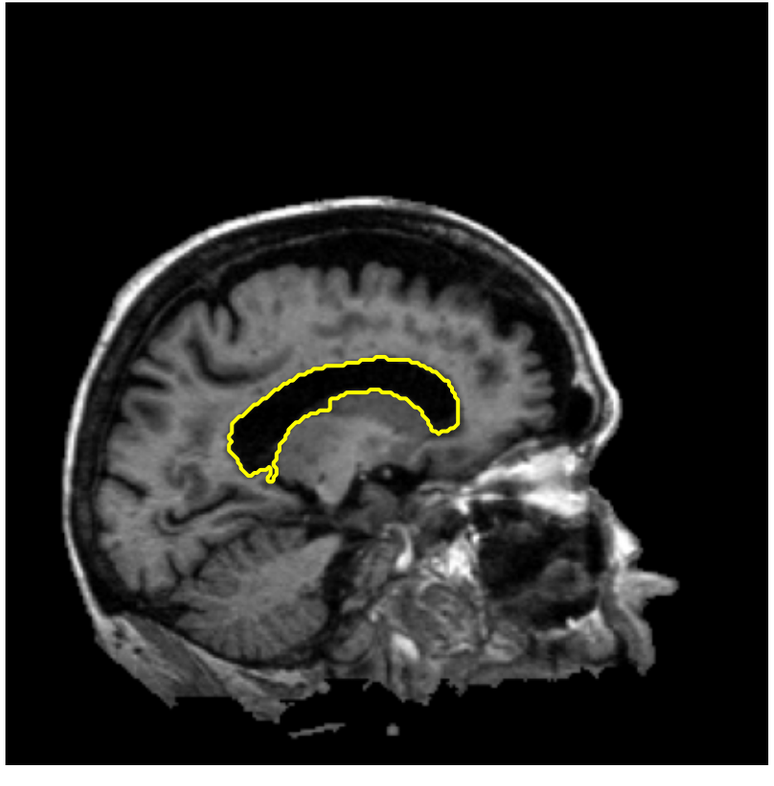
  Registro entre visitas: inclinación + cabeza entera r = 0.969 | inclinación + ajuste fino r = 0.969 | atlas + cabeza entera r = 0.360 | atlas + ajuste fino r = 0.969
  -> se usa inclinación + ajuste fino
  Volumen ventricular estimado: 51.6 ml (REVISAR_MASCARA)
  Fracción ventricular (ventrículos / zona intracraneal): 2.963%
  Máscara 3D guardada en: Resultados\MascarasVentriculares\OAS2_0087\OAS2_0087_MR2_ventriculos.nii.gz

Extracción del cerebro:
  Zona del cerebro tomada de: OAS2_0087_MR1 (registro rígido: rotación máx = 5.32°, traslación = 29.59 mm, correlación = 0.969)
  Centros de las clases (k-medias): 0.079, 0.276, 0.464, 0.829
  Umbral tejido / oscuro: 0.177
  Volumen de tejido cerebral (gris + blanca): 1022.7 ml
  Volumen intracraneal segmentado: 1740.1 ml
  nWBV propio (tejido / eTIV de OASIS): 0.681   nWBV de OASIS: 0.660

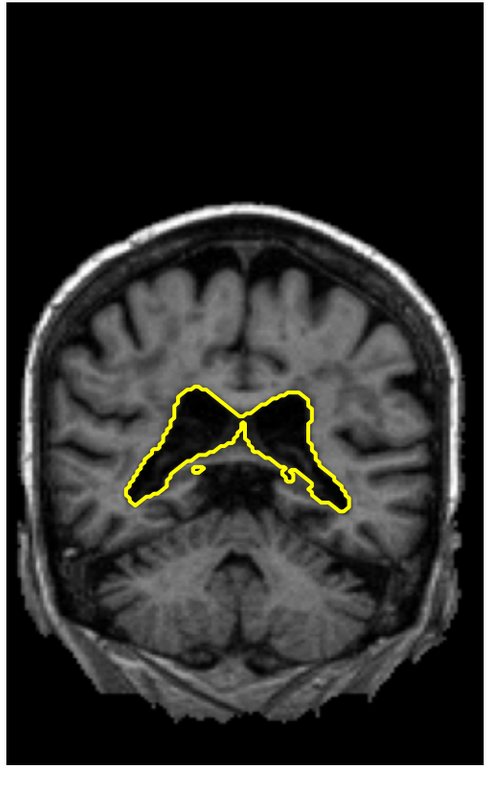

OAS2_0087_MR2 - Extracción del cerebro
Plano Sagital
Plano Coronal
Plano Axial
Tejido cerebral
Intracraneal

OAS2_0087_MR2 - Ventrículos laterales (segmentación experimental)

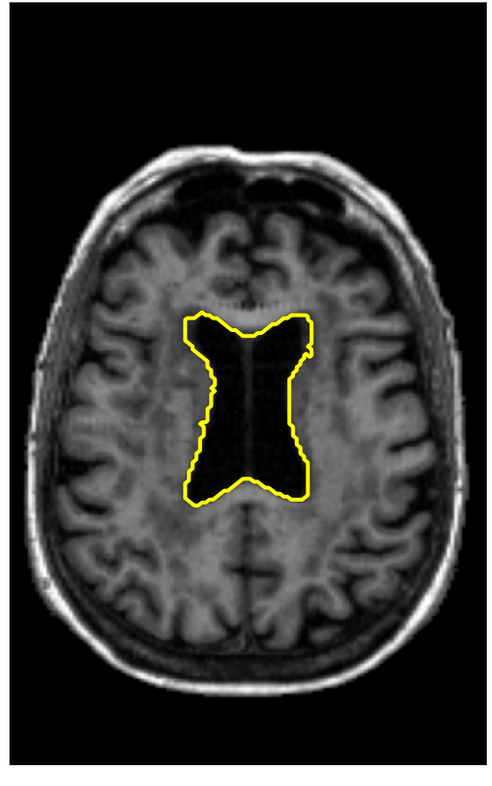
Sagital

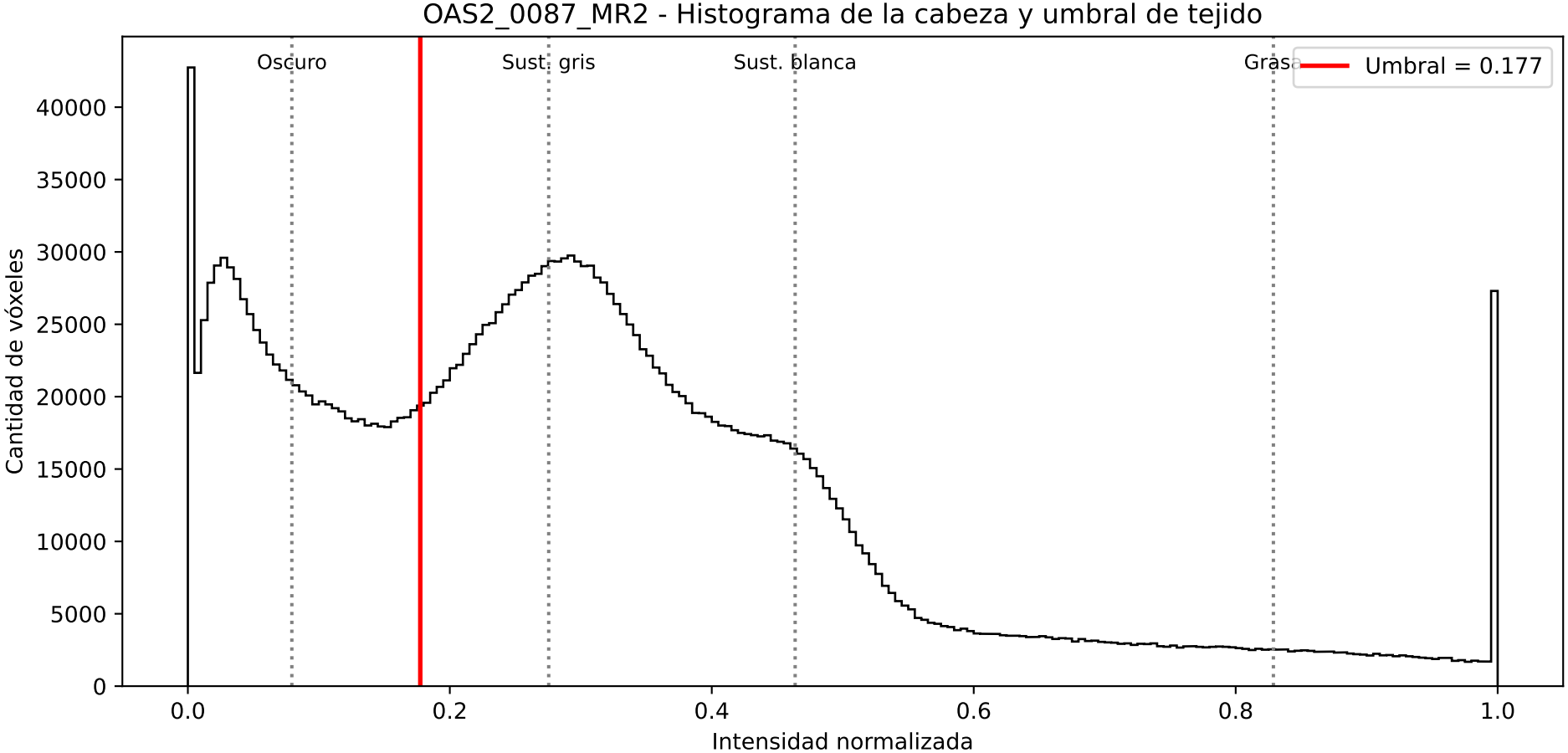


Coronal

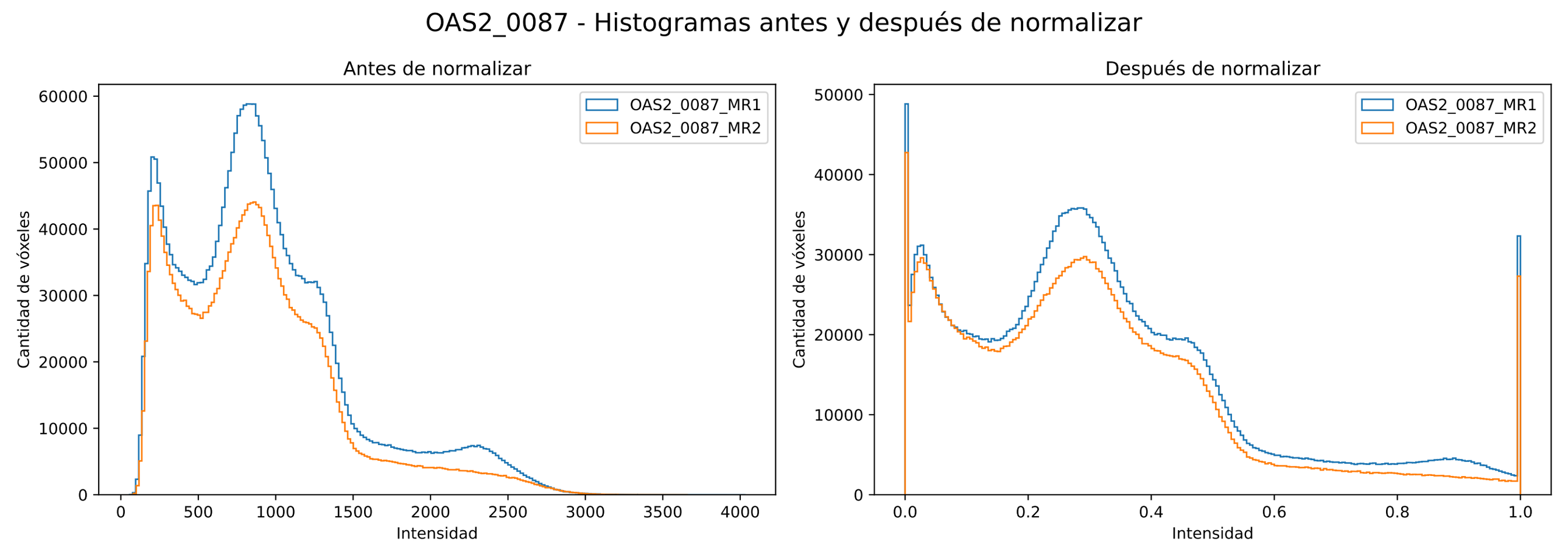


Axial




OAS2_0087_MR2 - Histograma de la cabeza y umbral de tejido
Oscuro
Sust. gris
Sust. blanca
Grasa
Umbral = 0.177
Cantidad de vóxeles
Intensidad normalizada
0
5000
10000
15000
20000
25000
30000
35000
40000
0.0
0.2
0.4
0.6
0.8
1.0

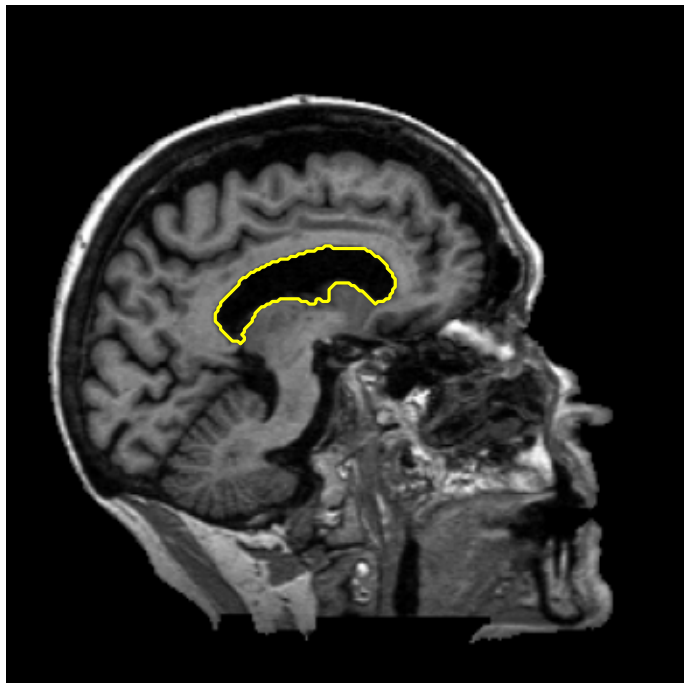
Comparación de intensidades entre visitas


OAS2_0087 - Histogramas antes y después de normalizar
Antes de normalizar
Después de normalizar
OAS2_0087_MR1
OAS2_0087_MR2
Cantidad de vóxeles
Intensidad
0
10000
20000
30000
40000
50000
60000
500
1000
1500
2000
2500
3000
3500
4000
0.0
0.2
0.4
0.6
0.8
1.0

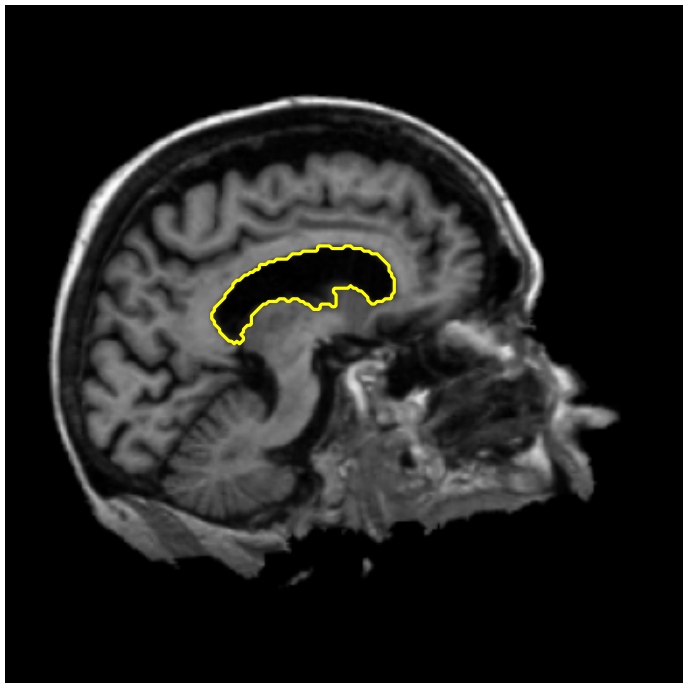
Comparación anatómica MR1 vs última visita

Comparación ventricular - OAS2_0087
Cortes equivalentes en el espacio de OAS2_0087_MR1 (registro rígido)

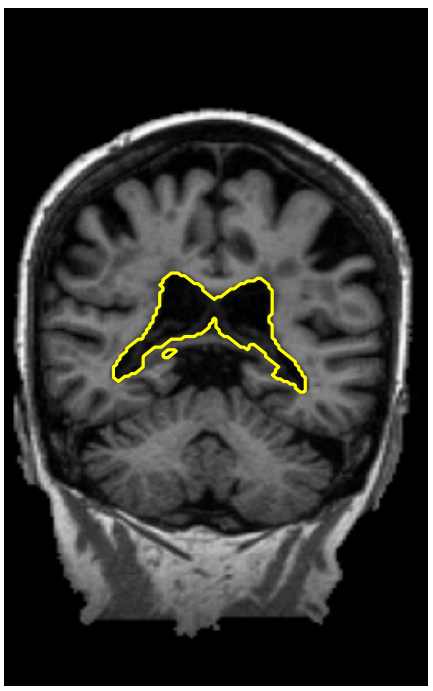
Sagital - OAS2_0087_MR1



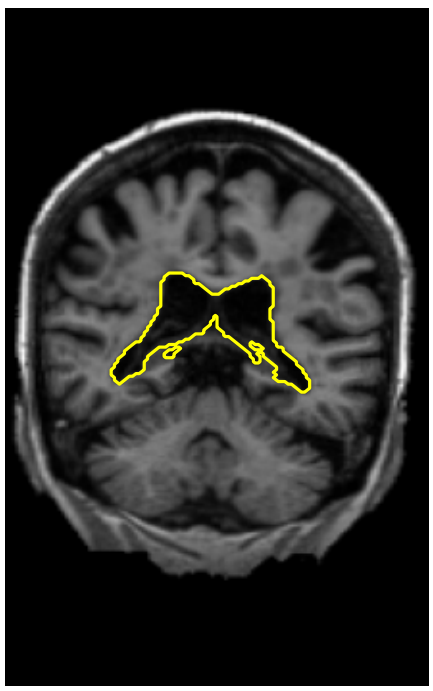
Sagital - OAS2_0087_MR2



Coronal - OAS2_0087_MR1



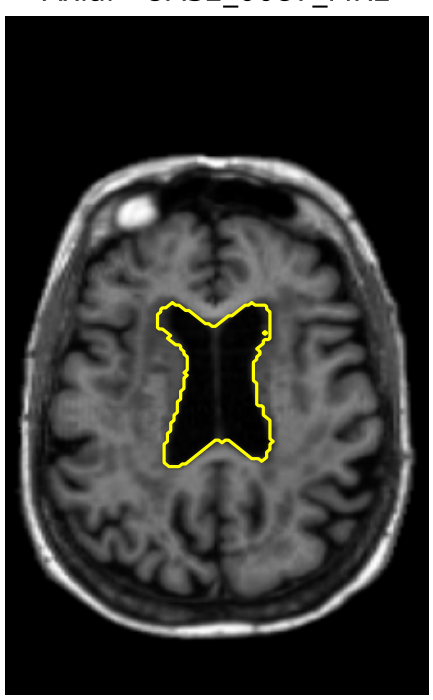
Coronal - OAS2_0087_MR2



Axial - OAS2_0087_MR1



Axial - OAS2_0087_MR2



```
Comparación anatómica guardada en:
Resultados\Graficos\ComparacionAnatomica\comparacion_ventricular_OAS2_0087.png
```