Subarachnoid hemorrhage — classifier 1.00



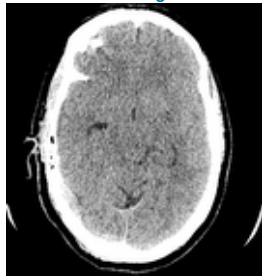

Report: "1. Study is unremarkable."



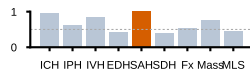

Intraparenchymal hemorrhage — classifier 1.00



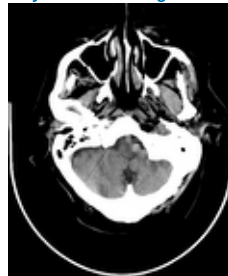

Report: "1. Lacunar infarct in the posterior limb of the left internal capsule extending..."



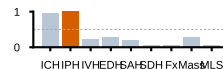

Subdural hematoma — classifier 0.98



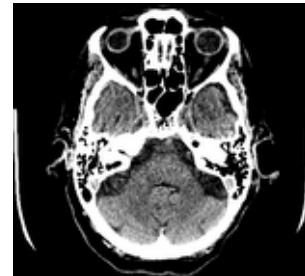

Report: "1. Scattered periventricular and deep cortical white matter areas likely repre..."



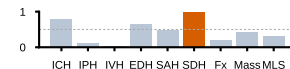

Intracranial hemorrhage — classifier 0.98



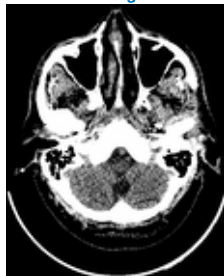

Report: "1. Study is unremarkable"



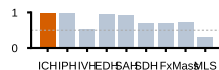

Calvarial fracture — classifier 1.00



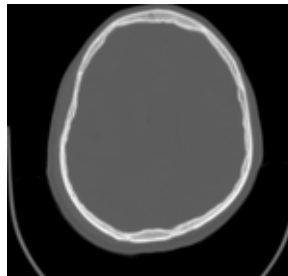

Report: "1. Extensive opacification of the paranasal sinuses"



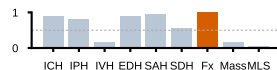

Mass effect — classifier 0.97



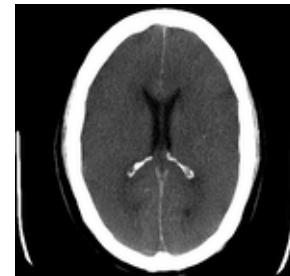

Report: "1. Study is unremarkable"

