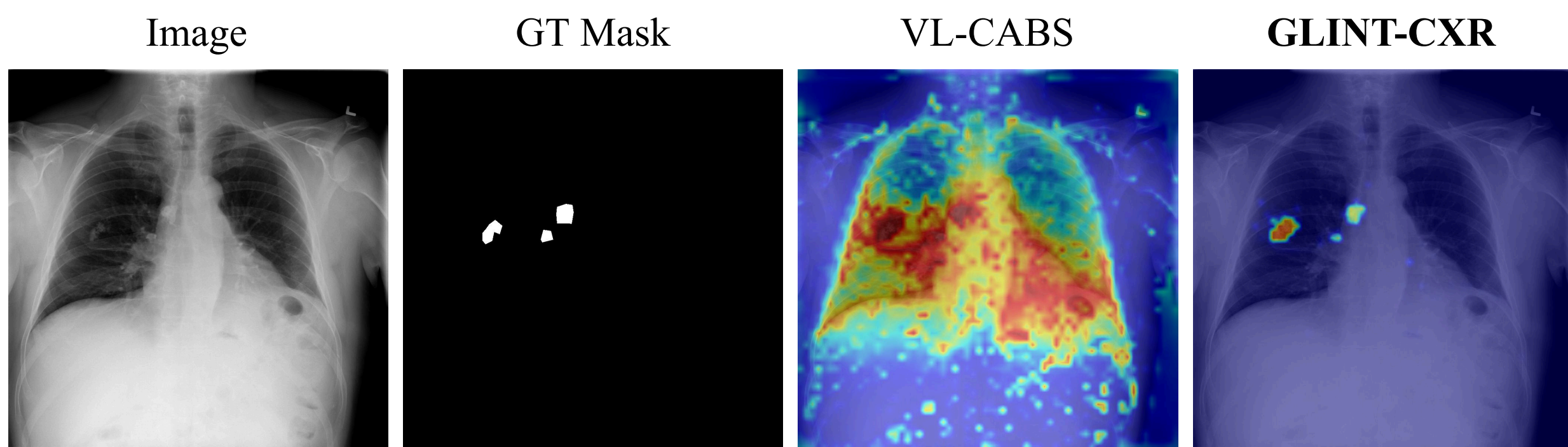
There is **calcification**



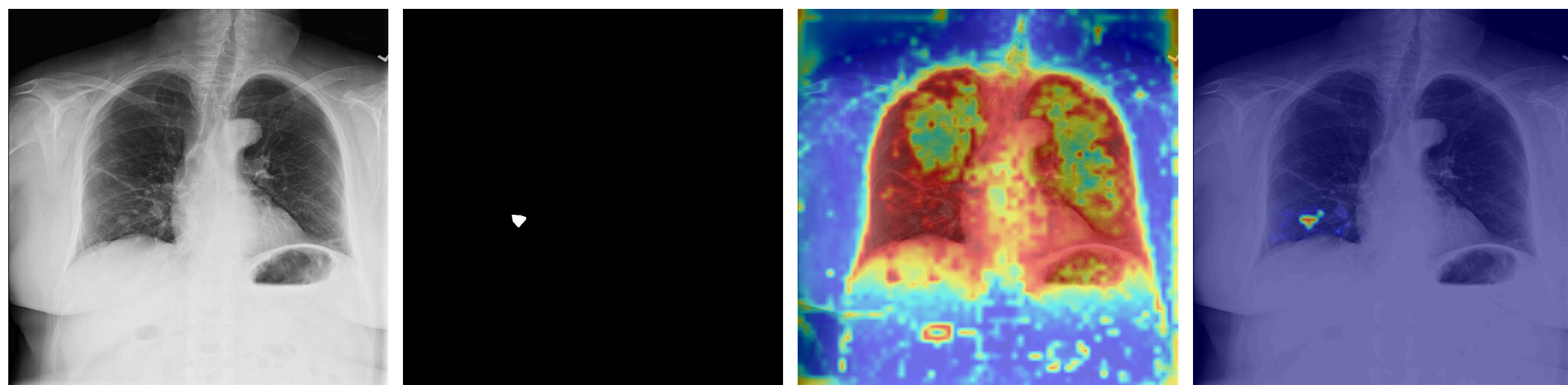

There is **nodule**



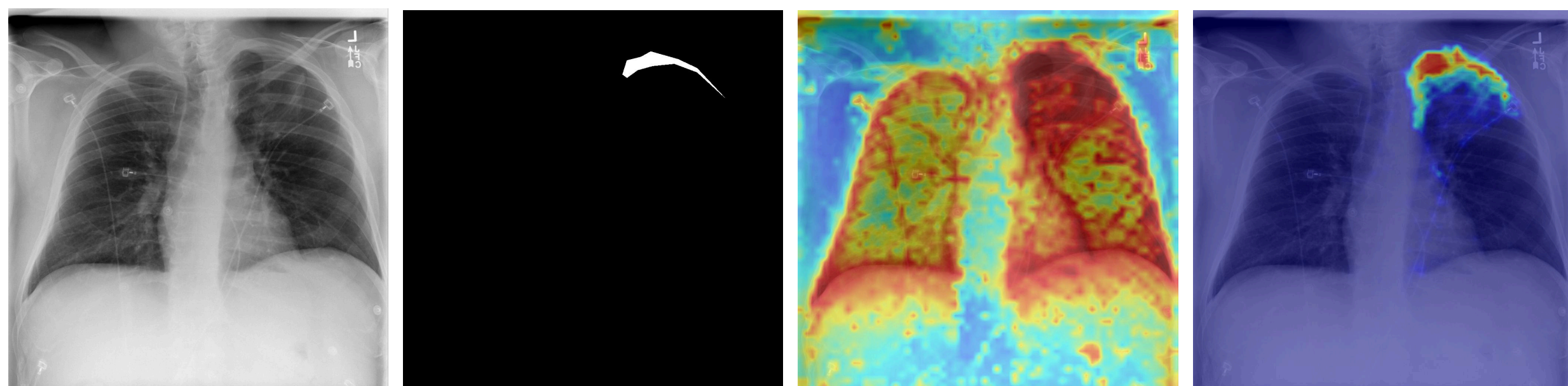

There is **pneumothorax**



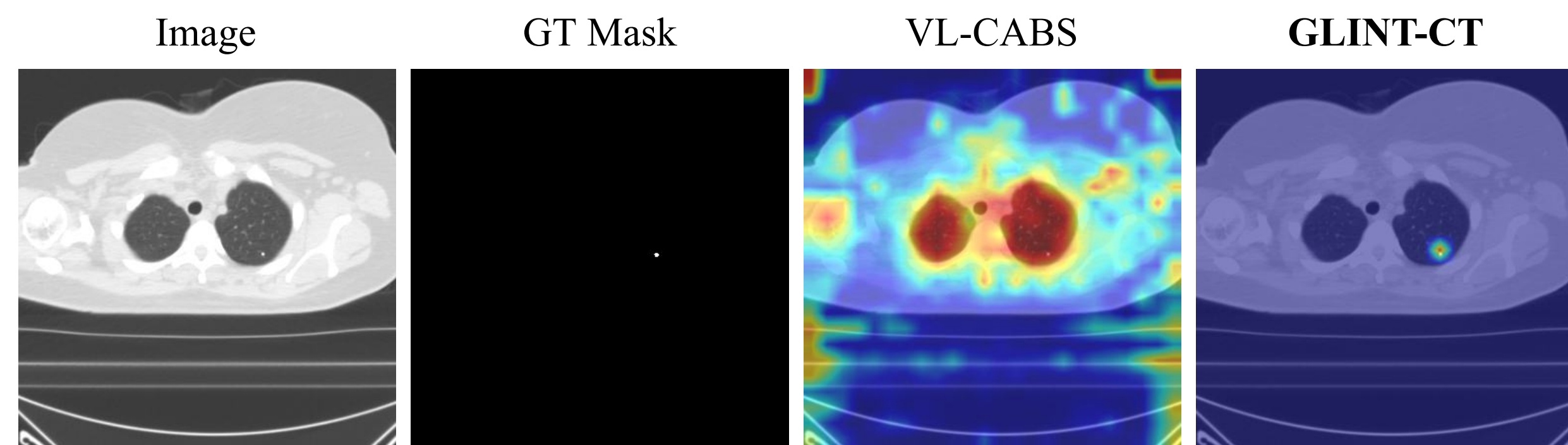

3 mm **calcified nodule** in the posterior segment of the left upper lobe



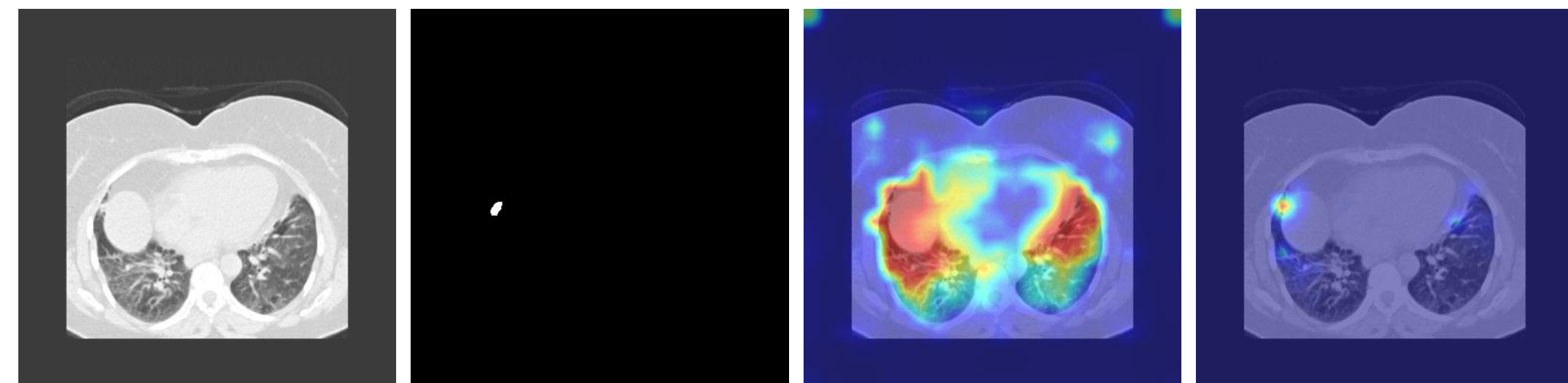

Atelectatic changes in the middle lobe of the right lung



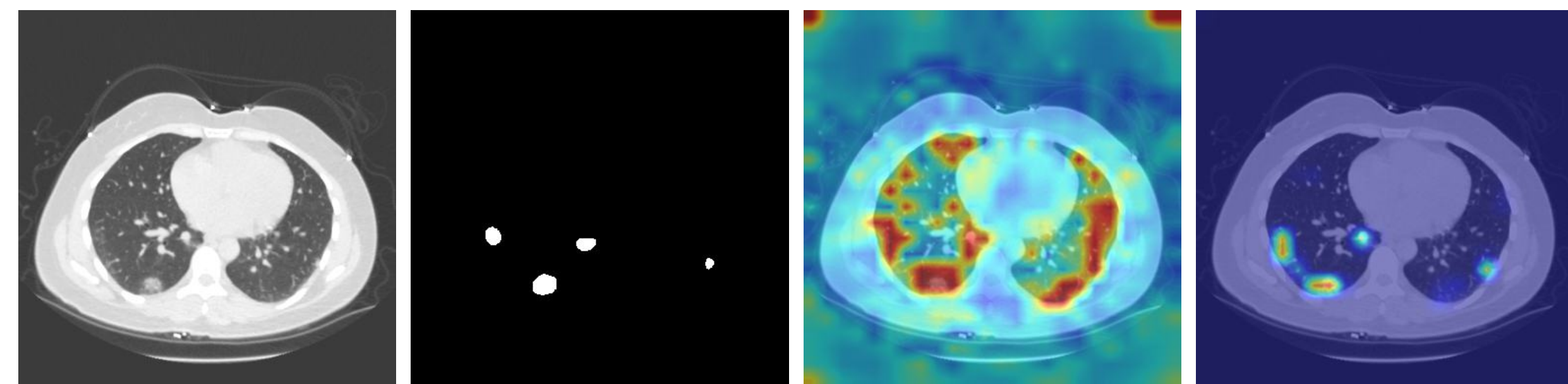

Increase in **ground-glass opacity** with septal thickening in the peripheral subpleural area of the upper and lower lobes of both lungs