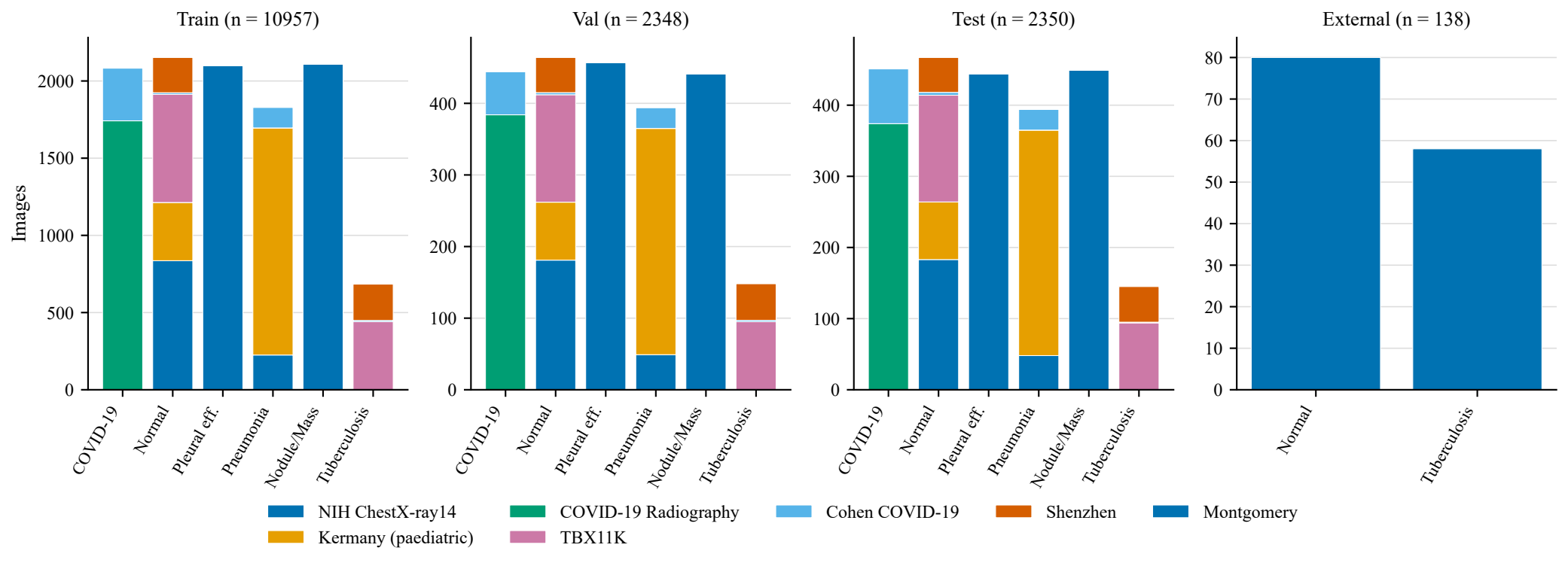
Train (n = 10957)
Val (n = 2348)
Test (n = 2350)
External (n = 138)
Images
COVID-19
Normal
Pleural eff.
Pneumonia
Nodule/Mass
Tuberculosis
NIH ChestX-ray14
COVID-19 Radiography
Cohen COVID-19
Shenzhen
Montgomery
Kermany (paediatric)
TBX11K