

Partial regression plots for the meta-analysis on the standardized effect sizes of age on regional measures

Kaidi Kang

7/30/2023

Cortical Thickness (CT)

Frontal Lobe (Left hemisphere)

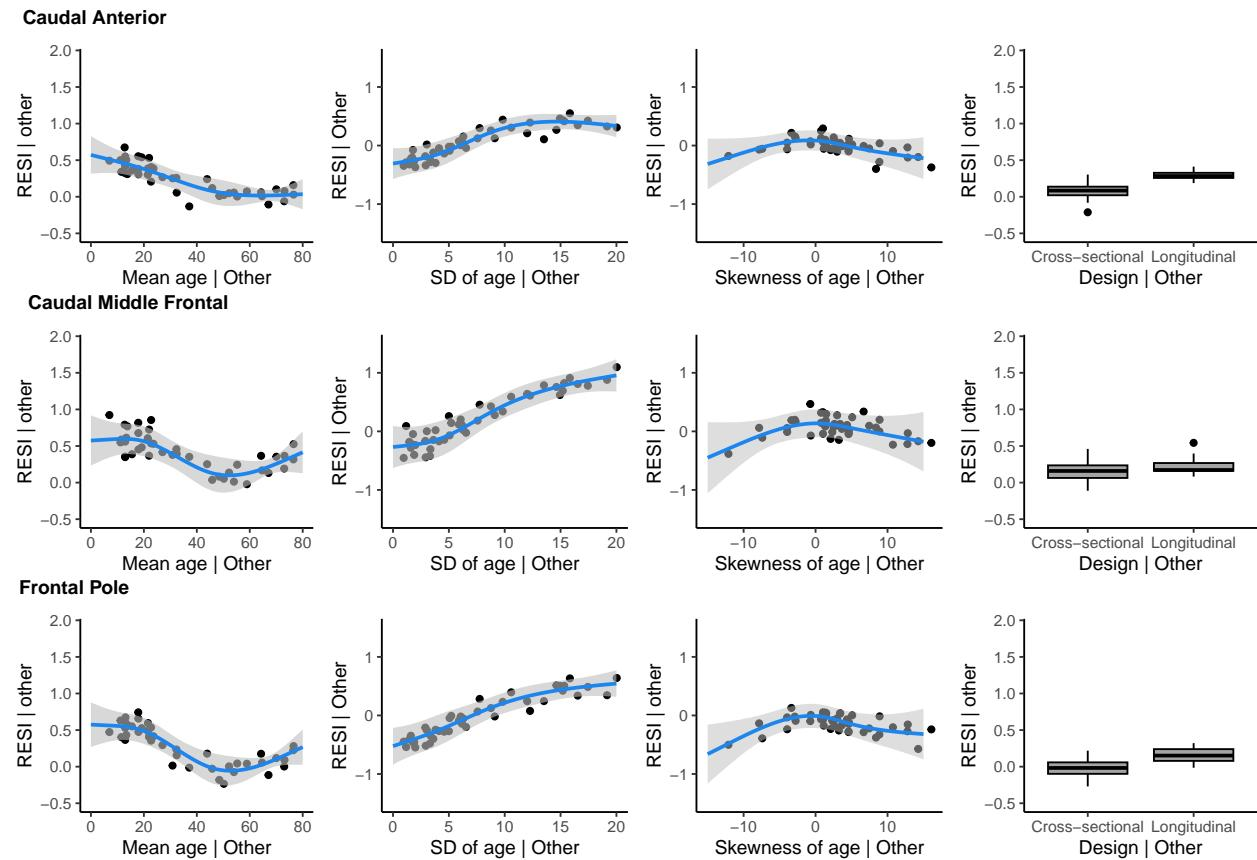

Lateral Orbitofrontal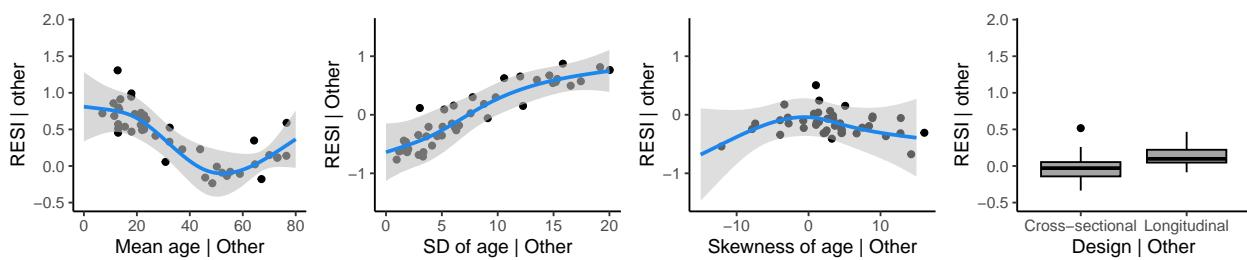 **Medial Orbitofrontal**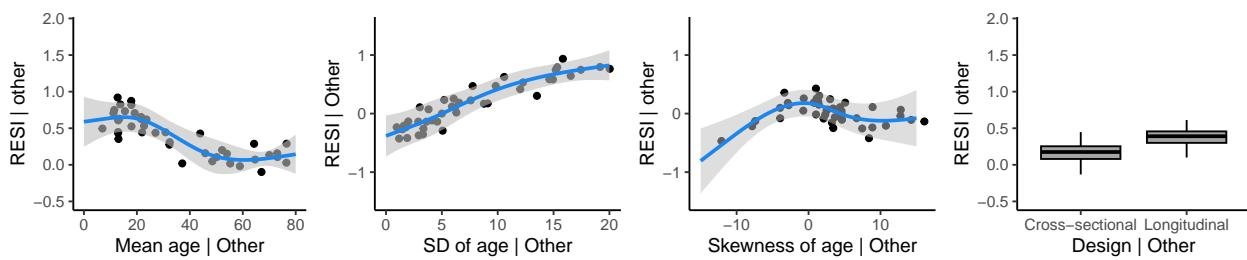 **Paracentral**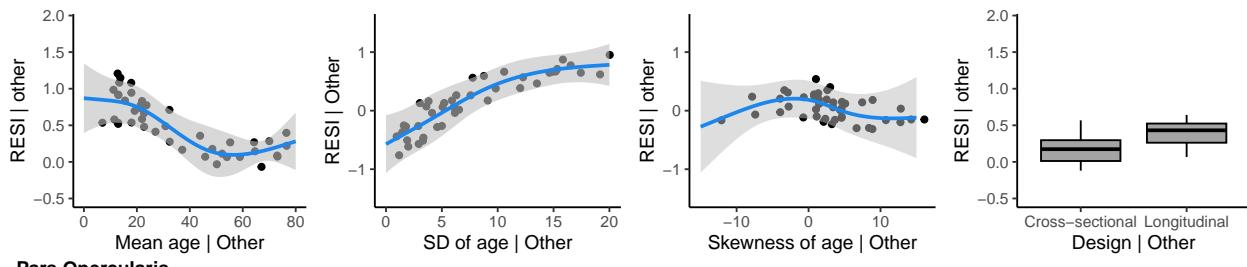 **Pars Opercularis**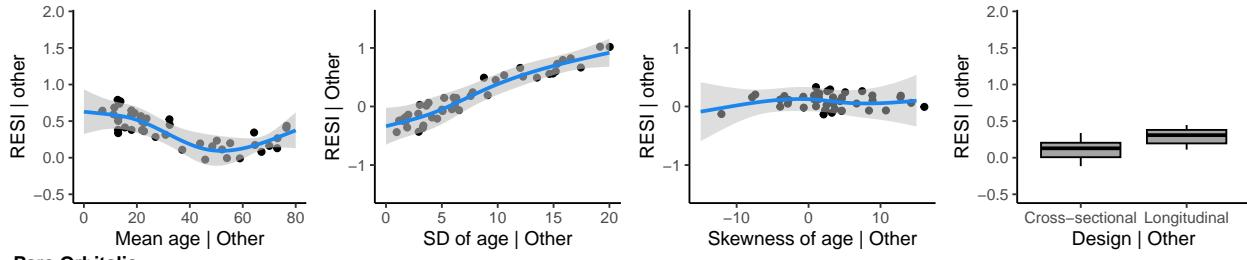 **Pars Orbitalis**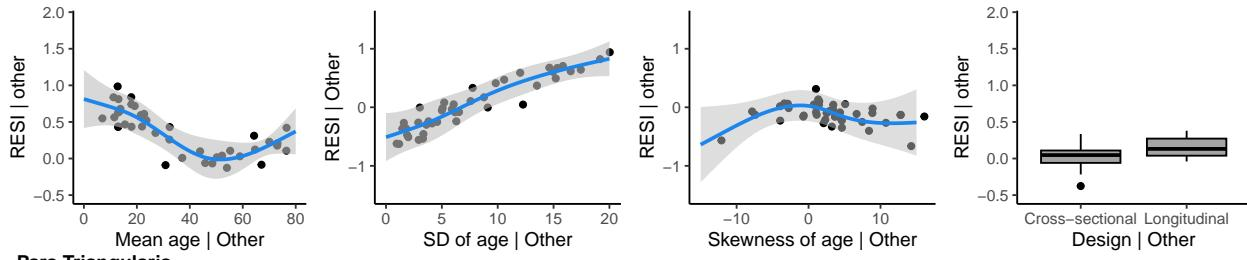 **Pars Triangularis**

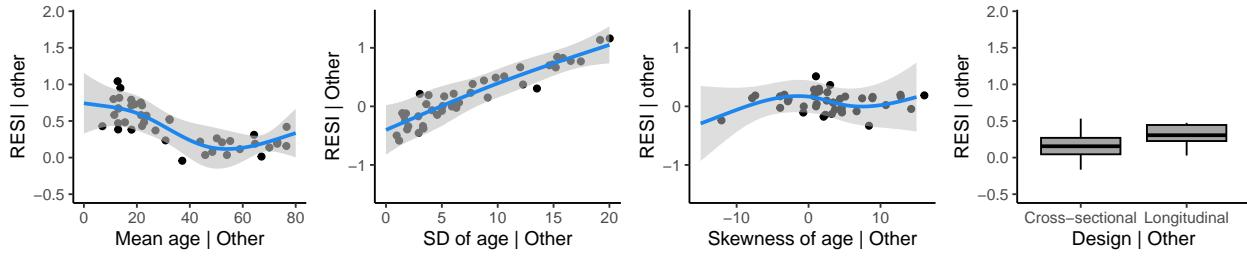

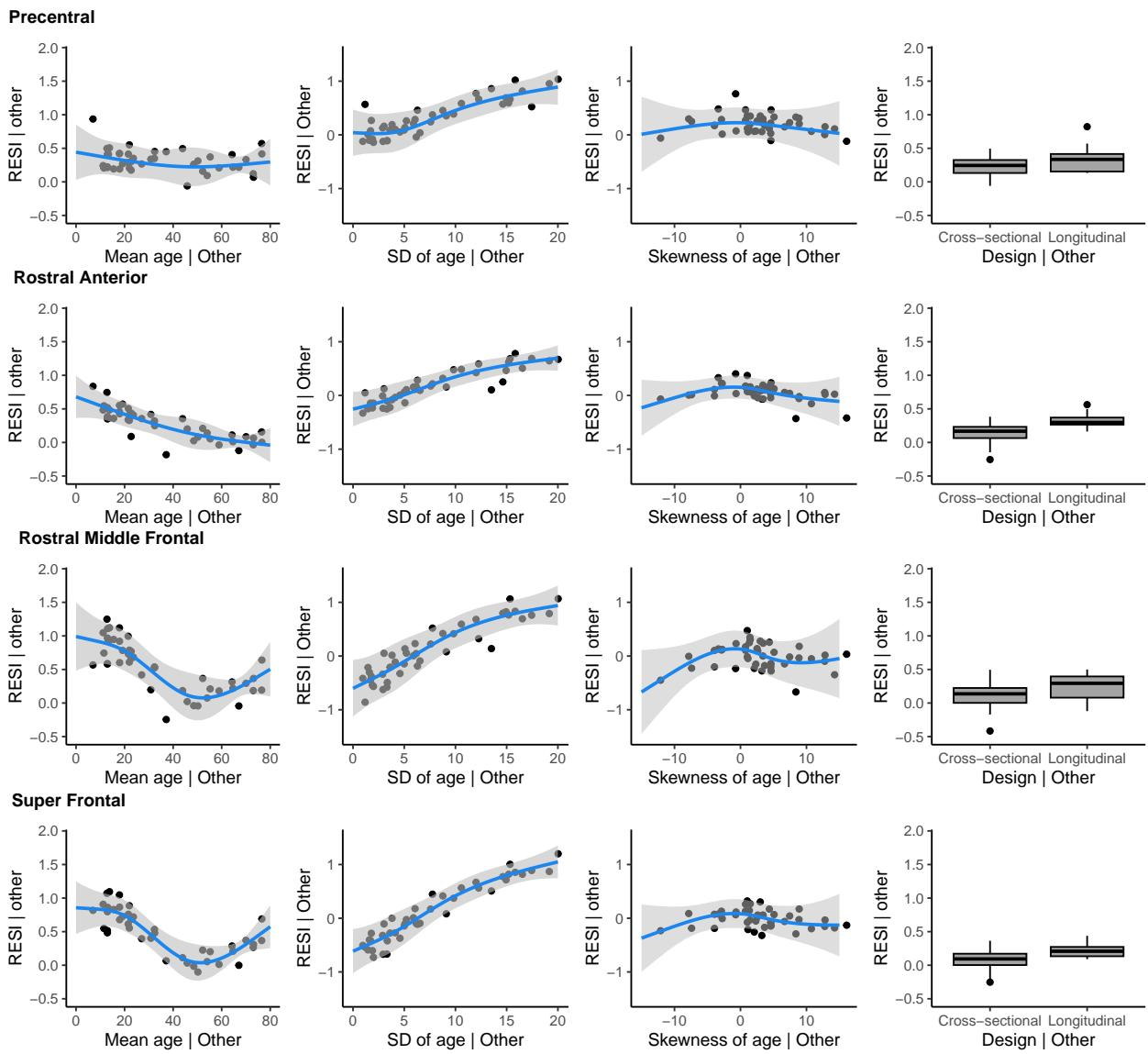

Frontal Lobe (Right hemisphere)

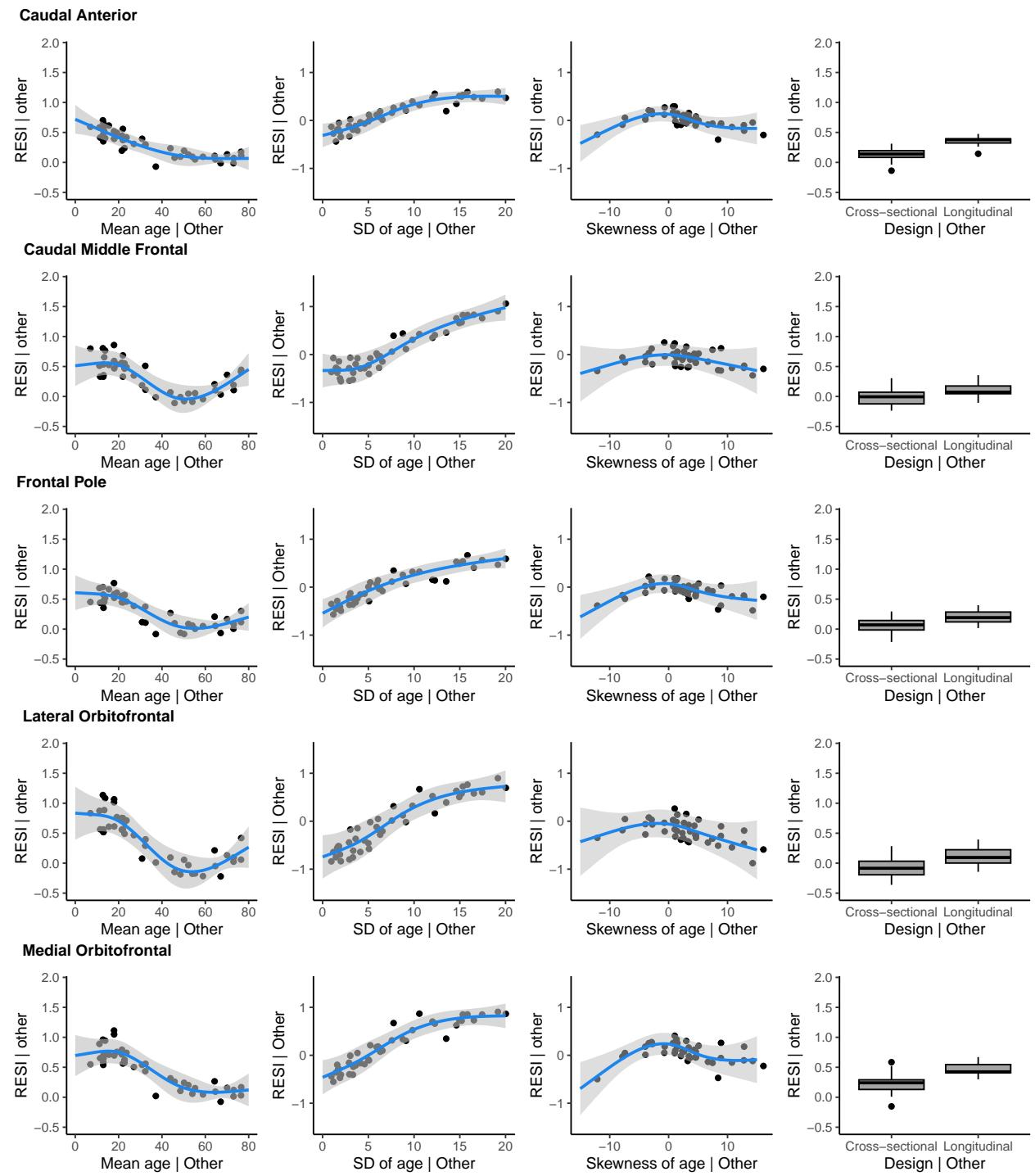

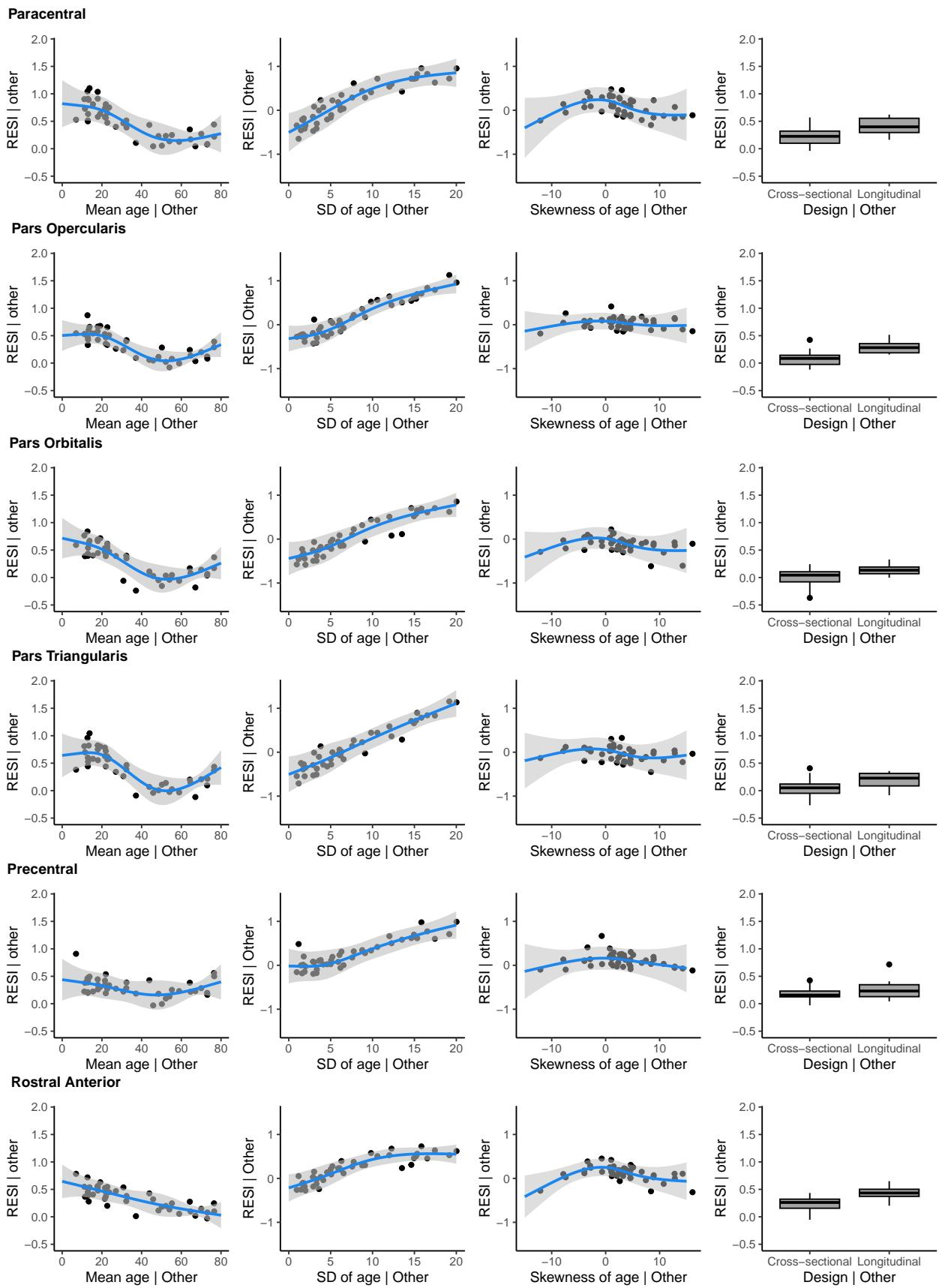

Rostral Middle Frontal

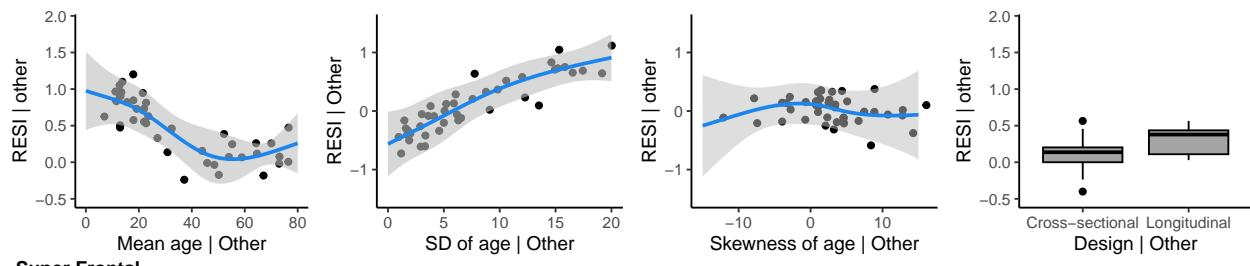

Super Frontal

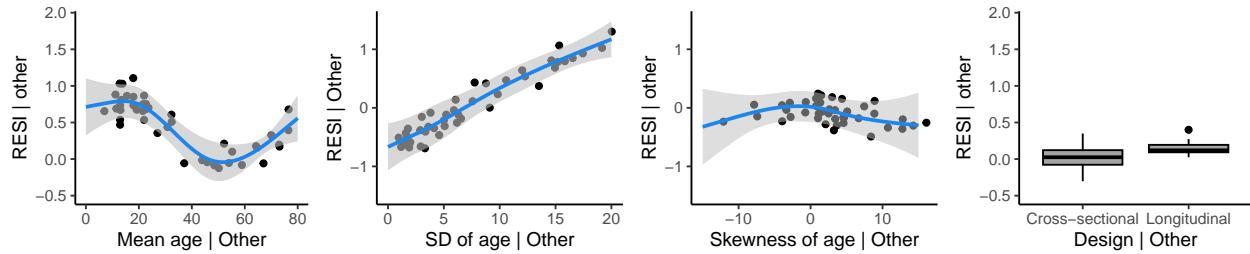

Occipital Lobe (Left hemisphere)

Cuneus



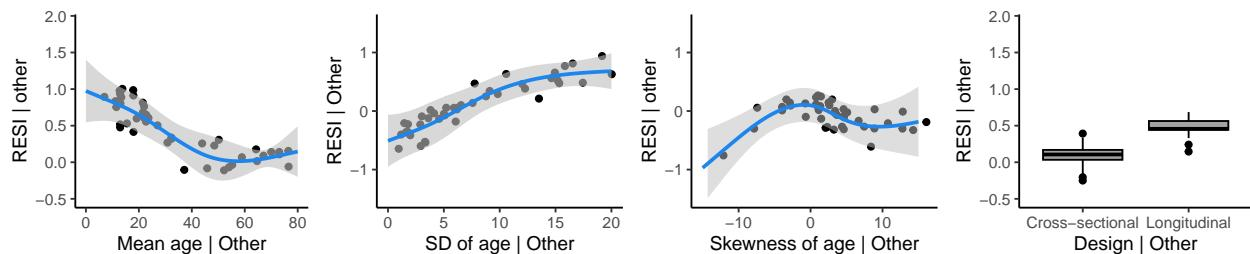

Lateral Occipital



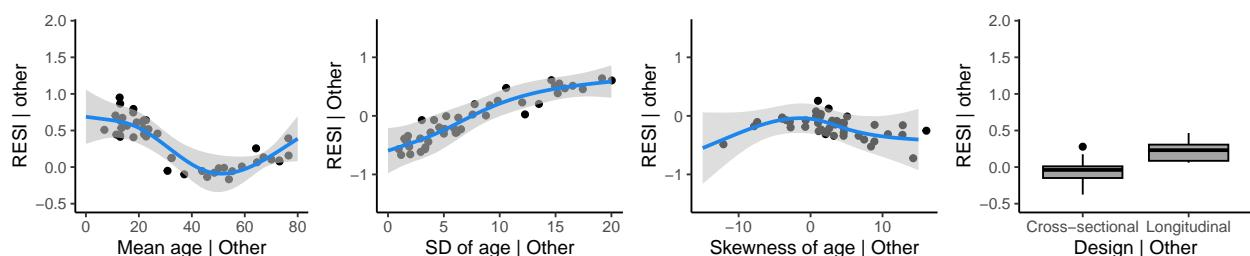

Lingual

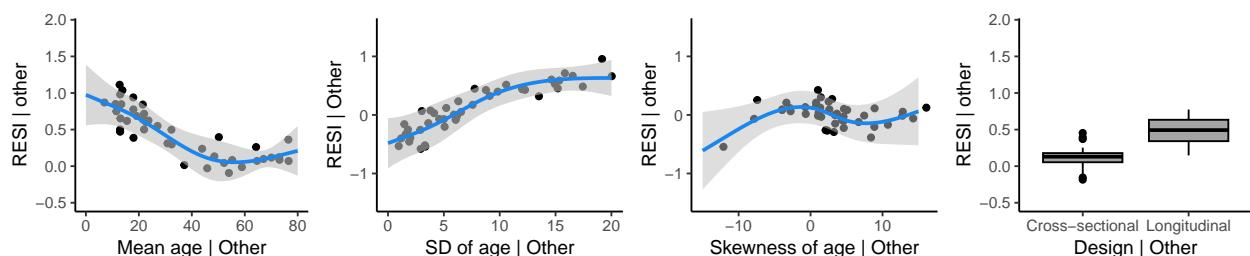

Pericalcarine

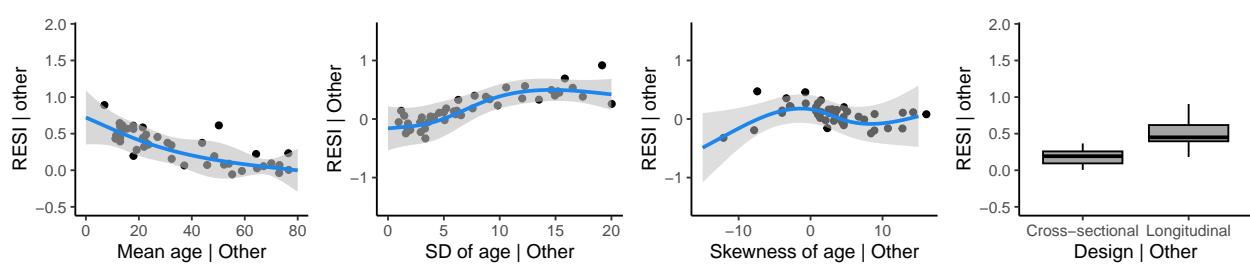

Occipital Lobe (Right hemisphere)

Cuneus



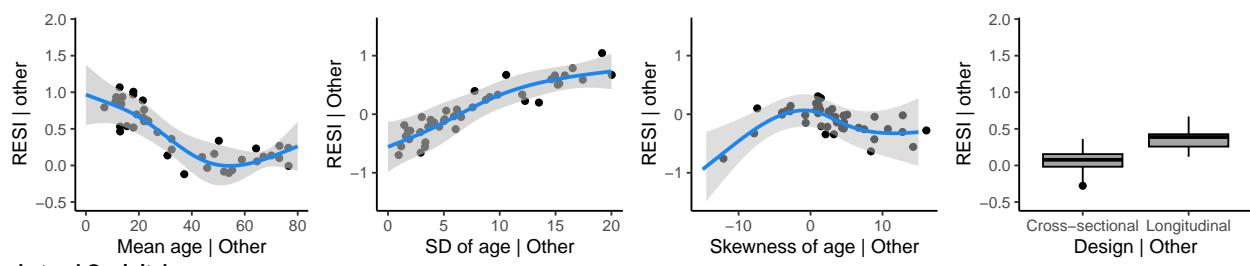

Lateral Occipital



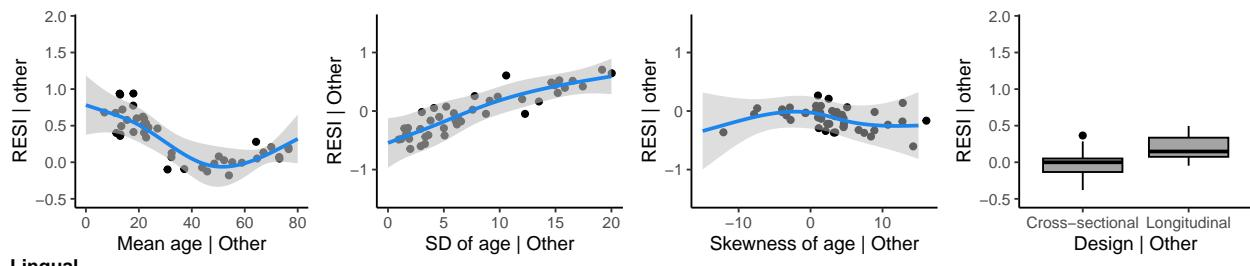

Lingual

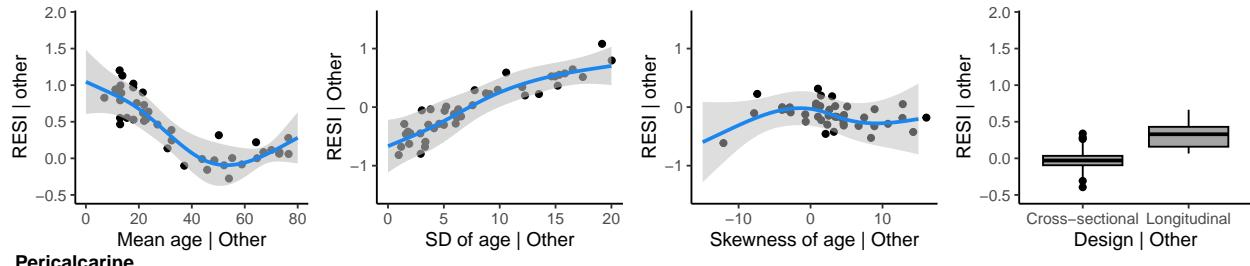

Pericalcarine

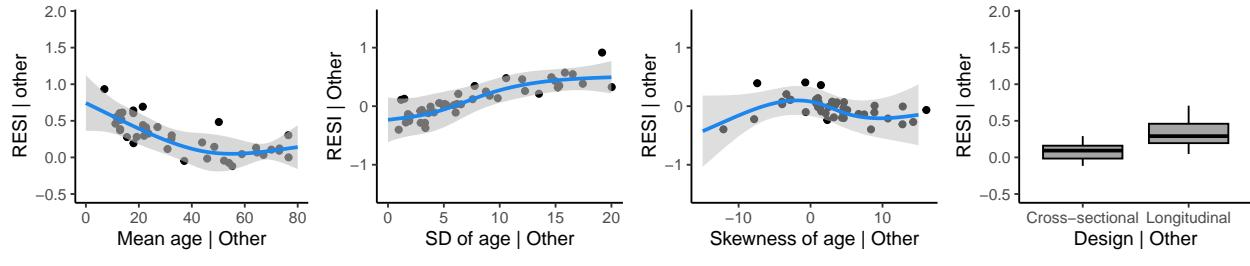

Parietal Lobe (Left hemisphere)

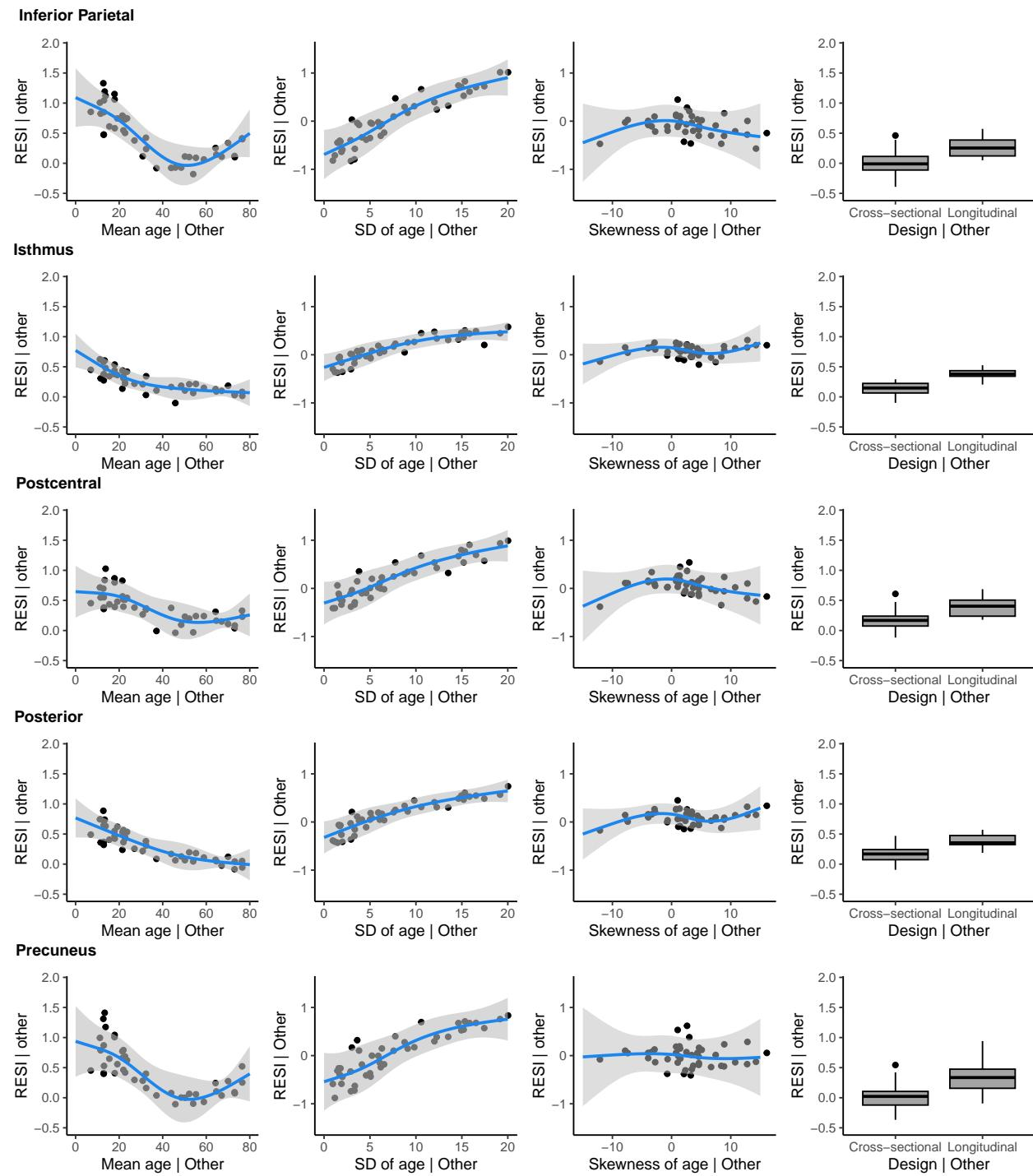

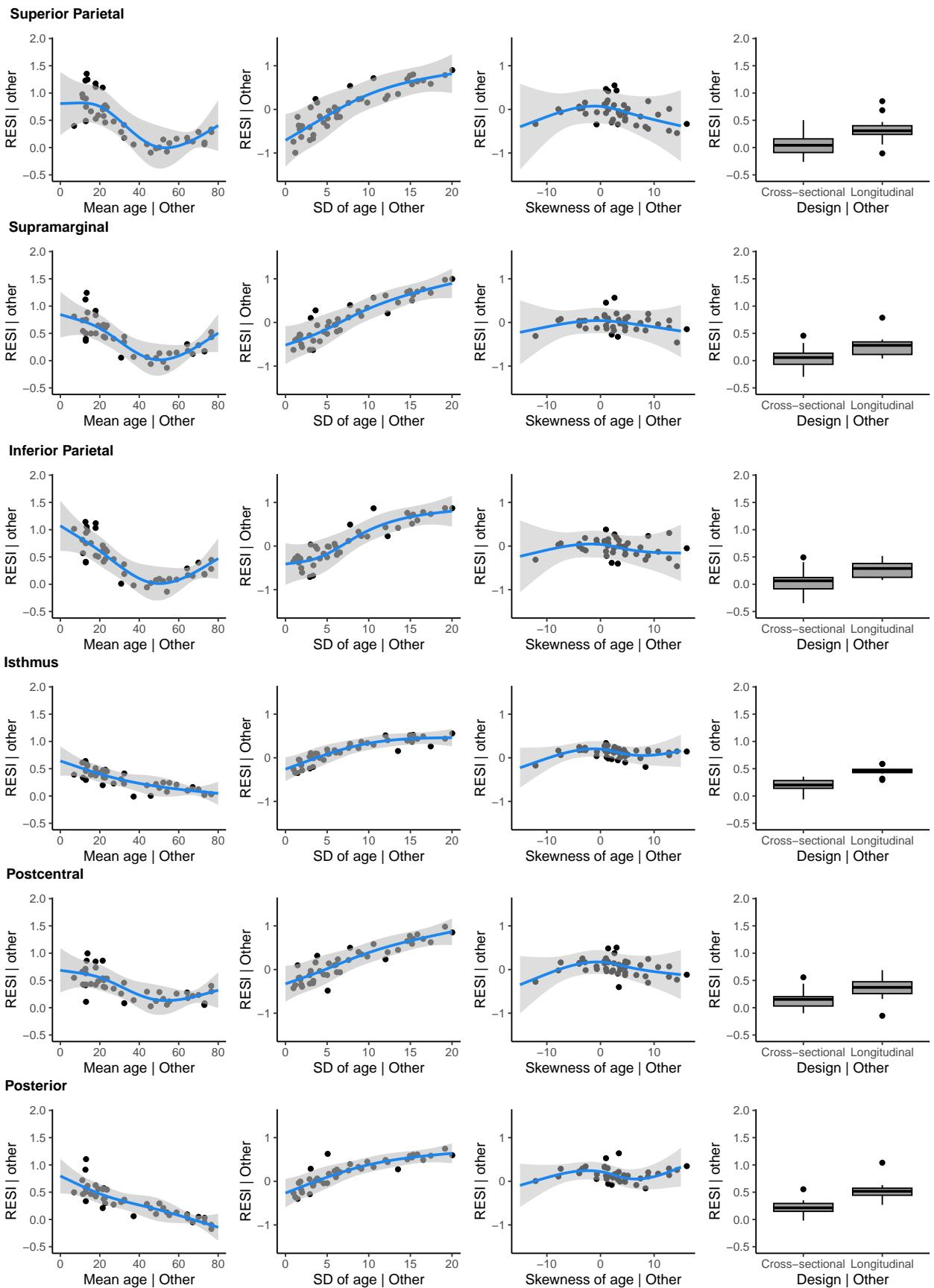

Precuneus



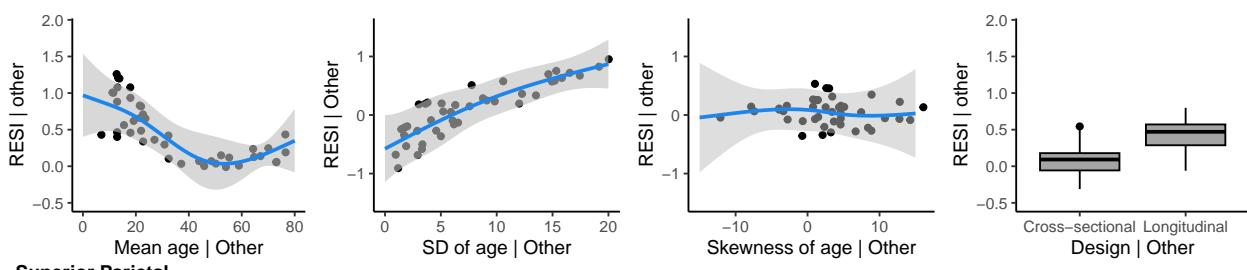

Superior Parietal

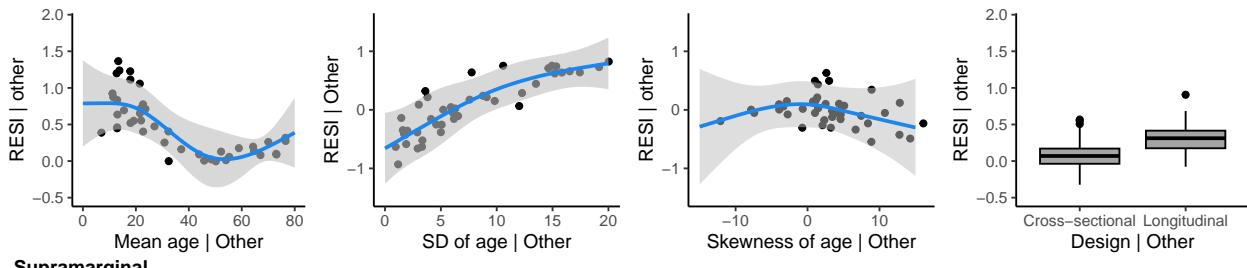

Supramarginal

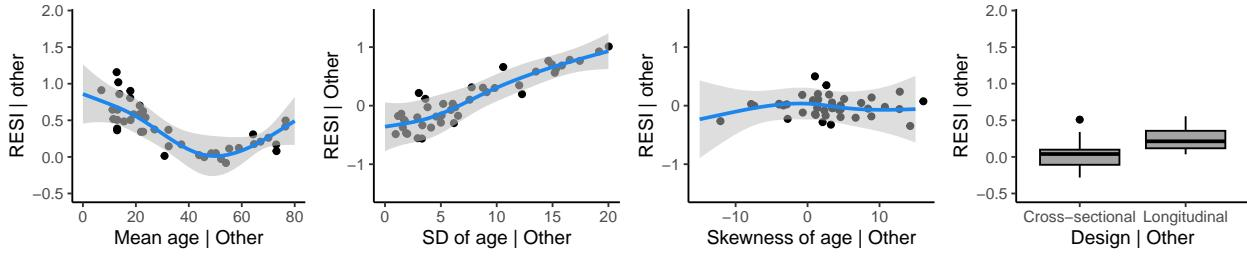

Temporal Lobe (Left hemisphere)

Banks of the Superior Temporal Sulcus

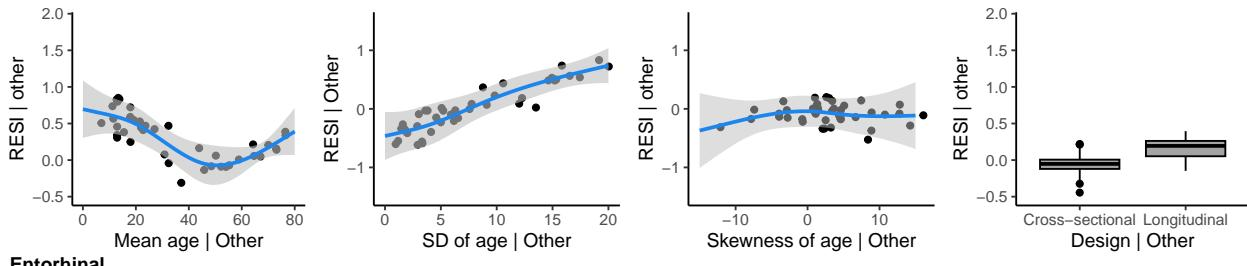

Entorhinal

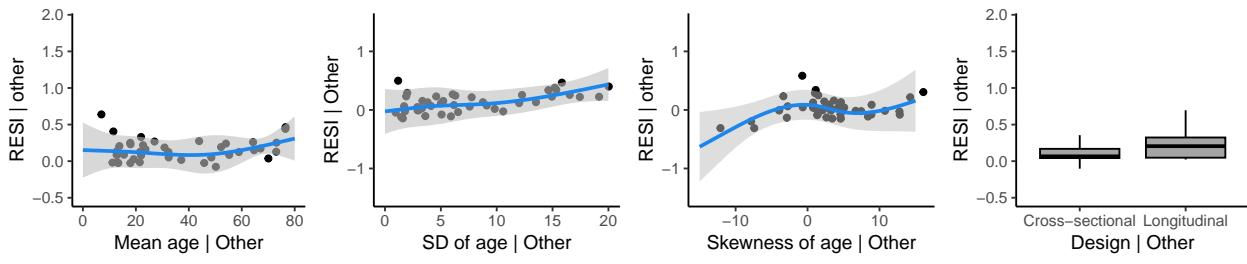

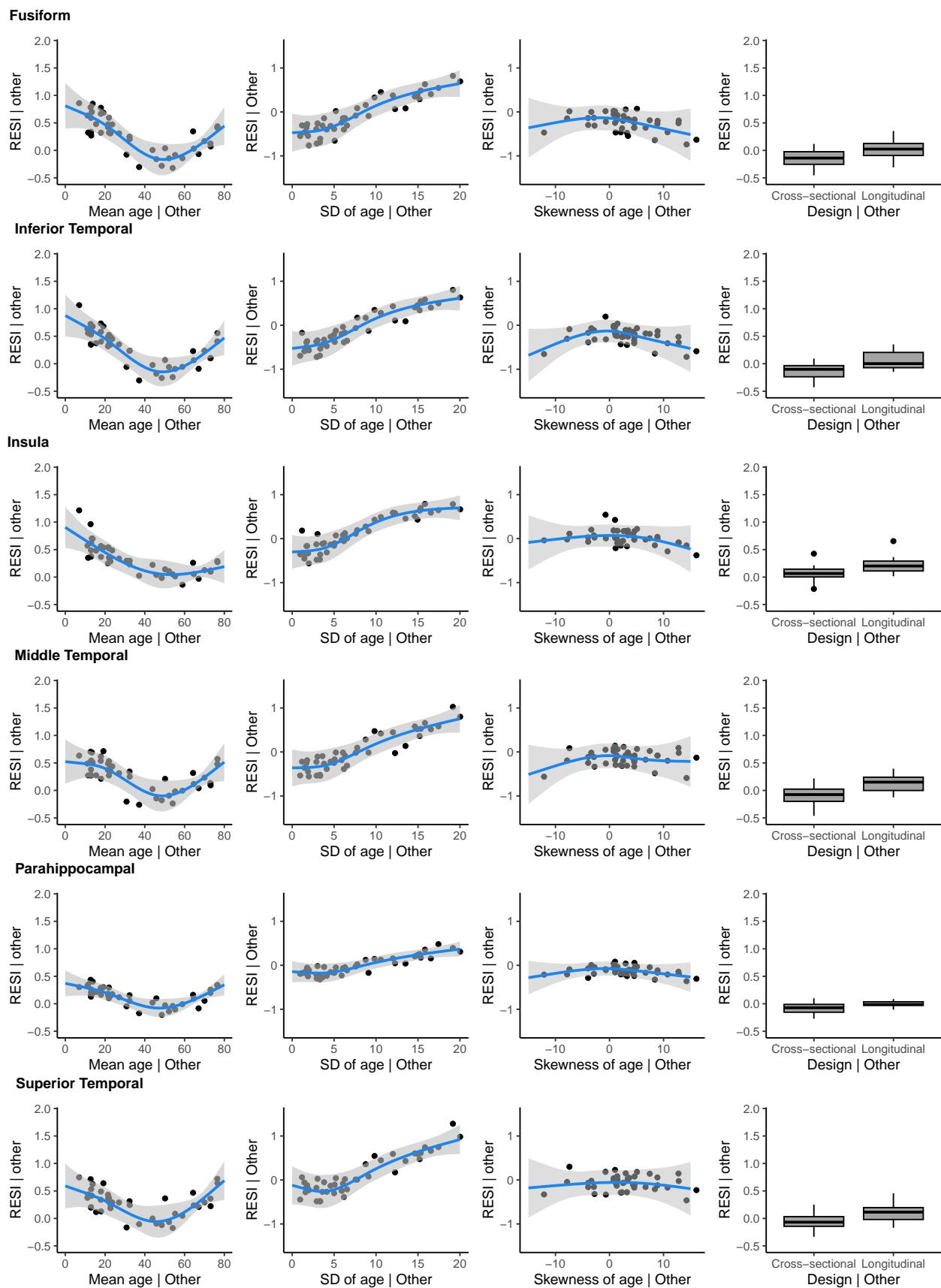

Temporal Pole

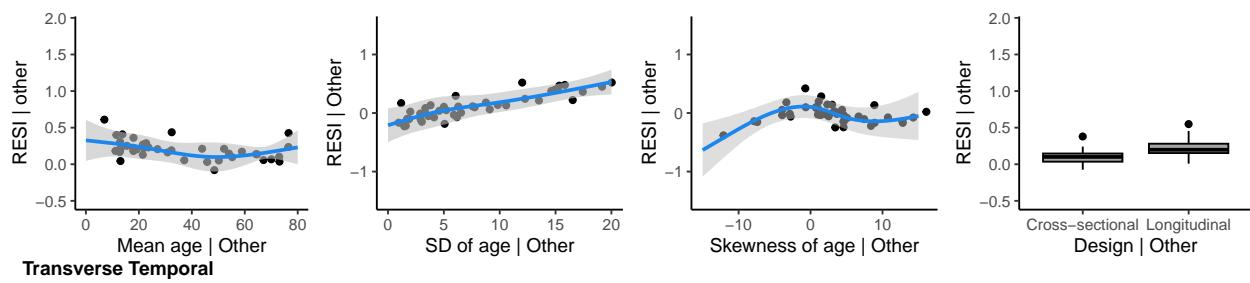

Transverse Temporal

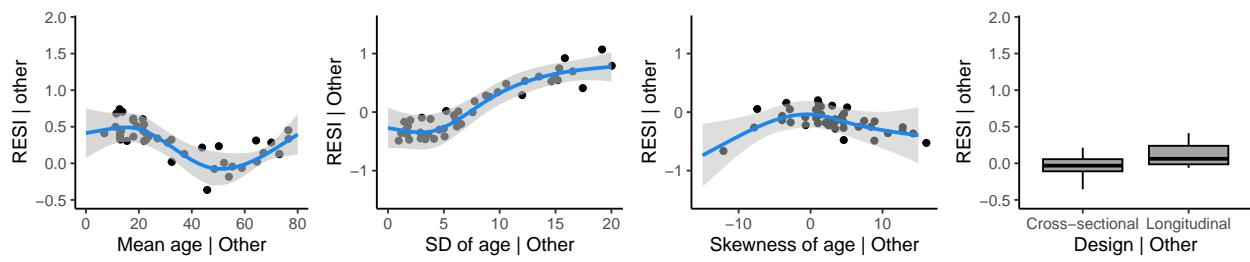

Temporal Lobe (Right hemisphere)

Banks of the Superior Temporal Sulcus

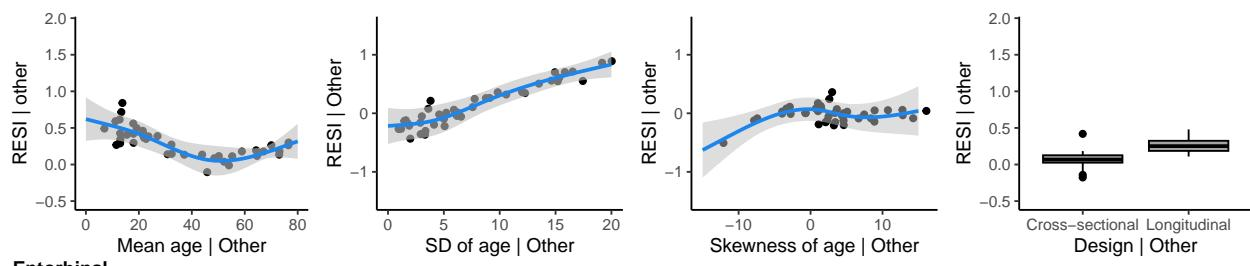

Entorhinal

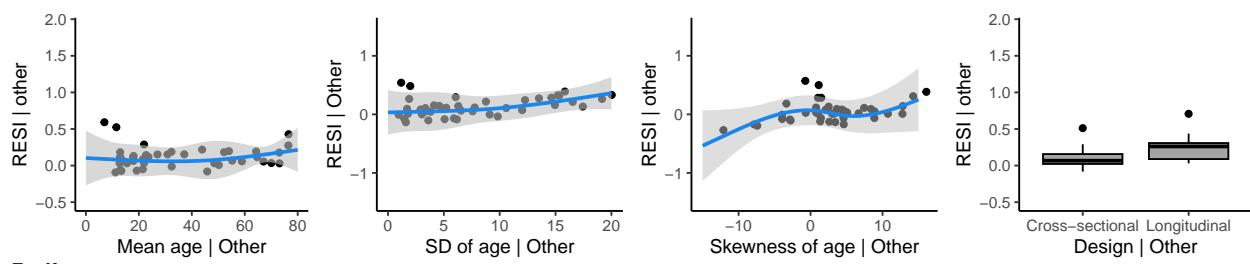

Fusiform





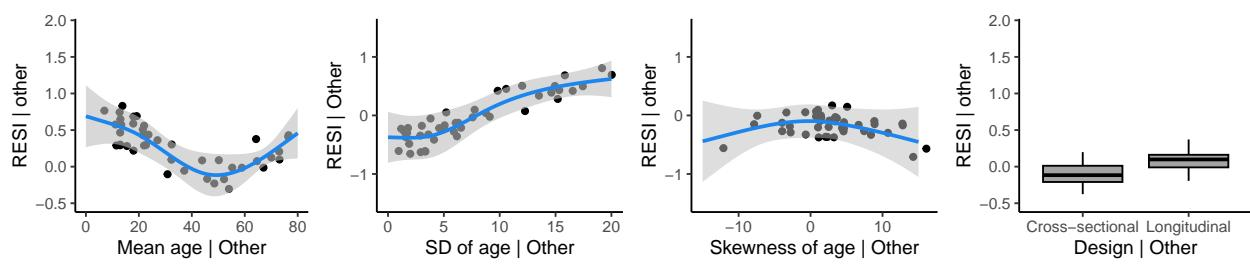

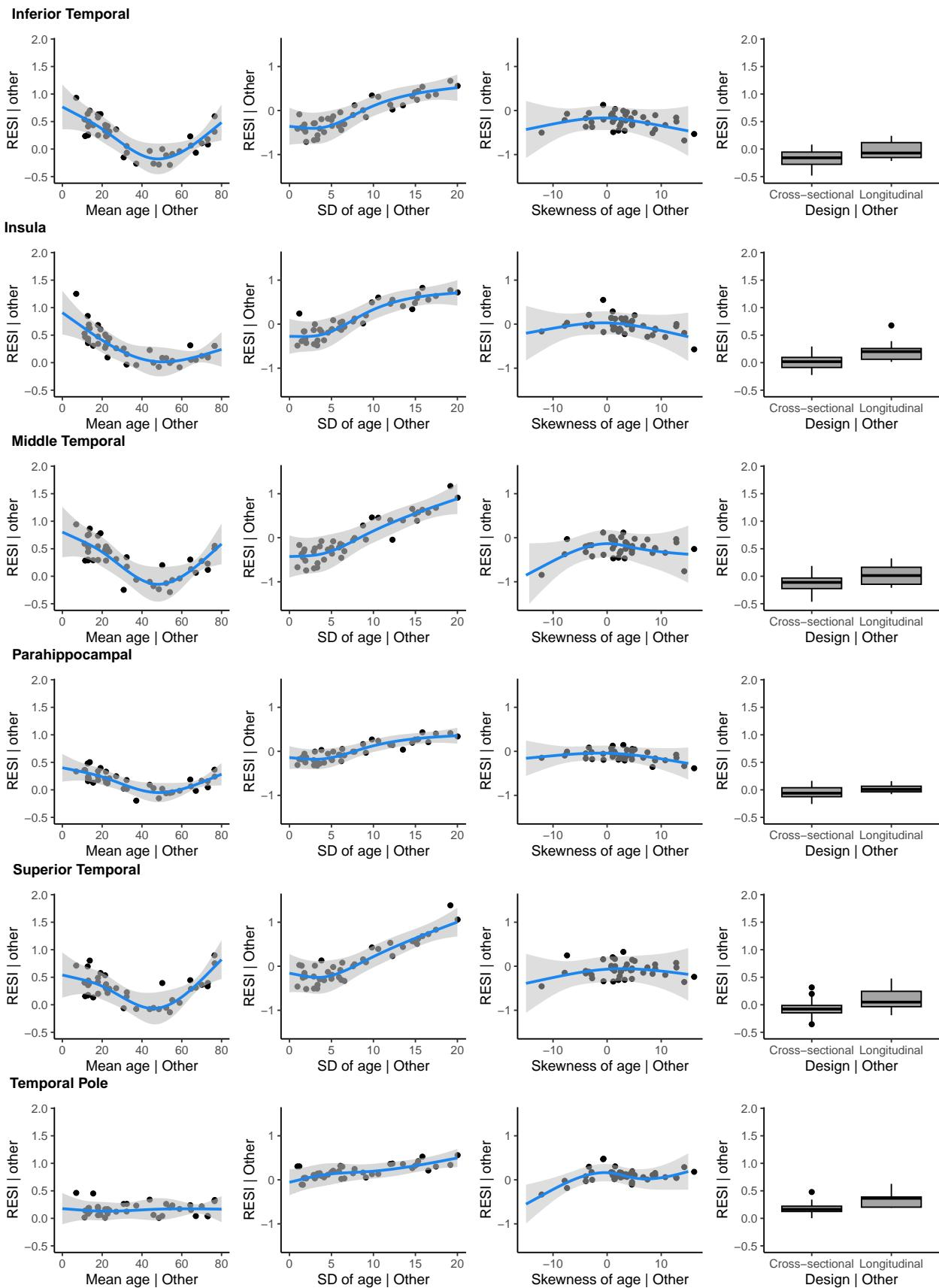

Transverse Temporal



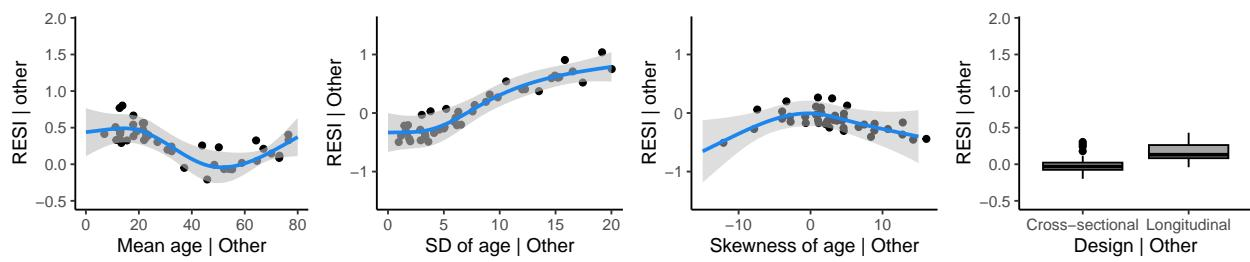

Gray Matter Volume (GMV)

Frontal Lobe (Left hemisphere)

Caudal Anterior



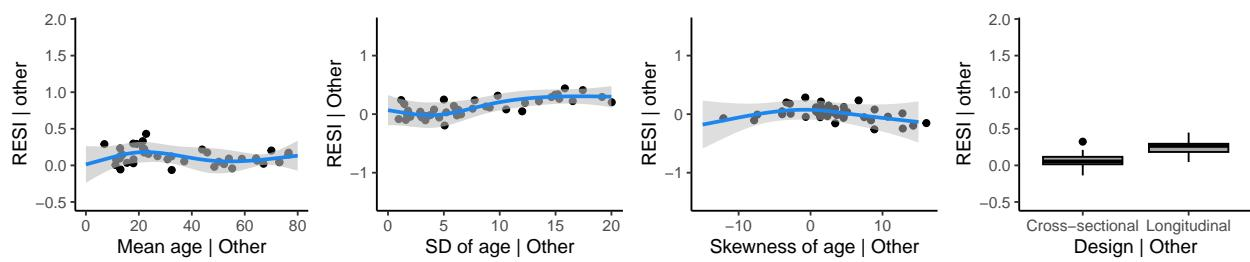

Caudal Middle Frontal

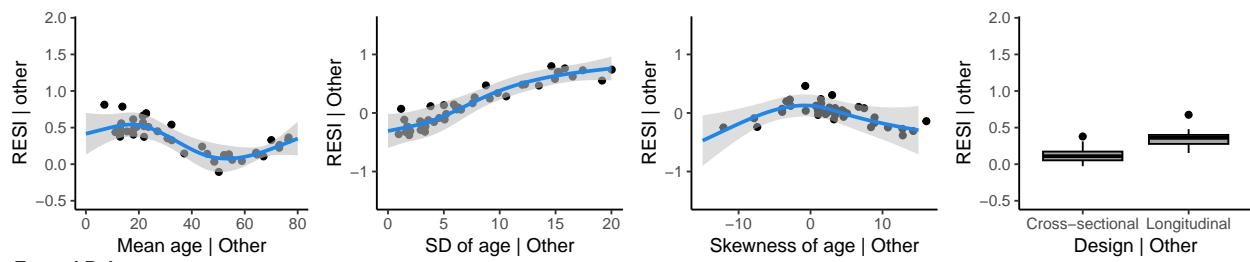

Frontal Pole

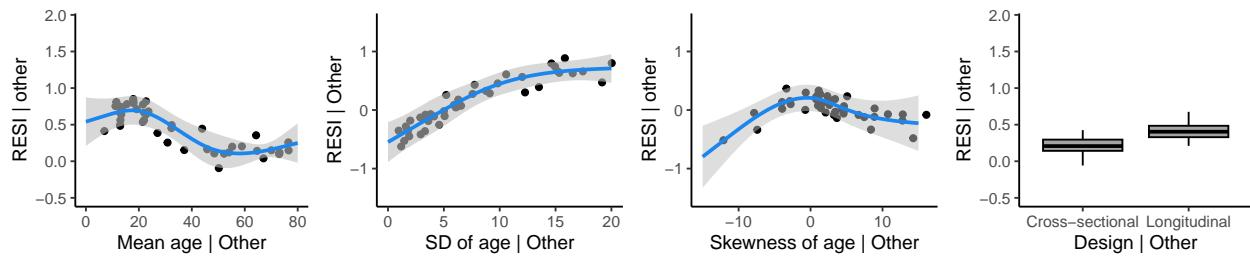

Lateral Orbitofrontal

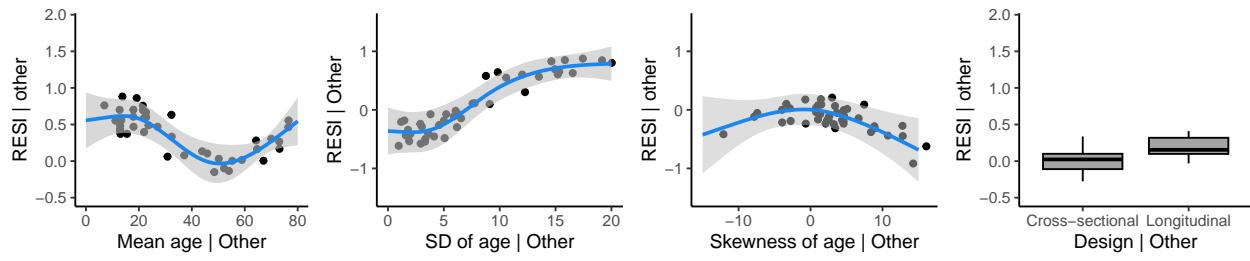

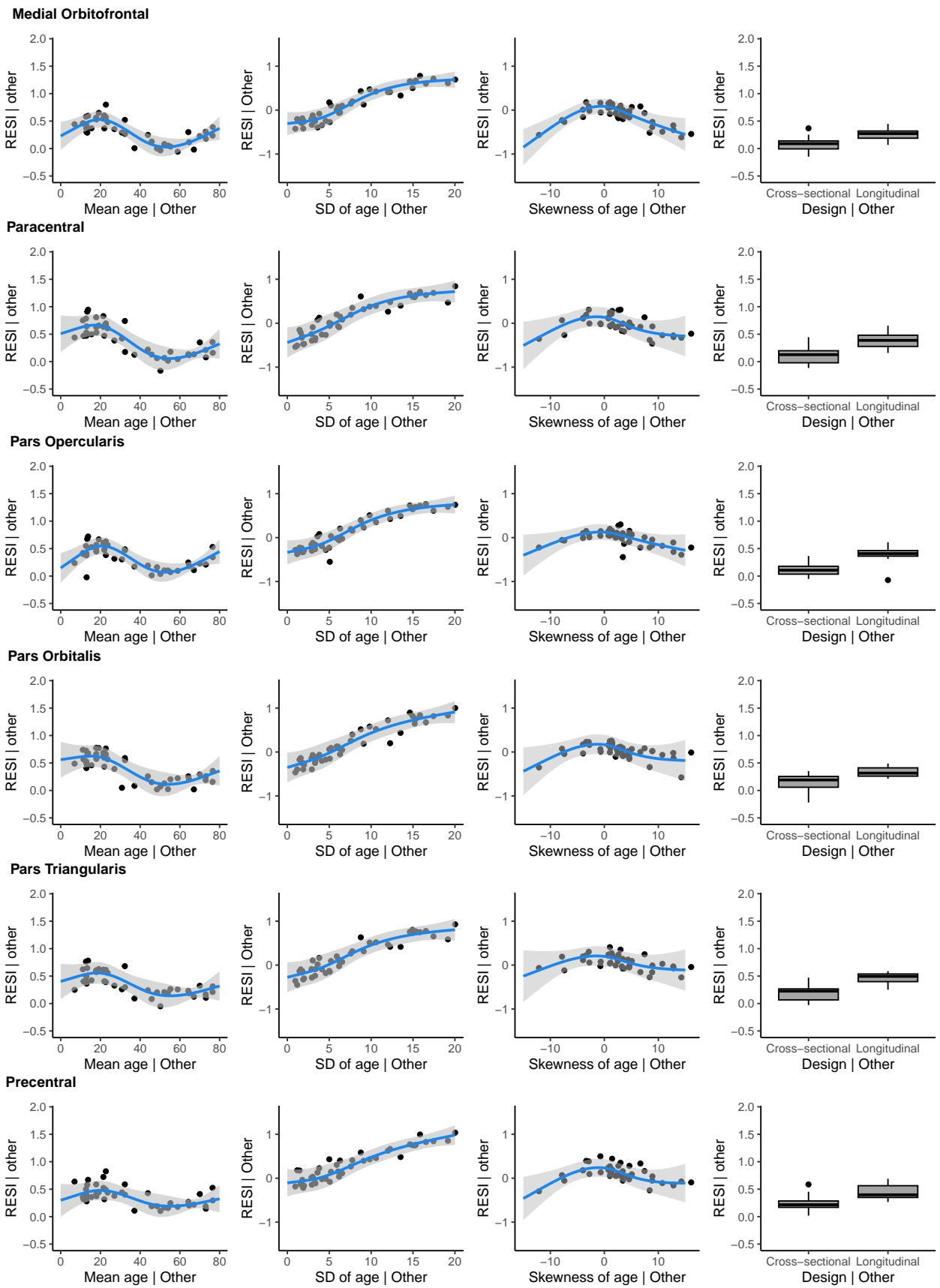

Rostral Anterior



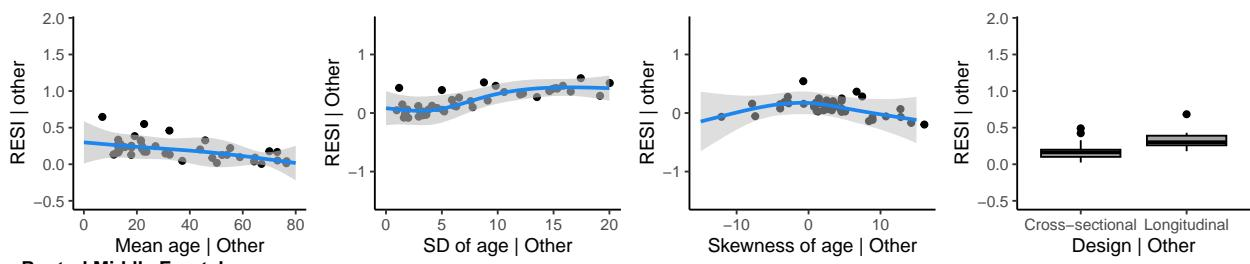

Rostral Middle Frontal

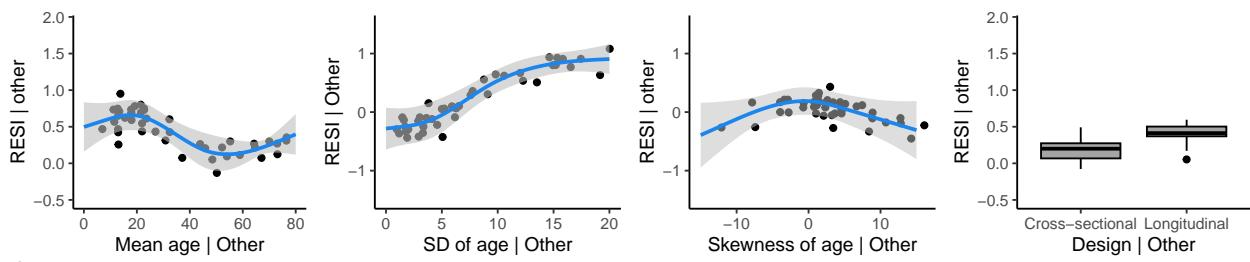

Super Frontal

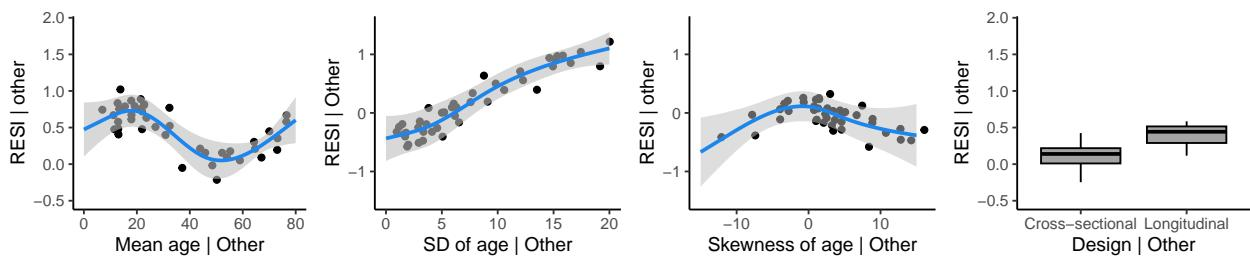

Frontal Lobe (Right hemisphere)

Caudal Anterior



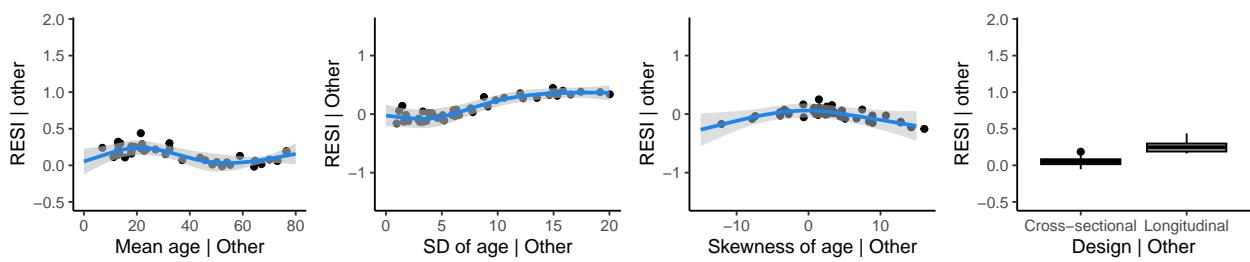

Caudal Middle Frontal

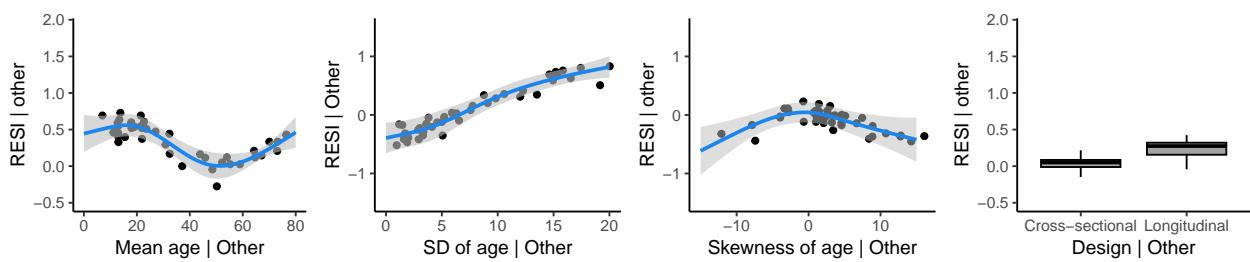

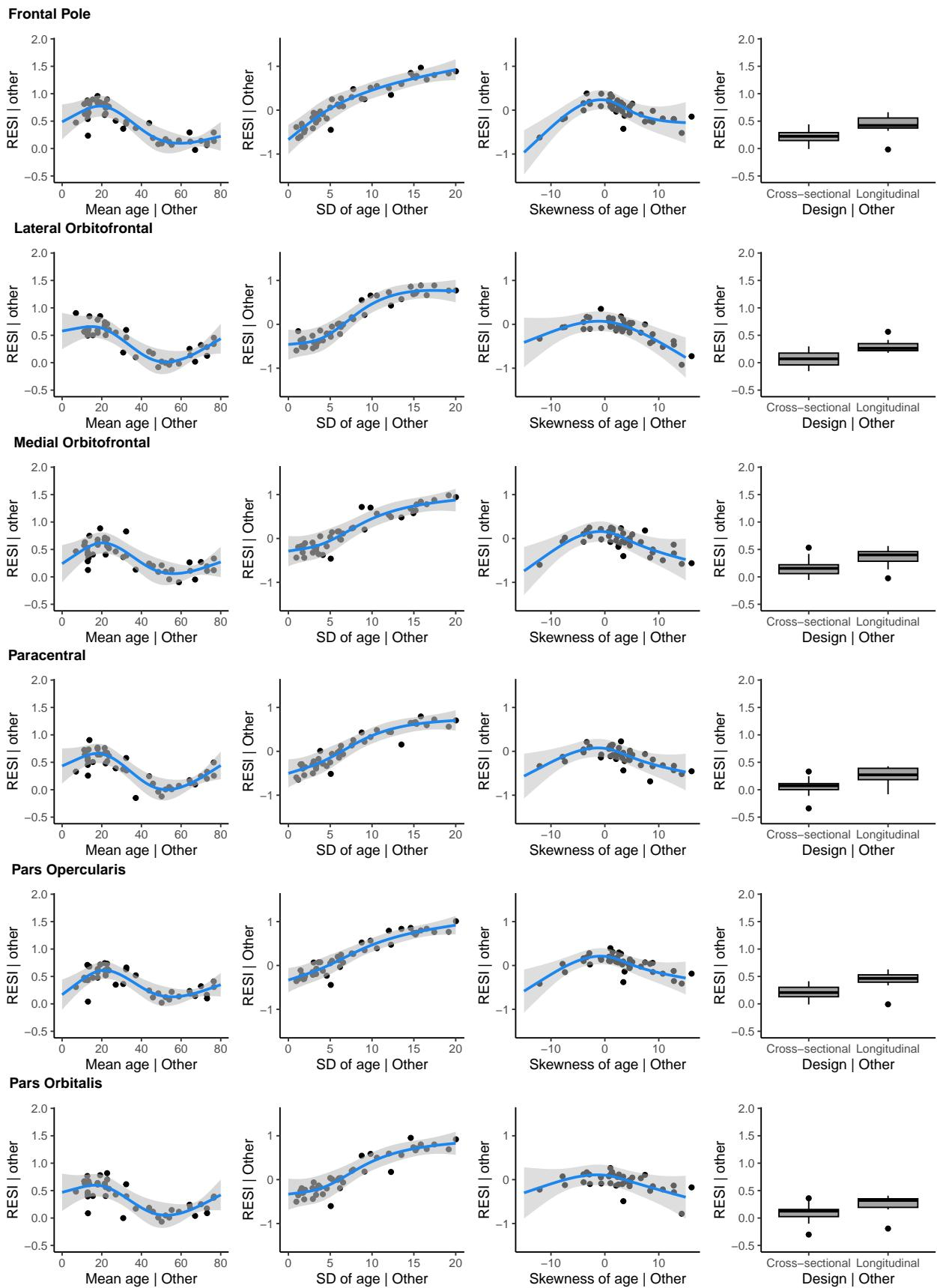

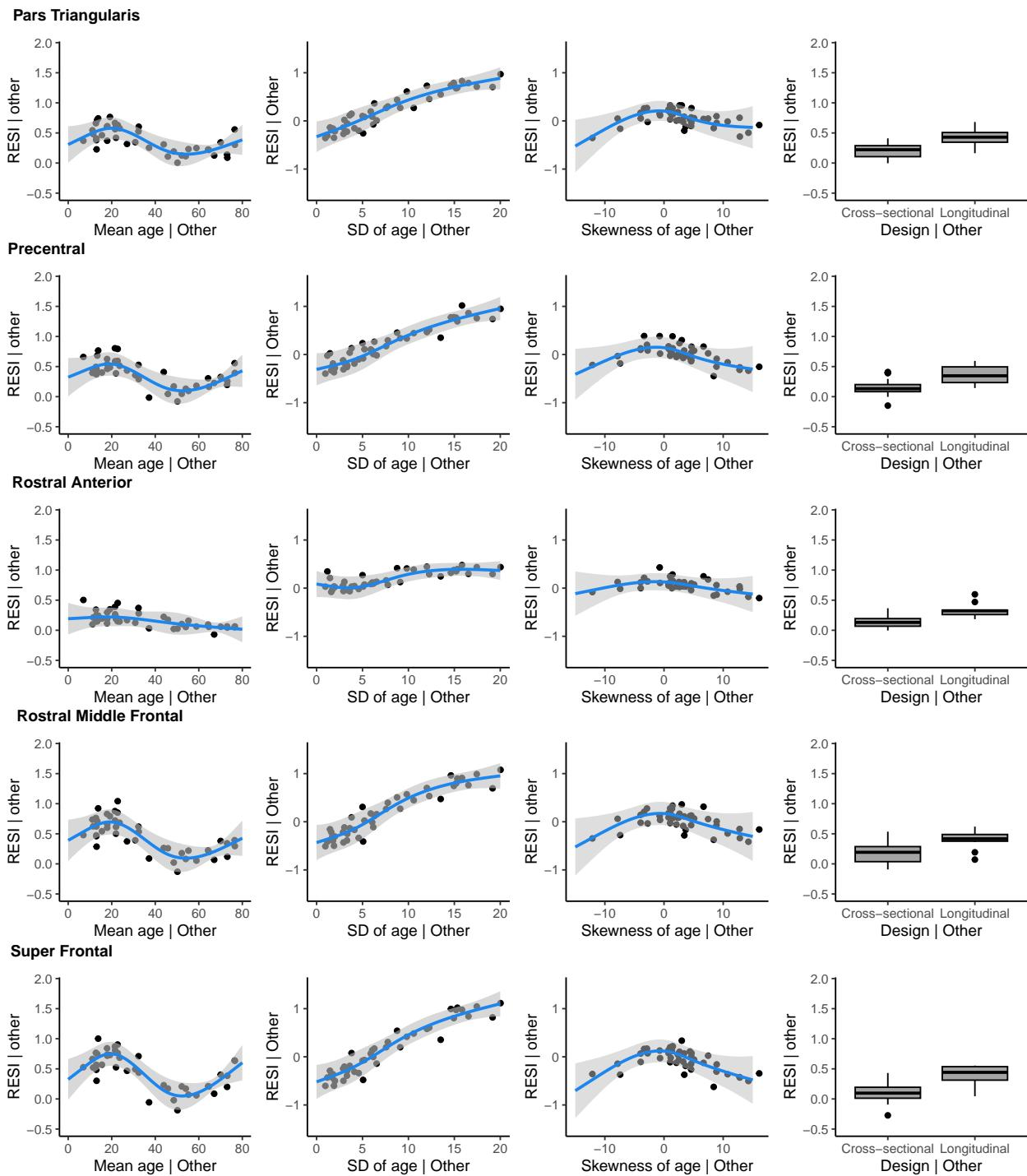

Occipital Lobe (Left hemisphere)

Cuneus



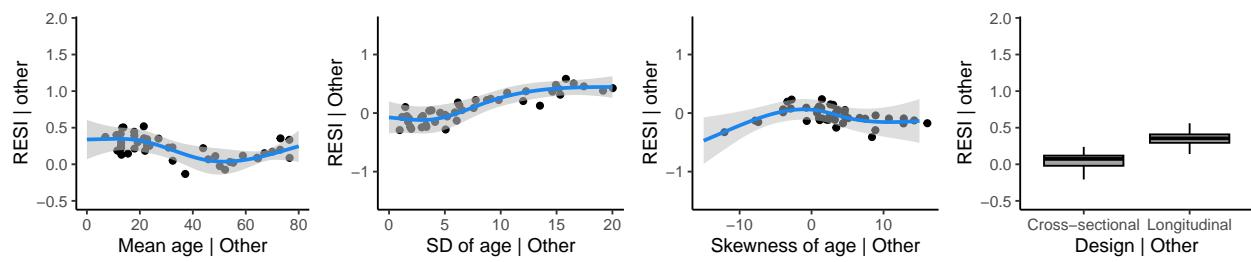

Lateral Occipital



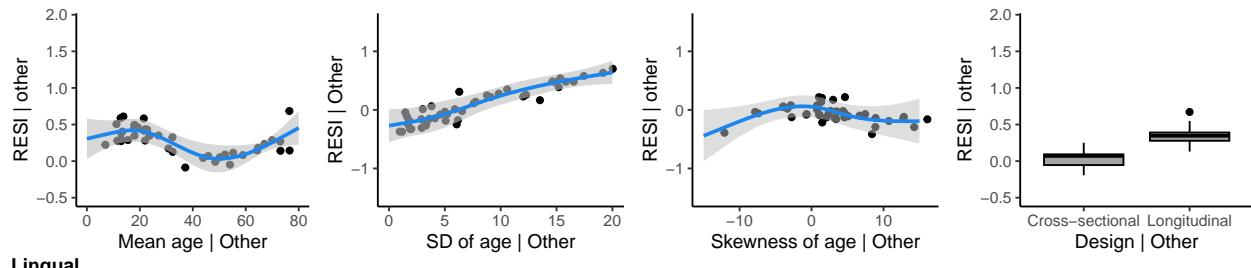

Lingual



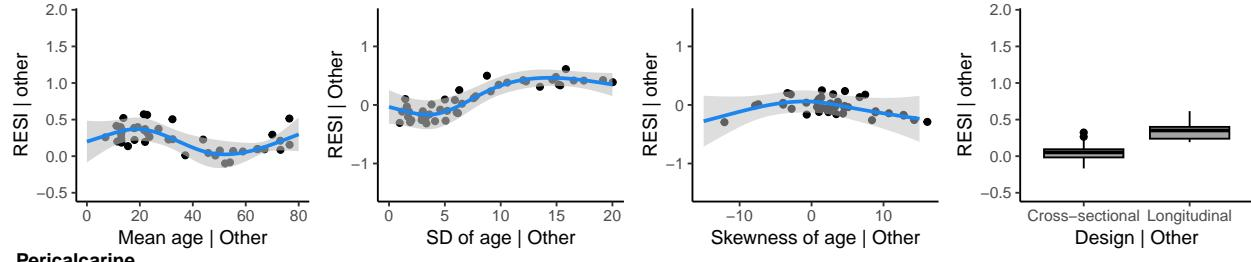

Pericalcarine



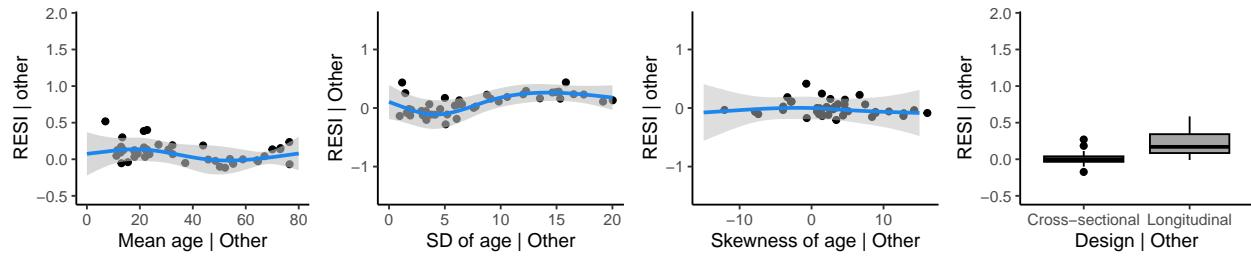

Occipital Lobe (Right hemisphere)



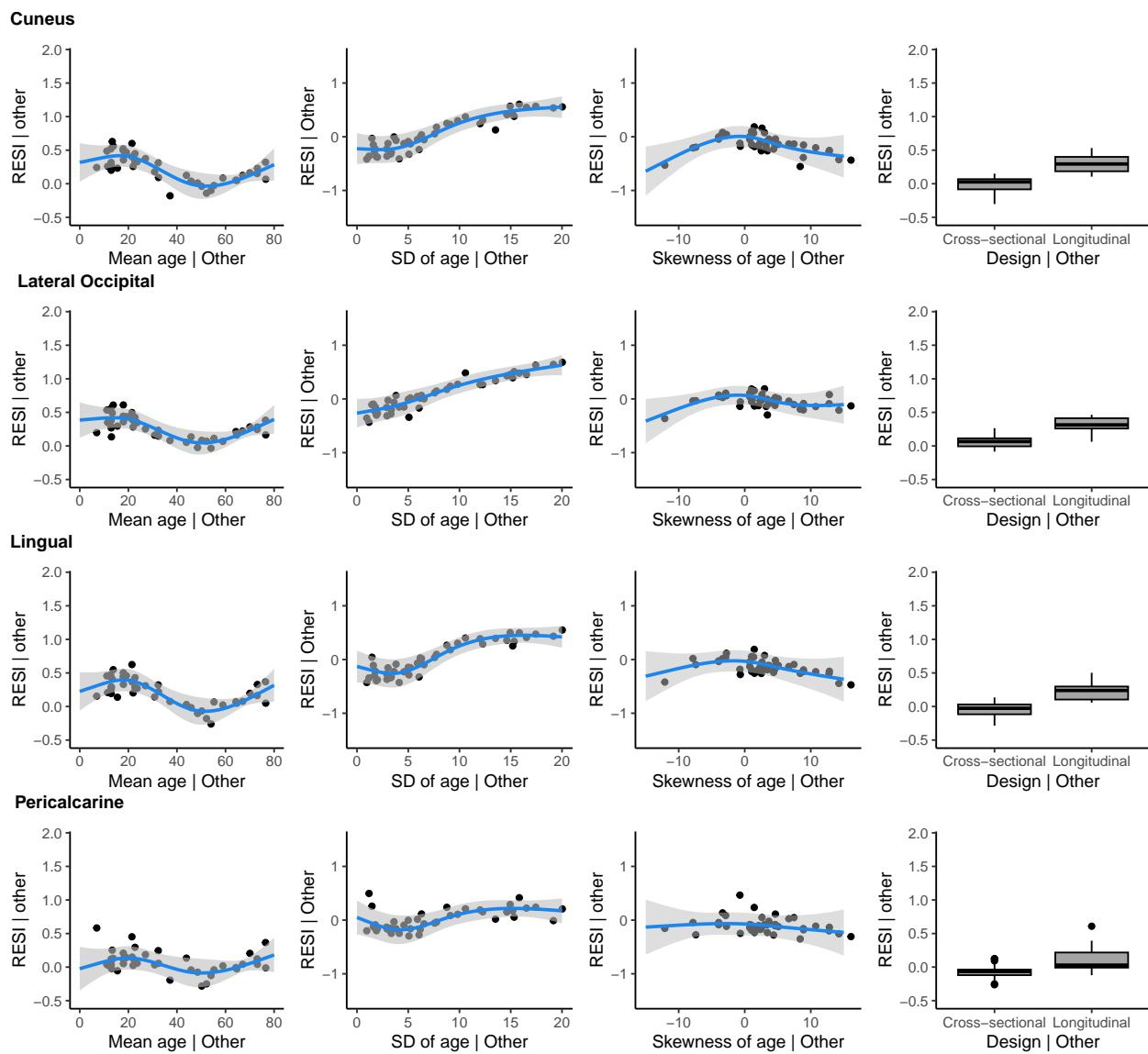

Parietal Lobe (Left hemisphere)

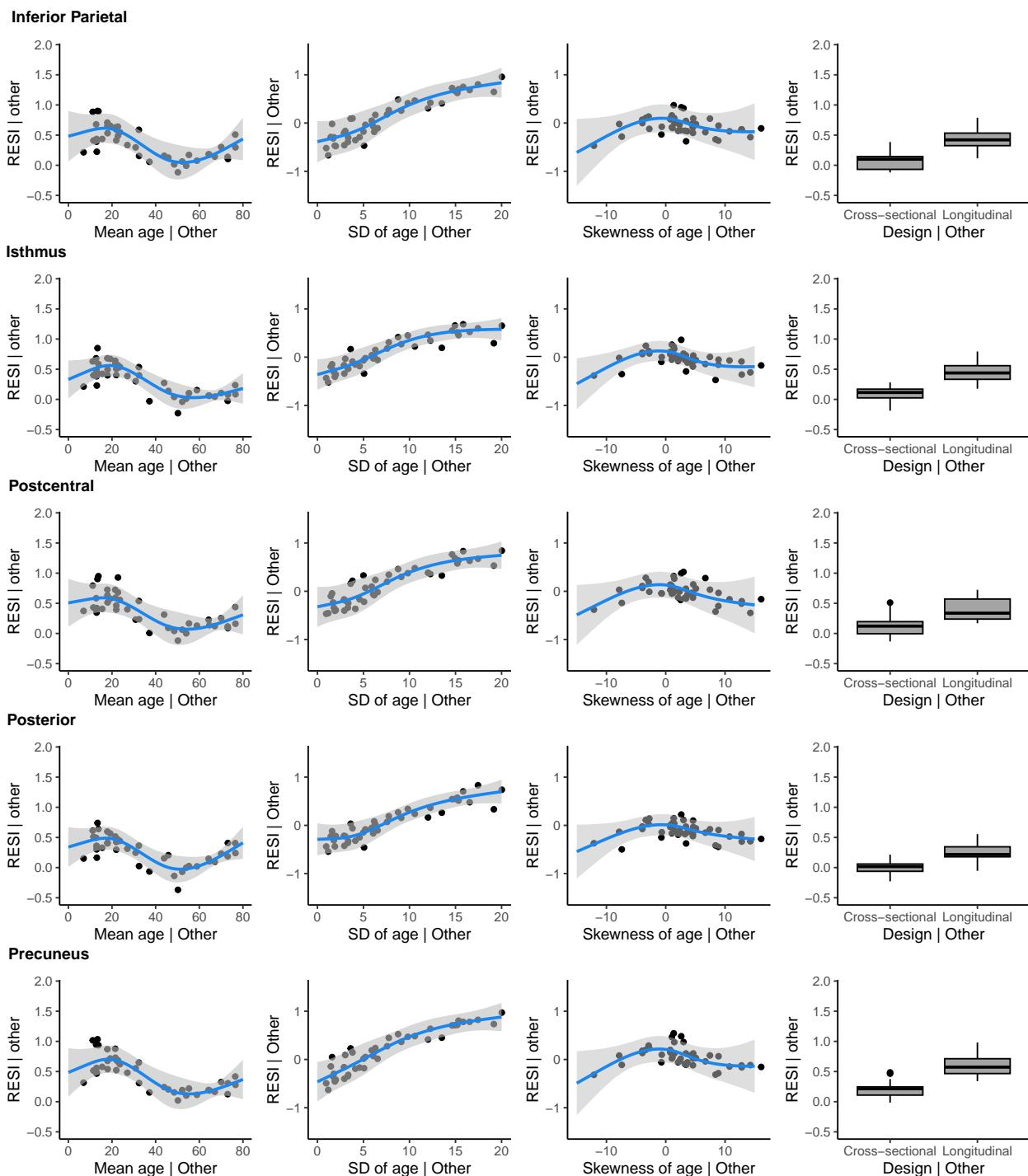

Superior Parietal

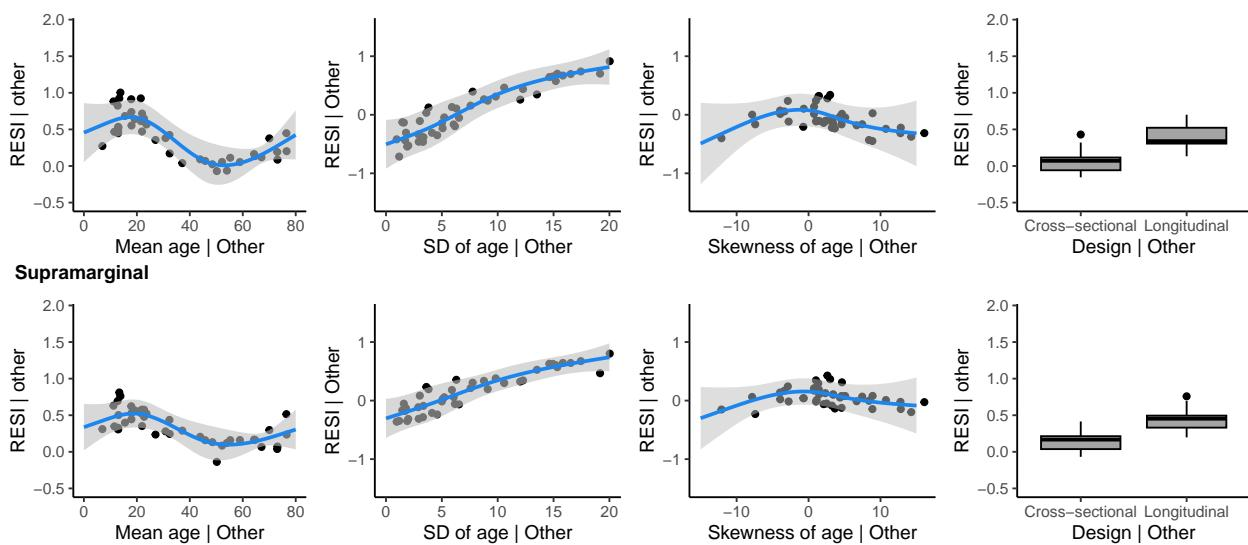

Parietal Lobe (Right hemisphere)

Inferior Parietal

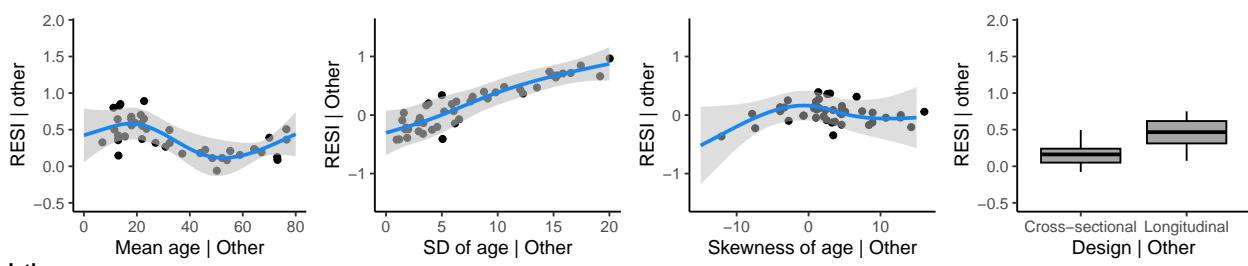

Isthmus

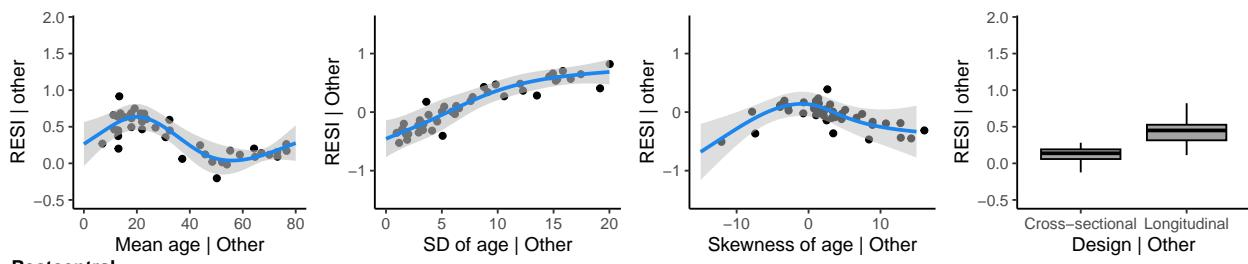

Postcentral





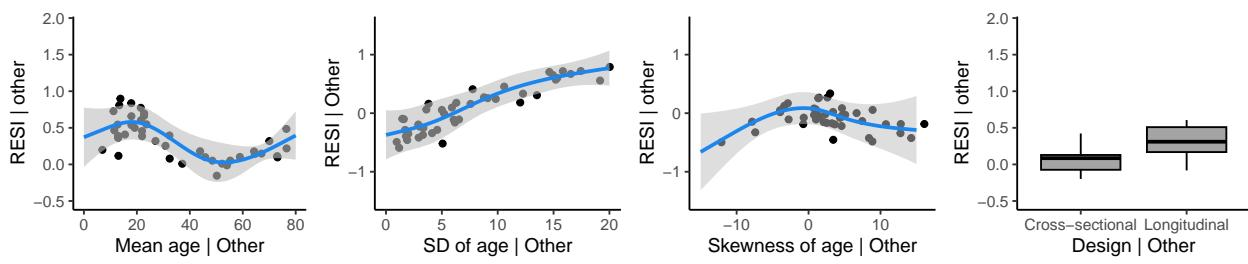

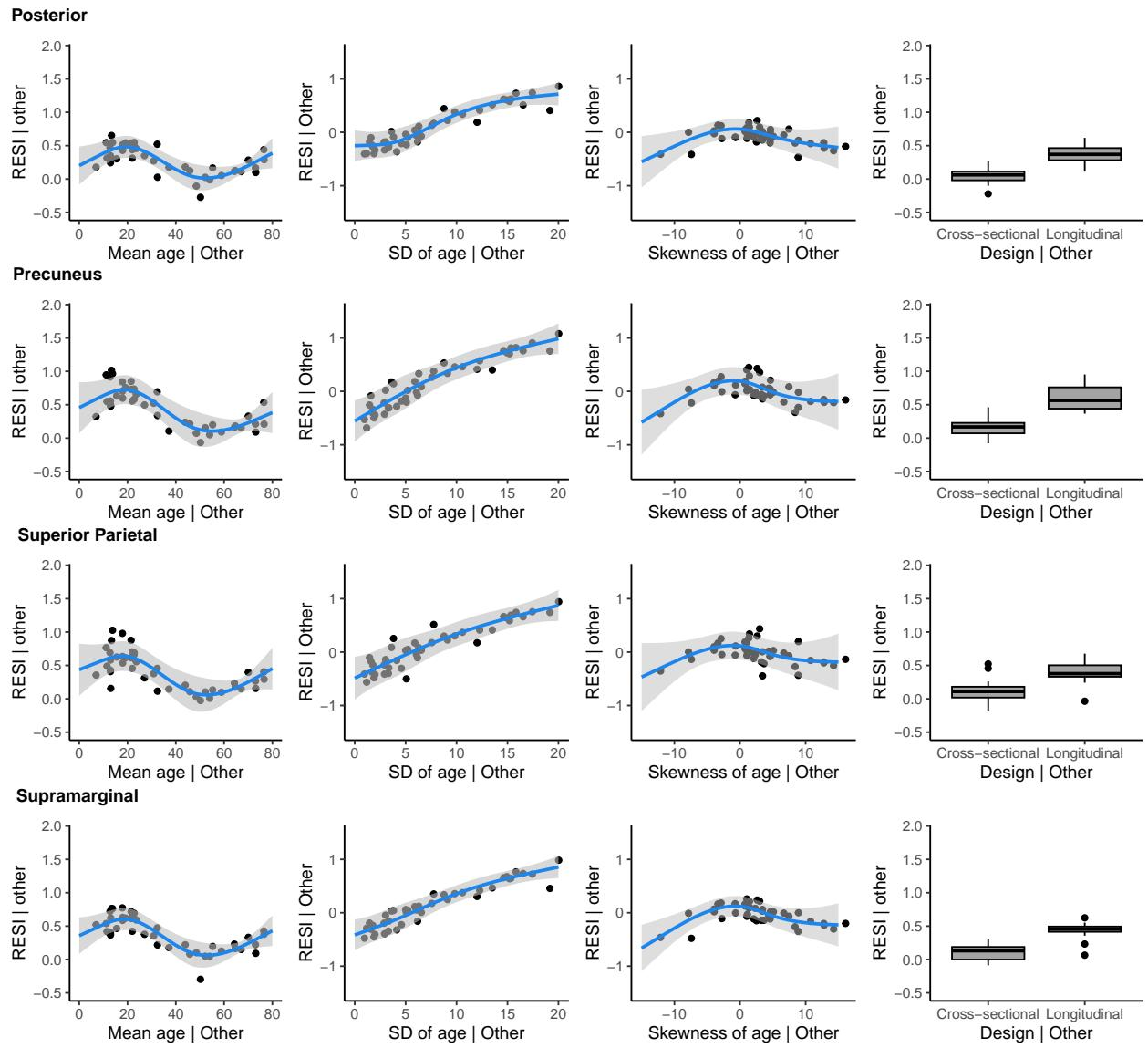

Temporal Lobe (Left hemisphere)





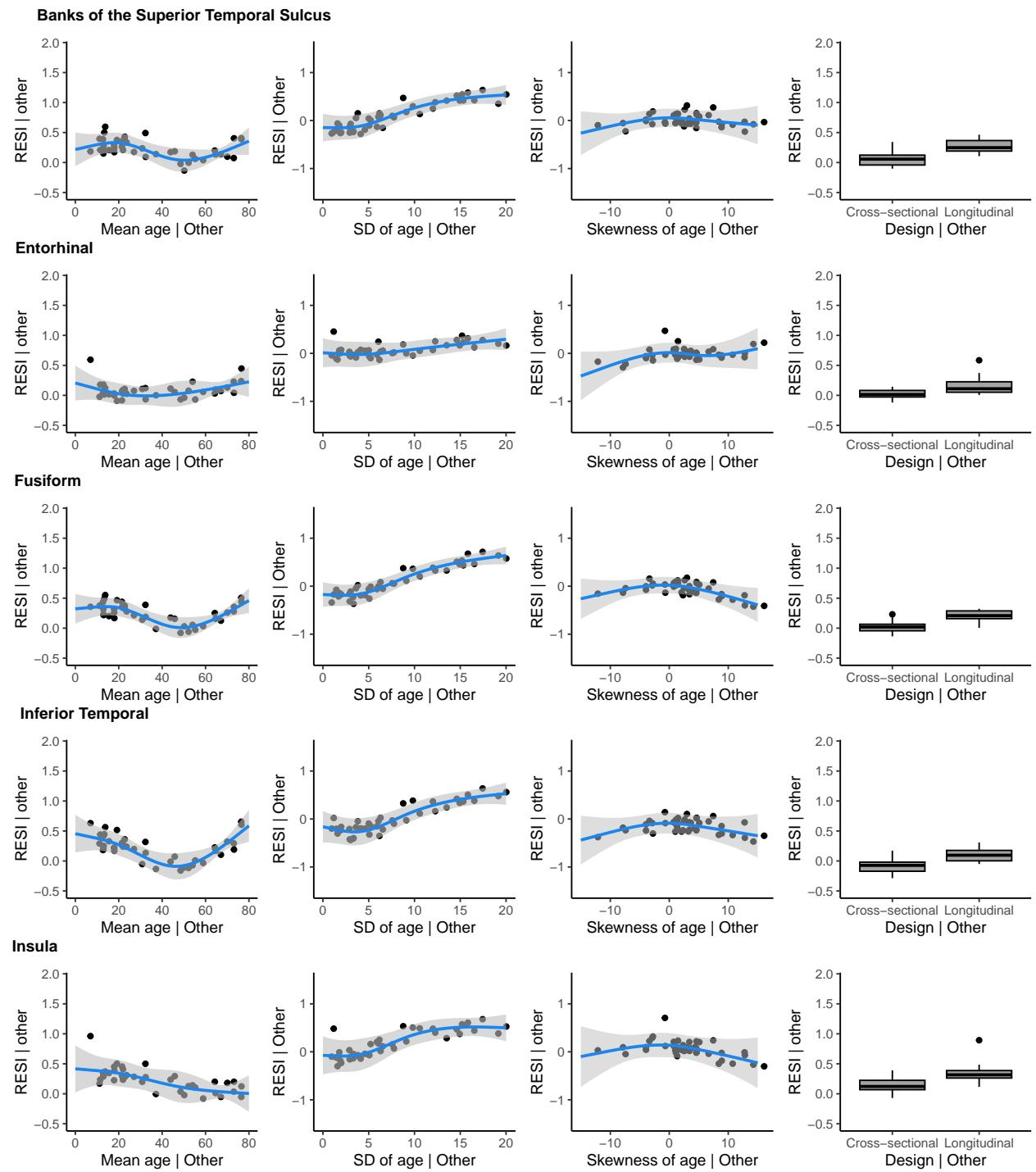

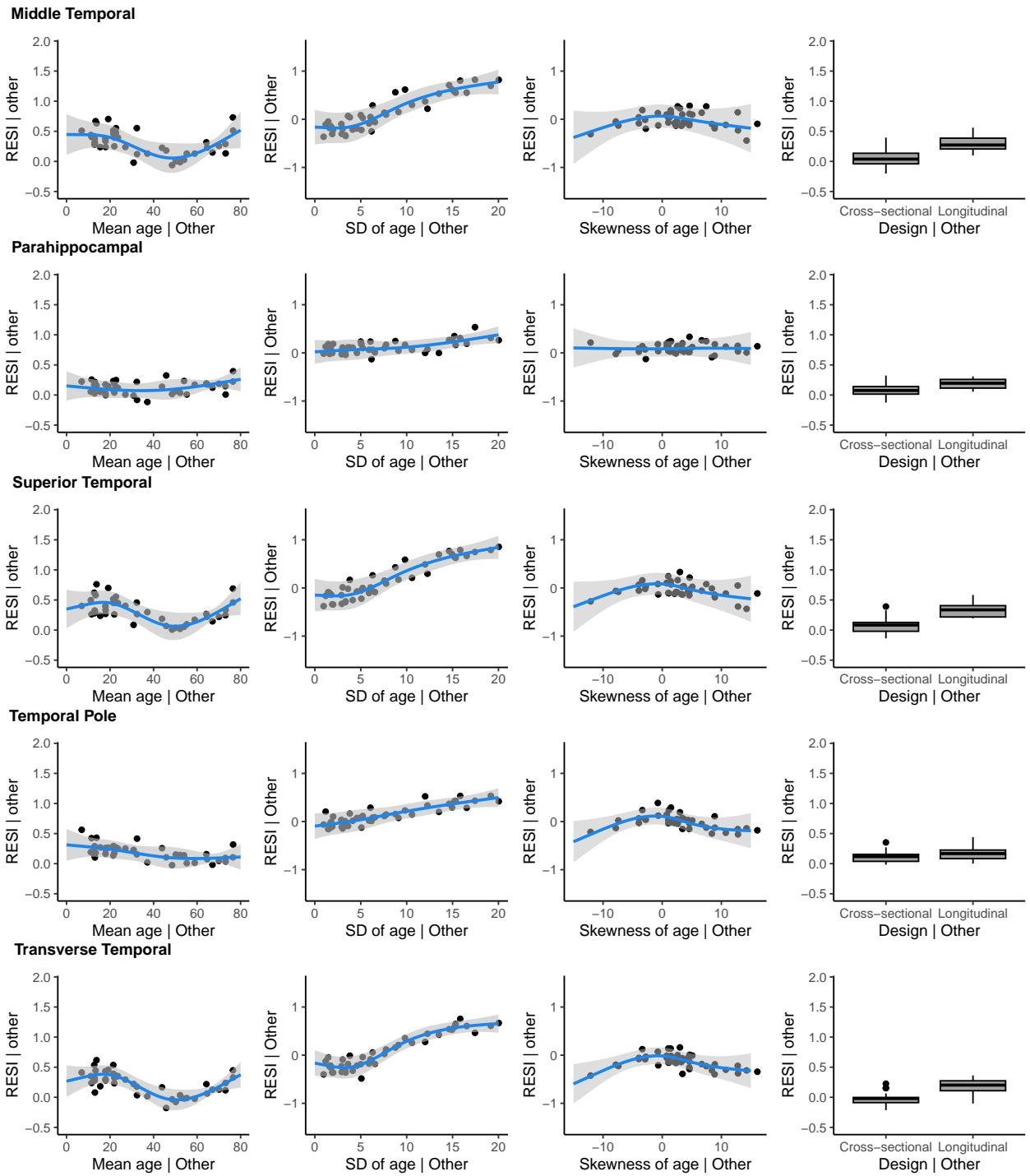

Temporal Lobe (Right hemisphere)

