Histochemically stained H&E



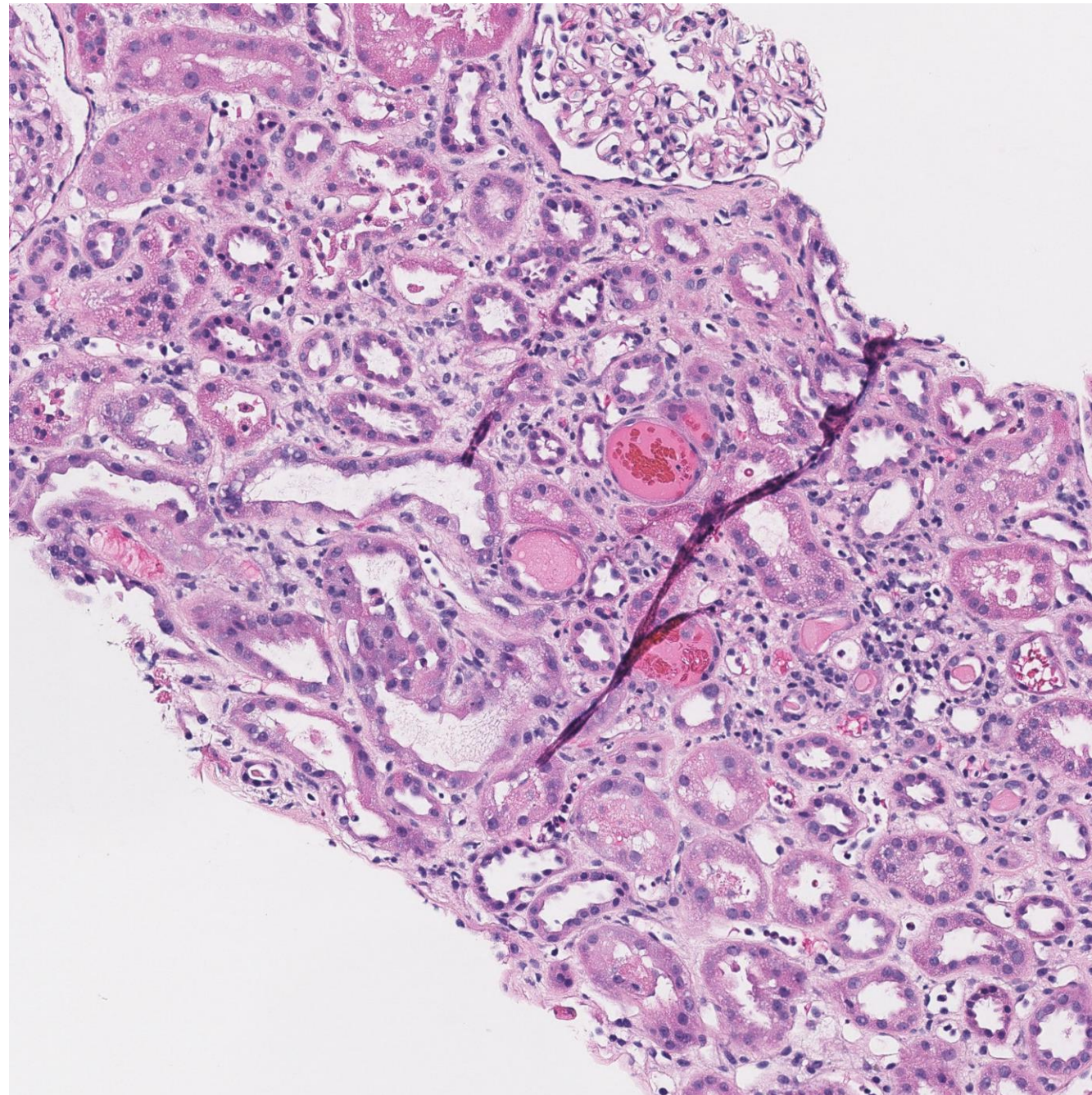

100 μ m

Stain transformed
Jones silver stain



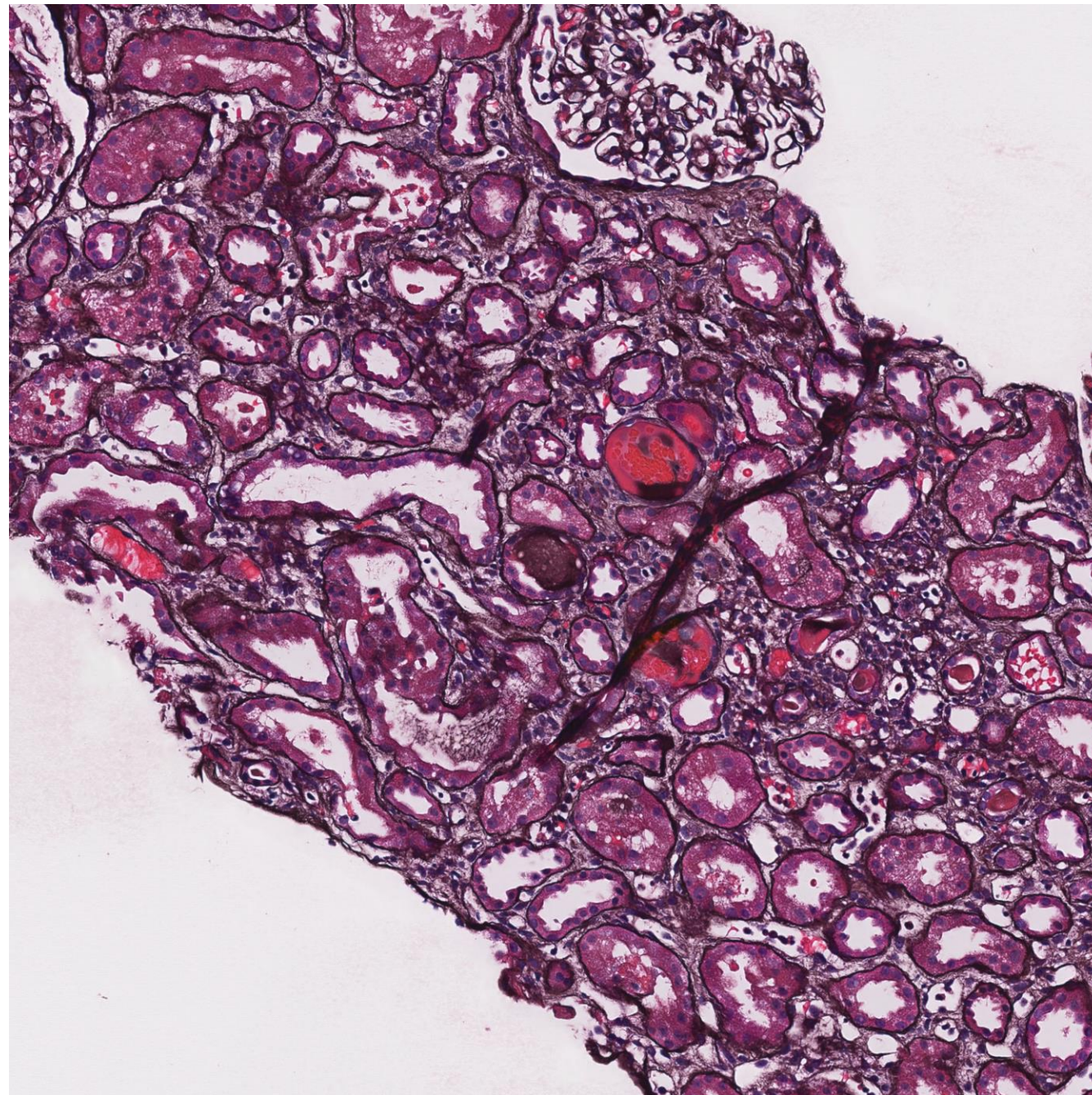

100 μm

Stain transformed
Masson's trichrome



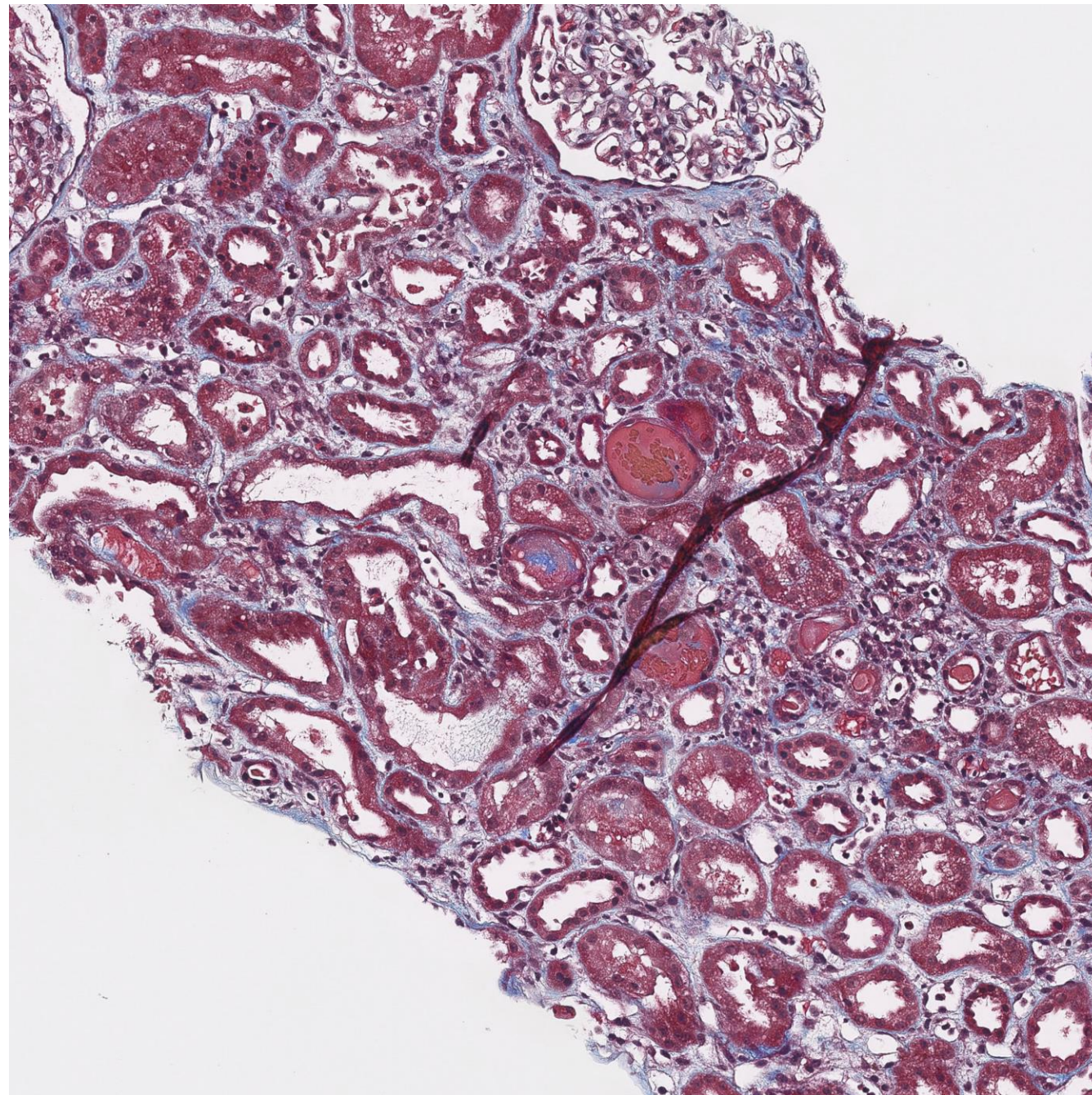

100 μm

Stain transformed PAS



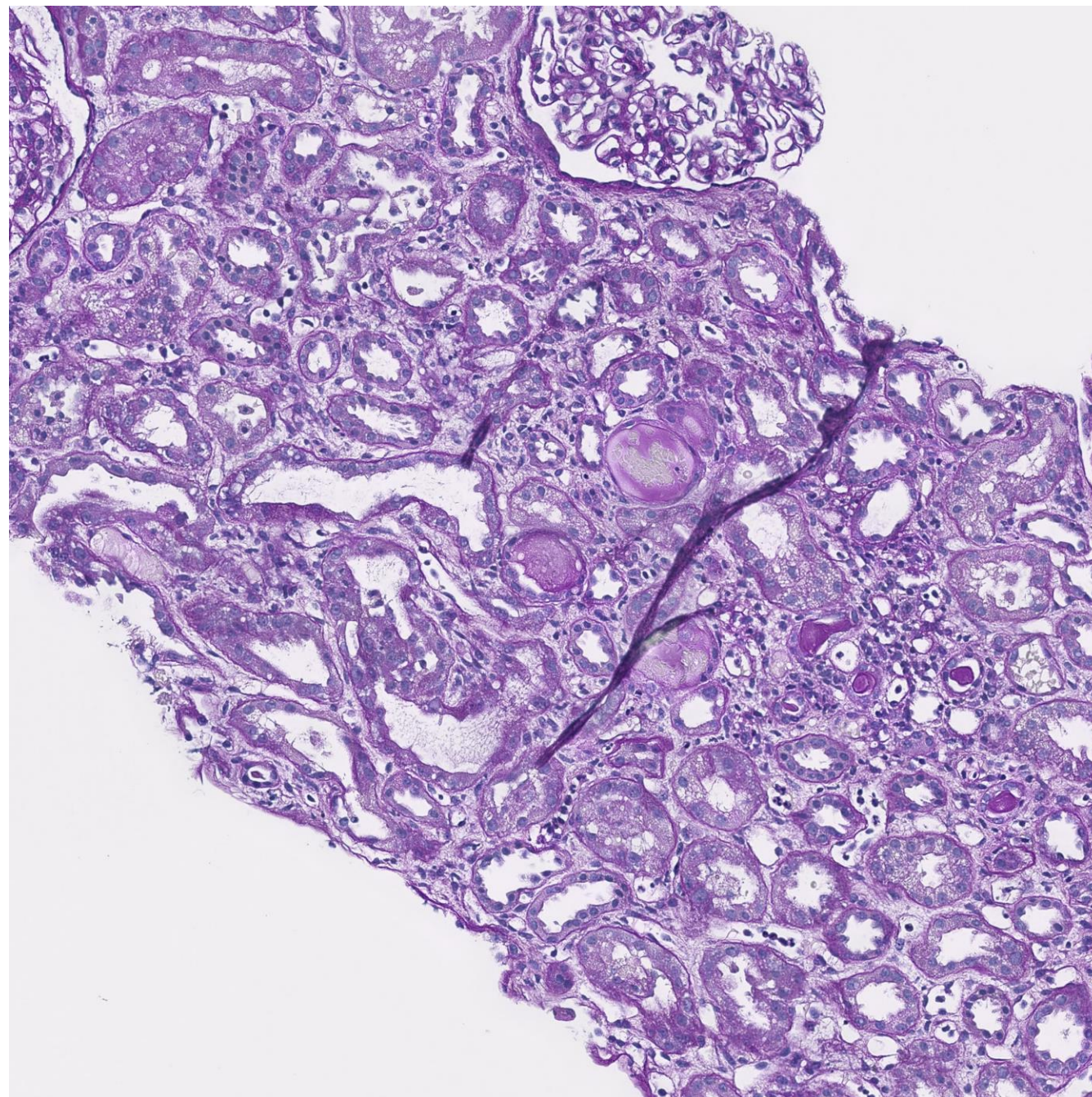

100 μm

Histochemically stained
Jones silver stain



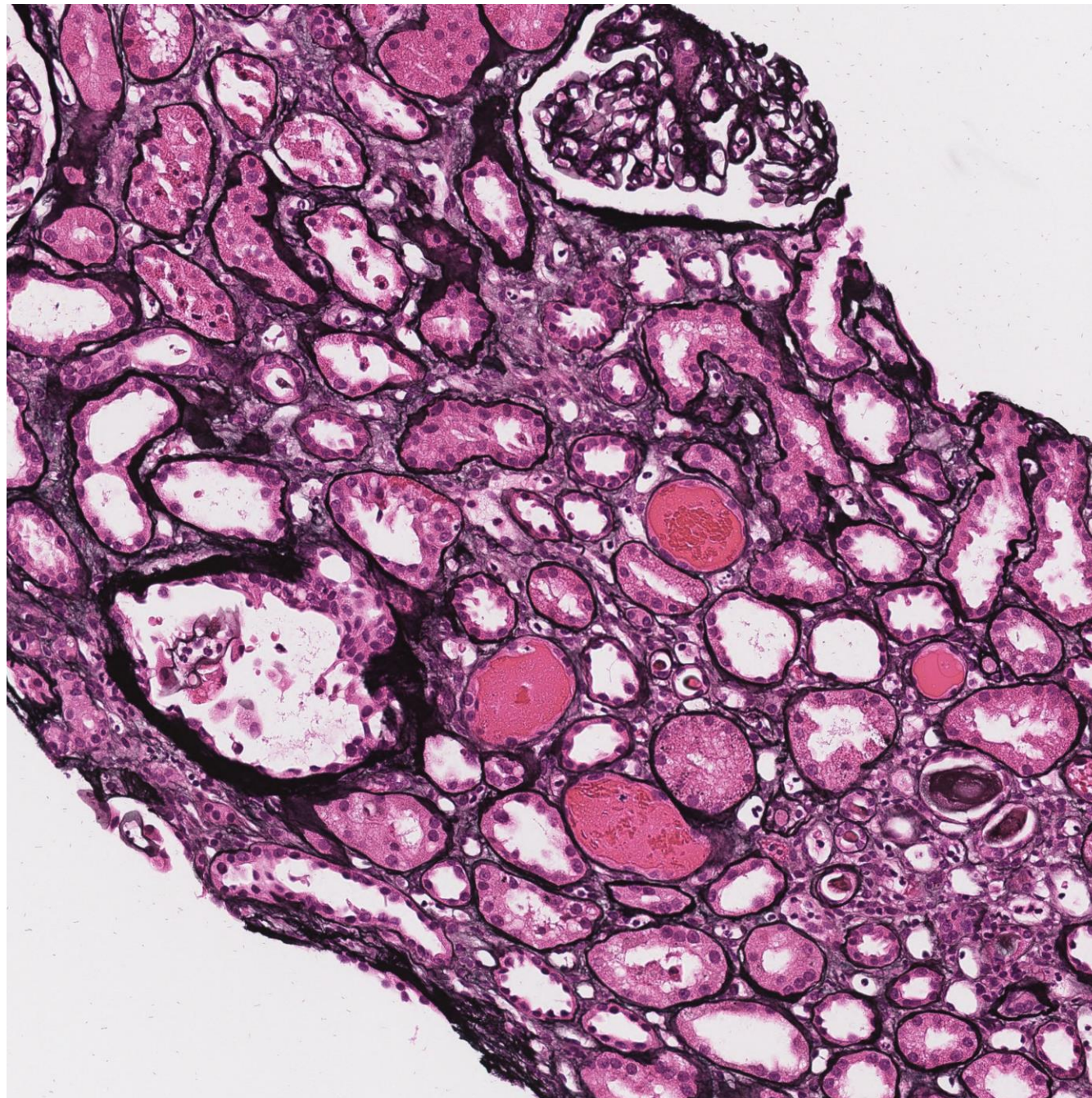

100 μm

Histochemically stained
Masson's trichrome



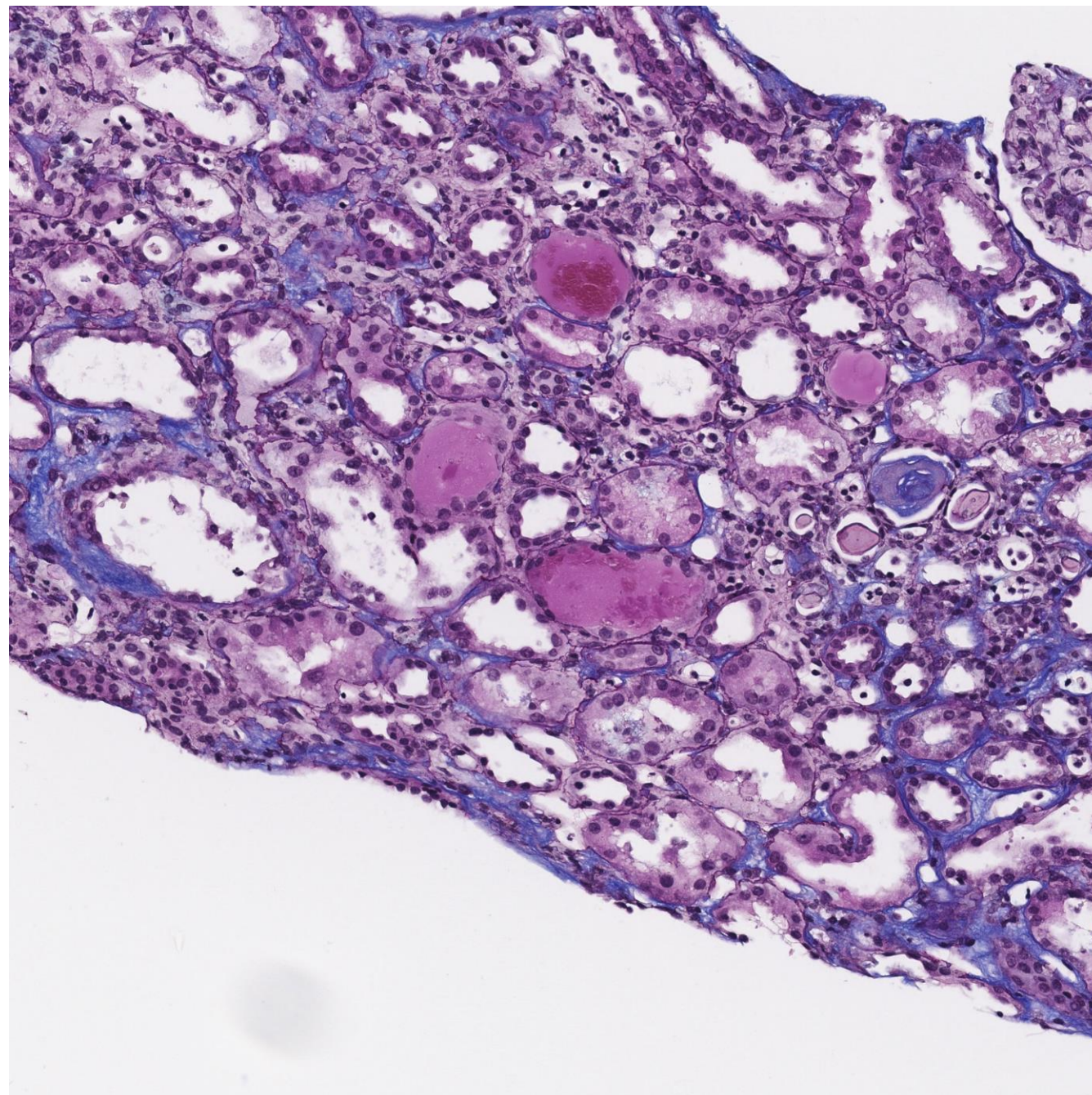

100 μm

Histochemically stained
PAS



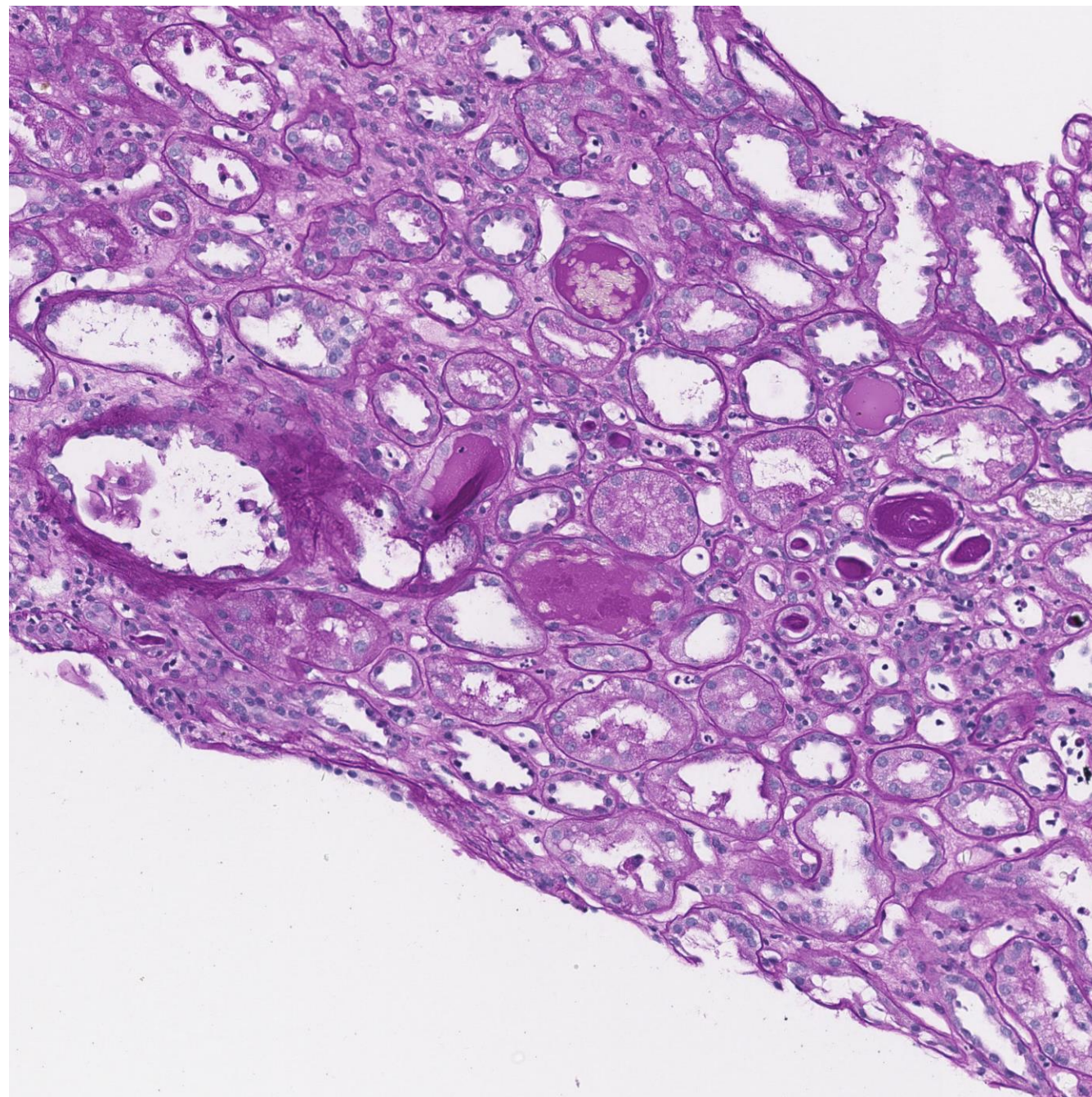

100 μm