

Histochemically stained H&E

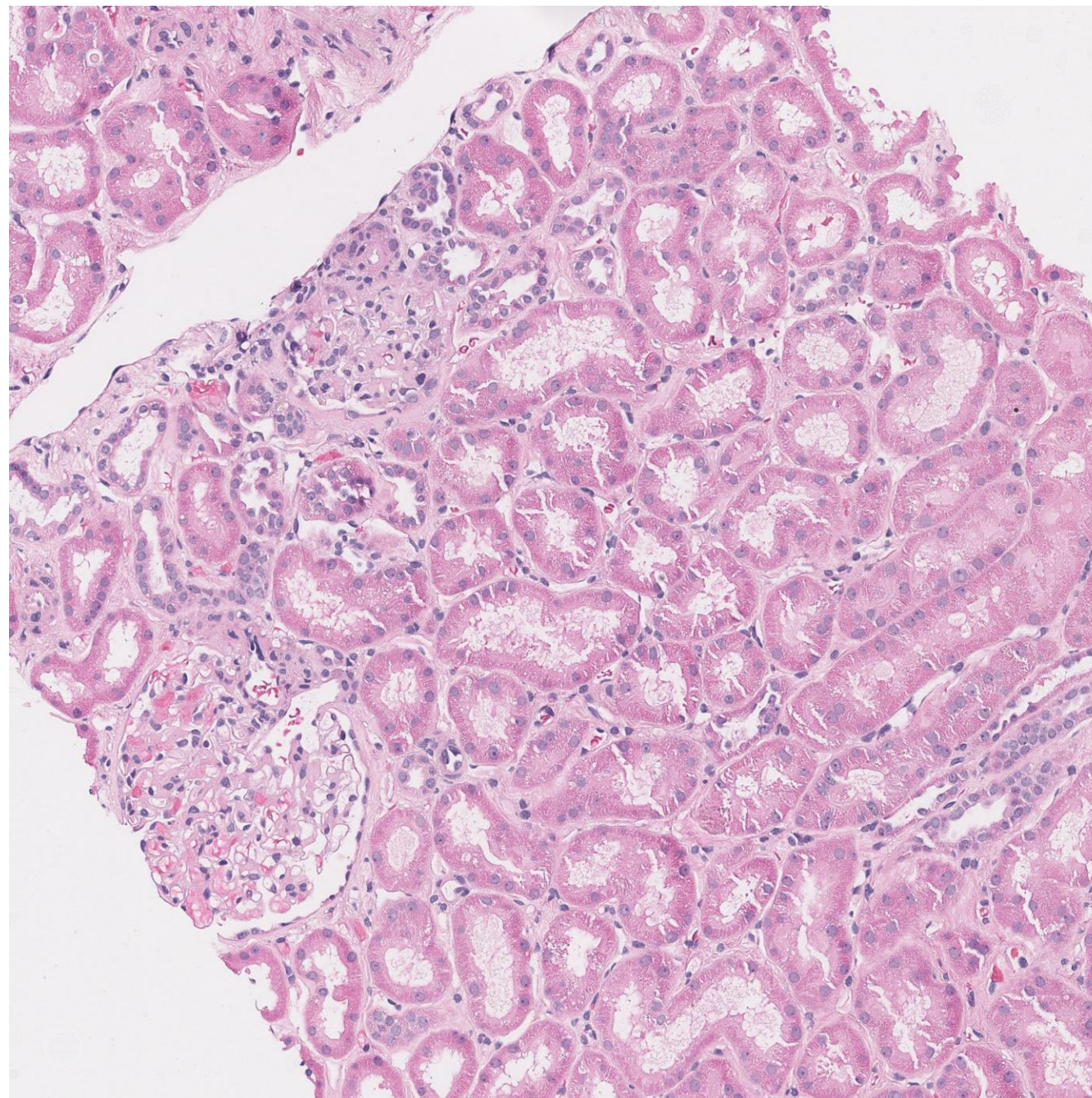

100  $\mu$ m



Stain transformed  
Jones silver stain

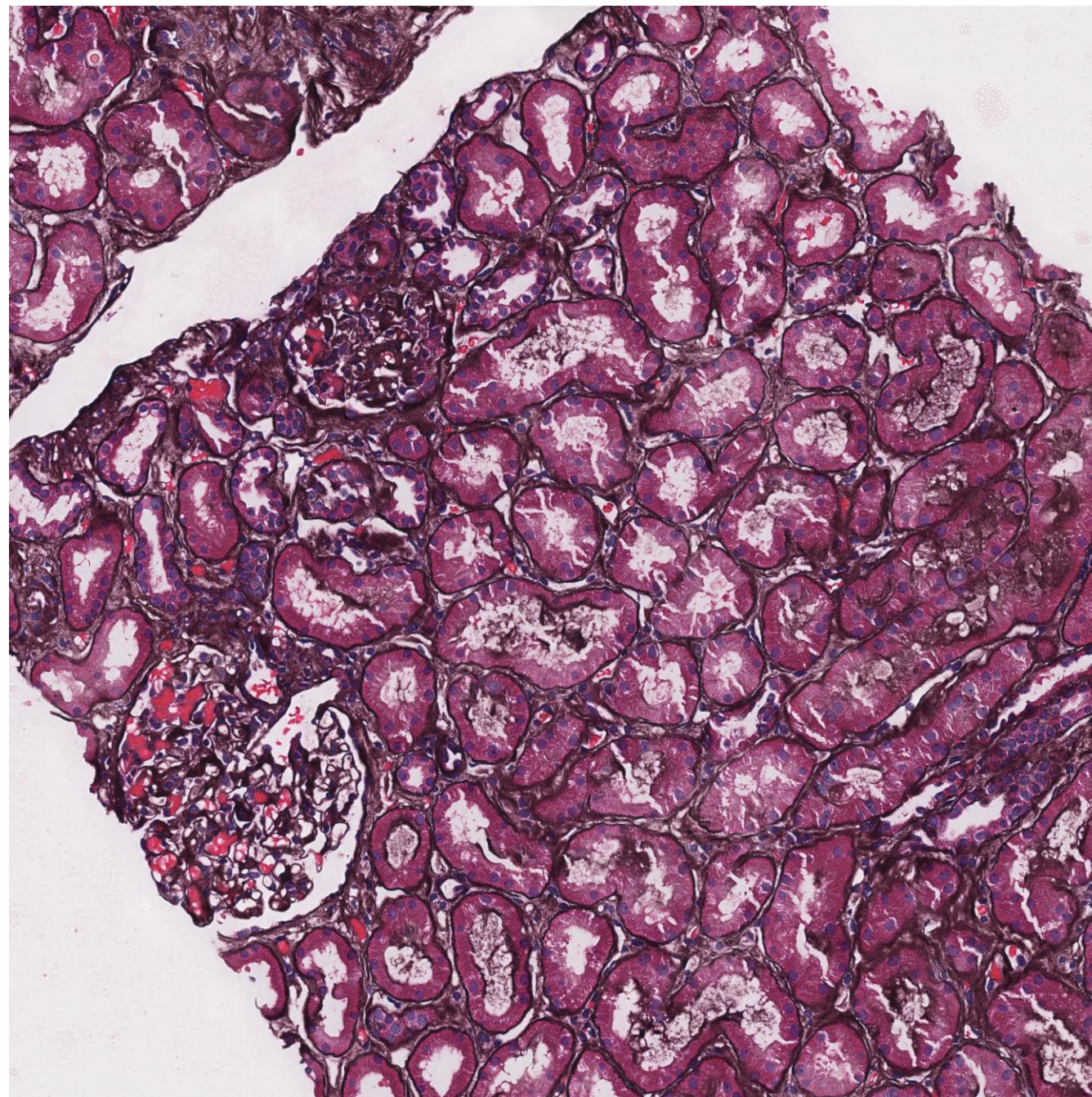

100  $\mu\text{m}$



Stain transformed  
Masson's trichrome

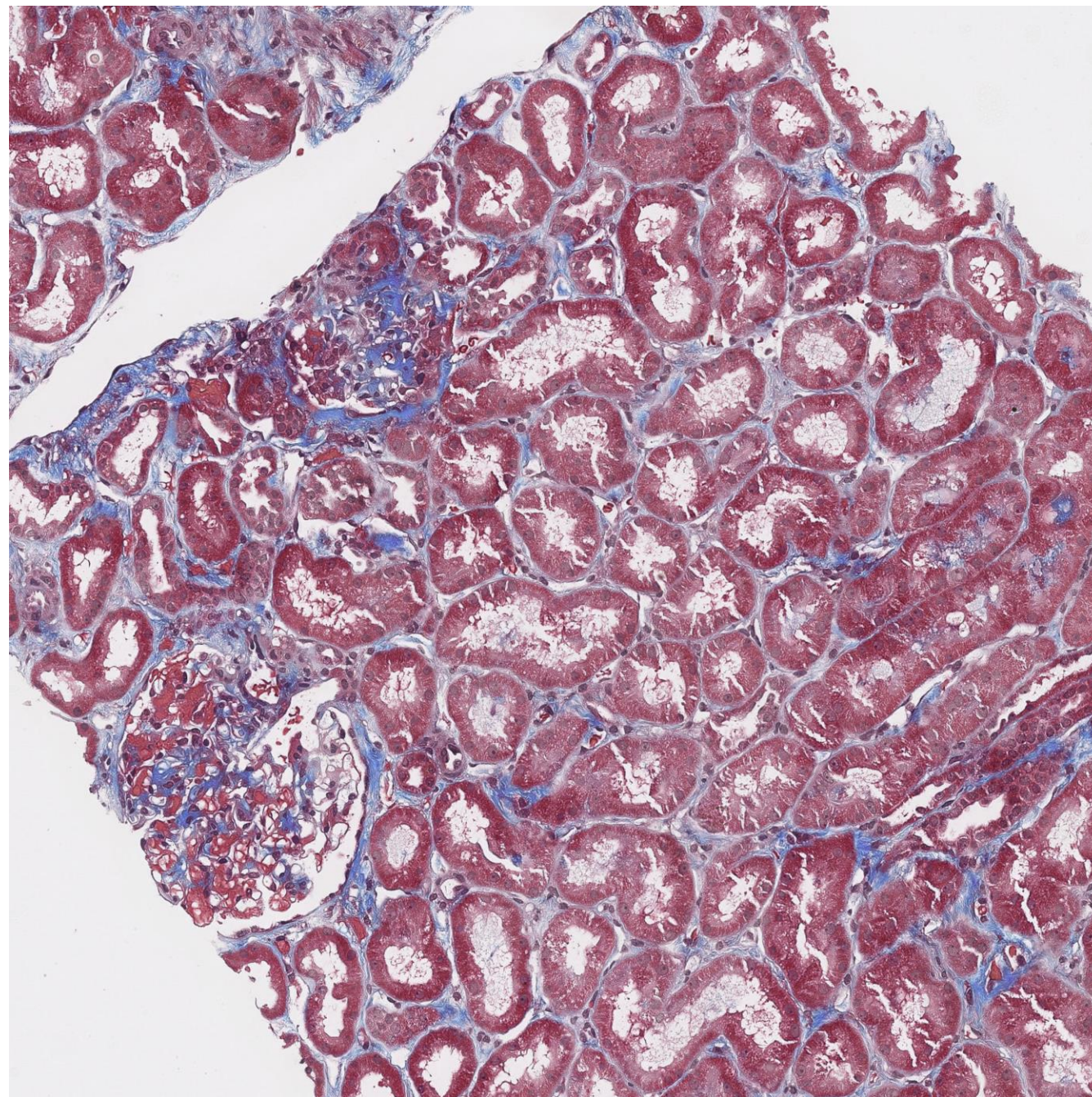

100  $\mu\text{m}$



Stain transformed PAS

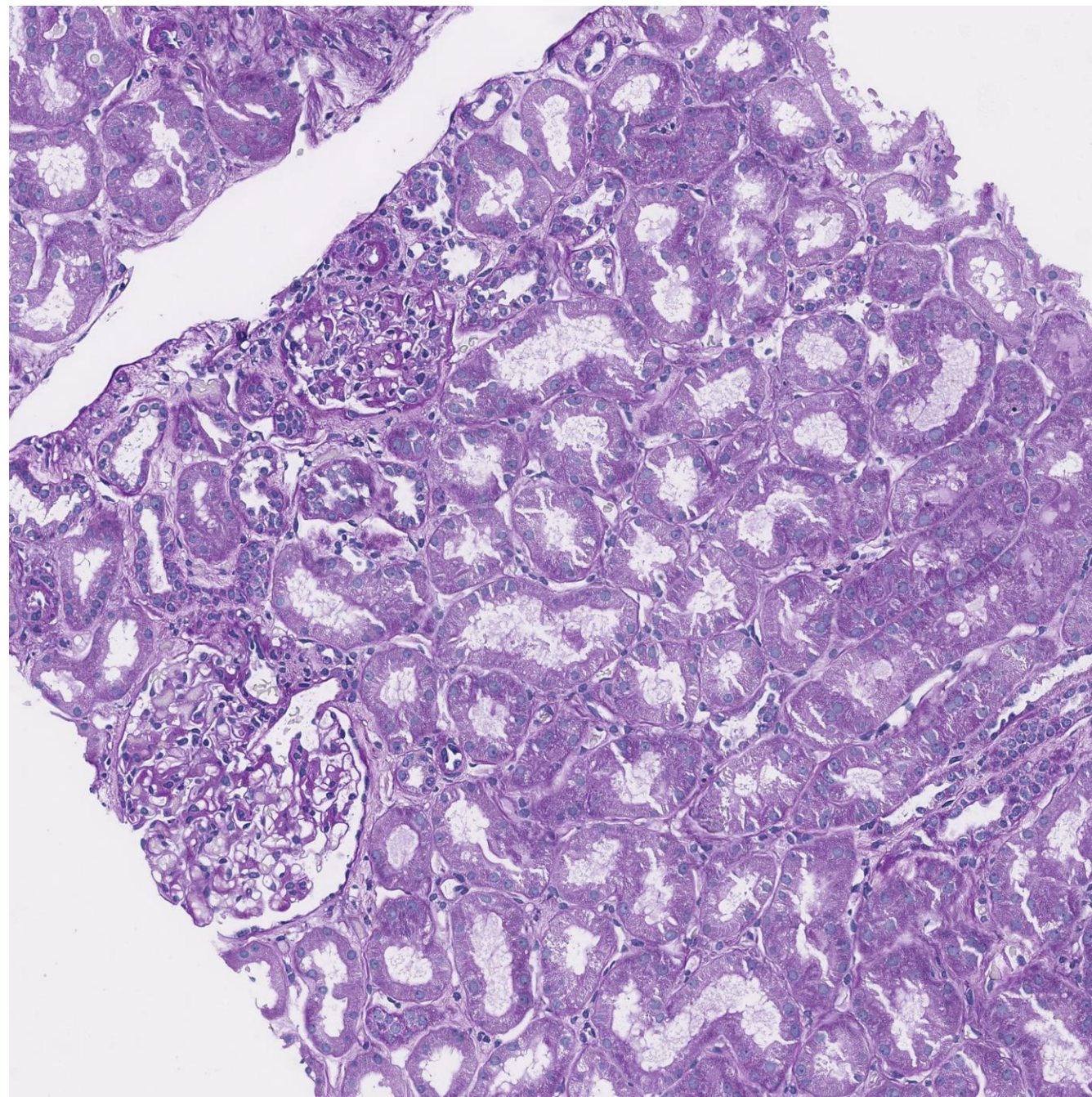

100  $\mu\text{m}$



Histochemically stained  
Jones silver stain

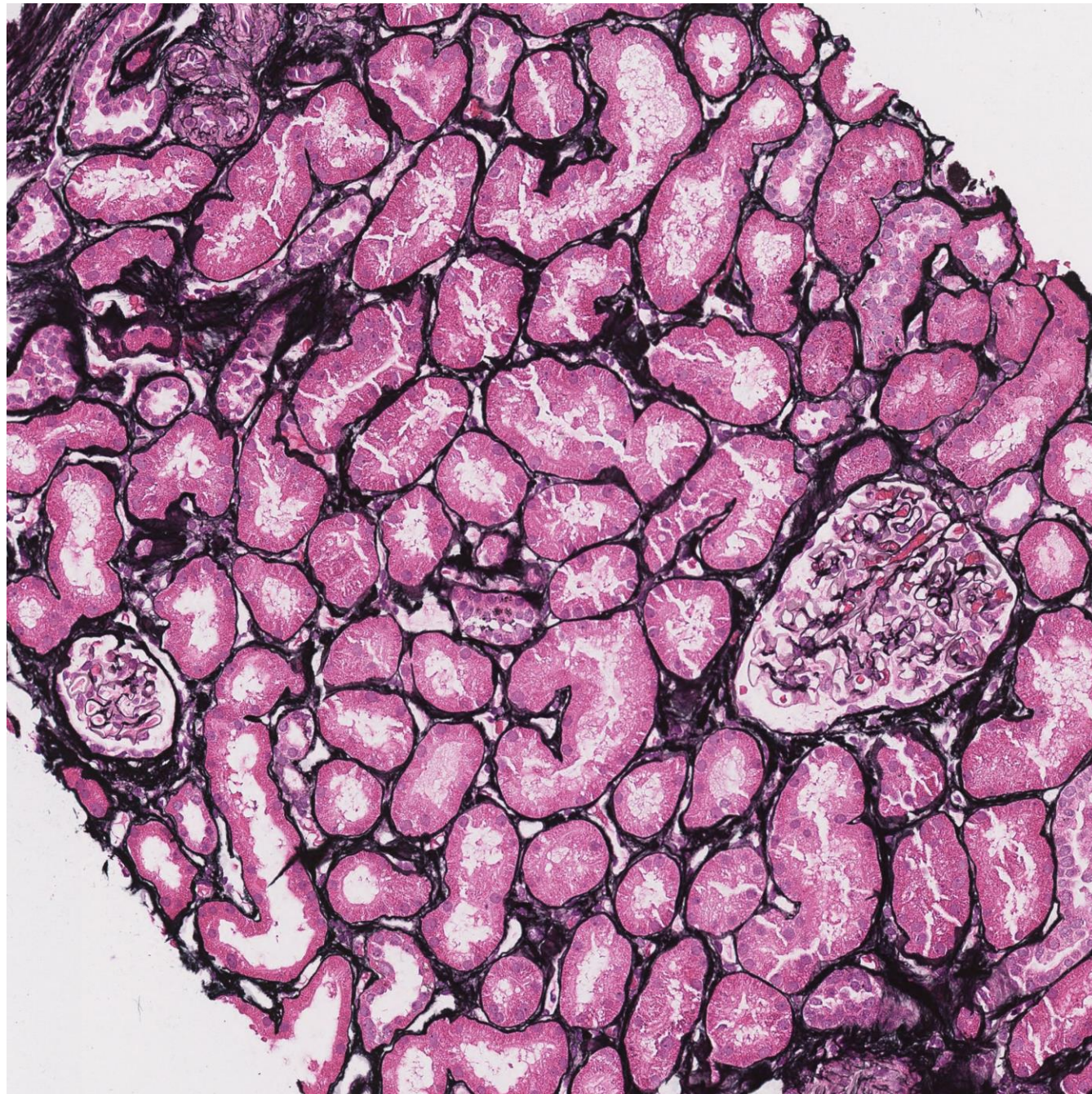

100  $\mu$ m



Histochemically stained  
Masson's trichrome

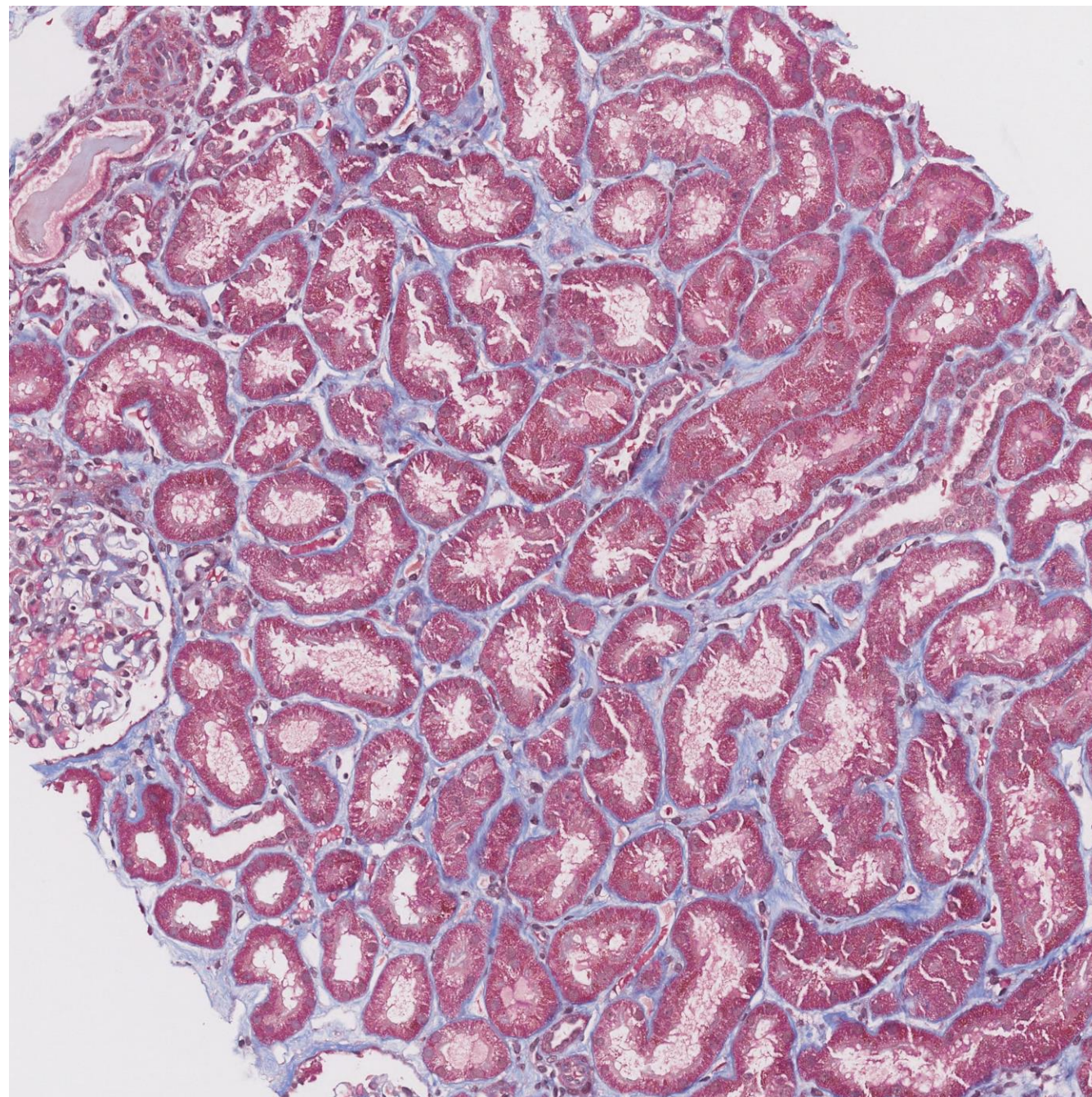

100  $\mu$ m



Histochemically stained  
PAS

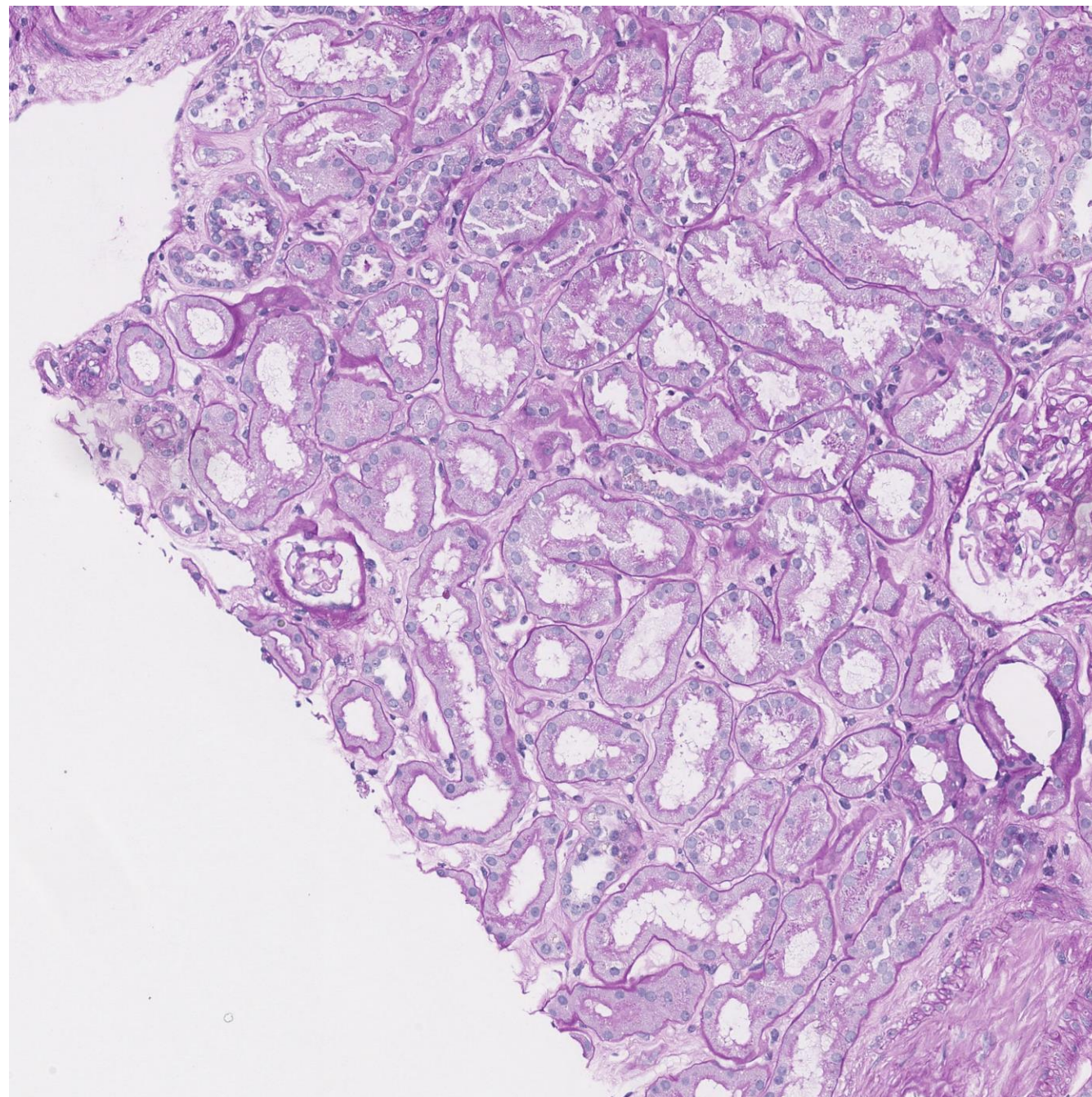

100  $\mu$ m