Histochemically stained H&E



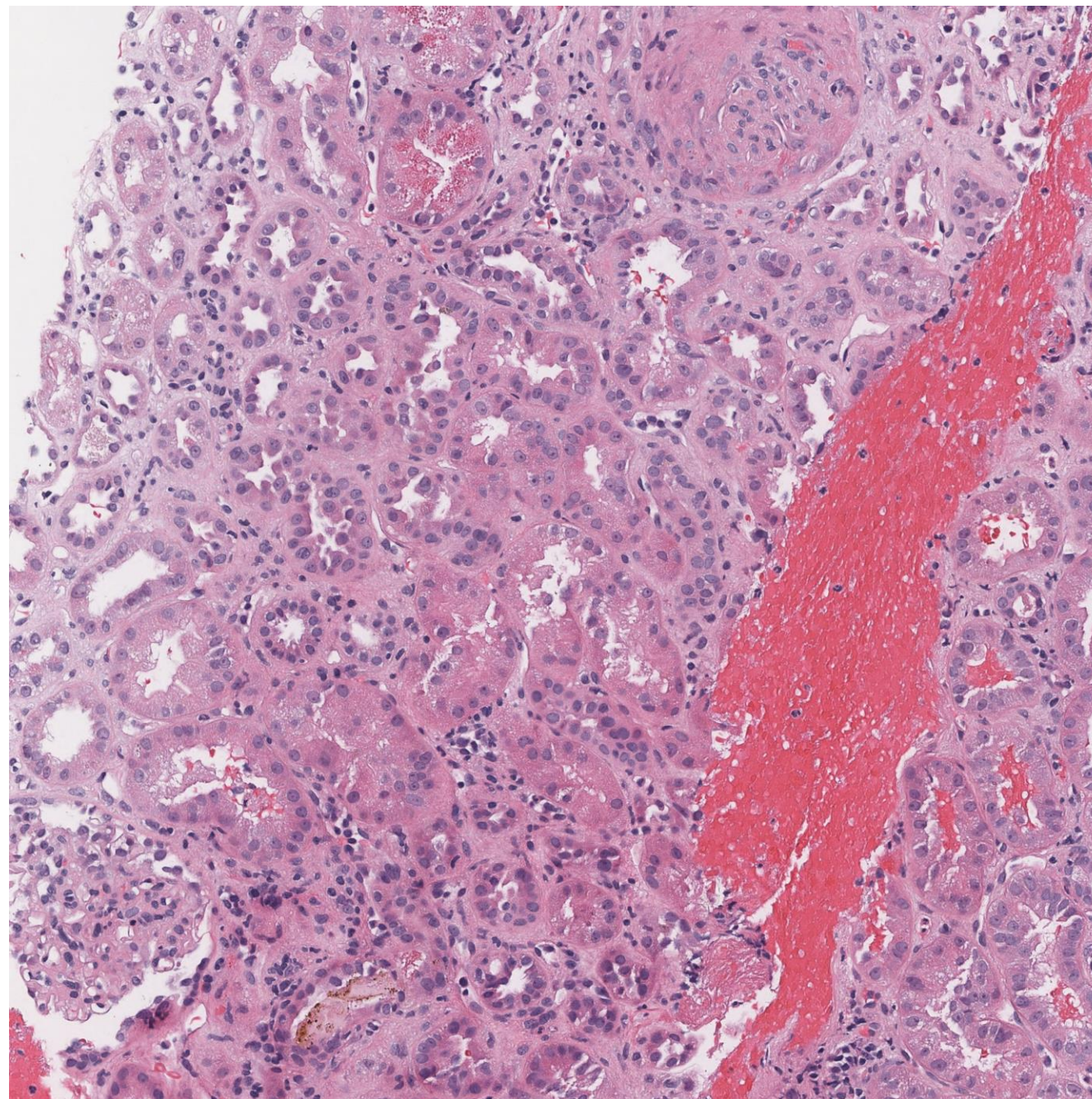

100  $\mu$ m



Stain transformed  
Jones silver stain



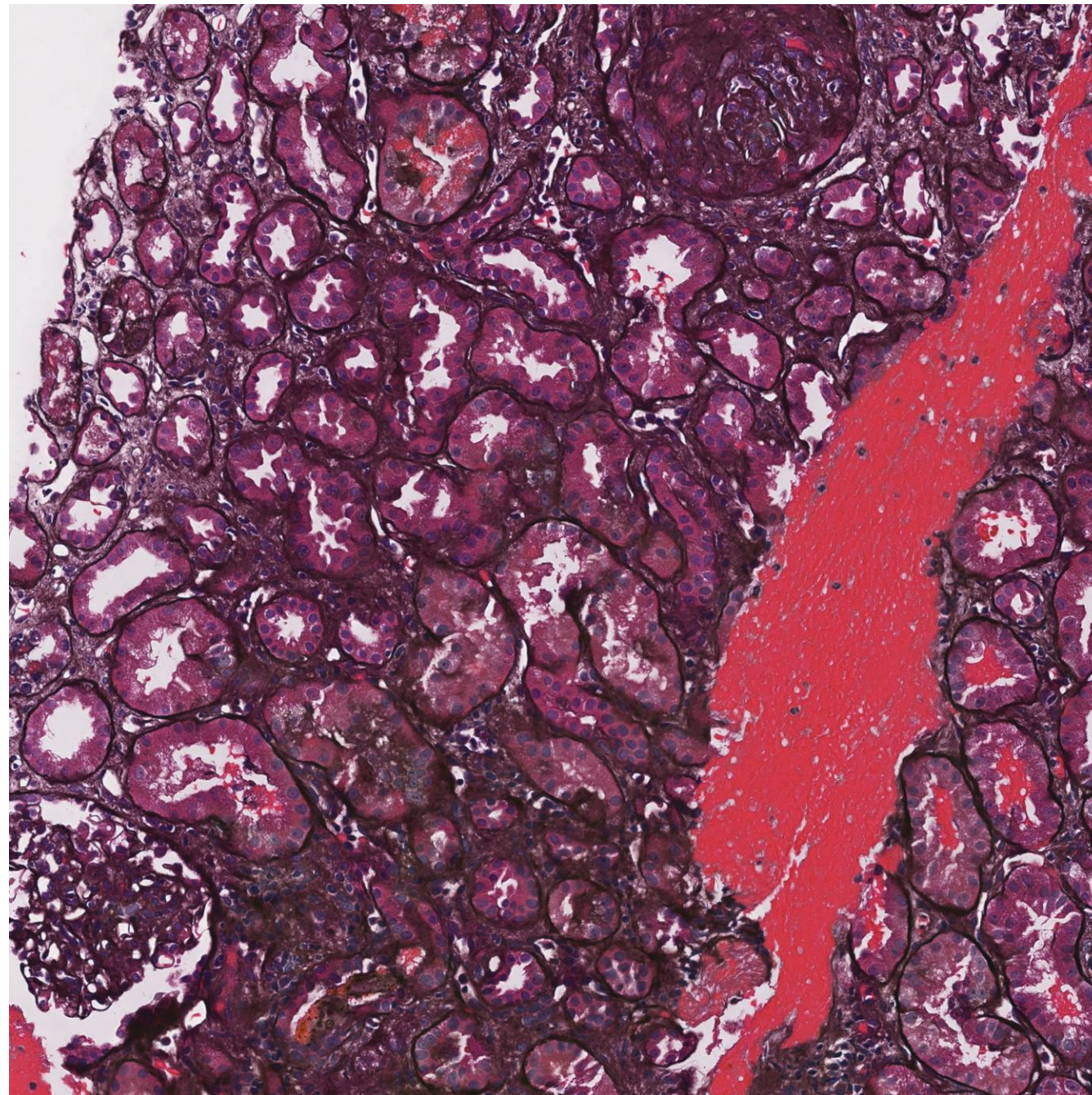

100  $\mu$ m



Stain transformed  
Masson's trichrome



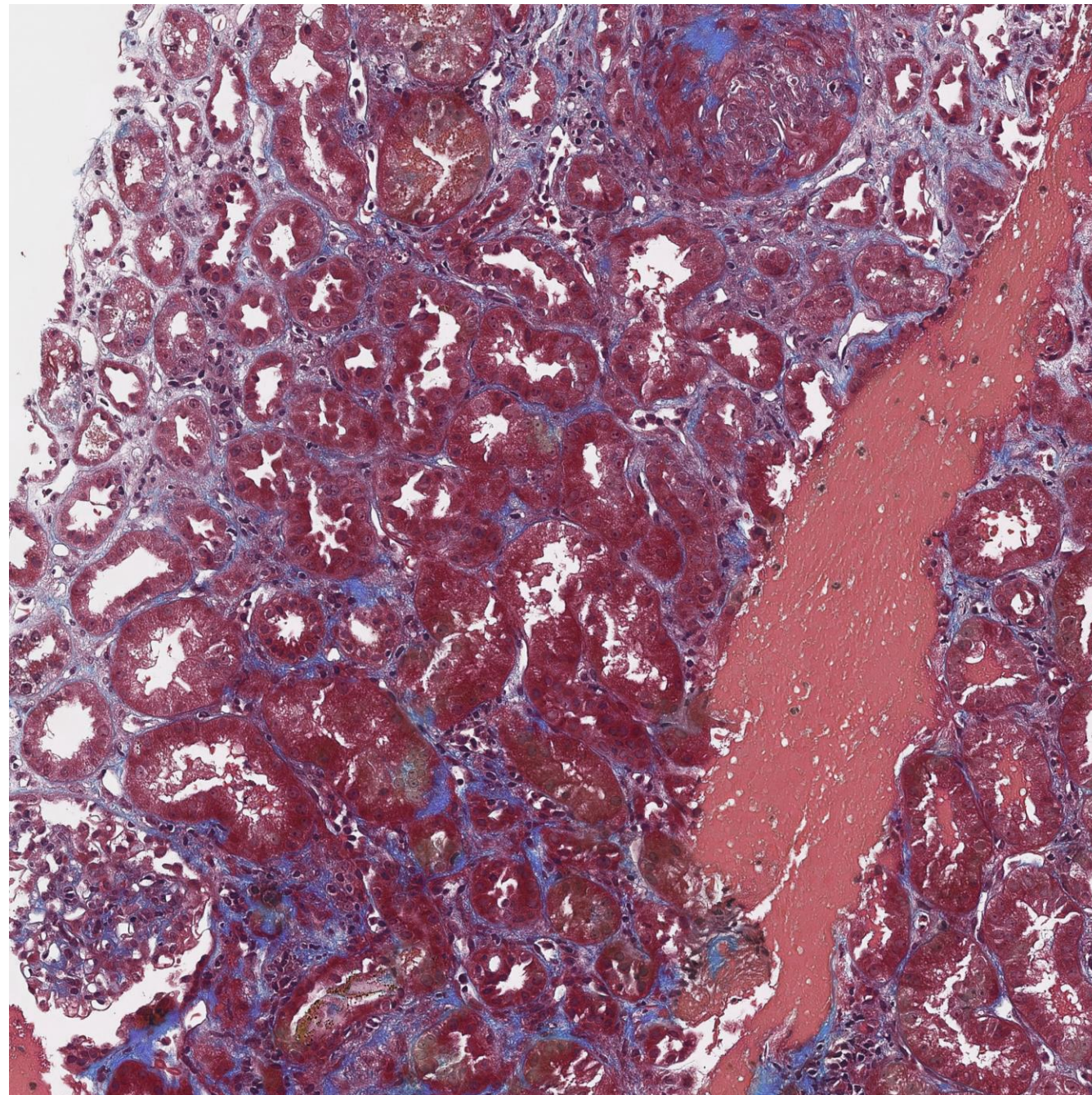

100  $\mu\text{m}$



Stain transformed PAS



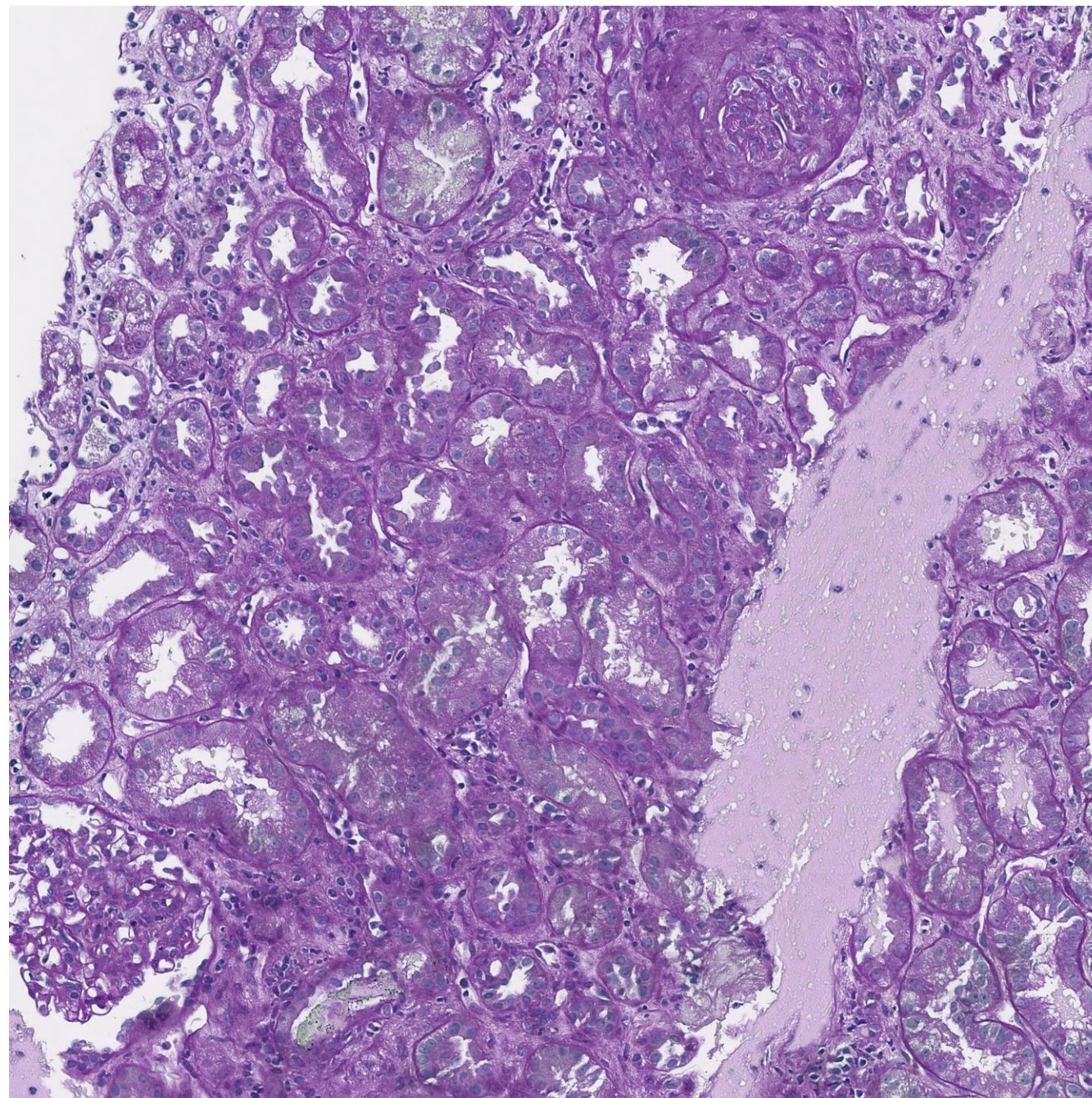

100  $\mu\text{m}$



Histochemically stained  
Jones silver stain



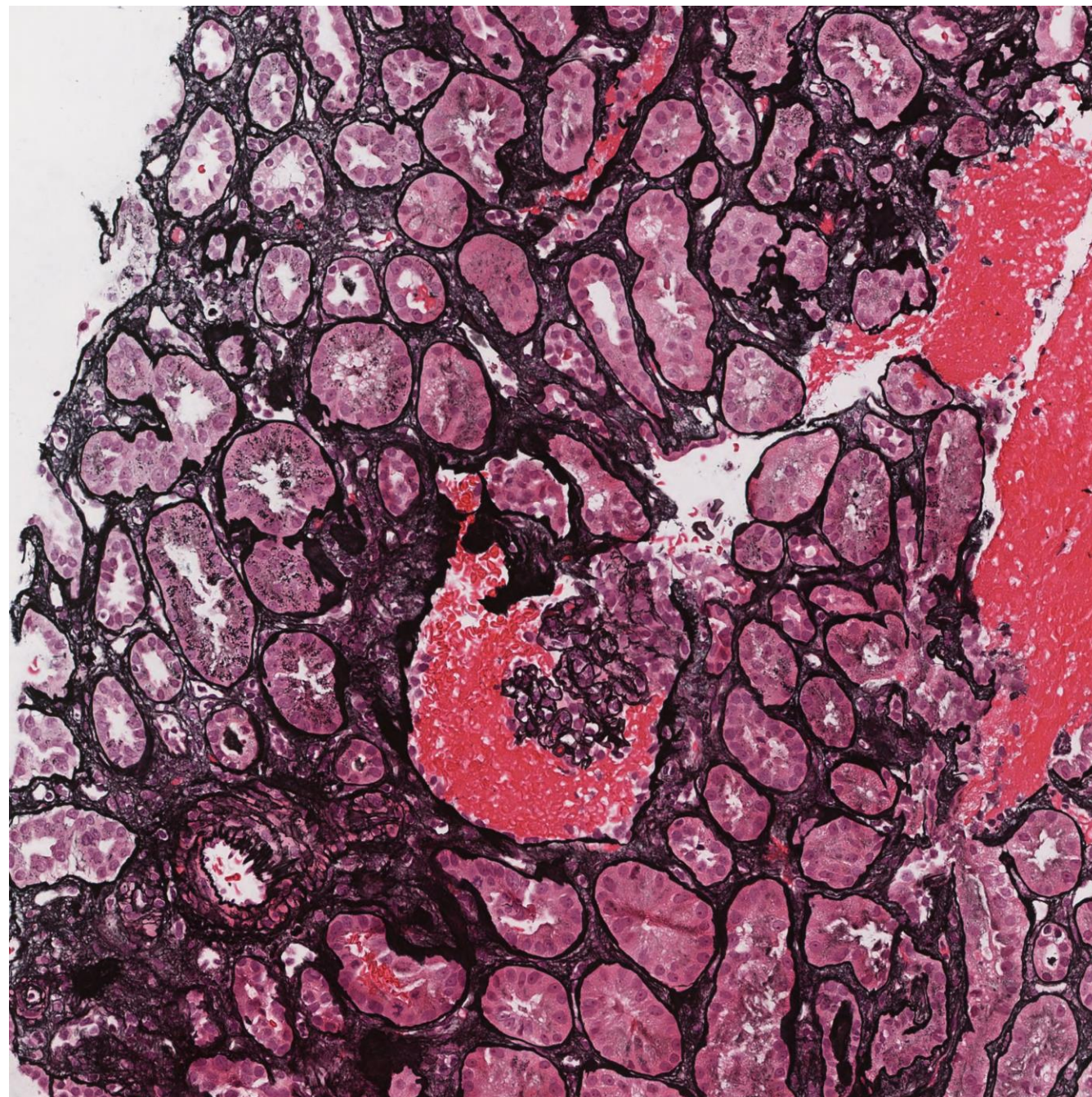

100  $\mu\text{m}$



Histochemically stained  
Masson's trichrome



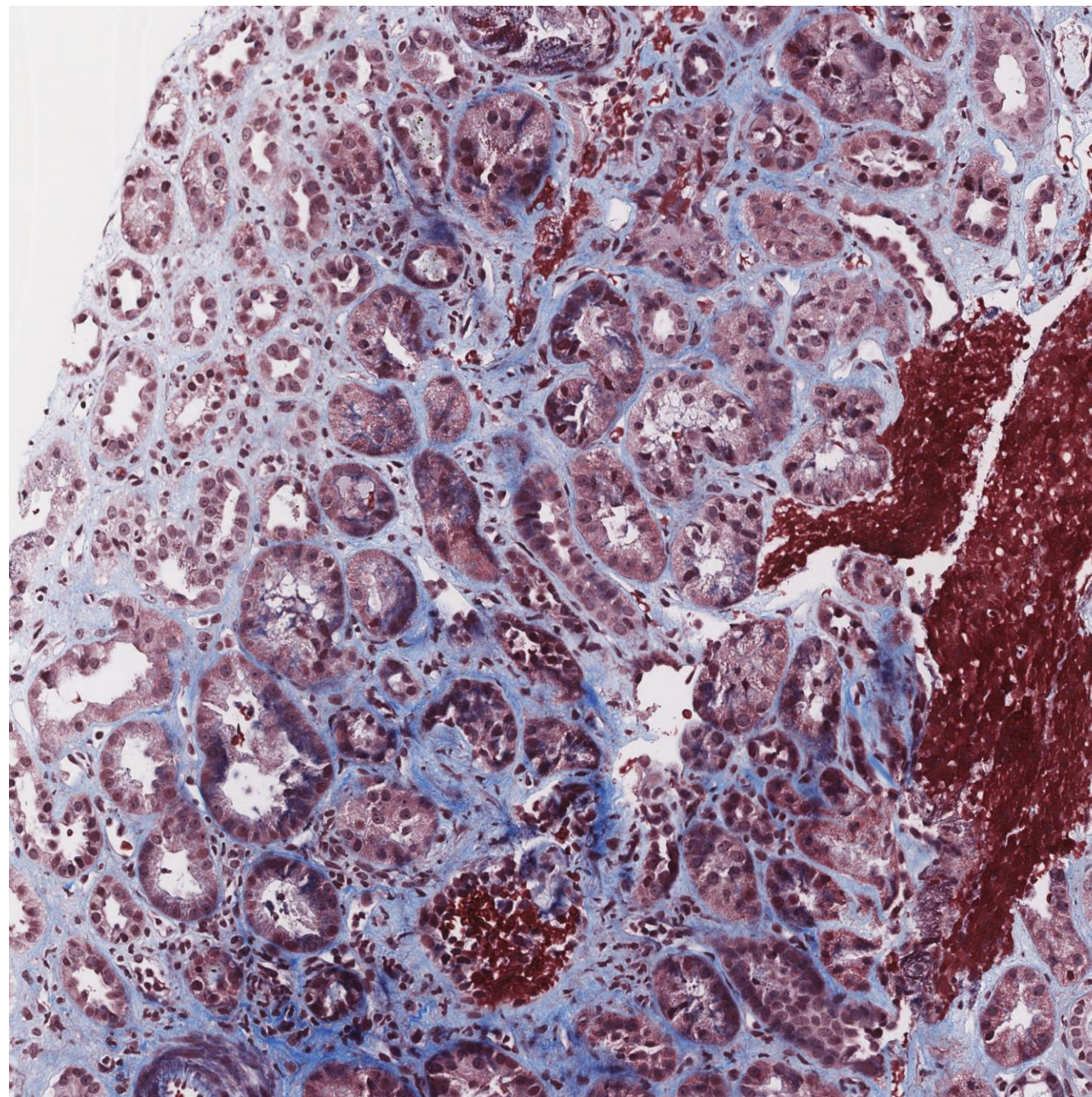

100  $\mu$ m



Histochemically stained  
PAS



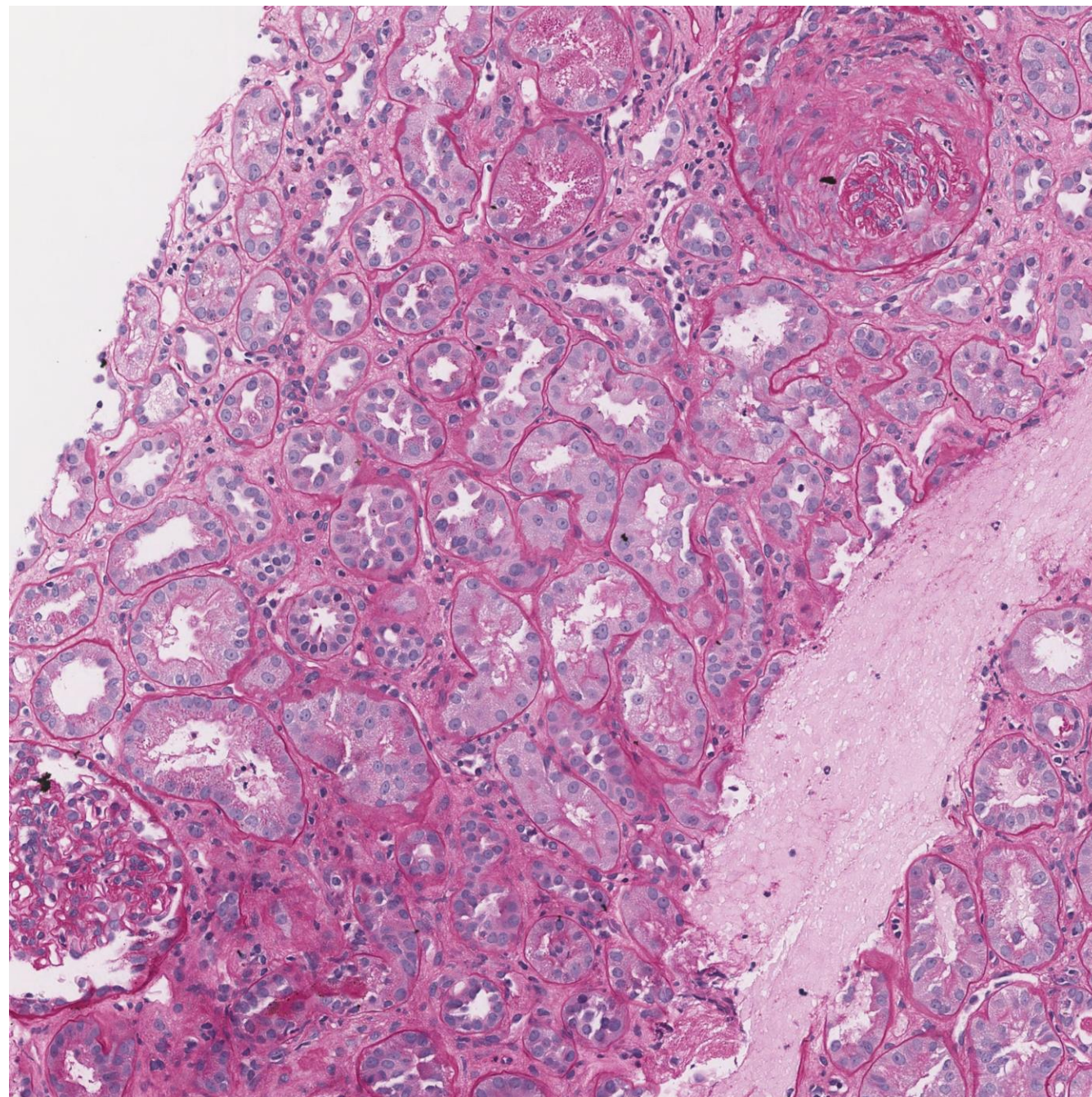

100  $\mu$ m