



CUREHEALTH MEDICAL CLINIC

(Formerly Holy Family Healthcare Clinic)

ECOFIL BLDG, MALVAR ST, BRGY MANDARAGAT,
PUERTO PRINCESA CITY, PALAWAN
CONTACT NUMBER: 0975-585-2167(GLB/TM)
0981-542-4411(SMART)

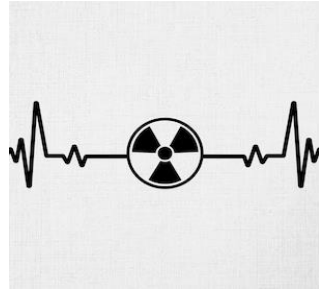

File No.: 25-54
Name of Patient: Erica Jane D.
Vasquez
Age/Sex: 24/ Female
Examination: ECG

Date: January 21, 2025

RADIOLOGY

There are no active lung parenchymal infiltrates.
Pulmonary vessels are within normal limits.
The heart is not enlarged.
The trachea is midline.
Both hemidiaphragms and costophrenic sulci are intact.
The osseous structures and soft tissues are unremarkable.

IMPRESSION:

NO SIGNIFICANT CHEST FINDINGS.

Please correlate with clinical presentation, other diagnostic, laboratory and physical examinations for further evaluation.

Clinics Doctor, M.D
Radiologist/ Sonologist

CHMC-C48B79EE
INPUT THIS CODE TO THE URL BELOW
(LINK)



CUREHEALTH MEDICAL CLINIC

(Formerly Holy Family Healthcare Clinic)

ECOFIL BLDG, MALVAR ST, BRGY MANDARAGAT,
PUERTO PRINCESA CITY, PALAWAN
CONTACT NUMBER: 0975-585-2167(GLB/TM)
0981-542-4411(SMART)

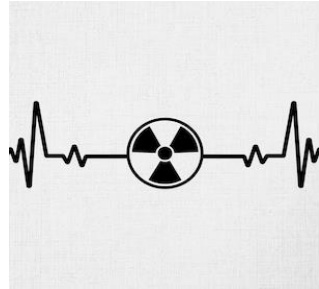

Clinics Doctor, M.D
Radiologist/ Sonologist

CHMC-C48B79EE
INPUT THIS CODE TO THE URL BELOW
(LINK)