Fundus



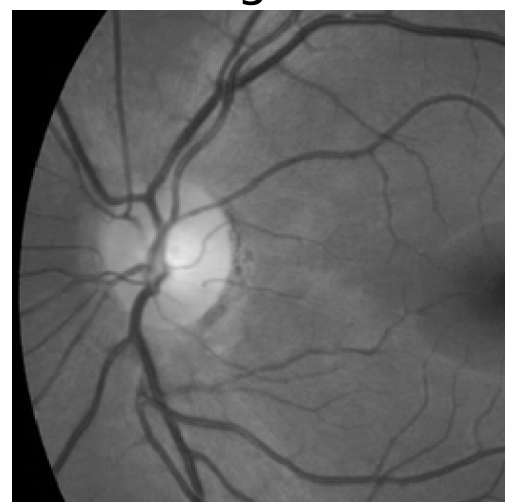

Original

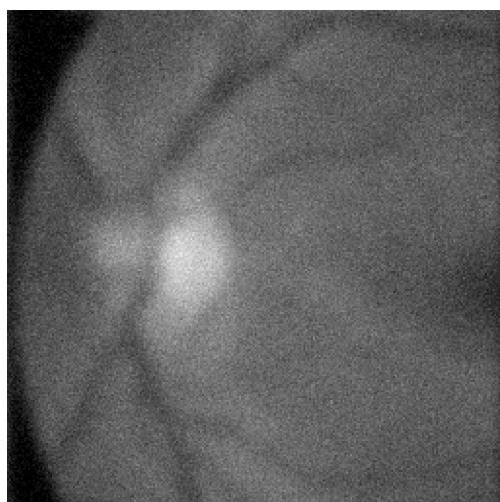

Observed image b
PSNR 24.78 dB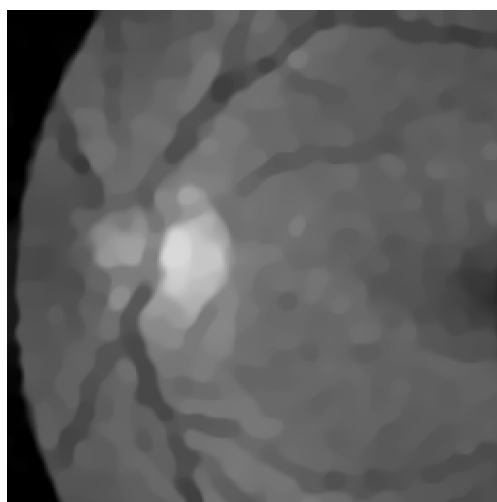 TISPSA
PSNR 29.79 dB
SSIM 0.7484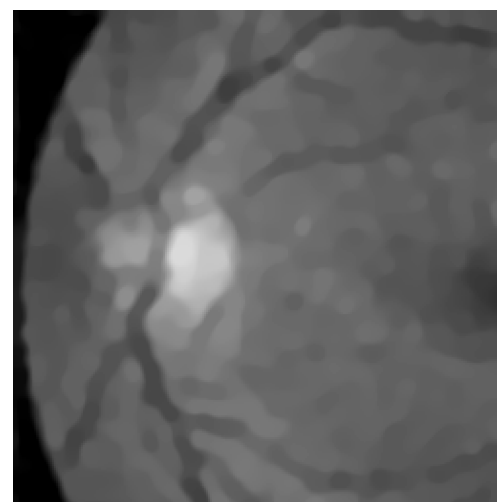 Boş et al., $\lambda_n = 1$
PSNR 29.51 dB
SSIM 0.7422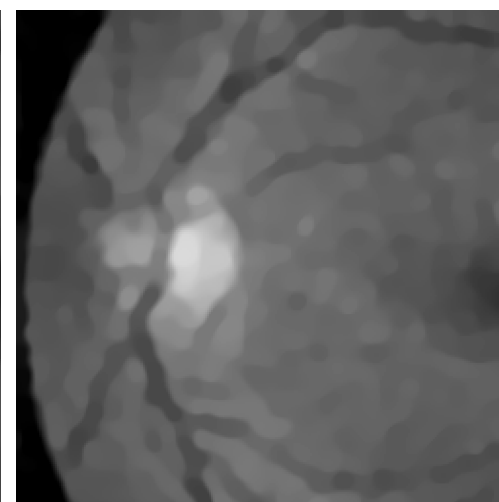 Boş et al., $\lambda_n = 1.4$
PSNR 29.68 dB
SSIM 0.7456

CT



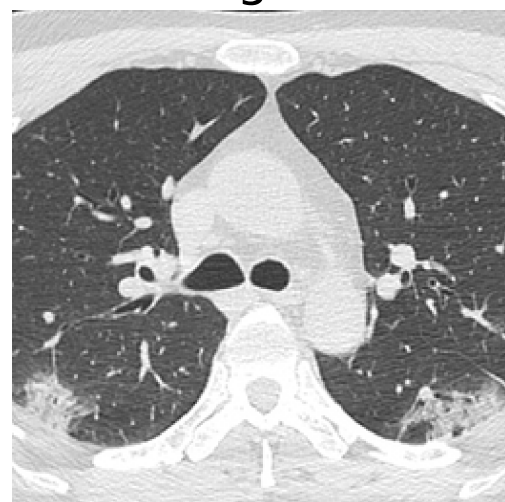

Original

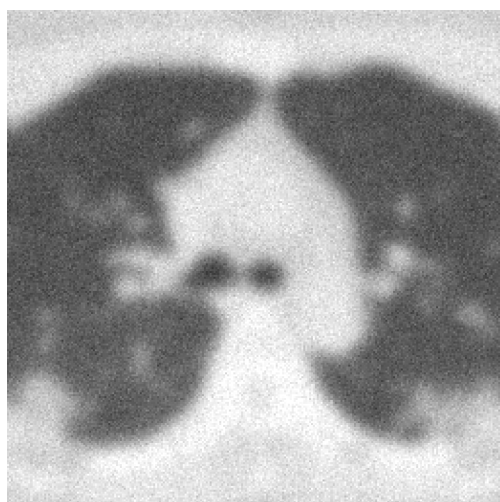

Observed image b
PSNR 19.63 dB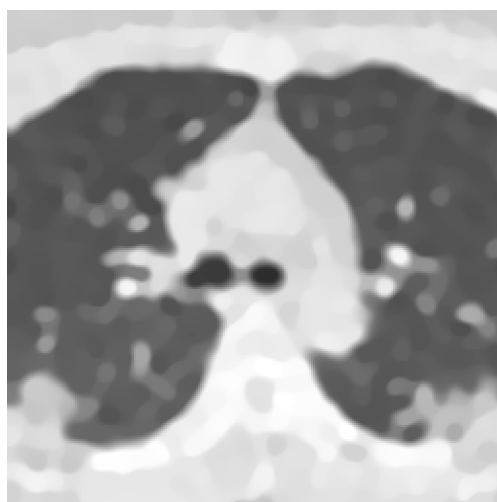 TISPSA
PSNR 21.85 dB
SSIM 0.4385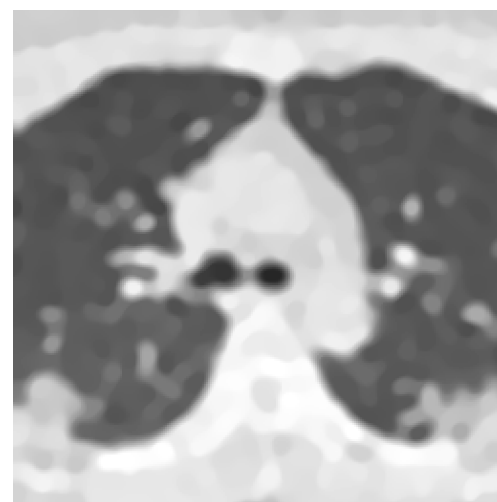 Boş et al., $\lambda_n = 1$
PSNR 21.63 dB
SSIM 0.4296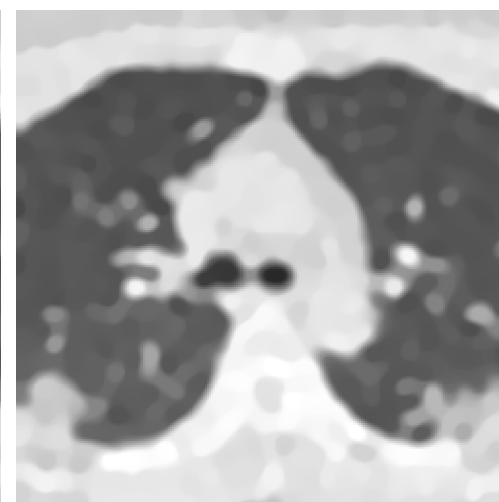 Boş et al., $\lambda_n = 1.4$
PSNR 21.74 dB
SSIM 0.4340

MRI



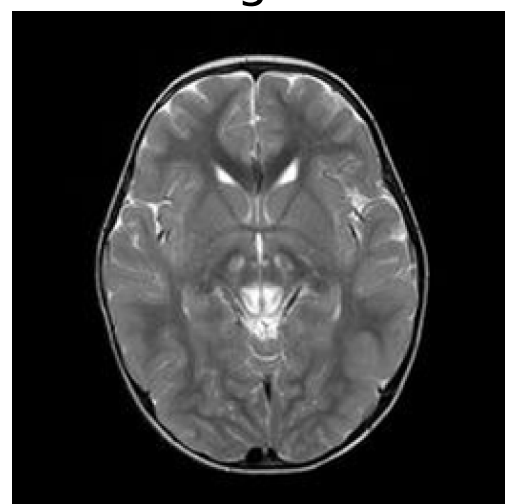

Original

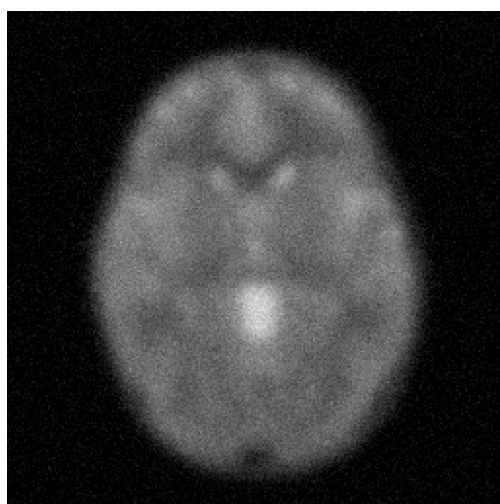

Observed image b
PSNR 20.96 dB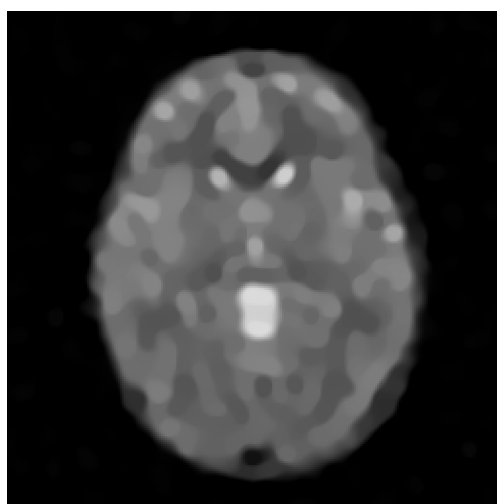 TISPSA
PSNR 22.54 dB
SSIM 0.6989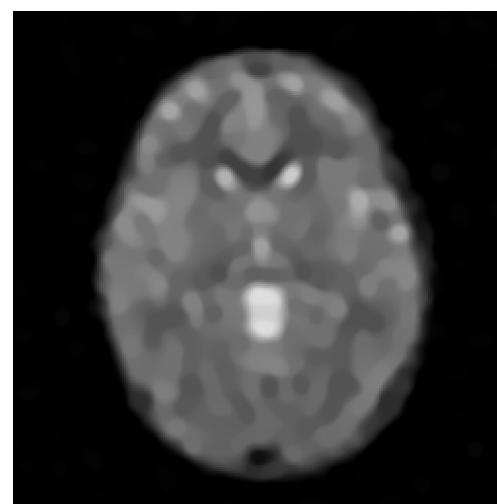 Boş et al., $\lambda_n = 1$
PSNR 22.49 dB
SSIM 0.6977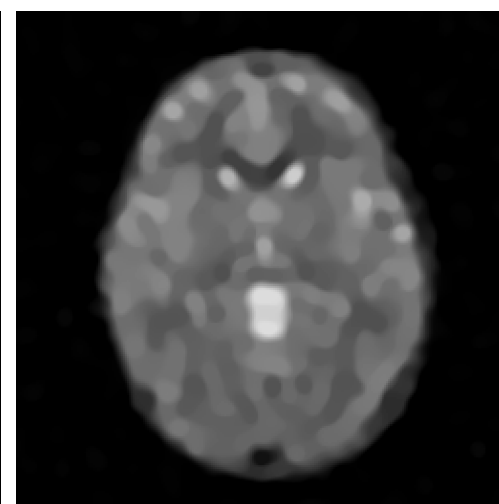 Boş et al., $\lambda_n = 1.4$
PSNR 22.52 dB
SSIM 0.6987