

Patient Name	: Mr. VEERA VENKATA MANIKANTA KOTA	MR No	: UMR083801
Age/Sex	: 24 Y/M	Date	: 02-04-2024 11:17
Doctor	: Dr. VIJAY KUMAR	Report Date	: 02-04-2024 12:37

### ULTRASOUND SCANNING OF WHOLE ABDOMEN

**LIVER** : Normal in size(12cms), and shows normal echogenicity. No focal lesion. No IHBR dilatation.

**GALL BLADDER** : Well distended. No calculi. No wall thickening.

**CBD Normal. PORTAL VEIN & HEPATIC VEINS** Normal.

**PANCREAS** : Normal in size, and shows normal echogenicity .No duct dilatation .No calcification.

**SPLEEN** : Normal in size (8.6cms) and shows Normal echogenicity.

**KIDNEYS**     **Right kidney** Normal in size(10 x 5cms) , Normal echogenicity, CMD well differentiated.  
PCS is normal. No Calculi.

**Left kidney** Normal in size (9.7 x4.6cms), Normal echogenicity, CMD well differentiated .  
PCS is normal. No Calculi.

**URINARY BLADDER** : Well distended. No calculi. No wall thickening.

**PROSTATE** : Normal in size(12cc).


Aorta and IVC are Normal. No ascites. No effusion. No adenopathy.

**Bowels** : Grossly normal.

Probe tenderness noted in left iliac fossa.

### IMPRESSION:

- Mild left iliac fossa probe tenderness.



**Dr. Mrudula. N.**  
Consultant Radiologist

For clinical correlation.

*This is a professional opinion and not the diagnosis.  
It should be clinically interpreted by the consultant.*





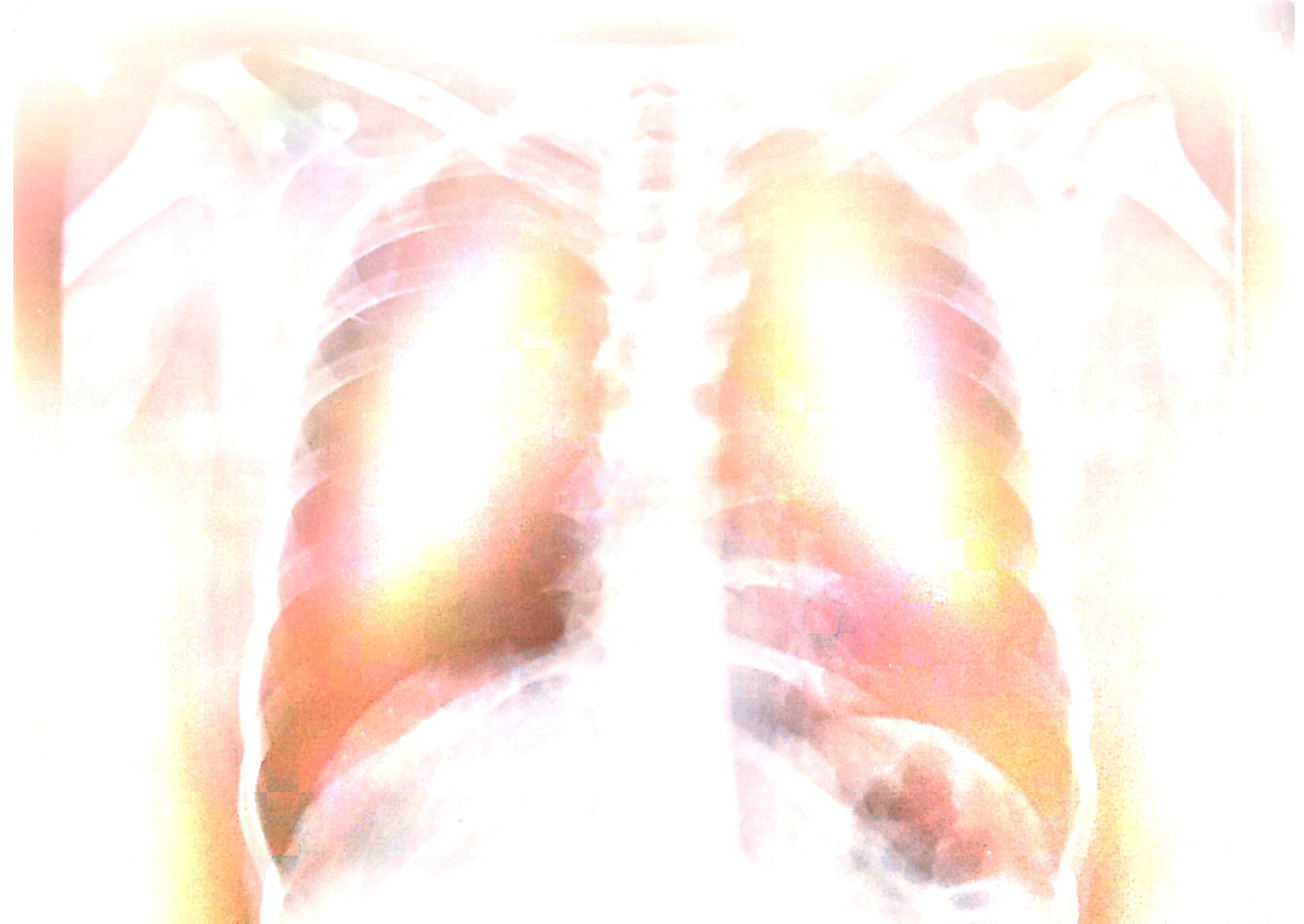

Patient Name	: Mr. VEERA VENKATA MANIKANTA KOTA	MR No	: UMR083801
Age/Sex	: 24 Y/M	Date	: 02-04-2024 11:17
Doctor	: Dr. VIJAY KUMAR	Report Date	: 02-04-2024 12:29

**X-RAY CHEST PA VIEW**

Both lung fields are clear.

Cardio thoracic ratio normal.

CP angles are free.

Both peri hilar and mediastinum normal.

For clinical correlation.

  
DR. N. MRUDULA  
CONSULTANT RADIOLOGIST.

