A Classic Hodgkin-Huxley (Type-II)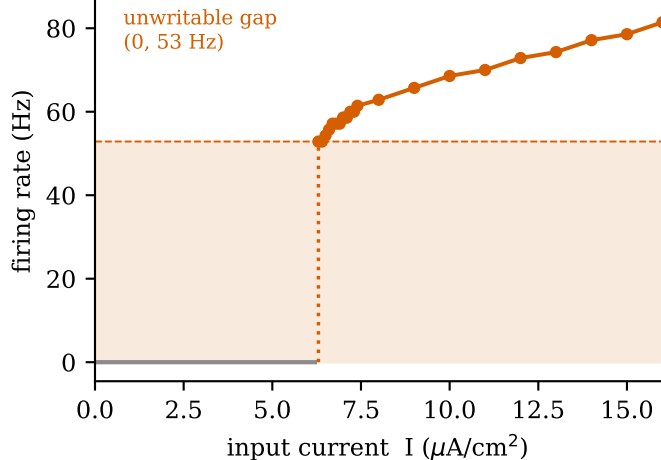 **B Connor-Stevens (Type-II)**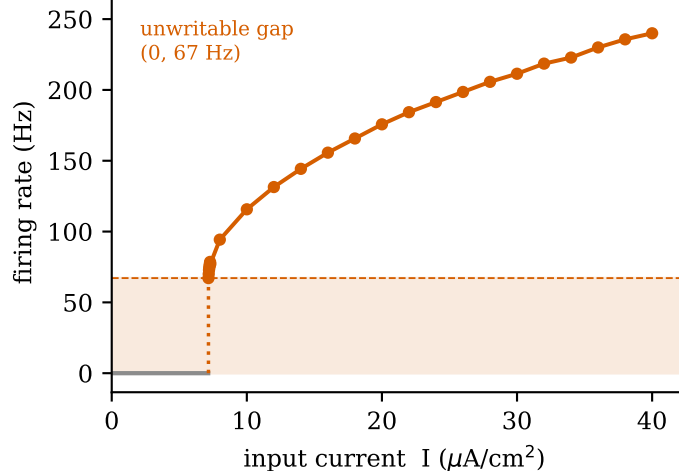 **C Connor-Stevens (Type-I)**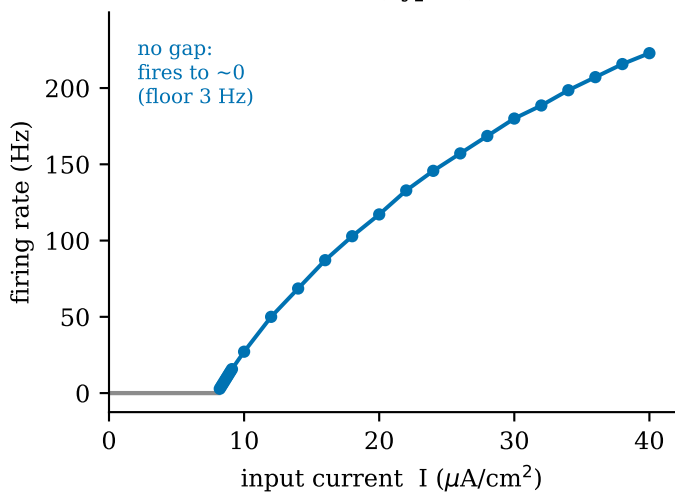 **D Wang-Buzsaki interneuron (Type-I)**

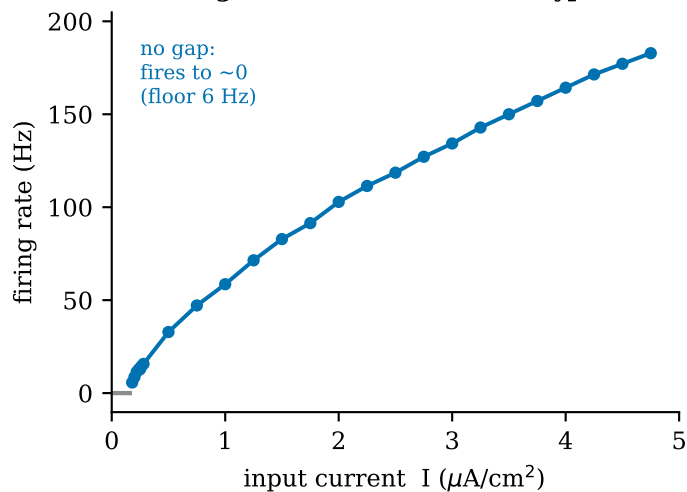

—●— Type-II f-I (has low-rate gap) —●— Type-I f-I (no gap) — silent (below rheobase) ■ unwritable rate gap