Title

Patient ID	123	Accession Number	ABC123	Study Date	2026-08-08
Patient Name	Li	Patient Age	28Y	Patient Sex	Male
Birth Date	1996-12-14	Anatomical Region	ABDOMEN	Department	Radiography
Clinic Number	123	In Number	123	Bed Number	123



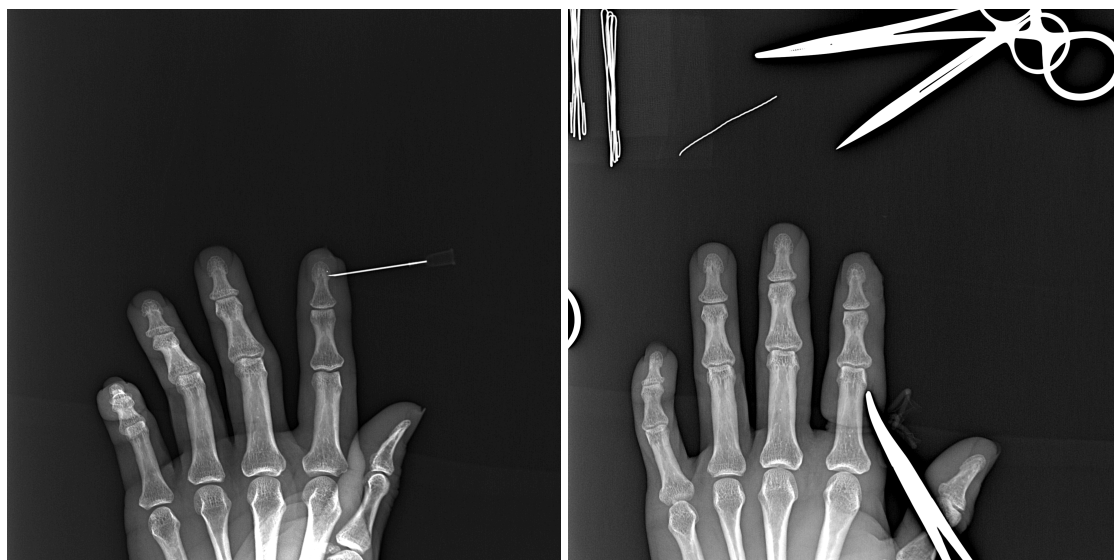

Diagnostic Opinion

[illegible]

Image Findings

[illegible]

Physician:Wang
ReportDate:2026-09-21