

桡骨

radius

尺骨

ulna

肱骨

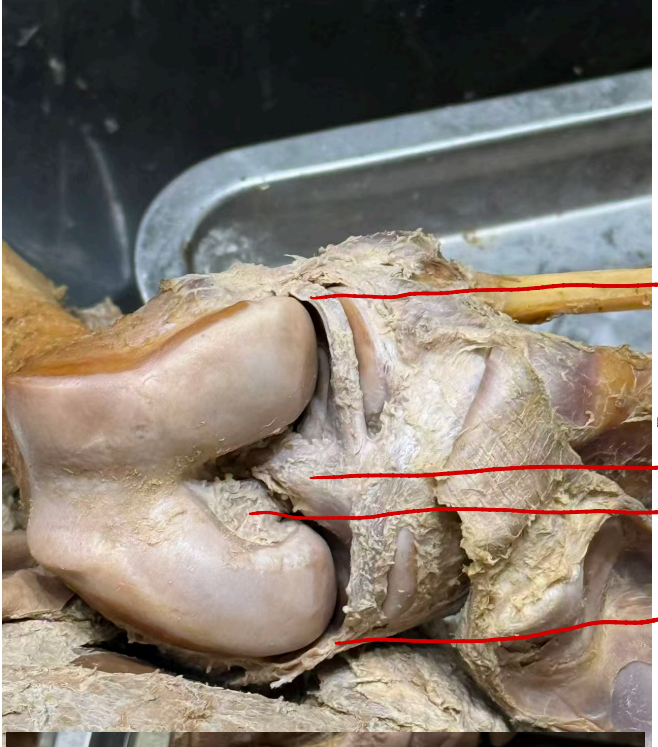
humerus

肩胛骨上角/下角

superior / inferior angle of the scapular

关节盂 glenoid cavity

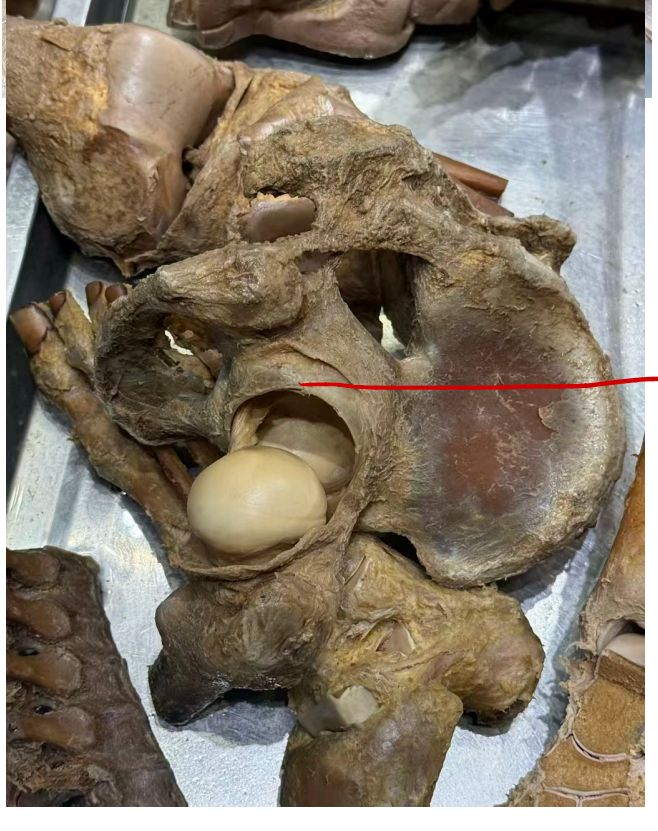
肩关节 shoulder joint
膝关节 knee joint
髋关节 hip joint



外侧半月板
lateral meniscus

anterior cruciate ligament
前交叉韧带
后交叉韧带
posterior cruciate ligament

内侧半月板
medial meniscus



髋臼唇
acetabular labrum

股骨头韧带 head of the femur
盂唇 glenoid labrum

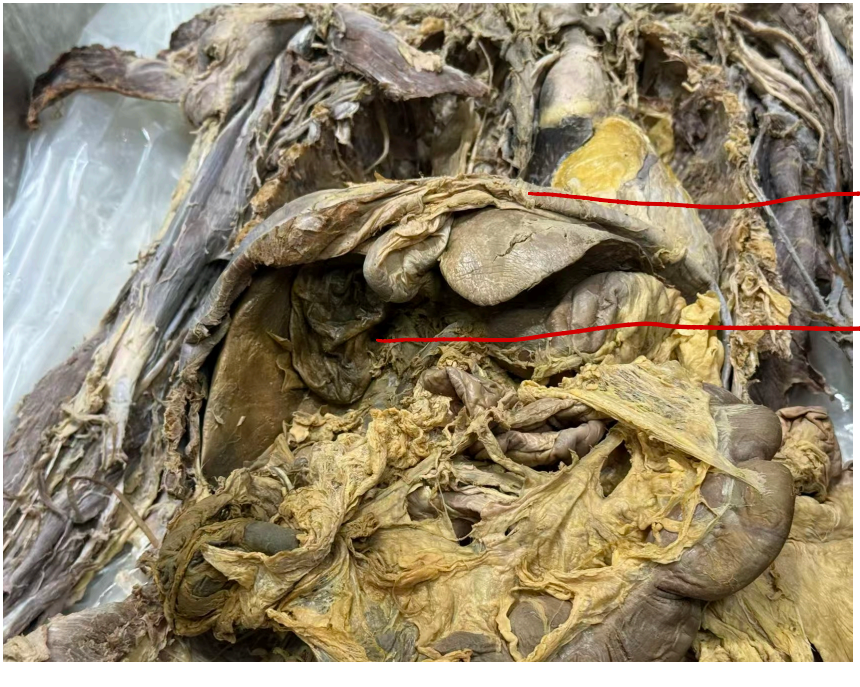


前侧肱二头
biceps brachii

后侧肱三头
triceps brachii

三角肌 deltoid

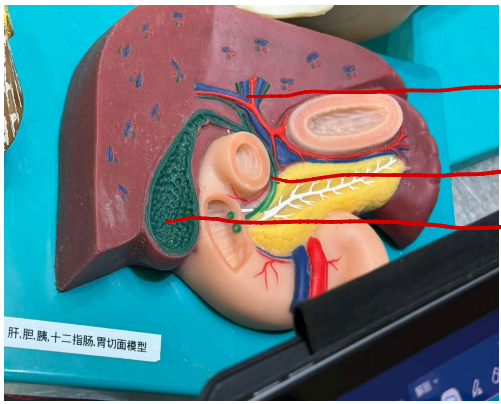
股四头肌 quadriceps femoris



胃 stomach

镰状韧带
falciform ligament

胆囊
gall bladder



肝管 hepatic duct

胆总管 common bile duct

胆囊 gallbladder

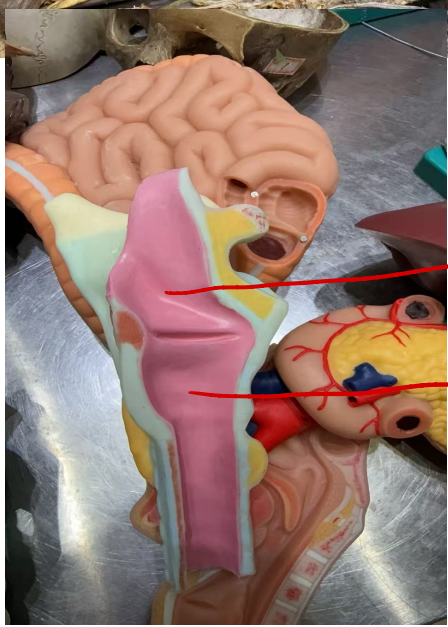


镰状韧带

falciform ligament

cecum 盲肠

ileum 回肠



前庭襞 vestibular fold

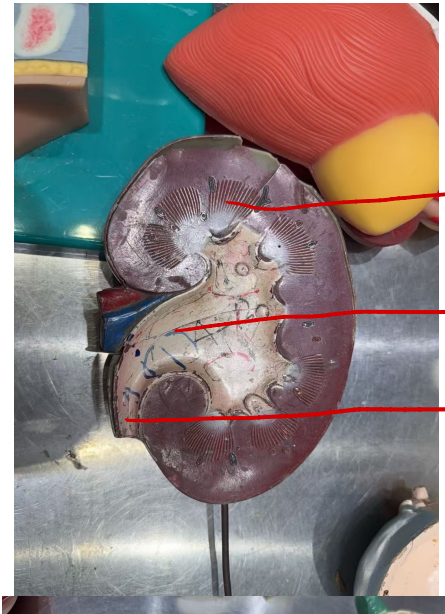
声襞 vocal fold



气管 trachea

左右支气管

left/right principal bronchus



肾单位 renal tubule

肾盂 pleuis

输尿管 ureter



膀胱三角

trigone of bladder



前列腺 prostate

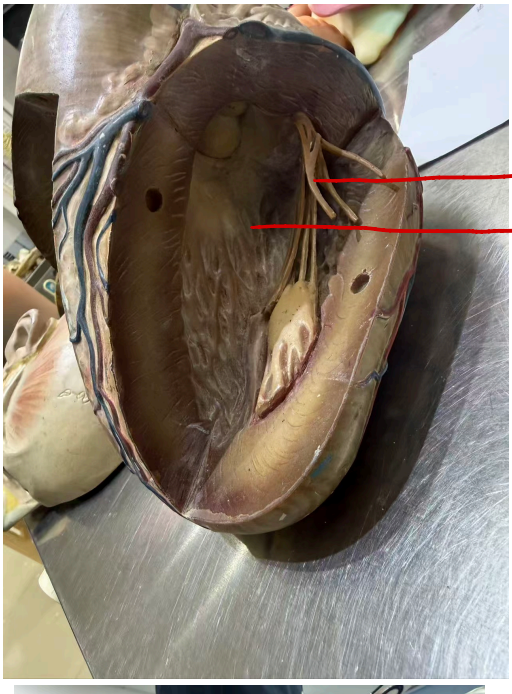


输卵管 uterine tube

子宫 uterus



卵巢 ovary



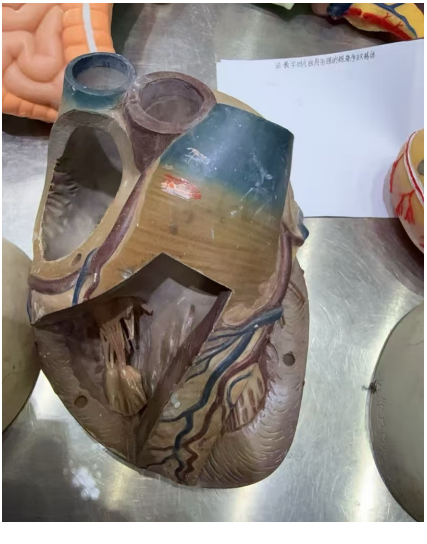
二尖瓣 mitral valve

主动脉瓣 aortic valve



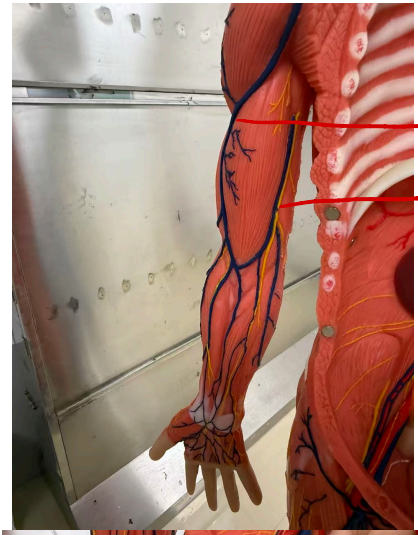
肺动脉瓣 valve of pulmonary trunk

三尖瓣 tricuspid valve



上腔静脉 superior vena cava

下腔静脉 inferior vena cava

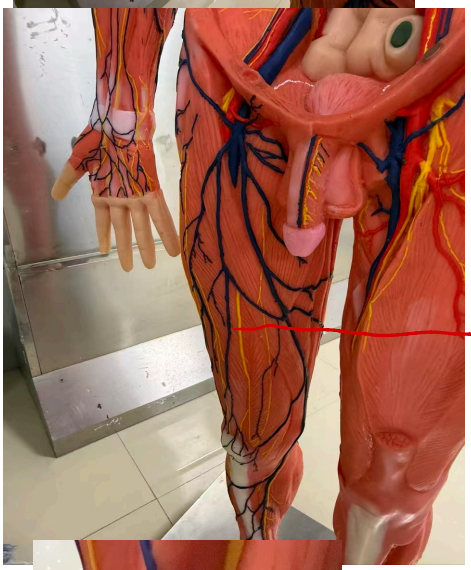


头静脉 cephalic vein

贵要静脉 basilic vein

外侧是头静脉

内侧是贵要静脉

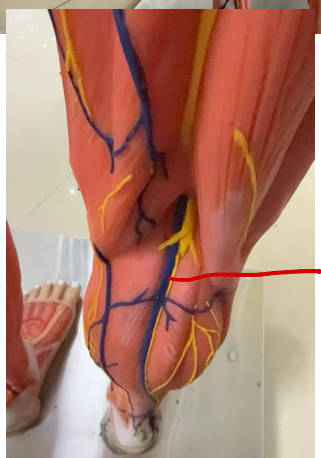


大隐静脉

great sephenous vein

大腿前侧是大隐静脉

小腿后侧是小隐静脉



小隐静脉

small sephenous vein



虹膜 iris

晶状体 lens

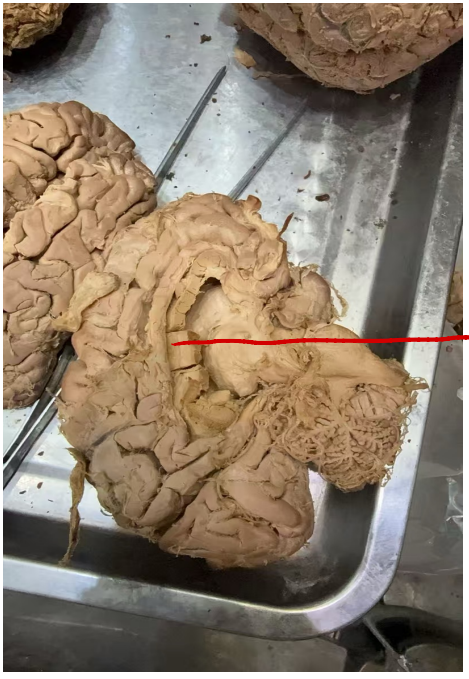
睫状体 ciliary body



骨半规管 bony semicircular canals

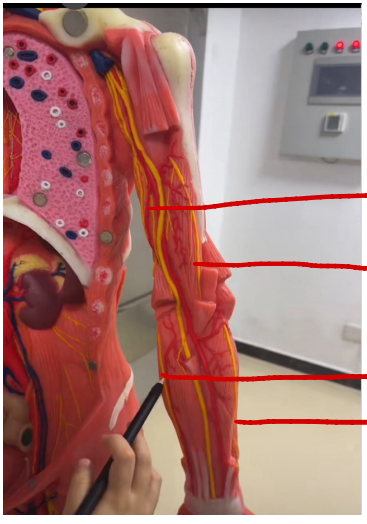
椭圆囊 utricle

球囊 saccule



胼胝体

Callosum

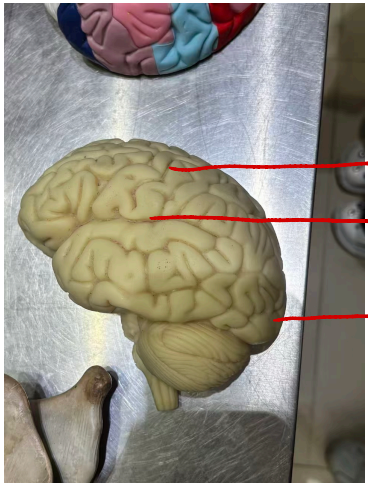


正中神经 median nerve

肌皮神经 musculocutaneous nerve

尺神经 ulnar nerve

桡神经 radial nerve



中央沟 central sulcus

外侧沟 lateral sulcus

顶枕沟 parietooccipital sulcus