ECG200 — $n = 200$, $T = 96$, 2 classes

Normal ($n = 67$)



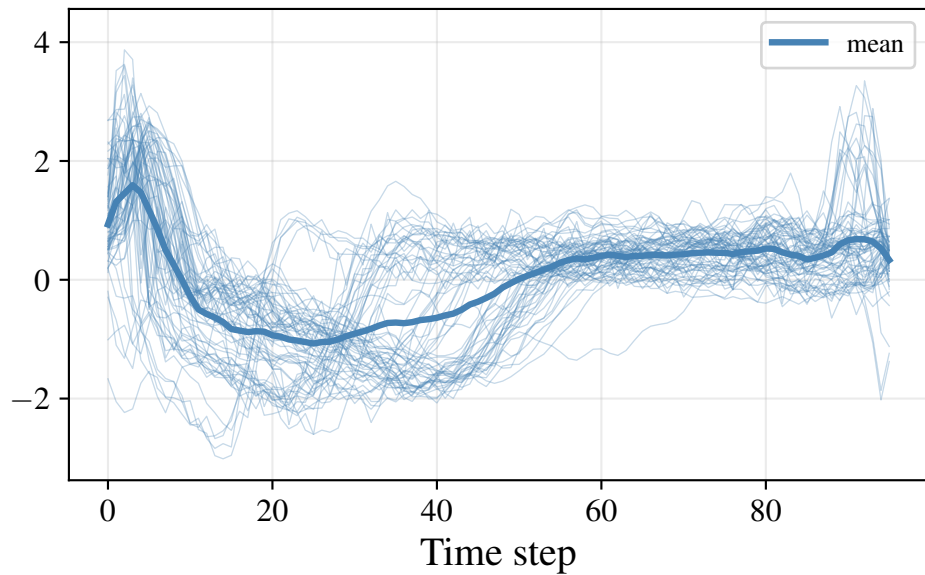

Myocardial infarction ($n = 133$)

