

A

Clear change
20.1 h · 0–24 h · SICU

No reported edema or pleural effusion → marked bilateral opacity and pulmonary edema; small right pleural effusion.

Current



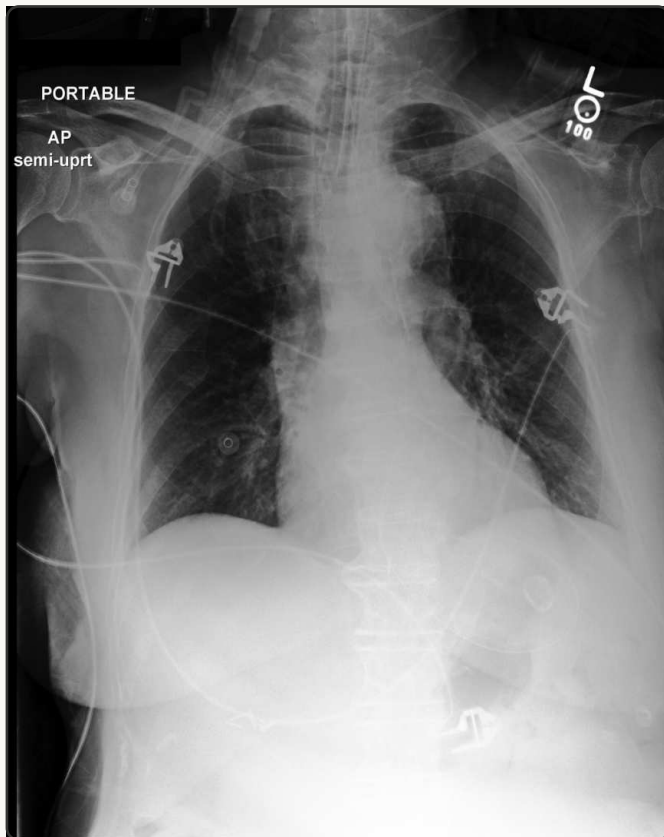

Observed follow-up



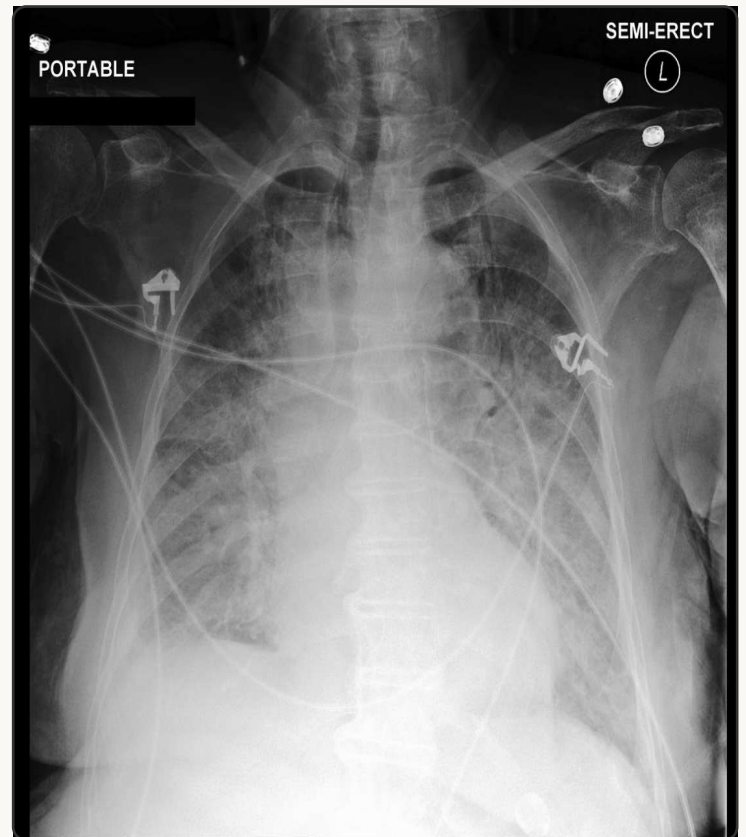

→
⌚
20.1 h

B

Stable follow-up
24.0 h · 0–24 h · SICU

Persistent bibasal opacification, pleural effusions, and compressive atelectasis with little interval change.

Current



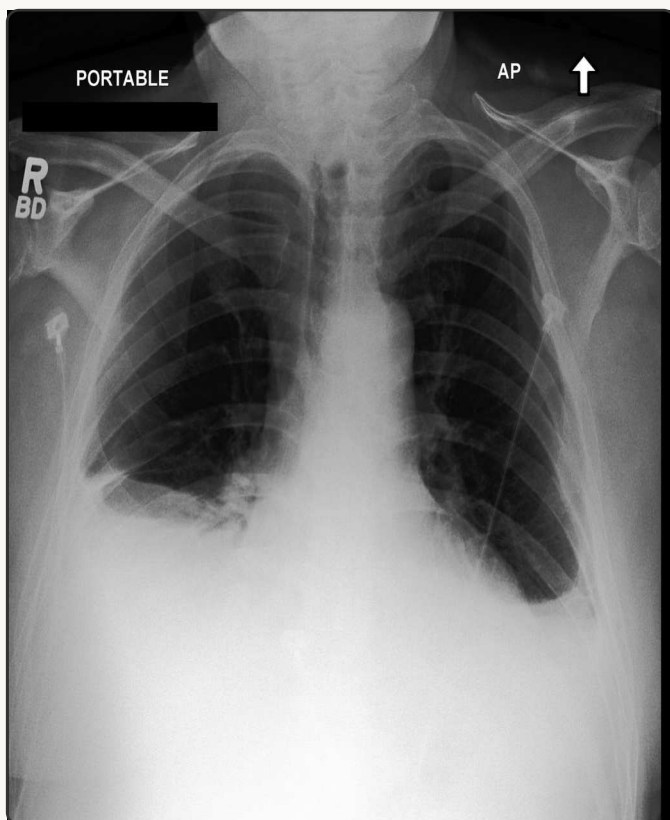

Observed follow-up



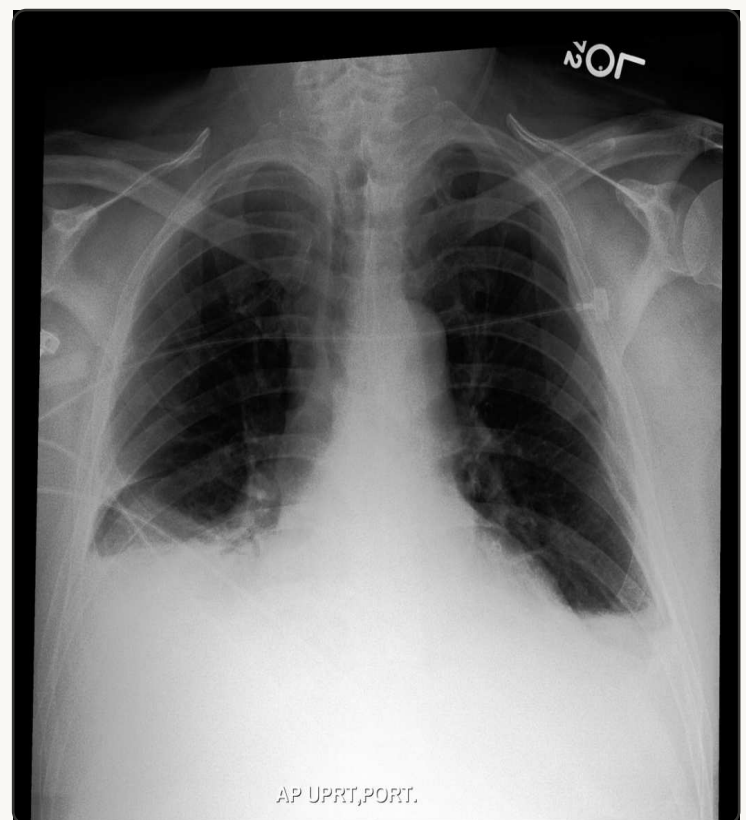

→
⌚
24.0 h

C

Clear change
50.5 h · 24–72 h · Trauma SICU

No focal opacity or pleural effusion → extensive bilateral parenchymal opacities, greatest in the right upper lung; probable multifocal pneumonia, possible effusion.

Current



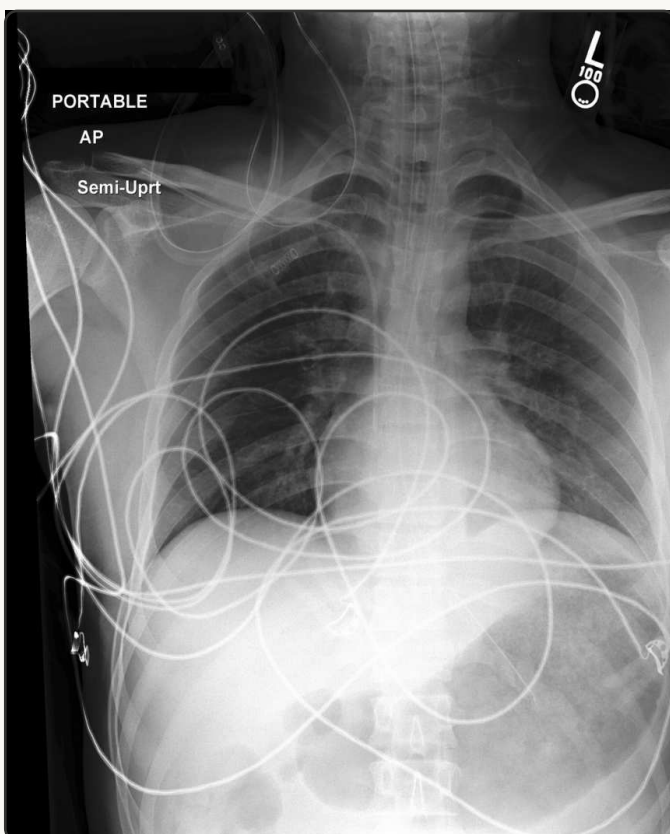

Observed follow-up



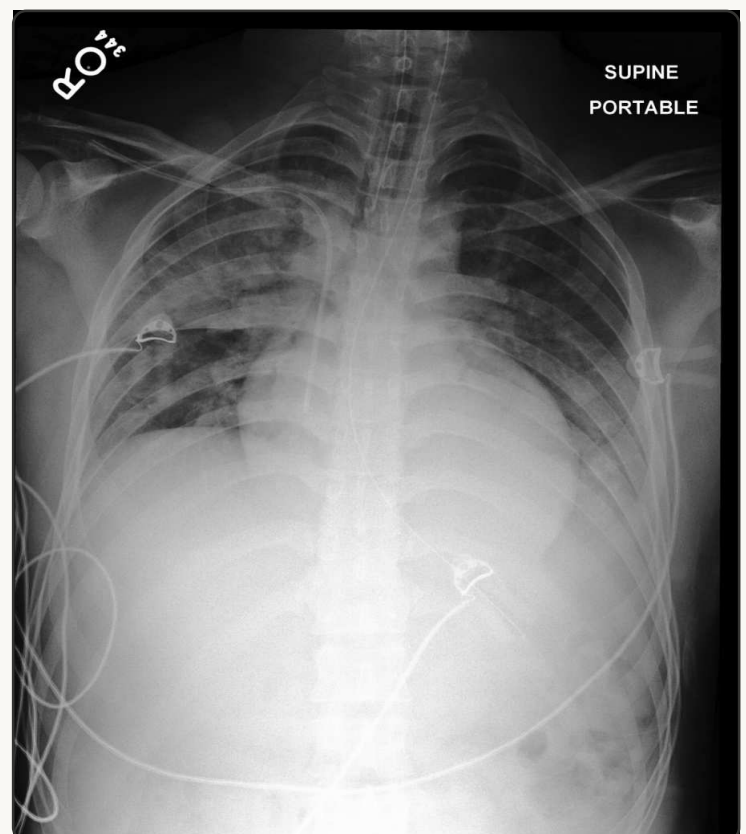

→
⌚
50.5 h