

# Report

Serial no. : 10161642

Patient : rakesh

Age : 12

Gender : male

Examination of : Left Knee

View : AP

7/4/2024 10:45:48

**Grade : 4**

## Findings

1. Severe Osteoarthritis with large osteophytes formation
2. Marked narrowing of joint space
3. severe sclerosis and definite deformity of bone ends



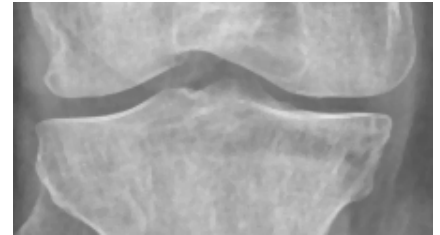

## Comments

1. "Severe" stage of condition is present
2. Doctors Consultation is must, Bone realignment surgery, or osteotomy is an option.
3. Knee replacment may be required. Do Consult Doctors as soon as possible