

# Report

Serial no. : 10921788

Patient : pk

Age : 23

Gender : male

Examination of : Left Knee

View : AP

7/4/2024 11:30:59

**Grade : 3**

## Findings

1. Moderate Osteoarthritis with moderate multiple osteophytes
2. definite narrowing of joint space and some sclerosis
3. Possible deformity of bone ends is seen



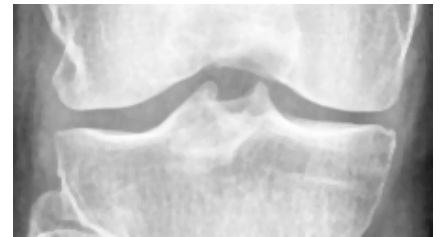

## Comments

1. "Moderate" stage of condition is present
2. Coricosteroids may be recommended
3. Do consult Doctor