

Report

Serial no. : 11528722

Patient : test1

Age : 35

Gender : male

Examination of : Left Knee

View : AP

4/4/2024 20:28:17

Grade : 0

Findings

1. Indicates a definite absence of X-Ray changes of Osteoarthritis
2. No Osteoarthritis changes are detected.
3. Normal X-Ray is seen



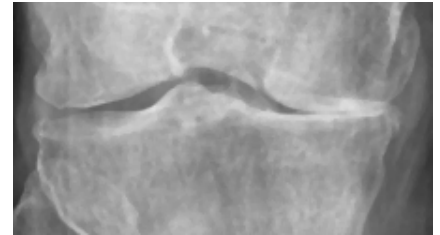

Comments

1. No need to consult doctors is recommended
2. No Osteoarthritis X-Ray changes are detected
3. No treatment is needed