

# Report

Serial no. : 11836080

Patient : Rohit K

Age : 23

Gender : male

Examination of : Left Knee

View : AP

**Grade : 0**

7/4/2024 19:58:23

## Findings

1. Indicates a definite absence of X-Ray changes of Osteoarthritis
2. No Osteoarthritis changes are detected.
3. Normal X-Ray is seen



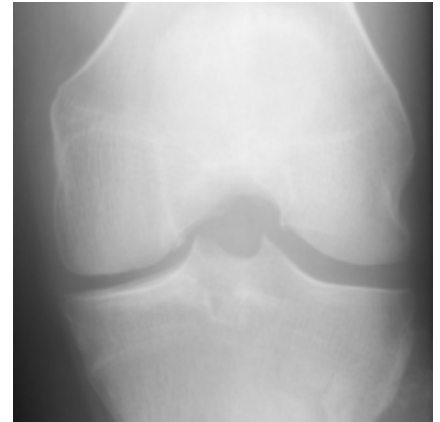

## Comments

1. No need to consult doctors is recommended
2. No Osteoarthritis X-Ray changes are detected
3. No treatment is needed