

# Report

Serial no. : 11903824

Patient : kaar

Age : 30

Gender : male

Examination of : Left Knee

View : AP

4/4/2024 20:26:27

**Grade : 0**

## Findings

1. Indicates a definite absence of X-Ray changes of Osteoarthritis
2. No Osteoarthritis changes are detected.
3. Normal X-Ray is seen



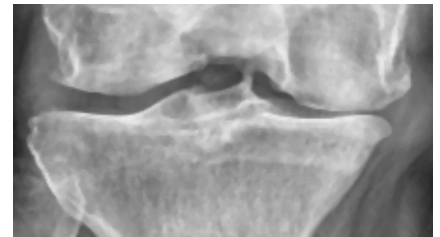

## Comments

1. No need to consult doctors is recommended
2. No Osteoarthritis X-Ray changes are detected
3. No treatment is needed