

Report

Serial no. : 12580380

Patient : tr

Age : 21

Gender : male

Examination of : Left Knee

View : AP

Grade : 0

7/4/2024 11:27:32

Findings

1. Indicates a definite absence of X-Ray changes of Osteoarthritis
2. No Osteoarthritis changes are detected.
3. Normal X-Ray is seen



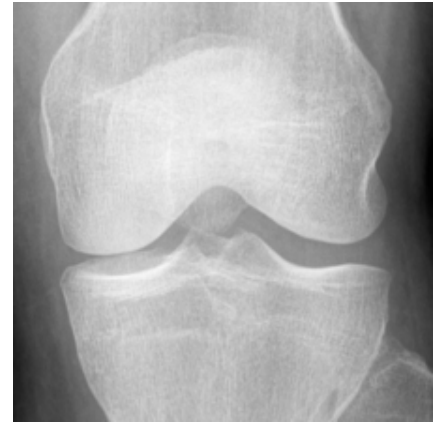

Comments

1. No need to consult doctors is recommended
2. No Osteoarthritis X-Ray changes are detected
3. No treatment is needed