

# Report

Serial no. : 12695485

Patient : rakesh

Age : 25

Gender : male

Examination of : Left Knee

View : AP

**Grade : 0**

29/4/2024 12:17:12

## Findings

1. Indicates a definite absence of X-Ray changes of Osteoarthritis
2. No Osteoarthritis changes are detected.
3. Normal X-Ray is seen



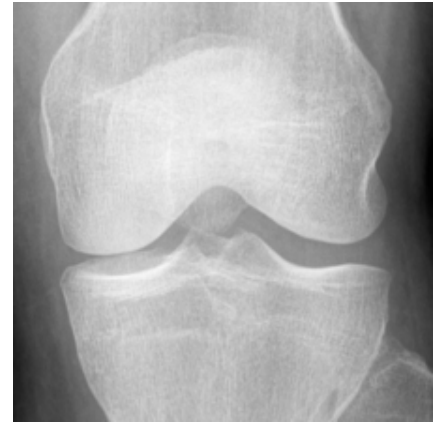

## Comments

1. No need to consult doctors is recommended
2. No Osteoarthritis X-Ray changes are detected
3. No treatment is needed