

Report

Serial no. : 12797331

Patient : Rohit

Age : 23

Gender : male

Examination of : Left Knee

View : AP

7/4/2024 10:32:58

Grade : 1

Findings

1. Doubtful Osteoarthritis with Doubtful joint space narrowing
2. possible osteophytic lipping is seen.



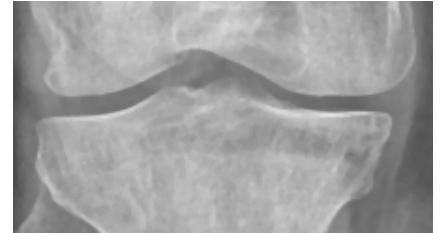

Comments

1. Minor bone spur growth is observed
2. If outward symptoms no treatment required
3. Beginning of Exercise routine to relieve any minor symptoms and slowing the progression of arthritis