

Report

Serial no. : 14145832

Patient : testng

Age : 26

Gender : male

Examination of : Left Knee

View : AP

4/4/2024 20:24:23

Grade : 0

Findings

1. Indicates a definite absence of X-Ray changes of Osteoarthritis
2. No Osteoarthritis changes are detected.
3. Normal X-Ray is seen



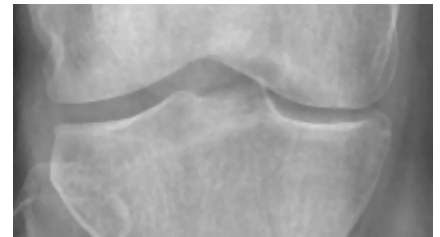

Comments

1. No need to consult doctors is recommended
2. No Osteoarthritis X-Ray changes are detected
3. No treatment is needed