

# Report

Serial no. : 14352350

Patient : hello testing

Age : 35

Gender : male

Examination of : Left Knee

View : AP

4/4/2024 20:27:57

**Grade : 3**

## Findings

1. Moderate Osteoarthritis with moderate multiple osteophytes
2. definite narrowing of joint space and some sclerosis
3. Possible deformity of bone ends is seen



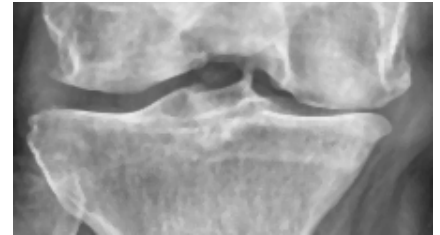

## Comments

1. "Moderate" stage of condition is present
2. Coricosteroids may be recommended
3. Do consult Doctor