

Report

Serial no. : 14902729

Patient : pytee

Age : 29

Gender : male

Examination of : Left Knee

View : AP

Grade : 2

22/4/2024 9:35:41

Findings

1. Minimal Osteoarthritis with Definite osteophytes
2. Possible joint space narrowing is seen
3. Osteoarthritis is definitely present although with minimum severity



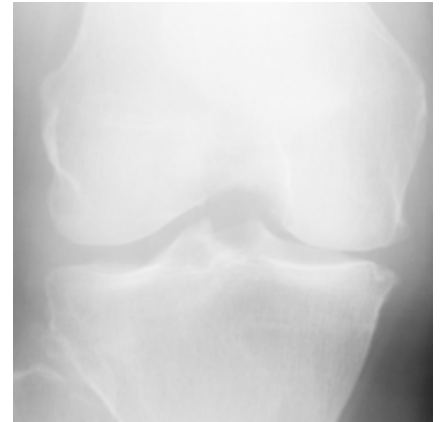

Comments

1. "Mild" stage of the condition is present
2. Protecting joints from exertion is recommended
3. Consulting Doctors is recommended