

# Report

Serial no. : 15464828

Patient : rakesh

Age : 23

Gender : male

Examination of : Left Knee

View : AP

7/4/2024 10:43:13

**Grade : 2**

## Findings

1. Minimal Osteoarthritis with Definite osteophytes
2. Possible joint space narrowing is seen
3. Osteoarthritis is definitely present although with minimum severity



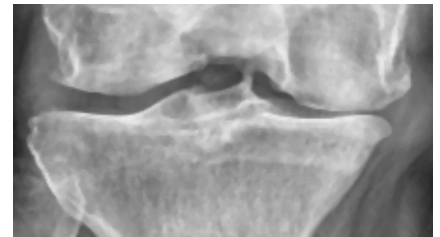

## Comments

1. "Mild" stage of the condition is present
2. Protecting joints from exertion is recommended
3. Consulting Doctors is recommended