

# Report

Serial no. : 15847613

Patient : shreash

Age : 23

Gender : male

Examination of : Left Knee

View : AP

**Grade : 3**

29/4/2024 11:30:23

## Findings

1. Moderate Osteoarthritis with moderate multiple osteophytes
2. definite narrowing of joint space and some sclerosis
3. Possible deformity of bone ends is seen



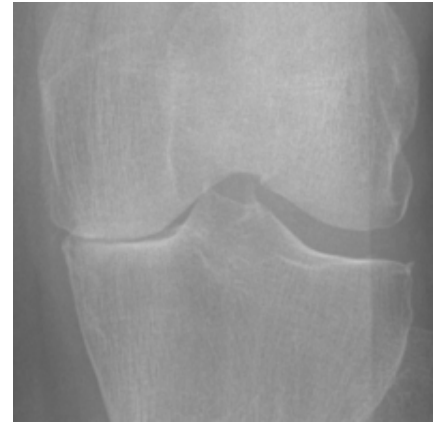

## Comments

1. "Moderate" stage of condition is present
2. Coricosteroids may be recommended
3. Do consult Doctor