

Report

Serial no. : 15917068

Patient : Khushi

Age : 20

Gender : female

Examination of : Right Knee

View : AP

Grade : 2

8/4/2024 23:38:42

Findings

1. Minimal Osteoarthritis with Definite osteophytes
2. Possible joint space narrowing is seen
3. Osteoarthritis is definitely present although with minimum severity



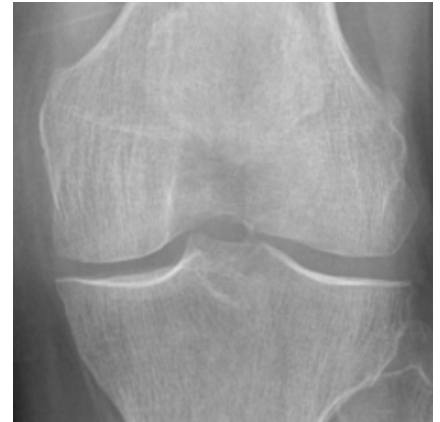

Comments

1. "Mild" stage of the condition is present
2. Protecting joints from exertion is recommended
3. Consulting Doctors is recommended