

Report

Serial no. : 15954567

Patient : er

Age : 13

Gender : male

Examination of : Left Knee

View : AP

Grade : 3

28/4/2024 18:22:59

Findings

1. Moderate Osteoarthritis with moderate multiple osteophytes
2. definite narrowing of joint space and some sclerosis
3. Possible deformity of bone ends is seen



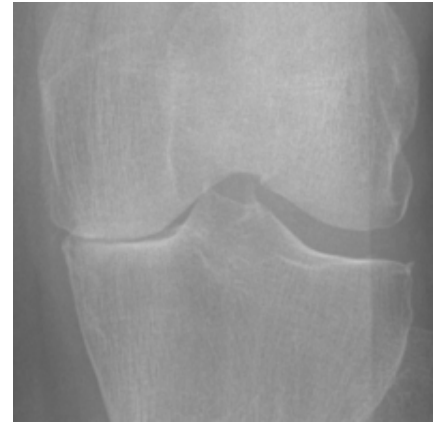

Comments

1. "Moderate" stage of condition is present
2. Coricosteroids may be recommended
3. Do consult Doctor