

Report

Serial no. : 17631970

Patient : rakesh

Age : 62

Gender : male

Examination of : Left Knee

View : AP

Grade : 0

28/4/2024 16:26:9

Findings

1. Indicates a definite absence of X-Ray changes of Osteoarthritis
2. No Osteoarthritis changes are detected.
3. Normal X-Ray is seen



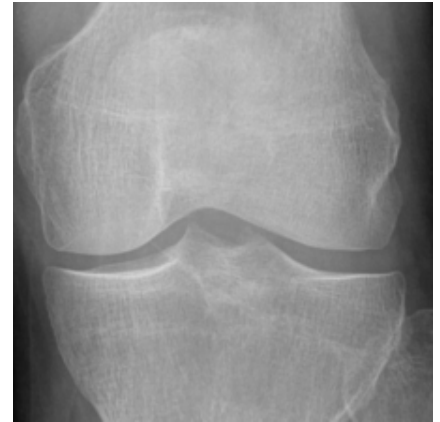

Comments

1. No need to consult doctors is recommended
2. No Osteoarthritis X-Ray changes are detected
3. No treatment is needed