

# Report

Serial no. : 18562948

Patient : hello

Age : 60

Gender : male

Examination of : Left Knee

View : AP

6/4/2024 13:49:34

**Grade : 1**

## Findings

1. Doubtful Osteoarthritis with Doubtful joint space narrowing
2. possible osteophytic lipping is seen.



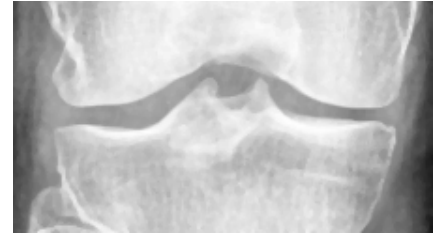

## Comments

1. Minor bone spur growth is observed
2. If outward symptoms no treatment required
3. Beginning of Exercise routine to relieve any minor symptoms and slowing the progression of arthritis