

Report

Serial no. : 19182115

Patient : Khushi

Age : 20

Gender : female

Examination of : Left Knee

View : PA

Grade : 0

8/4/2024 23:37:56

Findings

1. Indicates a definite absence of X-Ray changes of Osteoarthritis
2. No Osteoarthritis changes are detected.
3. Normal X-Ray is seen



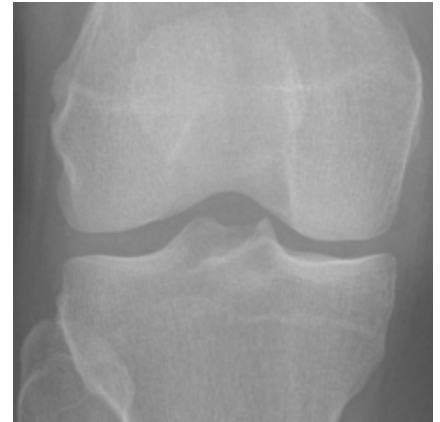

Comments

1. No need to consult doctors is recommended
2. No Osteoarthritis X-Ray changes are detected
3. No treatment is needed