

Report

Serial no. : 11603627

Patient : RAM

Age : 70

Gender : male

Examination of : Left Knee

View : AP

Grade : 4

Findings

1. Severe Osteoarthritis with large osteophytes formation
2. Marked narrowing of joint space
3. Severe sclerosis and definite deformity of bone ends

Comments

1. "Severe" stage of condition is present
2. Doctors Consultation is must, Bone realignment surgery, or osteotomy is an option.
3. Knee replacement may be required. Do consult doctors as soon as possible.

12/5/2024 20:35:59



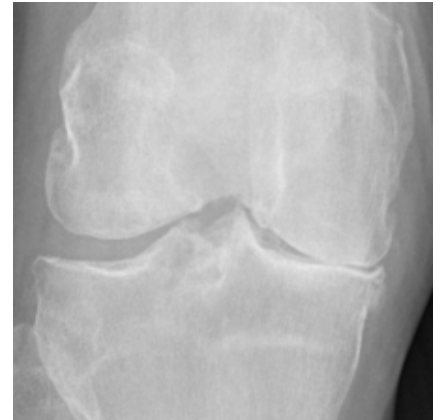

Find Osteoarthritis Doctors Near Me