



**Yashvi M. Patel**

Age : 21 Years

Sex : Female



PID : 235

Apt ID : 2025235

Ref. By : Dr. Hiren Shah

**Registered on:**

10:20 AM 15 Sep, 26

**Reported on:**

10:20 AM 15 Sep, 26

## X-RAY CHEST

### X-Ray Chest - PA View

- Bronchovascular markings are prominent in bilateral lung fields.
- Rest of the visualised lung fields are normal.
- Bilateral hilum appears normal.
- Cardiac silhouette is normal.
- Both cp angles are normal.
- Visualised bones & soft tissues appear normal.

### IMPRESSION

Above features are suggestive of bronchitis- likely allergic/infective.

### ADVICE

*Clinical correlation.*



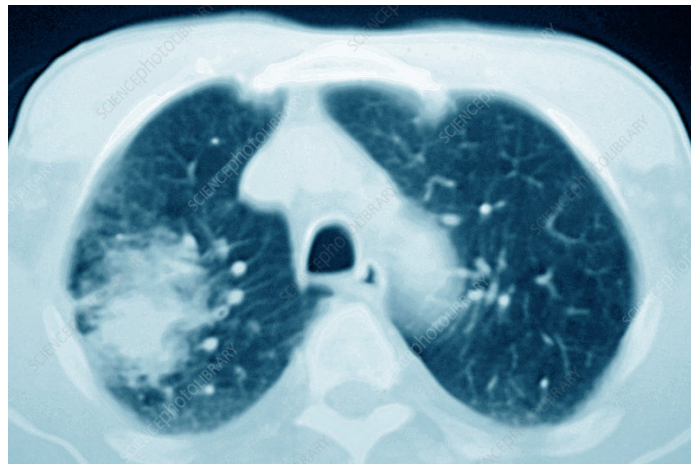

Thanks for Reference



**Radiologic Technologists**

(MSC, PGDM)

Generated on : 15 Sep, 2026 10:20 AM

\*\*\*\*End of Report\*\*\*\*



**Dr. Payal Shah**

(MD, Radiologist)



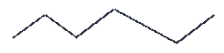

**Dr. Vimal Shah**

(MD, Radiologist)

Page 1 of 1