

Yashvi M. Patel

Age : 21 Years

Sex : Female



PID : 253

Apt ID : 2025253

Ref. By : Dr. Hiren Shah

Registered on:

10:54 AM 15 Sep, 26

Reported on:

10:54 AM 15 Sep, 26

X-RAY CHEST

X-Ray Chest - PA View

- Bronchovascular markings are prominent in bilateral lung fields.
- Rest of the visualised lung fields are normal.
- Bilateral hilum appears normal.
- Cardiac silhouette is normal.
- Both cp angles are normal.
- Visualised bones & soft tissues appear normal.

IMPRESSION

Above features are suggestive of bronchitis- likely allergic/infective.

ADVICE

Clinical correlation.



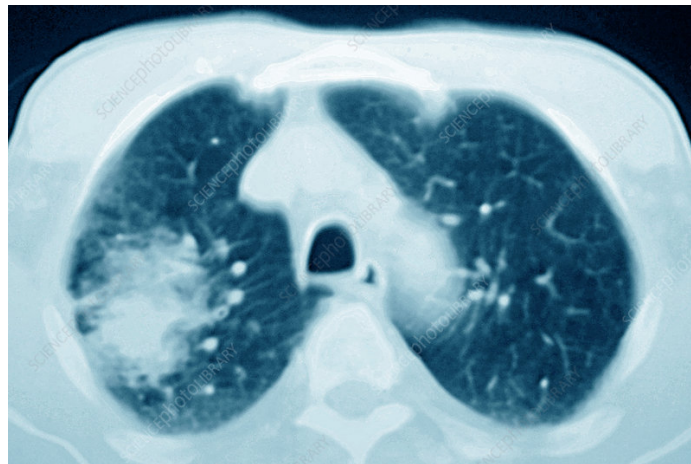

Thanks for Reference

****End of Report****

Radiologic Technologists

(MSC, PGDM)

Generated on : 15 Sep, 2026 10:54 AM

Dr. Payal Shah

(MD, Radiologist)

Dr. Vimal Shah

(MD, Radiologist)

Page 1 of 1